#### REVIEW

855

# Enlarged Perivascular Spaces and Age-Related Clinical Diseases

Yuyuan Yang<sup>1</sup>, Meng Wang<sup>1</sup>, Moxin Luan<sup>1</sup>, Xiaoqian Song<sup>1</sup>, Yajuan Wang<sup>2</sup>, Lulu Xu<sup>3</sup>, Meixiang Zhong<sup>4</sup>, Xueping Zheng<sup>1</sup>

<sup>1</sup>Department of Geriatric Medicine, The Affiliated Hospital of Qingdao University, Qingdao, People's Republic of China; <sup>2</sup>Department of Geriatric Medicine, The Qingdao Eighth People's Hospital, Qingdao, People's Republic of China; <sup>3</sup>Department of Neurology, Tongji Hospital, Tongji Medical College, Huazhong University of Science and Technology, Wuhan, Hubei, People's Republic of China; <sup>4</sup>Department of Geriatric Medicine, The Chengdu Eighth People's Hospital, Chengdu, People's Republic of China

Correspondence: Xueping Zheng, Email simplexueping@163.com

**Abstract:** Perivascular spaces are the fluid-filled areas surrounding small blood vessels in the brain, and they may play a role similar to lymphatic vessels in clearing metabolic waste. When their diameters exceed 1 mm, as measured by structural magnetic resonance imaging, they are classified as enlarged perivascular spaces (EPVS). Previously, EPVS were considered to be benign, but increasing evidence suggests that their existence may be associated with various clinical diseases. Here, we review recent clinical studies to understand the potential clinical implications of EPVS. We also review the anatomy and imaging characteristics of EPVS and discuss four causal hypotheses for their formation and associated risk factors. Due to differences in research methods and concerns across studies, unified conclusions are difficult to achieve. Overall, more basic high-quality research is needed to clarify the subject and provide more concrete theoretical support.

**Keywords:** cerebral small vessels, enlarged perivascular spaces, cognitive decline, cerebral amyloid angiopathy, Parkinson's disease, aging

### Introduction

Perivascular spaces are spaces around perforating cerebral arteries and are also called Virchow–Robin spaces.<sup>1,2</sup> The initial research on perivascular spaces mostly focused on anatomy and pathology, however, with the development of magnetic resonance imaging (MRI) technology, they have received an increasing amount of attention, and numerous clinical studies on perivascular spaces have emerged. As a transportation channel from the brain to the cerebrospinal fluid (CSF),<sup>3</sup> perivascular spaces connected blood vessel and nerves,<sup>4</sup> so it may be of relevance for cerebrovascular, neurodegenerative, and neuroinflammatory diseases.

EPVS is a common occurrence in the aging population,<sup>5</sup> and advanced age is a risk factor associated with EPVS.<sup>6</sup> Studies have revealed that the presence of EPVS is linked to an increased risk of cognitive decline, dementia, stroke, and cerebral small vessel disease (CSVD), which are considered age-related pathologies.<sup>7–9</sup> Although the exact mechanisms underlying the correlation of EPVS in older adults are not fully understood, it is believed that vascular stiffness and aging, brain atrophy, and deposition of metabolic substances may contribute to the development and progression of these conditions. Therefore, in this review, we summarize and discuss the associations between these factors and explore the current knowledge on anatomy, physiology, and major imaging features, as well as the risk factors affecting perivascular spaces and clinical research progress of age-related diseases. Overall, our study provides foundational insights for future clinical studies.

### Anatomy and Glial Lymphocytes

Understanding of the anatomical structure of perivascular space is improving. It was initially believed that perivascular space was directly connected to subarachnoid space;<sup>10</sup> however, in 1990 it was found that the perivascular spaces of

© 2023 Yang et al. This work is published and licensed by Dove Medical Press Limited. The full terms of this license are available at https://www.dovepress.com/terms.php you hereby accept the Terms. Non-commercial uses of the work are permitted without any further permission from Dove Medical Press Limited, provided the work is properly attributed. For permission for commercial use of this work, please see paragraphs 4.2 and 5 of our Terms (http://www.dovepress.com/terms.php). cerebral cortical arteries are surrounded by vascular walls and by a peripheral monolayer of pial meninges and that they are not connected with the subarachnoid space. The PVSs of veins on the other hand do not have this membrane and are directly connected to the subarachnoid space.<sup>11</sup> The perivascular spaces of the cortex and basal ganglia are not identical; there is a layer of pial meninges surrounding the vessels of cortical arterioles and venules, and perivascular spaces are located between the vessel wall and the pial meninge. Basilar ganglia arterioles on the other hand are surrounded by two layers of pial meninges, and perivascular spaces are located between these two layers,<sup>12</sup> which are connected to subarachnoid space. The perivascular spaces are located between these two layers,<sup>12</sup> which are connected to subarachnoid space. The perivascular spaces around the veins of the basal ganglia are similar to those of the cortex, but the pial meninges are discontinuous. Now with the development of high-resolution MRI, a better tool to help understand the anatomy of perivascular spaces emerged. The perivascular spaces in the basal ganglia are connected to the basal cisterna, extend significantly from the base of the putamen, and follow the perforating vessels upward with uneven thickness; perivascular spaces in the white matter area are not connected with the subarachnoid space and converge to the ventricle from the subcortex.<sup>13</sup>

It is generally believed that perivascular spaces play a role in the peripheral circulation of the central nervous system. The main fluid components in the perivascular space are the interstitial fluid, macrophages, and various proteins, including amyloid P, apolipoprotein E, proteoglycan, immunoglobulin G, and albumin.<sup>14</sup> The functions of perivascular spaces are to transport CSF and remove metabolic waste from the brain parenchyma. The main circulation process can be outlined as follows: periarterial perivascular spaces are involved in the distribution of CSF and the exchange of CSF with the interstitial fluid, which flows back from perivenous perivascular spaces to meningeal lymphatics and eventually back to systemic circulation for clearance by the kidneys and liver.

### EPVS and Age-Related Brain Pathologies

Studies carried in the hospital have shown that PVS in aging population is associated with complex mechanisms, such as arteriolosclerosis,<sup>15</sup> Aβ-amyloid<sup>16,17</sup> and tau proteins deposition, which are associated with altered fluid hydrodynamics and may be related to neurodegenerative diseases. And in animal experiments, Kress et al found that, compared to young mice, older mice had a 27% loss in vessel pulse ability and a 40% reduction in Aβ-amyloid clearance.<sup>18</sup> Zenget al proposed that the microglia inflammatory process may mediate the relationship between glymphatic dysfunction and Alzheimer's Disease, and anti-neuroinflammation therapy may help break the vicious circle between pathology deposition and PVS expansion.<sup>19</sup> Besides, A MRI-pathology investigation involving 654 older participants base on a community cohort shows that PVS is related to infarcts independent of other neuro-pathologies regardless of dementia status, which implied that PVS may share similar neurobiological pathways with the infracts.<sup>20</sup> In conclusion, current research on PVS and age-related brain pathologies is still in its preliminary stage, and needs further study.

### Hypotheses Related to the Cause of EPVSs

There are several proposed causal mechanisms for perivascular space enlargement: (1) arterial stiffening, (2) protein aggregation (3), brain atrophy (4), and destruction of the blood-brain barrier (BBB) (Figure 1). First, arterial stiffening, a sign of aging, likely contributes to the existence of EPVSs in the basal ganglia.<sup>21</sup> It is possible that blood vessel walls are damaged and remodeled<sup>22</sup> due to the impact of high pulse waves, and that the perforating arteries in the basal ganglia region are more vulnerable to damage than other blood vessels.<sup>23</sup> In addition, the reduced elasticity and thickening of the vascular wall impair the ability of the contractile phenotype of smooth muscle cells to discharge metabolic waste, leading to the widening of the perivascular space.<sup>24</sup> Second, the abnormal aggregation of proteins,<sup>24</sup> such as  $\beta$ -amyloid, can block the upstream system of cortical arteries, resulting in the drainage of ISF and the widening of perivascular space. White matter has a lower cellular density and is more susceptible to the effects of pressure than gray matter; this is often used to explain the EPVS around the center of the semiovale. Third, brain atrophy with age created a phenomenon known as cavitation by pulling on the tissue around the blood vessels, which may explain the existence of the dilation of PVSs. The fourth proposed mechanism is damage to the Brain Blood Barriers (BBB). High blood pressure, age, or nonspecific inflammation can damage the endothelial cells of the blood vessels and disrupt the tight connections between endothelial cells, resulting in increased BBB permeability. This increases the amount of material leaking from blood vessels, which

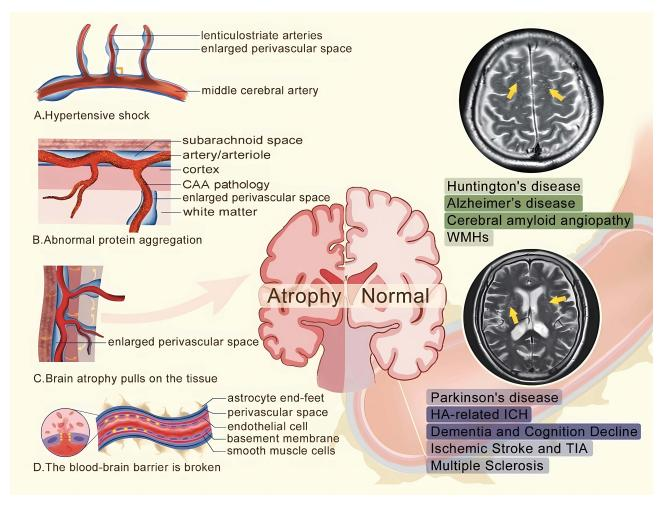

Figure I The hypotheses of the cause mechanisms of perivascular space enlargement.

Notes: (A) The reduced elasticity and thickening of the vascular wall caused by high pulse waves impairs the ability of the contractile phenotype of smooth muscle cells to discharge metabolic waste; (B) The abnormal aggregation of proteins can block the upstream system of cortical arteries; (C) Brain atrophy pulls on the tissue around the blood vessels, creating a phenomenon known as cavitation; (D) The tight connections between endothelial cells was disrupted, resulting in increased blood-brain barrier permeability. The yellow arrow in the figure above refers to enlarged perivascular spaces in centrum semiovale, and in the figure below refers to enlarged perivascular spaces in the basal ganglia.

causes perivascular spaces to widen. These proposed mechanisms are still largely hypothetical and require more concrete evidence.

Perivascular spaces present similar to CSF on all MRI sequences, showing a low signal on T1WI and FLAIR and a high signal on T2WI, with a uniform signal, no mass effect, and no contrast enhancement effect. According to the Standards for Reporting Vascular Changes on Euro imaging (STRIVE), perivascular spaces with a diameter >2 mm are considered EPVSs; the normal diameters of perivascular spaces are <2 mm and they rarely extend to 10-20 mm.<sup>25</sup> Perivascular spaces are mainly distributed in the basal ganglia, subcortical white matter, and midbrain but can also be seen in the thalamus, cerebellum, and insula. They are constituted by space around the blood vessels, which extends in the direction of the perforator vessel. Therefore, according to the associated perforating arteries, perivascular spaces can roughly be divided into three types: the basal ganglia type around the deep passage branch of the pin-stria artery; the cerebral hemisphere type around the medullary arteries (hemi-oval center); and the midbrain type around the perforating artery of the posterior cerebral artery.<sup>1</sup> The commonly used Potter score<sup>26</sup> grades perivascular spaces from 0 to 4 according to the occurring numbers; grade 0: the absence of perivascular spaces in the brain plane determined in the basal ganglia and central hemiovale; grade 1: 1 to 10 perivascular spaces; grade 2: 11 to 20 perivascular spaces; grade 3: 21 to

40 perivascular spaces; and grade 4: >40 perivascular spaces. The midbrain is rated as 0 or 1 depending on whether any PVS can be seen. Perivascular spaces can be classified according to the location of blood vessels, as well as according to morphology. The two most common types are the single follicle type that is an isolated and round-like cystic structure and the local cluster type constituted by multiple strips and lines.

Because EPVS are filled with interstitial fluid, their signals and those of CSF on all sequences are often difficult to identify because of overlaps in intensity and distribution with the lacunae.<sup>27</sup> Combining pathology and imaging, they can be distinguished as shown in Table 1.

There have also been reports of a rare large perivascular space called the giant tumefactive PVS (GTPVS). It is commonly found in the mesencephalothalamic region, paramedial artery, and white matter,<sup>5</sup> and it is associated with headaches in approximately 50% of patients.<sup>28</sup> In addition, cognitive decline, vertigo, ataxia, vision changes, and seizures have also been reported. The cause of large perivascular spaces is unclear. Regarding treatment, a waiting strategy may be best for asymptomatic patients, and surgical intervention may be best for those with cerebral edema to obtain pathological evidence and improve symptoms, but the selection and comparison of surgical methods are limited by the small number of cases.<sup>29</sup>

### **Risk Factors**

The risk factors associated with EPVSs include demographic characteristics, genetics, hypertension, and sleep duration and associated inflammation. Advancing age is significantly correlated with perivascular spaces and positively correlated with the severity of EPVSs, which may be an independent risk factor.<sup>5</sup> Age is more strongly correlated with EPVSs in the basal ganglia region than in the centrum semiovale.<sup>30</sup> Studies have shown that in healthy people and patients with Alzheimer's disease (AD), EPVSs are more common in men than in women,<sup>31</sup> especially in the white matter;<sup>32</sup> however, there is no hypothesis for this sex difference. The prevalence of EPVSs is much lower in Chinese patients than in white patients with TIA/ischemic stroke.<sup>33</sup> In addition, there may be differences in the classic distribution pattern of perivascular spaces in cerebral amyloid angiopathy (CAA).<sup>34</sup> Under the premise of uniform research methods, ethnic differences need to be further explored.

Vascular risk factors are key to understanding the association between EPVS and clinical diseases and hypertension plays an important role in it.<sup>35</sup> In the priming phase, chronic stress exposure initiates hypoxia-sensitive gene expression and molecular cascade. The release of inflammatory factors, including cytokines, inflammatory matrix metalloproteinases and cyclooxygenase-2, in turn, acts on the BBB inducing the expression of adhesion molecules in endothelial cells, thereby promoting leukocyte and platelet adhesion and microvascular obstruction.<sup>36–38</sup> It becomes an important hypothesis for the formation of EPVS. Yao et al<sup>39</sup> have proposed that hypertension may promote the development of EPVS in the whole brain, including BG, WM and hippocampus (HP). Further studies have shown that systolic blood pressure level is independently correlated with EPVS in BG, but not in WM.<sup>40,41</sup> The control of blood pressure may play an important role in EPVS.

Perivascular spaces play an important role in the removal of metabolic waste, and studies have shown that deep sleep promotes the metabolism of substances such as beta-amyloid protein. Poor sleep efficiency is independently correlated with the increase of BG-PVSs,<sup>42</sup> and the EPVS burden of individuals with a short sleep duration was significantly higher,<sup>43</sup> suggesting that sleep may be a risk factor for perivascular space enlargement.

	Perivascular Space	Lacune
Location	Common in lower one thirds of basal ganglia	Common in upper two thirds of basal ganglia
Shape	Round, oval, linear, etc. mostly smooth edge	Mostly wedge-shaped irregular edges
Size	Usually < 2 mm in diameter	The diameter is 3 ~ 15mm
Symmetry	General symmetry	Asymmetry
FLAIR	No high density signal ring around it.	Acute phase, high signal; In the non-acute stage, the central signal is low and the peripheral signal is thin.

Table I The Differences Between Perivascular Spaces and Lacunes

# EPVSs and Clinical Diseases

### EPVS is a Potential Marker of Cognitive Decline and Dementia

It has been recognized that cerebral small vessel diseases (CSVD) are associated with cognitive decline. Therefore, the role of EPVS, an emerging CSVD imaging marker, in cognitive impairment is a hot topic of current research (see in Table 2 and Table 3). The evidence has shown that EPVS is a potential marker of cognitive decline and dementia.<sup>44</sup> A recent community-based study suggested that the association between EPVS and cognitive decline and dementia was independent of other CSVD markers.<sup>44</sup> It has been reported that there is a negative correlation between EPVS counts and MoCA scores, wherein an increase in the number of EPVS is related to a decrease in the MoCA score, regardless of other CSVD markers and vascular factors.<sup>45</sup> A study involving 6135 person-years of follow-up demonstrated that participants with the highest degree of EPVS (more than 20 EPVSs in the white matter or a cribriform change in the basal ganglia) is related to incident dementia,<sup>46</sup> and EPVS in the basal ganglia region were significantly associated with vascular dementia.<sup>47</sup> In addition, studies have shown that severe EPVS at baseline experience is related to worsening of information processing, visuospatial testing and executive function.<sup>48</sup> No studies have shown the correlation of EPVS with memory impairment, even for EPVS in hippocampal regions.<sup>49,50</sup> A study with a follow-up period of up to 8 years showed no significant association between hippocampal EPVS load and baseline cognitive performance or dementia events.<sup>39</sup> Surprisingly, a study in elderly without dementia found that EPVS is associated with good memory performance, but the result should be interpreted with caution.<sup>51</sup>

There are also findings that point away from the association between EPVS and cognitive decline. A recent study in a large memory clinic population suggest that EPVS may not be used as a specific CSVD marker for cognitive impairment.<sup>52</sup> Besides, the relationship between EPVS and cognitive decline in patients with ischemic cerebral events has not been established.<sup>53,54</sup> Several articles support the theory that EPVS are associated with dementia, but it is not clear whether this relationship is causal or concomitant.<sup>24</sup>

Due to the widespread use of the 4-point scale method, the location and number of perivascular spaces are the main focus of current studies, but other traits, such as size and volume,<sup>55</sup> are also informative. For example, study that reported that the presence of LPVSs (>3 mm in diameter) was significantly associated with impaired information processing performance and an increased risk of vascular dementia has received attention.<sup>51</sup>

# EPVSs May Distinguish Cerebral Amyloid Angiopathy from Spontaneous Intracerebral Hemorrhage

CAA is one of the common causes of spontaneous intracerebral hemorrhage (ICH) which is characterized by strict cerebral hemorrhage and hypertensive arteriopathy (HA)-related ICH is more common in basal ganglia(BG) regions. Studies have shown that different MRI-visible EPVS patterns may be of significance in distinguishing the dominant cause of ICH. The prevalence of high-degree BG-EPVS may be associated with HA-ICH and EPVS in the central semiovale region (CSO) is related to CAA-related ICH.<sup>56</sup> CAA is characterized by extensive  $\beta$ -amyloid deposition that erodes cerebral arterioles and replaces smooth muscle, leading to extracellular degradation<sup>57</sup> and, ultimately, hemorrhage. The possible cause of the vascular accumulation of  $\beta$ -amyloid is the clearing of mechanical obstacles that affect the CSF outflow pathway and increase interstitial pressure, resulting in dilated perivascular space. A study further validated the associations between CSO-EPVS and pathologically confirmed sporadic CAA and Dutch-Type CAA; the relative volume of CSO-PVs in both groups was significantly higher than that in the non-CAA group and was not associated with bleeding.<sup>17</sup> 18F-florbetapir PET,<sup>58</sup> an emerging imaging test to detect the  $\beta$ -amyloid burden in the human brain, also provides supporting evidence.<sup>34,59,60</sup> The role of amyloid deposition in perivascular space enlargement needs to be further elucidated.

Failure to clear  $\beta$ -amyloid may also lead to increased  $\beta$ -amyloid accumulation in the parenchyma, and the association between perivascular space widening in the center of the semiovale and AD is also of concern. One study reported that a high degree of MRI-visible CSO-EPVSs independently predicted  $\beta$ -amyloid positivity in patients with AD-related cognitive impairment.<sup>60</sup> Patients with more than 20 EPVSs in the white matter area had a significantly higher risk of AD and related dementias than those with 11–20 EPVSs.<sup>61</sup> In addition to the clearance mechanism of brain metabolic waste,

Yang
et
al

### Table 2 Characteristics of Non-Dementic Studies Included in the Review

Study	Study Design	Geographic Region	Subject Characteristics	Sample Size	EPVS Locations	EPVS Assessment	Rating Scale	High Degree/ Threshold of EPVS	Age (mean)	F/M	Type of Scanner, MRI Sequence
Charidimou et al <sup>56</sup>	Prospective cohort	USA	ICH	452	CSO and BG	Count	4 points	>20	70.6	217/235	1.5T, T1, T2, FLAIR
Martinez- Ramirez et al <sup>17</sup>	Retrospective cohort	USA	CAA	117	CSO only	Volume	4 points	>20	73.6	38/25	1.5T, 3T, T2, T2*-GRE
Best et al <sup>86</sup>	Prospective cohort	UK	ICH in OACs	14/1386	CSO and BG	Count	4 points	>10	75.8	575/811	NA, TI, T2, FLAIR, T2*-GRE
Raposo et al <sup>59</sup>	Prospective cohort	France	ICH	38	CSO and BG	Count	5 points	>20	65.8	15/23	3T, T2, T2*-GRE, FLAIR
Tsai <sup>34</sup>	Prospective cohort	China	ICH	108	CSO and BG	Count	4 points	>20	66.9	37/71	3T, T1, T2, FLAIR
Park et al <sup>75</sup>	Retrospective cohort	Korea	PD	271	CSO and BG	Count	5 points	>20	66.6	1	3T, T2, FLAIR
Fang et al <sup>72</sup>	Prospective cohort	China	PD and HCs	343	CSO and BG and MC	Count	4 points / binary	>20	60.6	122/221	1.5T or 3T, T2
McKnight et al <sup>87</sup>	Retrospective cohort	USA	PD and ET	181	The PVS of the medullary veins	Volume	ALPS- index	1	63.4	63/118	3T, TI, T2
Chung et al <sup>88</sup>	Retrospective cohort	Korea	PD	248	BG only	Count	4 points	>10	68.88	130/118	3T, T2, T2*-GRE, FLAIR
Lau et al <sup>89</sup>	Prospective cohort	UK and China	TIA/ischemic stroke	2002	CSO and BG	Count	<11/11- 20/>20	>20	68.5	881/1121	1.5T/3T, NA
Liang et al <sup>71</sup>	Retrospective cohort	China	TIA/ischemic stroke	648	CSO and BG	Count	4 points	1	65.8	263/385	1.5T, T1, T2, FLAIR
Song et al <sup>33</sup>	Retrospective cohort	China	lschemic stroke	494	CSO and BG	Count	5 points	>20	66.4	207/287	3T, T1, T2, FLAIR
Wang et al <sup>68</sup>	Prospective cohort	China	General population	161	CSO and BG	Quantitative measures	5 points	1	60.4	89/72	3T, T1, T2, FLAIR
Potter et al <sup>67</sup>	Prospective cohort	UK	Acute stroke	298	CSO and BG	Count	5 points	1	68	1	I.5T TI, T2, FLAIR, T2*-GRE
Aribisala et al <sup>70</sup>	Retrospective cohort	UK	CSVD	866	CSO and BG and HP	NA	NA	1	73	NA	1.5T, T1, T2, FLAIR, T2*-GRE
Rouhl et al <sup>69</sup>	Prospective cohort	Netherlands	CSVD	163	CSO and BG and MC	Count	3 points	1	63.9	63/100	1.5T, T1, T2, FLAIR
Conforti et al <sup>77</sup>	Retrospective cohort	Italy	MS	37	CSO and BG and MC and HP	Volume	1	1	42.7	25/12	3T, TI, T2, FLAIR, etc
Etemadifar et al <sup>78</sup>	A case- control study	Italy	MS	73/73	CSO and BG and MC	Shape, size	1	1	32.3	55/18	1.5T, T1, T2, FLAIR,
Wuerfel et al <sup>79</sup>	A case- control study	Germany	MS	45	1	Volume	/	1	39.8	23/22	1.5T, T1, T2, FLAIR,

Study	Participation	Study Design	Geographic Region	Sample Size	EPVS Locations	EPVS Assessment	Rating Scale	Age (mean)	F/M	Type of Scanner MRI Sequence	Cognitive Evaluation Tool	Congnitive Domain
Hilal et al <sup>90</sup>	General population	Meta analysis	Germany	3575	BG and CSO and HP and MC	Count	The Rotterdam- Graz EPVS	68.3	1808/ 1767	NA, TI, T2, FLAIR	MMSE and G-factor	Visuomotor speed(BG) / memory domain (Hp)
Ding et al <sup>51</sup>	General population	Prospective cohort	USA	2612	BG and CSO	Count	>3 mm	74.6	1542	1.5T, T1, T2, FLAIR	Verbal memory, processing speed, and executive function	Information processing speed
Javierre- Petit et al <sup>20</sup>	General population	Prospective cohort	USA	654	Brain hemi- sphere	Count and shape	3-point scale	90.1	180/ 474	ЗТ	MMSE	Visuospatial abilities, semantic memory
Zhu et al <sup>46</sup>	General population	Prospective cohort	France	1778	BG and CSO	Count		72.4	1081/ 691	1.5T, T1, T2,	MMSE and ISTet al DSM-IV criteria	Verbal fluency and psychomotor speed
Libecap et al <sup>45</sup>	General population	Cross- sectional	USA	110	CAO, BG, HP and MC	Counts	Numbers	/	46/64	3T, TI, FLAIR	MoCA	1
Hurford et al <sup>54</sup>	Patients with ischaemic stroke and TIA	Prospective cohort	UK	246	BG and CSO	Count	4 points	62	0/  36	1.5T, T1, T2, FLAIR, T2*-GRE	NART and seven cognitive domains	None
Yao et al <sup>39</sup>	General population	Prospective cohort	France	1818	HP	Count	3 points	72.46	1112/ 706	1.5T, T1, T2, FLAIR	MMSE and IST, et al	None
Francesco et al <sup>53</sup>	Patients with ischaemic stroke and TIA	Retrospective cohort	Italy	430	BG and CSO	Count	4 points	64.7	54/ 276	NA, TI, T2, FLAIR	MMSE	NG
Philip et al <sup>55</sup>	Patients with lacunar stroke syndrome	Prospective cohort	UK	120	BG and CSO and MC	Count and volume	4 points	70	42/78	1.5T, T1, T2, FLAIR	Standardized tests	None
Passiak et al <sup>48</sup>	General population	Cross- sectionally	USA	327	BG	Count	1		34/  93	1.5T, T1, T2, FLAIR	The California Verbal Learning Test–Second Edition, the Biber Figure Learning Test, DKEFS Test, Letter-Number Switching Test	Multiple information processing and executive function performances
Joan et al <sup>49</sup>	Patients with hypertension	Prospective cohort	Spain	723	HP and MC	Count	/	64	355/ 368	1.5T, T1, T2, FLAIR	Dementia Rating Scale-2,	
Matthew et al <sup>44</sup>	General population	Prospective cohort	Australia	414	BG and CSO	Count	/	79.8	218/ 196	3T, TI, T2, FLAIR	MMSE	Verbal reasoning (HP)

Table 3 Characteristics of Studies of Cognition Decline and Dementia Included in the Review

198

(Continued)

### Table 3 (Continued).

Study	Participation	Study Design	Geographic Region	Sample Size	EPVS Locations	EPVS Assessment	Rating Scale	Age (mean)	F/M	Type of Scanner MRI Sequence	Cognitive Evaluation Tool	Congnitive Domain
Sim J et al <sup>50</sup>	General population	Prospective cohort	Italy	109	HP	Count	5-point	65.2	52/57	3T, T I, T2, FLAIR, T2*-GRE	MMSE, ADAS-Cog, Montreal Cognitive Assessment	None
Ciampa et al <sup>63</sup>	Patients with AD cognitively unimpaired	Retrospective cohort	Switzerland	680	BG and CSO	Count	4 points	59.95	220/ 460	3T, TI- TFE, T2- FLAIR	/	1
Kim at al <sup>60</sup>	Patients with AD- related cognitive impairment	Retrospective cohort	Korea	44	BG and CSO	Count	4 points	73.35	88/56	3T, T I, T2, FLAIR	Clinical Dementia Rating Scale– Sum of Boxes score, MMSE, et al	1
Vilor- Tejedor et al <sup>62</sup>	Patients with AD cognitively unimpaired	Retrospective cohort	Spain	322	BG and CSO	Count	4 points	60.7	204/ 118	3T, T I, T2, FLAIR	/	1
Banerjee et al <sup>61</sup>	Patients with cognitive impairment	Prospective cohort	UK	226	BG and CSO	Count	4 points	72.1	128/ 98	3T, T1, T2, T2*GRE, FLAIR	NINCDS-ADRDA	/

Notes: Seven cognitive domains: current intellectual functioning, verbal and visual memory, nominal, perceptual, frontal executive and speed and attention functions.

Abbreviations: CSO, centrum semiovale; BG, basal ganglia; HP, hippocampus; MC, mesencephalon; CAA, cerebral amyloid angiopathy; HA, hypertensive arteriopathy; ICH, Spontaneous intracerebral hemorrhage; MMSE, Mini-Mental State Examination; G-factor, general fluid cognitive ability factor; IST, the Isaacs Set; NART, National Adult Reading Test; ADAS-Cog, The Alzheimer's Disease Assessment Scale-Cognitive Subscale; PD, Parkinson disease; ET, essential tremor; TIA, transient ischemic attack; CSVD, cerebral small vessel disease.

some scholars have also elaborated on the relationship between EPVSs and AD from the perspective of tau pathophysiology, neurodegeneration, and synaptic dysfunction<sup>62</sup> or AD gene susceptibility.<sup>63</sup> Some studies have indicated that  $\beta$ amyloidosis and EPVSs in patients with AD are not associated with PET findings.<sup>60</sup>

### The Influence of Other Markers on the Assessment of EPVSs Should Not Be Ignored

The interaction between EPVSs and other CSVD markers is complex, and their role in cognitive impairment is widely debated. It is believed that EPVSs, white matter lesions, and lacunae can be explained by arteriolosclerosis-related outcomes, such as increased cortical arterial pulsatility or hypoperfusion.<sup>64</sup> But that does not mean that their clinical effects are the same, for example, Philip et al highlighted that the relationship between EPVS and cognitive decline, possibly due to the presence of lacunae, is overestimated.<sup>55</sup>

EPVS is close related to markers of CSVDs, such as WMHs, lacunae, and cerebral microbleeds. It is generally believed that WMH is a manifestation of white matter degradation and metabolic waste deposition, as well as an active state of the colloid lymphatic clearance mechanism, which is widely associated with other markers.<sup>65</sup> Lacunae are small infarcts with diameters of 2–20 mm, and BG-PVSs have been reported to be closely related to lacunae.<sup>66,67</sup> Cerebral microbleeds, typically 1–10 mm in diameter, are characterized by hemosiderin deposition. EPVSs are non-bleeding markers with diameters of less than 3 mm. They run along blood vessels anatomically, and it is not unexpected that they are affected by hypertensive damage, especially in the basal ganglions. A study on computational measures, including volume, count, size, length, width, and linearity, demonstrated that BG-EPVS features were related to most CSVD imaging markers.<sup>68</sup> Similar differences have been found in previous literature in patients with ischemic stroke.<sup>31</sup>

The inflammatory mechanism is an important hypothesis for understanding the formation of CSVD, and there is also a close association between EPVS and inflammatory factors reported in existing studies. A study by Rouhl et al<sup>69</sup> found that a higher degree of BG-EPVS was independently related to neopterin concentrations, which is a marker of activated monocytes/macrophages. Aribisala et al<sup>70</sup> demonstrated that MRI-visible PVSs are weakly associated with circulating inflammatory markers, such as C-reactive protein (CRP) and interleukin-6 (IL-6)). These results are consistent with the hypothesis that inflammation affects CSVD by affecting small perforated arterioles. Longitudinal studies for determining whether inflammatory modulators can prevent small vessel disease are needed.

# Perivascular Space May Be a Prognostic Indicator of Poor Ischemic Cerebrovascular Disease

EPVSs may serve as early prognostic markers of poor health-related quality of life in patients with mild to moderate acute ischemic stroke.<sup>71</sup> A study involving two independent prospective cohorts from UK and China, predominantly comprising patients with transient ischemic attack (TIA)/ischemic stroke, indicated that BG-EPVS but not CSO-EPVS is a prognostic marker of stroke and death, independent of other neuroimaging markers of SVD.<sup>71</sup> Multivariate analysis showed that patients with >20 BG-EPVSs showed a 1.8-fold increase in the risk of recurrent ischemic stroke. It should be noted that significant ethnic differences in the prevalence of EPVSs exist, and more prospective multicenter studies are needed to confirm them.

### EPVSs are Associated with the Severity of Parkinson's Disease

Parkinson's disease (PD), a neurodegenerative disorder, is also of concern in relation to dilated perivascular space. EPVSs may be valuable markers of PD progression.<sup>72</sup> Increased BBB permeability in the striatum of the brain<sup>73</sup> and the deposition of abnormal proteins such as  $\alpha$ - synuclein<sup>74</sup> may lead to the formation of enlarged perivascular spaces in patients with PD. Yi et al found that a high degree of BG-EPVSs was associated with a higher movement disorder score, while a low degree of BG-EPVSs was more common during the early stage of the disease.<sup>72</sup> In addition, EPVSs may play an important role in predicting cognitive decline in patients with PD<sup>75</sup> and may be associated with specific higher neurological symptoms, such as the speed of olfactory and general cognitive processing.<sup>72</sup> However, the type and location of abnormal protein deposition in PD and its role in disease progression remain to be clarified.

### The Role of Perivascular Space Enlargement in Multiple Sclerosis is Unclear

PVSs clear abnormal metabolites and are considered to be the intersection of nerves, blood vessels, and immunity.<sup>4</sup> According to a meta-analysis published in 2020 on EPVSs and multiple sclerosis (MS),<sup>76</sup> there is no conclusive evidence that EPVSs have diagnostic and prognostic value for MS. However, several studies have reported a significant increase in the number<sup>77–79</sup> and volume<sup>79</sup> of PVSs in MS patients relative to the healthy population. This may indicate impaired central nervous system fluid drainage and/or excessive fluid leakage from the vasculature.<sup>80</sup> Since most of the included studies were retrospective, it is difficult to determine whether EPVS is an accompanying feature or a risk factor. Compared with the number of EPVSs that may reflect cognitive decline, the diameter may better reflect the increase of local immune cells.

### EPVSs are Associated with a Variety of Diseases

In addition to the diseases mentioned above, some diseases have been less studied but are relevant. A study<sup>81</sup> of Huntington's disease and the perivascular space reflected the burden of perivascular spaces by measuring the volume of EPVS and showed that a greater number of PVSs was associated with higher severity of the disease. More importantly, because impaired BBB and the glial lymphatic system may affect the efficacy of intrathecal injections, EPVS, which are closely related to these factors, are expected to be important indicators for assessing treatment eligibility. A study on epilepsy<sup>82</sup> focused on conventional traits such as location or number but also on the asymmetrical distribution of EPVSs and found that the largest asymmetrical region of perivascular spaces may help to locate or confirm the onset of seizures. The relationship between EPVS and systemic lupus erythematosus<sup>83</sup> validated the inflammatory sensitivity of CSO-EPVS relative to the basal ganglia region. Studies on aneurysmal subarachnoid hemorrhage<sup>84</sup> and glioma infiltration<sup>85</sup> also provide valuable insights that improve our understanding of the pathophysiological process of EPVS.

# Discussion

EPVS is closely related to a variety of clinical diseases and is a promising potential indicator of cognitive impairment, disease course, and prognosis. However, it is worth noting that there is great heterogeneity among research methods. Therefore, researchers should aim for unification and standardization of research methods in the future. Additionally, some previous studies did not investigate the role of other CSVD in their evaluation of EPVS; thus, more systematic work is needed to further confirm this conclusion.

# Conclusions

In this review, we have summarized the clinical consequences, anatomy, risk factors, and imaging characteristics of EPVS. We identified several studies showing that EPVS have strong clinical significance. However, most studies on EPVS rely on artificial vision scales with limitations such as dependence on vision, low accuracy, limited scope, and difficulty responding to changes during long-term follow-up. Automated and reproducible methods relying on computerized systems are expected to be used more often in the future. Given the possible clinical consequences of EPVSs, more studies are needed to explore this underexplored area.

# Disclosure

The authors report no conflicts of interest in this work. Funded by Qingdao University of Science and Technology (number, WST 2021020) and the Affiliated Hospital of Qingdao University (number, X2021010).

# References

<sup>1.</sup> Kwee RM, Kwee TC. Virchow-Robin spaces at MR imaging. Radiographics. 2007;27:1071-1086.

<sup>2.</sup> Groeschel S, Chong WK, Surtees R, Hanefeld F. Virchow-Robin spaces on magnetic resonance images: normative data, their dilatation, and a review of the literature. *Neuroradiology*. 2006;48:745–754. doi:10.1007/s00234-006-0112-1

Carare RO, Bernardes-Silva M, Newman TA, et al. Solutes, but not cells, drain from the brain parenchyma along basement membranes of capillaries and arteries: significance for cerebral amyloid angiopathy and neuroimmunology. *Neuropathol Appl Neurobiol*. 2008;34:131–144. doi:10.1111/ j.1365-2990.2007.00926.x

- 4. Troili F, Cipollini V, Moci M, et al. Perivascular unit: this must be the place. The anatomical crossroad between the immune, vascular and nervous system. Front Neuroanatomy. 2020;14:17.
- 5. Heier LA, Bauer CJ, Schwartz L, Zimmerman RD, Morgello S, Deck MD. Large Virchow-Robin spaces: MR-clinical correlation. AJNR Am J Neuroradiol. 1989;10:929–936.
- Patankar TF, Mitra D, Varma A, Snowden J, Neary D, Jackson A. Dilatation of the Virchow-Robin space is a sensitive indicator of cerebral microvascular disease: study in elderly patients with dementia. AJNR Am J Neuroradiol. 2005;26:1512–1520.
- 7. Rouhl RP, van Oostenbrugge RJ, Knottnerus IL, Staals JE, Lodder J. Virchow-Robin spaces relate to cerebral small vessel disease severity. *Journal of Neurology*. 2008;255:692–696. doi:10.1007/s00415-008-0777-y
- Zhu YC, Tzourio C, Soumaré A, Mazoyer B, Dufouil C, Chabriat H. Severity of dilated Virchow-Robin spaces is associated with age, blood pressure, and MRI markers of small vessel disease: a population-based study. *Stroke*. 2010;41:2483–2490. doi:10.1161/STROKEAHA.110.591586
- 9. Maclullich AM, Wardlaw JM, Ferguson KJ, Starr JM, Seckl JR, Deary IJ. Enlarged perivascular spaces are associated with cognitive function in healthy elderly men. *J Neurol Neurosurg Psychiatry*. 2004;75:1519–1523. doi:10.1136/jnnp.2003.030858
- Mourad FH, Barada KA, Bou Rached NA, Khoury CI, Saadé NE, Nassar CF. Inhibitory effect of experimental colitis on fluid absorption in rat jejunum: role of the enteric nervous system, VIP, and nitric oxide. Am J Physiol Gastrointest Liver Physiol. 2006;290:G262–8. doi:10.1152/ ajpgi.00271.2005
- 11. Zhang ET, Inman CB, Weller RO. Interrelationships of the pia mater and the perivascular (Virchow-Robin) spaces in the human cerebrum. *J Anat.* 1990;170:111–123.
- 12. Pollock H, Hutchings M, Weller RO, Zhang ET. Perivascular spaces in the basal ganglia of the human brain: their relationship to lacunes. *J Anat.* 1997;191(Pt 3):337–346. doi:10.1046/j.1469-7580.1997.19130337.x
- Bouvy WH, Biessels GJ, Kuijf HJ, Kappelle LJ, Luijten PR, Zwanenburg JJ. Visualization of perivascular spaces and perforating arteries with 7 T magnetic resonance imaging. *Investigative Radiology*. 2014;49:307–313. doi:10.1097/RLI.00000000000027
- Esiri MM, Gay D. Immunological and neuropathological significance of the Virchow-Robin space. J Neurol Sci. 1990;100:3–8. doi:10.1016/0022-510X(90)90004-7
- 15. van Swieten JC, van den Hout JH, van Ketel BA, Hijdra A, Wokke JH, van Gijn J. Periventricular lesions in the white matter on magnetic resonance imaging in the elderly. A morphometric correlation with arteriolosclerosis and dilated perivascular spaces. *Brain*. 1991;114(Pt 2):761–774. doi:10.1093/brain/114.2.761
- 16. van Veluw SJ, Biessels GJ, Bouvy WH, et al. Cerebral amyloid angiopathy severity is linked to dilation of juxtacortical perivascular spaces. J Cereb Blood Flow Metab. 2016;36:576–580. doi:10.1177/0271678X15620434
- 17. Martinez-Ramirez S, van Rooden S, Charidimou A, et al. Perivascular spaces volume in sporadic and hereditary (Dutch-Type) cerebral amyloid angiopathy. *Stroke*. 2018;49:1913–1919. doi:10.1161/STROKEAHA.118.021137
- 18. Kress BT, Iliff JJ, Xia M, et al. Impairment of paravascular clearance pathways in the aging brain. Ann Neurol. 2014;76:845-861. doi:10.1002/ ana.24271
- 19. Zeng Q, Li K, Luo X, et al. The association of enlarged perivascular space with microglia-related inflammation and Alzheimer's pathology in cognitively normal elderly. *Neurobiology of Disease*. 2022;170:105755. doi:10.1016/j.nbd.2022.105755
- 20. Javierre-Petit C, Schneider JA, Kapasi A, et al. Neuropathologic and cognitive correlates of enlarged perivascular spaces in a community-based cohort of older adults. *Stroke*. 2020;51:2825–2833. doi:10.1161/STROKEAHA.120.029388
- 21. Riba-Llena I, Jiménez-Balado J, Castañé X, et al. Arterial stiffness is associated with basal ganglia enlarged perivascular spaces and cerebral small vessel disease load. *Stroke*. 2018;49:1279–1281. doi:10.1161/STROKEAHA.118.020163
- 22. Mitchell GF. Effects of central arterial aging on the structure and function of the peripheral vasculature: implications for end-organ damage. J Appl Physiol. 2008;105:1652–1660. doi:10.1152/japplphysiol.90549.2008
- Rivera-Rivera LA, Schubert T, Turski P, et al. Changes in intracranial venous blood flow and pulsatility in Alzheimer's disease: a 4D flow MRI study. J Cereb Blood Flow Metab. 2017;37:2149–2158. doi:10.1177/0271678X16661340
- Bown CW, Carare RO, Schrag MS, Jefferson AL. Physiology and clinical relevance of enlarged perivascular spaces in the aging brain. *Neurology*. 2021;98:107–117. doi:10.1212/WNL.000000000013077
- 25. Wardlaw JM, Smith EE, Biessels GJ, et al. Neuroimaging standards for research into small vessel disease and its contribution to ageing and neurodegeneration. *The Lancet Neurology*. 2013;12(8):822–838. doi:10.1016/S1474-4422(13)70124-8
- 26. Potter GM, Chappell FM, Morris Z, Wardlaw JM. Cerebral perivascular spaces visible on magnetic resonance imaging: development of a qualitative rating scale and its observer reliability. *Cerebrovascular Diseases (Basel, Switzerland)*. 2015;39:224–231. doi:10.1159/000375153
- 27. Dubost F, Yilmaz P, Adams H, et al. Enlarged perivascular spaces in brain MRI: automated quantification in four regions. *NeuroImage*. 2019;185:534–544. doi:10.1016/j.neuroimage.2018.10.026
- 28. Salzman KL, Osborn AG, House P, et al. Giant tumefactive perivascular spaces. AJNR Am J Neuroradiol. 2005;26:298-305.
- 29. Al Abdulsalam H, Alatar AA, Elwatidy S. Giant tumefactive perivascular spaces: a case report and literature review. *World Neurosurgery*. 2018;112:201–204. doi:10.1016/j.wneu.2018.01.144
- 30. Charidimou A, Meegahage R, Fox Z, et al. Enlarged perivascular spaces as a marker of underlying arteriopathy in intracerebral haemorrhage: a multicentre MRI cohort study. *J Neurol Neurosurg Psychiatry*. 2013;84:624–629. doi:10.1136/jnnp-2012-304434
- 31. Zhang C, Chen Q, Wang Y, et al. Risk factors of dilated Virchow-Robin spaces are different in various brain regions. *PLoS One*. 2014;9:e105505. doi:10.1371/journal.pone.0105505
- 32. Ramirez J, Berezuk C, McNeely AA, Scott CJ, Gao F, Black SE. Visible Virchow-robin spaces on magnetic resonance imaging of Alzheimer's disease patients and normal elderly from the Sunnybrook dementia study. J Alzheimer's Dis. 2015;43:415–424. doi:10.3233/JAD-132528
- 33. Song Q, Cheng Y, Wang Y, Liu J, Wei C, Liu M. Enlarged perivascular spaces and hemorrhagic transformation after acute ischemic stroke. Annals of Translational Medicine. 2021;9:1126. doi:10.21037/atm-21-1276
- 34. Tsai HH, Pasi M, Tsai LK, et al. Centrum semiovale perivascular space and amyloid deposition in spontaneous intracerebral hemorrhage. *Stroke*. 2021;52:2356–2362. doi:10.1161/STROKEAHA.120.032139
- 35. Liu Y, Dong YH, Lyu PY, Chen WH, Li R. Hypertension-induced cerebral small vessel disease leading to cognitive impairment. *Chinese Medical Journal*. 2018;131:615–619. doi:10.4103/0366-6999.226069

- 36. Rosenberg GA. Extracellular matrix inflammation in vascular cognitive impairment and dementia. Clinical Science (London, England, 1979;2017 (131):425-437.
- 37. Iadecola C. The pathobiology of vascular dementia. Neuron. 2013;80:844-866. doi:10.1016/j.neuron.2013.10.008
- 38. Wallin A, Ohrfelt A, Bjerke M. Characteristic clinical presentation and CSF biomarker pattern in cerebral small vessel disease. J Neurol Sci. 2012;322:192-196. doi:10.1016/j.jns.2012.07.068
- 39. Yao M, Zhu YC, Soumaré A, et al. Hippocampal perivascular spaces are related to aging and blood pressure but not to cognition. Neurobiology of Aging. 2014;35:2118-2125.
- 40. Yang S, Yuan J, Zhang X, et al. Higher ambulatory systolic blood pressure independently associated with enlarged perivascular spaces in basal ganglia. Neurol Res. 2017;39:787-794. doi:10.1080/01616412.2017.1324552
- 41. Yang S, Qin W, Yang L, et al. The relationship between ambulatory blood pressure variability and enlarged perivascular spaces: a cross-sectional study. BMJ open. 2017;7:e015719. doi:10.1136/bmjopen-2016-015719
- 42. Del Brutto OH, Mera RM, Del Brutto VJ, Castillo PR. Enlarged basal ganglia perivascular spaces and sleep parameters. A population-based study. Clinical Neurology and Neurosurgery. 2019;182:53-57. doi:10.1016/j.clineuro.2019.05.002
- 43. Opel RA, Christy A, Boespflug EL, et al. Effects of traumatic brain injury on sleep and enlarged perivascular spaces. J Cereb Blood Flow Metab. 2019;39:2258-2267. doi:10.1177/0271678X18791632
- 44. Paradise M, Crawford JD, Lam BCP, et al. Association of dilated perivascular spaces with cognitive decline and incident dementia. Neurology. 2021;96:e1501-e11. doi:10.1212/WNL.000000000011537
- 45. Libecap TJ, Zachariou V, Bauer CE, et al. Enlarged perivascular spaces are negatively associated with Montreal cognitive assessment scores in older adults. Front Neurol. 2022;13:888511. doi:10.3389/fneur.2022.888511
- 46. Zhu YC, Dufouil C, Soumaré A, Mazoyer B, Chabriat H, Tzourio C. High degree of dilated Virchow-Robin spaces on MRI is associated with increased risk of dementia. J Alzheimer's Dis. 2010;22:663-672. doi:10.3233/JAD-2010-100378
- 47. Smeijer D, Ikram MK, Hilal S. Enlarged perivascular spaces and dementia: a systematic review. J Alzheimer's Dis. 2019;72:247-256. doi:10.3233/ JAD-190527
- 48. Passiak BS, Liu D, Kresge HA, et al. Perivascular spaces contribute to cognition beyond other small vessel disease markers. Neurology. 2019;92: e1309-e21. doi:10.1212/WNL.000000000007124
- 49. Jiménez-Balado J, Riba-Llena I, Garde E, et al. Prevalence of hippocampal enlarged perivascular spaces in a sample of patients with hypertension and their relation with vascular risk factors and cognitive function. J Neurol Neurosurg Psychiatry. 2018;89:651-656. doi:10.1136/jnnp-2017-316724
- 50. Sim JE, Park MS, Shin HY, et al. Correlation between hippocampal enlarged perivascular spaces and cognition in non-dementic elderly population. Front Neurol. 2020;11:542511. doi:10.3389/fneur.2020.542511
- 51. Ding J, Sigurðsson S, Jónsson PV, et al. Large perivascular spaces visible on magnetic resonance imaging, cerebral small vessel disease progression, and risk of dementia: the age, gene/environment susceptibility-reykjavik study. JAMA Neurology. 2017;74:1105–1112. doi:10.1001/ jamaneurol.2017.1397
- 52. Choe YM, Baek H, Choi HJ, et al. Association between enlarged perivascular spaces and cognition in a memory clinic population. Neurology. 2022;99:e1414-e1421. doi:10.1212/WNL.000000000200910
- 53. Arba F, Quinn TJ, Hankey GJ, et al. Enlarged perivascular spaces and cognitive impairment after stroke and transient ischemic attack. International Journal of Stroke: Official Journal of the International Stroke Society. 2018;13:47–56. doi:10.1177/1747493016666091
- 54. Hurford R, Charidimou A, Fox Z, Cipolotti L, Jager R, Werring DJ. MRI-visible perivascular spaces: relationship to cognition and small vessel disease MRI markers in ischaemic stroke and TIA. J Neurol Neurosurg Psychiatry. 2014;85:522-525. doi:10.1136/jnnp-2013-305815
- 55. Benjamin P, Trippier S, Lawrence AJ, et al. Lacunar infarcts, but not perivascular spaces, are predictors of cognitive decline in cerebral small-vessel disease. Stroke. 2018;49:586-593. doi:10.1161/STROKEAHA.117.017526
- 56. Charidimou A, Boulouis G, Pasi M, et al. MRI-visible perivascular spaces in cerebral amyloid angiopathy and hypertensive arteriopathy. Neurology. 2017;88:1157-1164. doi:10.1212/WNL.00000000003746
- 57. Damodarasamy M, Vernon RB, Pathan JL, et al. The microvascular extracellular matrix in brains with Alzheimer's disease neuropathologic change (ADNC) and cerebral amyloid angiopathy (CAA). Fluids Barriers CNS. 2020;17:60. doi:10.1186/s12987-020-00219-y
- 58. Hutton C, Declerck J, Mintun MA, Pontecorvo MJ, Devous MD, Joshi AD. Quantification of 18F-florbetapir PET: comparison of two analysis methods. Eur J Nucl Med Mol Imaging. 2015;42:725-732. doi:10.1007/s00259-015-2988-7
- 59. Raposo N, Planton M, Payoux P, et al. Enlarged perivascular spaces and florbetapir uptake in patients with intracerebral hemorrhage. Eur J Nucl Med Mol Imaging. 2019;46:2339-2347. doi:10.1007/s00259-019-04441-1
- 60. Kim HJ, Cho H, Park M, et al. MRI-visible perivascular spaces in the centrum semiovale are associated with brain amyloid deposition in patients with Alzheimer disease-related cognitive impairment. AJNR Am J Neuroradiol. 2021;42:1231–1238. doi:10.3174/ajnr.A7155
- 61. Banerjee G, Kim HJ, Fox Z, et al. MRI-visible perivascular space location is associated with Alzheimer's disease independently of amyloid burden. Brain. 2017;140:1107-1116. doi:10.1093/brain/awx003
- 62. Vilor-Tejedor N, Ciampa I, Operto G, et al. Perivascular spaces are associated with tau pathophysiology and synaptic dysfunction in early Alzheimer's continuum. Alzheimer Res Therap. 2021;13:135. doi:10.1186/s13195-021-00878-5
- 63. Ciampa I, Operto G, Falcon C, et al. Genetic predisposition to Alzheimer's disease is associated with enlargement of perivascular spaces in centrum semiovale region. Genes. 2021;12:825. doi:10.3390/genes12060825
- 64. Fazekas F, Kleinert R, Offenbacher H, et al. The morphologic correlate of incidental punctate white matter hyperintensities on MR images. AJNR Am J Neuroradiol. 1991;12:915-921.
- 65. Huang P, Zhang R, Jiaerken Y, et al. Deep white matter hyperintensity is associated with the dilation of perivascular space. J Cereb Blood Flow Metab. 2021;41:2370-2380. doi:10.1177/0271678X211002279
- 66. Zhu YC, Dufouil C, Mazoyer B, et al. Frequency and location of dilated Virchow-Robin spaces in elderly people: a population-based 3D MR imaging study. AJNR Am J Neuroradiol. 2011;32:709-713. doi:10.3174/ajnr.A2366
- 67. Potter GM, Doubal FN, Jackson CA, et al. Enlarged perivascular spaces and cerebral small vessel disease. International Journal of Stroke: Official Journal of the International Stroke Society. 2015;10:376-381. doi:10.1111/ijs.12054

866

- Wang S, Huang P, Zhang R, et al. Quantity and morphology of perivascular spaces: associations with vascular risk factors and cerebral small vessel disease. Journal of Magnetic Resonance Imaging; JMRI. 2021;54:1326–1336. doi:10.1002/jmri.27702
- Rouhl RP, Damoiseaux JG, Lodder J, et al. Vascular inflammation in cerebral small vessel disease. *Neurobiology of Aging*. 2012;33:1800–1806. doi:10.1016/j.neurobiolaging.2011.04.008
- Aribisala BS, Wiseman S, Morris Z, et al. Circulating inflammatory markers are associated with magnetic resonance imaging-visible perivascular spaces but not directly with white matter hyperintensities. *Stroke*. 2014;45:605–607. doi:10.1161/STROKEAHA.113.004059
- Liang Y, Deng M, Chen YK, et al. Enlarged perivascular spaces are associated with health-related quality of life in patients with acute ischemic stroke. CNS Neurosci Ther. 2017;23:973–979. doi:10.1111/cns.12766
- 72. Fang Y, Gu LY, Tian J, et al. MRI-visible perivascular spaces are associated with cerebrospinal fluid biomarkers in Parkinson's disease. *Aging*. 2020;12:25805–25818. doi:10.18632/aging.104200
- 73. Gray MT, Woulfe JM. Striatal blood-brain barrier permeability in Parkinson's disease. J Cereb Blood Flow Metab. 2015;35:747–750. doi:10.1038/ jcbfm.2015.32
- 74. Zou W, Pu T, Feng W, et al. Blocking meningeal lymphatic drainage aggravates Parkinson's disease-like pathology in mice overexpressing mutated α-synuclein. *Translational Neurodegeneration*. 2019;8:7. doi:10.1186/s40035-019-0147-y
- 75. Park YW, Shin NY, Chung SJ, et al. Magnetic resonance imaging-visible perivascular spaces in basal ganglia predict cognitive decline in Parkinson's disease. Mov Disord. 2019;34:1672–1679. doi:10.1002/mds.27798
- Granberg T, Moridi T, Brand JS, et al. Enlarged perivascular spaces in multiple sclerosis on magnetic resonance imaging: a systematic review and meta-analysis. *Journal of Neurology*. 2020;267:3199–3212. doi:10.1007/s00415-020-09971-5
- 77. Conforti R, Cirillo M, Saturnino PP, et al. Dilated Virchow-Robin spaces and multiple sclerosis: 3 T magnetic resonance study. La Radiologia medica. 2014;119:408–414. doi:10.1007/s11547-013-0357-9
- Etemadifar M, Hekmatnia A, Tayari N, et al. Features of Virchow-Robin spaces in newly diagnosed multiple sclerosis patients. *European Journal of Radiology*. 2011;80:e104–8. doi:10.1016/j.ejrad.2010.05.018
- Wuerfel J, Haertle M, Waiczies H, et al. Perivascular spaces--MRI marker of inflammatory activity in the brain? *Brain*. 2008;131:2332–2340. doi:10.1093/brain/awn171
- Wardlaw JM, Doubal F, Armitage P, et al. Lacunar stroke is associated with diffuse blood-brain barrier dysfunction. Ann Neurol. 2009;65:194–202. doi:10.1002/ana.21549
- Chan ST, Mercaldo ND, Ravina B, Hersch SM, Rosas HD. Association of dilated perivascular spaces and disease severity in patients with Huntington disease. *Neurology*. 2021;96:e890–e4. doi:10.1212/WNL.000000000011121
- Feldman RE, Rutland JW, Fields MC, et al. Quantification of perivascular spaces at 7T: a potential MRI biomarker for epilepsy. Seizure. 2018;54:11–18. doi:10.1016/j.seizure.2017.11.004
- Miyata M, Kakeda S, Iwata S, et al. Enlarged perivascular spaces are associated with the disease activity in systemic lupus erythematosus. Sci Rep. 2017;7:12566. doi:10.1038/s41598-017-12966-4
- Kim J, Joo B, Kim JW, et al. Aggravation of enlarged perivascular spaces in the centrum semiovale of patients with aneurysmal subarachnoid hemorrhage. *Clinical Neuroradiology*. 2021;2021:1–9.
- Pacioni S, D'Alessandris QG, Buccarelli M, et al. Brain invasion along perivascular spaces by glioma cells: relationship with blood-brain barrier. Cancers. 2019;12:18. doi:10.3390/cancers12010018
- Best JG, Barbato C, Ambler G, et al. Association of enlarged perivascular spaces and anticoagulant-related intracranial hemorrhage. *Neurology*. 2020;95:e2192–e9. doi:10.1212/WNL.000000000010788
- McKnight CD, Trujillo P, Lopez AM, et al. Diffusion along perivascular spaces reveals evidence supportive of glymphatic function impairment in Parkinson disease. *Parkinsonism Relat Disord*. 2021;89:98–104. doi:10.1016/j.parkreldis.2021.06.004
- Chung SJ, Yoo HS, Shin NY, et al. Perivascular spaces in the basal ganglia and long-term motor prognosis in newly diagnosed Parkinson disease. *Neurology*. 2021;96:e2121–e31. doi:10.1212/WNL.000000000011797
- Lau KK, Li L, Lovelock CE, et al. Clinical correlates, ethnic differences, and prognostic implications of perivascular spaces in transient ischemic attack and ischemic stroke. Stroke. 2017;48:1470–1477. doi:10.1161/STROKEAHA.117.016694
- 90. Hilal S, Tan CS, Adams HHH, et al. Enlarged perivascular spaces and cognition: a meta-analysis of 5 population-based studies. *Neurology*. 2018;91:e832-e42. doi:10.1212/WNL.00000000006079

#### **Clinical Interventions in Aging**

### **Dove**press

**Dove**Press

### Publish your work in this journal

Clinical Interventions in Aging is an international, peer-reviewed journal focusing on evidence-based reports on the value or lack thereof of treatments intended to prevent or delay the onset of maladaptive correlates of aging in human beings. This journal is indexed on PubMed Central, MedLine, CAS, Scopus and the Elsevier Bibliographic databases. The manuscript management system is completely online and includes a very quick and fair peer-review system, which is all easy to use. Visit http://www.dovepress.com/testimonials.php to read real quotes from published authors.

Submit your manuscript here: https://www.dovepress.com/clinical-interventions-in-aging-journal

f У in 🗖

867