

A Review of Neuro-Ophthalmological Manifestations of Human Coronavirus Infection

This article was published in the following Dove Press journal:
Eye and Brain

Maria Elisa Luís¹ 

Diogo Hipólito-Fernandes¹
Catarina Mota¹
Diogo Maleita¹
Catarina Xavier¹
Tiago Maio²
João Paulo Cunha^{3,4}
Joana Tavares Ferreira³⁻⁶ 

¹Ophthalmology Department, Centro Hospitalar Universitário de Lisboa Central, Lisbon, Portugal;

²Ophthalmology Department, Hospital Pedro Hispano, Matosinhos, Portugal;

³Ophthalmology Department, Hospital CUF Cascais, Lisbon, Portugal; ⁴Escola Superior de Tecnologia da Saúde de Lisboa do Instituto Politécnico de Lisboa, Lisbon, Portugal; ⁵Neuro-Ophthalmology Department, Centro Hospitalar Universitário de Lisboa Norte, Lisbon, Portugal; ⁶Centro de Estudos das Ciências da Visão, Faculdade de Medicina da Universidade de Lisboa, Lisbon, Portugal

Introduction: Human coronavirus (HCoVs) are a group of viruses with recognized neurotropic and neuroinvasive capabilities. The reports on the neurological and ocular findings are increasing day after day and several central and peripheral neurological manifestations are already described. However, none specifically describes the neuro-ophthalmological manifestation of HCoVs. This is the first article specifically reviewing neuro-ophthalmological manifestations of HCoVs infection.

Methods: PubMed and Google Scholar databases were searched using the keywords: coronavirus, COVID-19, SARS-CoV-2, SARS-CoV-1, MERS, ocular, ophthalmology, ophthalmological, neuro-ophthalmology, neurological, manifestations. A manual search through the reference lists of relevant articles was also performed. There were no restrictions concerning language or study type and publications not yet printed but available online were considered.

Results: Coronavirus eye involvement is not frequent and includes mostly a typical viral follicular conjunctivitis. Recently, retinal anatomical alterations were described using optic coherence tomography. Neuro-ophthalmological symptoms and signs can appear isolated or associated with neurological syndromes. The manifestations include headache, ocular pain, visual impairment, diplopia, and cranial nerve palsies secondary to Miller Fisher syndrome, Guillain-Barré syndrome, or encephalitis, and nystagmus.

Conclusion: Neurological and neuro-ophthalmological syndromes, symptoms, and signs should not be neglected and a complete ophthalmological examination of these patients should be performed to fully describe ocular manifestations related to HCoVs. We believe that major ocular and neuro-ophthalmological manifestations reports lack due to safety issues concerning detailed ophthalmological examination; on the other hand, in a large number of cases, the presence of life-threatening coronavirus disease hinders ocular examination and ophthalmologist's visit to the intensive care unit.

Keywords: human coronavirus, neurotropic, neuro-ophthalmological, ophthalmology, manifestations

Introduction

Coronaviridae is a family of enveloped positive-strand RNA viruses that infect vertebrates and is currently constituted by 2 subfamilies, 5 genera, 26 subgenera, and 46 species.¹⁻³

Seven coronaviruses (CoV) species are known to cause infections in humans – 229E (alphacoronavirus), NL63 (alphacoronavirus), OC43 (betacoronavirus), HKU1 (betacoronavirus) – the majority being responsible for mild upper respiratory disease. On the other hand, severe acute respiratory syndrome-related coronavirus-1 (SARS-CoV-1), and Middle East respiratory syndrome-related coronavirus (MERS-CoV) can

Correspondence: Maria Elisa Luís
Ophthalmology Department, Centro Hospitalar Universitário de Lisboa Central, Lisbon, Portugal
Tel +351 962366103
Email luis.mariaelisa@gmail.com

cause severe respiratory distress, enteric and neurological disease with a mortality rate ranging from 10% to 36%.^{4,5} More recently, severe acute respiratory syndrome-related coronavirus-2 (SARS-CoV-2), also known as Coronavirus Disease 2019 (COVID-19), is responsible for affecting 5,105,881 people and causing 333,446 deaths in 216 countries, according to data reported on 23rd May 2020 by the World Health Organization.⁶ Despite these representative numbers, non-respiratory clinical manifestations of the disease, namely ophthalmological and neuro-ophthalmological manifestations, are still not widely and well described. We believe this is partly due to the technical and safety issues concerning the detailed ophthalmological examinations of these patients and the legitimate tendency to neglect eye complaints at the expense of life-threatening manifestations.⁷

Neurotropic and neuroinvasive capabilities of coronaviruses have been described in humans. It is proposed that coronavirus can reach and infect the central nervous system by several paths. Some suggested pathways include the hematogenous or lymphatic route, in which persistently infected leukocytes serve as reservoir and vector to Central Nervous System (CNS) infection and transneuronal retrograde dissemination following nasal infection and olfactory bulb involvement.^{8,9} The human host cell infection pathway is mediated by the angiotensin-converting enzyme 2 receptor for SARS-CoV-1 and SARS-CoV-2^{10,12} which proved to be present in the aqueous humor¹³ but not in other parts of the eye.

This review article aims to describe the neuro-ophthalmological manifestations of human coronavirus (HCoV) infection. To date, this is the first article specifically reviewing this issue.

Methods

The authors searched PubMed/Medline and Google Scholar database using the following keywords: coronavirus, COVID-19, Sars-Cov-2, Sars-Cov-1, MERS, ocular, ophthalmology, ophthalmological, neuro-ophthalmology, neurological, manifestations. The relevant articles were identified through the title and abstract information. The authors also performed a manual search through the reference lists of relevant articles. There were no restrictions concerning language or study type. Publications not yet printed but available online were considered. The literature review was last done on 23rd May 2020. The study flow diagram is represented in Figure 1.

Ocular Non-Neuro-Ophthalmological Manifestations Conjunctivitis and Keratoconjunctivitis

A report from Hubei Province in China reported 31.6% of ocular manifestations in COVID-19 patients consisting of chemosis, epiphora, conjunctival hyperemia, and secretion. Of these 12 patients, 11 had a positive nasopharyngeal swab but only two had a positive nasopharyngeal and conjunctival swab. One patient developed conjunctivitis as the first manifestation of the disease. The presence of eye symptoms appears to be associated with more severe analytical alterations such as higher white blood cell and neutrophil count, high C-reactive protein, lactate dehydrogenase, and procalcitonin levels.¹⁵ This fact suggests that ocular manifestations are associated with more severe disease.

Itching, foreign body sensation, dry eyes, and floaters were also described symptoms during the course of COVID-19,^{16,17} as well as pseudomembranous and hemorrhagic conjunctivitis.¹⁸

In another case series, Jianhua Xia et al described that one in 30 patients (3.3%) presented with conjunctivitis three days after disease onset, consisting of conjunctival hyperemia and aqueous secretion. Only this patient had a positive conjunctival swab for SARS-CoV-2.¹⁹ No further ocular or neuro-ophthalmological manifestations were reported.

We only found two papers describing COVID-19 patients with external ocular signs of viral infection that were fully examined with a slit lamp and fundoscopic exam by an ophthalmologist.^{20,21} The first case reports a patient with ocular signs of infection 13 days after disease onset. A classic follicular conjunctivitis with a palpable preauricular lymph node and no subconjunctival hemorrhage or pseudomembrane was observed. Fundoscopic examination and macular structure and thickness analysis by optical coherence tomography (OCT) were normal.²⁰ No structural or functional imaging of the optic nerve was performed. The other case describes a keratoconjunctivitis as the initial presentation of COVID-19 with conjunctival follicular reaction and corneal subepithelial infiltrates.²¹

Concerning the other HCoVs, polymerase chain reaction (PCR) of patient's tears with SARS-CoV-1 demonstrated the presence of the virus during the global outbreak in 2003 but no clinical ocular manifestations were described.²² Another human coronavirus, the HCoV NL63, was associated with conjunctivitis in a seven-month-old child.²³

HCoV infection can cause a typical viral follicular conjunctivitis with or without pseudomembrane development

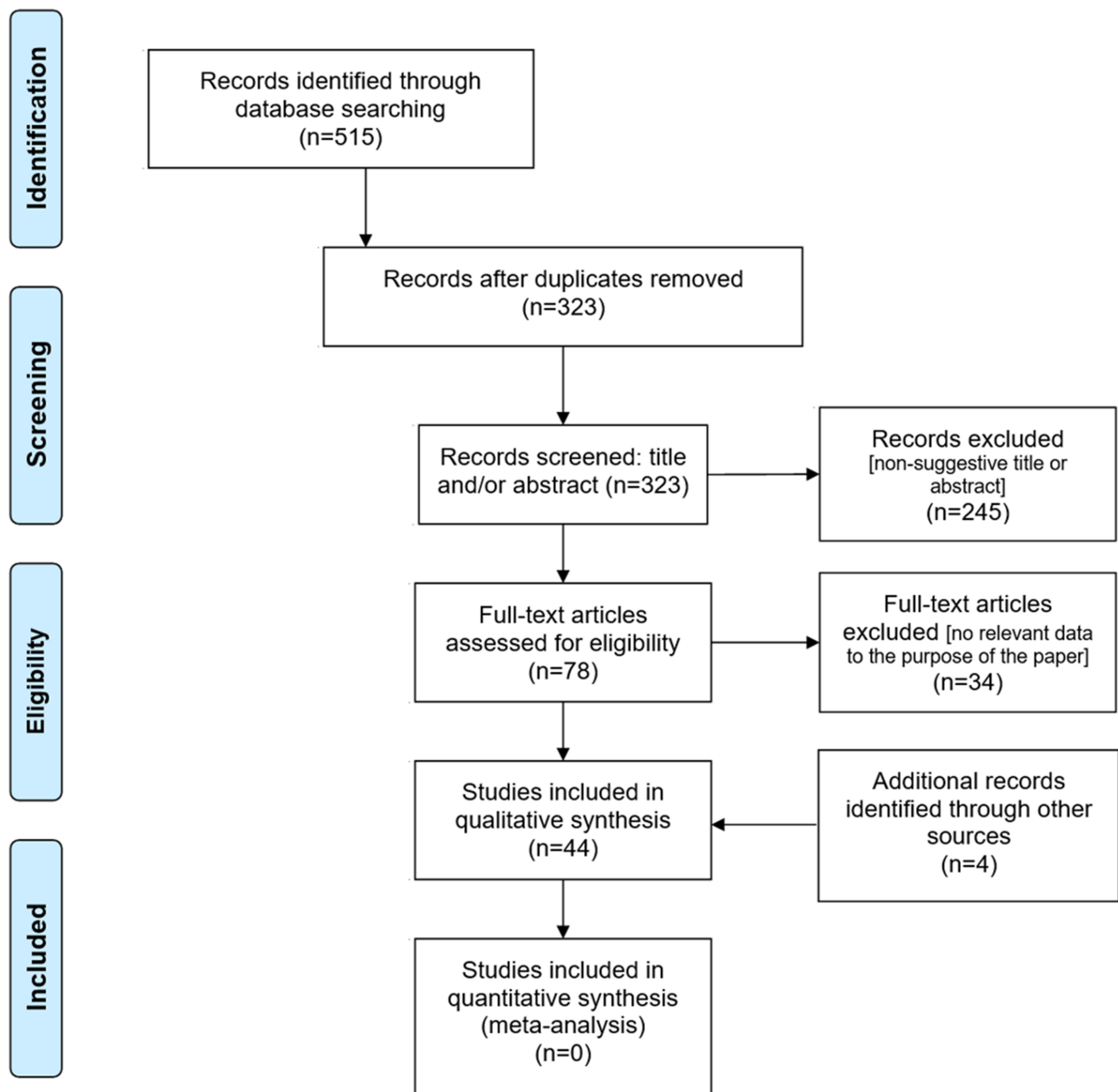

Figure 1 PRISMA flow diagram.

Notes: Adapted from Moher D, Liberati A, Tetzlaff J, et al. Preferred reporting items for systematic reviews and meta-analyses: The PRISMA statement. *PLoS Med.* 2009;6(7). doi:10.1371/journal.pmed.1000097. [Creative Commons](https://creativecommons.org/licenses/by/4.0/).¹⁴

that appears in the majority of patients after disease onset but can be the inaugural or the only manifestation^{15,24–26} of the disease.

Uveitis, Retinitis and Retinal Anatomical Alterations

Coronaviruses are capable of causing anterior uveitis, choroiditis, vasculitis, and retinitis in animals²⁷ but these manifestations have not been described in humans. However, recently

Paula Marinho et al in a study published on 12th May 2020 assessing the retina of 12 patients with COVID-19 found cotton wool spots and retinal hemorrhages on the fundus of four patients, and bilateral hyperreflective lesions in the ganglion cell and inner plexiform layers of all 12 patients using OCT.²⁸ Despite these lesions being more prominent at the papillomacular bundle, the visual acuity was normal.

Ocular non-neuro-ophthalmological manifestations of patients infected with HCoVs are represented in [Table 1](#).

Table 1 Ocular Non-Neuro-Ophthalmological Manifestations of Patients Infected with HCoV

Study	Virus	Study Type	Sample Size	Ocular Non Neuro-Ophthalmological Manifestations
Van Der Hoek L et al 2004 ²³	HCoV NL63	Case report	One	Conjunctivitis
Wu P. et al. 2019 ¹⁵	SARS-CoV-2	Case series	38 total 12 with ocular manifestations	Conjunctivitis characterized by chemosis, epiphora, conjunctival hyperemia and secretion; Two Positive conjunctival swab
Xia et al 2020 ¹⁹		Prospective interventional case series	30 total One with ocular manifestations	Conjunctival hyperemia, aqueous secretion; Positive conjunctival swab
Navel V. et al 2020 ¹⁸		Case report	One	Conjunctival hyperemia, secretion, follicles, petechiae, tarsal hemorrhages, chemosis, punctuate keratitis superficial punctuate keratitis, pseudomembranous tarsal reaction
Zhou Y. et al 2020 ¹⁶		Cross sectional	121 total Eight with ocular symptoms	Itching, redness, tearing, discharge, foreign body sensation; Positive conjunctival swab (1)
Hong N. et al 2020 ¹⁷		Cross sectional	56 total 15 with ocular symptoms	Eye pain, itching, foreign body sensation, tearing, redness, dry eyes, eye secretions, floaters
Chen L. et al 2020 ²⁰		Case report	One	Follicular conjunctivitis, palpable preauricular lymph node
Cheema M et al 2020 ²¹		Case report	One	Keratoconjunctivitis, conjunctival follicular reaction and corneal subepithelial infiltrates
Marinho P. et al 2020 ²⁸		Cross sectional	12	Cotton wool spots, retinal hemorrhages, bilateral hyper-reflective lesions in ganglion cell and inner plexiform layers
Daruich A. et al 2020 ²⁴		Case report	One	Foreign body sensation, eyelid edema, conjunctival hyperemia; Intense headache*
Sirakaya E. et al 2020 ²⁶		Case report	One	Bilateral acute follicular conjunctivitis; Positive conjunctival swab

Notes: *We considered these symptoms/signs as part of neuro-ophthalmological manifestations. The numbers in parentheses represent the number or percentage of patients who presented with the symptom and/or sign.

Abbreviations: HCoV, human coronavirus; SARS-CoV-2, severe acute respiratory syndrome-related coronavirus-2;

Neuro-Ophthalmological Manifestations

Few studies have reported that human coronavirus may be associated with CNS involvement, namely acute encephalitis-like syndrome, acute disseminated encephalomyelitis, and multiple sclerosis.^{29–35} In animal models, CoVs have been related to an immune-mediated process of chronic demyelination of the CNS.³³ Despite the few associations between coronavirus and demyelinating disease, this effect in humans has not been directly proved and the association between these two entities is controversial.

Concerning the recent SARS-CoV-2, the reports on the neurological findings are increasing day after day and several central and peripheral neurological manifestations are already described such as dizziness, headache, seizures, changes in mental status, ataxia, acute cerebrovascular disease, CNS vasculitis, posterior reversible encephalopathy syndrome, acute necrotizing myelitis, encephalitis and taste and smell impairment.^{36–44} Associations with demyelinating diseases like Miller Fisher syndrome and Guillain-Barré syndrome were also described.^{45–49} Regardless of the increasing number of published data, none describes the specific neuro-ophthalmological manifestation of HCoV.

The physiopathology of neurological involvement is still not fully understood. One of the theories suggests that coronavirus is a neurotrophic and neuroinvasive virus and that hypogeusia and anosmia are manifestations of peripheral nervous systems involvement and a way of infection into the nervous system.^{11,50} Since the central and peripheral nervous system can be affected, we believe that neuro-ophthalmological manifestations can occur.

Neuro-ophthalmological manifestations of patients infected with HCoV are represented in Table 2.

Headache, Ocular or Periocular Pain

Headache has been reported as a major clinical symptom with 1.4% to 34% of COVID-19 patients and 71.1% health-care workers with positive SARS-CoV-2 mentioning this symptom.^{36,37,40,53–52} It is described as a pulsatile *de novo* headache, located over the temporoparietal region, the forehead or the periorbital region, relapsing and resistant to common-use analgesics.⁵⁹ Neuro-ophthalmological signs associated with this prevalent symptom were not described to date.

Ocular pain has also been reported and associated with SARS-CoV2 test positivity, along with headache, anosmia, myalgia, general malaise, tiredness and fever.⁵⁵

Pathophysiology of this symptom is still not fully understood. It appears to be associated with an increase of proinflammatory cytokines and a direct or indirect activation of the trigeminal nerve, rather than a direct COVID-19 CNS infection.⁵⁹ Regardless, when its development emerges associated with other neurological symptoms and signs, meningitis or encephalitis should be suspected as well other neurological syndromes.^{36–39}

Visual Impairment

Visual impairment was described in three of 214 COVID-19 patients (1.4%) in Wuhan³⁷ but the characteristics of vision loss such as onset, laterality, evolution, associated symptoms, and etiology were not reported. A lack of ophthalmological observation was also noted. This symptom along with hypogeusia, anosmia, and nerve pain constituted the peripheral nerve system manifestation of COVID-19 in the referred study.

Diplopia, Ophthalmoplegia and Ocular Cranial Nerves Palsy

Marc Dinkin et al described two cases of Sars-CoV-2 patients presented with diplopia and ophthalmoparesis.⁴⁵

The first is a 36-year-old man with an incomplete left third nerve palsy with pupillary involvement and a bilateral sixth nerve palsy associated with other neurologic symptoms. A diagnosis of Miller Fisher syndrome was presumed. The other case is a 71-year-old woman with an isolated right sixth nerve palsy that gradually improved two weeks later. In both cases, imaging of the CNS revealed an enhancement of the optic nerve sheaths and/or nerve enlargement and the lumbar puncture was normal for the second case.

Other cases of Miller Fisher syndrome and polyneuritis cranialis were reported by Gutiérrez-Ortiz et al.⁵⁶ Among other neurological signs, the patients presented with diplopia, afferent pupillary defect, internuclear ophthalmoparesis, and incomplete oculomotor palsy in the Miller Fisher syndrome case and esotropia and bilateral abducens palsy in the polyneuritis cranialis case. Multiple cranial neuritis involving the III and VI oculomotor nerves was also described through magnetic resonance imaging (MRI) in a patient diagnosed with Guillain-Barré syndrome associated with COVID-19, although no ocular movements disturbances were clinically described on the paper.⁶¹

Concerning MERS-CoV, a complete external ophthalmoplegia and mild limb ataxia were observed in a patient diagnosed with Bickerstaff's encephalitis and Guillain-Barré syndrome.⁵¹

These reports provide an association between demyelinating disease and coronavirus. Cranial nerve involvement shown by CNS imaging suggests an inflammatory process/neuritis in which etiology is still unknown. Either a para-infectious, direct infection or demyelinating immune-mediated process can be speculated.

Peripheral Facial Nerve Palsy with Incomplete Blink

A progressive bilateral facial nerve palsy with unresponsive blink reflex was described in a 61-year-old patient with a facial diplegia presumed to be a variant of Guillain-Barré syndrome.⁴⁶ Complete ophthalmological examination was not performed in this patient, so other ocular manifestations of seventh nerve palsy such as lagophthalmos, upper eyelid retraction, lower eyelid ectropion, and dry eye are not known.

Other reports of Guillain-Barré syndrome in COVID-19 patients do not state ocular manifestations associated with facial weakness.^{47,62–66}

Table 2 Neuro-Ophthalmological Manifestations of Patients Infected with HCoVs

Study	Virus	Study Type	Sample Size	Neuro-Ophthalmological Manifestations
Li Y. et al 2017 ²⁹	Coronavirus	Cross sectional	414 total 183 with acute encephalitis-like syndrome	Headache (45.5%) secondary to encephalitis-like syndrome
Kim JE. et al 2017 ⁵¹	MERS-CoV	Retrospective	23 total Four with neurological complications	Ptosis and external ophthalmoplegia (Bickerstaff encephalitis + Guillain Barré syndrome)
Huang C. et al 2020 ⁵²	SARS-CoV-2	Prospective	41	Headache (3)
Li R. et al 2020 ⁵³		Retrospective	225	Headache
Zheng Y. 2020 ⁵⁴		Retrospective	73	Headache (1.4%)
Tostmann A. et al 2020 ⁵⁵		Cohort study	803 total 90 with SARS-CoV-2-positive	Ocular pain (31), headache (64)
Mao L. et al 2020 ³⁷		Retrospective observational case series	214	Visual impairment (3), headache (28)
Dinkin M. et al 2020 ⁴⁵		2 Case reports	Two	Diplopia, nystagmus, incomplete left third nerve palsy and pupillary involvement, bilateral sixth nerve palsy (Miller Fisher syndrome) Diplopia, nystagmus, isolated sixth nerve palsy
Gutiérrez-Ortiz C. et al 2020 ⁵⁶		2 Case reports	Two	Headache, diplopia, internuclear ophthalmoparesis, nystagmus, third nerve palsy (Miller Fisher Syndrome) Diplopia, esotropia, bilateral abductors palsy, fixation nystagmus (polyneuritis cranialis)
Juliao Caamaño D et al 2020 ⁴⁶		Case report	One	Facial diplegia with incomplete blink
Pellitero SE. 2020 ⁵⁷		Case report	One	Nystagmus secondary to an acute vestibular dysfunction
Xiang P. 2020 ⁵⁸		Case report	One	Slow pupillary responses secondary to encephalitis

Notes: The numbers in parentheses represent the number or percentage of patients who presented with the symptom and/or sign.

Abbreviations: HCoVs, human coronavirus; MERS-CoV, Middle East respiratory syndrome-related coronavirus; SARS-CoV-2, severe acute respiratory syndrome-related coronavirus-2.

Nystagmus

Nystagmus was described as a sign of internuclear ophthalmoparesis in a SARS-CoV-2 patient who acutely presented with Miller Fisher syndrome and in a patient with bilateral abducens palsy.⁵⁶ In these patients, the optic disc examination was normal without optic disc edema.

Another case of horizontal nystagmus in a COVID-19 patient without respiratory symptoms was published. Pellitero et al described a case of a patient with a previous history of anosmia and ageusia three weeks before, that was

observed for disequilibrium, nausea, and vomiting. Physical examination revealed horizontal nystagmus with a rapid phase to the right that worsens in dextroversion and oscilloscopy. Imaging of the CNS including MRI was normal. An acute vestibular dysfunction secondary to SARS-CoV-2 infection was the presumed diagnosis.⁵⁷

Pupillary Defects

Pupillary defects are reported in COVID-19 patients with Miller Fisher syndrome⁴⁵ due to oculomotor nerve

involvement. Slow pupillary response was also described in a case of COVID-19 with encephalitis.⁵⁸

Optic Neuritis and Other Optic Disc Changes

Optic neuritis and chronic demyelination of the CNS were successfully demonstrated in animal coronavirus models.^{27,33}

In humans, demyelinating disease such as acute disseminated encephalomyelitis, Miller Fisher syndrome, and Guillain-Barré syndrome was also described.^{30,45,46} Associations between human coronavirus and multiple sclerosis are proposed and stated in the literature as an environmental factor.^{31–34} To date, there are no data demonstrating optic neuritis secondary to a HCoV infection in humans or HCoV demyelinating process.

Recently, an association between SARS-CoV-2 and a higher incidence of a severe Kawasaki disease was reported.⁶⁷ Although Kawasaki disease can exhibit ocular and manifestations such as conjunctival hyperemia, uveitis, vitreous opacities, and papilledema, none of these alterations were described in this study. Nevertheless, ocular symptoms and signs should be monitored.

Study Limitations and Strengths

There may be some possible limitations in this study. The current topic is very recent and specific information about neuro-ophthalmological manifestation is still scarce. Most of the published information consist of clinical cases or small case series, which makes generalization difficult. On the other hand, exponential published new data are available every-day and we believe that in the future there will be a better knowledge of the characteristics of human coronavirus, allowing a more solid and non-hypothetical base of knowledge.

To date, this is the first article reviewing neuro-ophthalmological manifestations of human coronavirus.

Conclusion

Human coronavirus can affect the central and peripheral nervous system; thus, neurological and neuro-ophthalmological syndromes, symptoms and signs should not be neglected. Complete ophthalmological examination of these patients should be performed to fully describe ocular manifestations related to HCoVs. The few data published consisting of small sample sizes studies, case series or isolated case reports preclude strong associations between these viruses and neurological and ophthalmological syndromes. We believe that major ocular and neuro-

ophthalmological manifestations reports lack due to safety issues concerning detailed ophthalmological examination; on the other hand, in a large number of cases, the presence of life-threatening coronavirus disease hinders ocular examination and ophthalmologist's visit to the intensive care unit.

Acknowledgments

The authors thank Dr Inês Albano, Family Medicine Doctor at Unidade de Cuidados Personalizados de Lagoa, for her contribution reviewing this manuscript.

Funding

There is no funding to report.

Disclosure

There are no financial conflicts of interest to disclose. The authors report no conflicts of interest for this work.

References

1. Masters PS. The molecular biology of coronaviruses. *Adv Virus Res.* 2006;65(06):193–292. doi:doi:10.1016/S0065-3527(06)66005-3
2. Siddell SG, Anderson R, Cavanagh D, et al. Coronaviridae. *Intervirology.* 1983;20:181–189. doi:10.1159/000149390
3. Virus Taxonomy: 2019 Release. ICTV (International Committee on Taxonomy of Viruses). Available from: https://talk.ictvonline.org/ictv-reports/ictv_9th_report/positive-sense-rna-viruses-2011/w/posrna_viruses/222/coronaviridae.
4. Decaro N, Lorusso A. Novel human coronavirus (SARS-CoV-2): A lesson from animal coronaviruses. *Vet Microbiol.* 2020;244 (April):108693. doi:doi:10.1016/j.vetmic.2020.108693
5. Gorbalenya AE, Baker SC, Baric RS, et al. The species Severe acute respiratory syndrome-related coronavirus: classifying 2019-nCoV and naming it SARS-CoV-2. *Nat Microbiol.* 2020;5(4):536–544. doi:doi:10.1038/s41564-020-0695-z
6. WHO Coronavirus Disease (COVID-19) Dashboard. Available from: <https://covid19.who.int/>.
7. Gharebaghi R, Desuatsels J, Moshirfar M, Parvizi M, Daryabari SH, Heidary F. Covid-19: preliminary clinical guidelines for ophthalmology practices. *Med Hypothesis, Discov Innov Ophthalmol.* 2020;9 (2):149–158.
8. Desforges M, Le Coupanec A, Dubeau P, et al. Human coronaviruses and other respiratory viruses: underestimated opportunistic pathogens of the central nervous system? *Viruses.* 2019;12(1):1–28. doi:doi:10.3390/v12010014
9. Desforges M, Le Coupanec A, Stodola JK, Meessen-Pinard M, Talbot PJ. Human coronaviruses: viral and cellular factors involved in neuroinvasiveness and neuropathogenesis. *Virus Res.* 2014;194:145–158. doi:doi:10.1016/j.virusres.2014.09.011
10. Hamming I, Timens W, Bulthuis MLC, Lely AT, Navis GJ, van Goor H. Tissue distribution of ACE2 protein, the functional receptor for SARS coronavirus. A first step in understanding SARS pathogenesis. *J Pathol.* 2004;203(2):631–637. doi:doi:10.1002/path.1570
11. Li YC, Bai WZ, Hashikawa T. The neuroinvasive potential of SARS-CoV2 may play a role in the respiratory failure of COVID-19 patients. *J Med Virol.* 2020;92(6):552–555. doi:doi:10.1002/jmv.25728

12. Heidary F, Varnaseri M, Gharebaghi R. The potential use of persian herbal medicines against COVID-19 through angiotensin-converting enzyme 2. *Arch Clin Infect Dis*. 2020 Online ahead of Print; 15 (COVID-19):e102838. doi:doi:10.1136/bmj.m810
13. Holappa M, Vapaatalo H, Vaajanen A. Many faces of renin-angiotensin system - focus on eye. *Open Ophthalmol J*. 2017;11(1):122–142. doi:doi:10.2174/1874364101711010122
14. Moher D, Liberati A, Tetzlaff J, et al. Preferred reporting items for systematic reviews and meta-analyses: the PRISMA statement. *PLoS Med*. 2009;6:7. doi:doi:10.1371/journal.pmed.1000097
15. Wu P, Duan F, Luo C, et al. Characteristics of ocular findings of patients with coronavirus disease 2019 (COVID-19) in Hubei Province, China. *JAMA Ophthalmol*. 2020;2019:4–7. doi:doi:10.1001/jamaophthalmol.2020.1291
16. Zhou Y, Duan C, Zeng Y, et al. Ocular findings and proportion with conjunctival SARS-CoV-2 in COVID-19 Patients. *Ophthalmology*. 2020. doi:doi:10.1016/j.ophtha.2020.04.028
17. Hong N, Yu W, Xia J, Shen Y, Yap M, Han W. Evaluation of ocular symptoms and tropism of SARS-CoV-2 in patients confirmed with COVID-19. *Acta Ophthalmol*. 2020;1–7. doi:doi:10.1111/aos.14445
18. Navel V, Chiambaretta F, Duthel F. Haemorrhagic conjunctivitis with pseudomembranous related to SARS-CoV-2. *Am J Ophthalmol Case Reports*. 2020;19(May):100735. doi:doi:10.1016/j.ajoc.2020.100735
19. Xia J, Tong J, Liu M, Shen Y, Guo D. Evaluation of coronavirus in tears and conjunctival secretions of patients with SARS-CoV-2 infection. *J Med Virol*. 2020;92(6):589–594. doi:doi:10.1002/jmv.25725
20. Chen L, Liu M, Zhang Z, et al. Ocular manifestations of a hospitalised patient with confirmed 2019 novel coronavirus disease. *Br J Ophthalmol*. 2020;figure 2:1–4. doi:doi:10.1136/bjophthalmol-2020-316304
21. Cheema M, Aghazadeh H, Nazarali S, et al. Keratoconjunctivitis as the initial medical presentation of the novel coronavirus disease 2019. *Can J Ophthalmol Can D'ophtalmologie*. 2020;2019:1–5. doi:doi:10.1016/j.cjco.2020.03.003
22. Loon SC, Teoh SCB, Oon LLE, et al. The severe acute respiratory syndrome coronavirus in tears. *Br J Ophthalmol*. 2004;88(7):861–863. doi:doi:10.1136/bjo.2003.035931
23. Van Der Hoek L, Pyrc K, Jebbink MF, et al. Identification of a new human coronavirus. *Nat Med*. 2004;10(4):368–373. doi:doi:10.1038/nm1024
24. Daruich A, Martin D, Bremond-Gignac D. Ocular manifestation as first sign of coronavirus disease 2019 (COVID-19): interest of telemedicine during the pandemic context. *J Fr Ophthalmol*. 2020;43:389–391. doi:doi:10.1016/j.jfo.2020.04.002
25. Pei X, Jiao X, Lu D, Qi D, Huang S, Li Z. How to face COVID-19 in ophthalmology practice. *Med Hypothesis Discov Innov Ophthalmol*. 2020;9(3):164–171.
26. SirakayaE, SahinerM, Sirakaya HAA. A Patient with bilateral conjunctivitis positive for Sars-Cov-2 RNA in conjunctival sample. *Cornea*. 2020 Jul 2;10.1097/ICO.0000000000002485. doi:10.1097/ICO.0000000000002485. Epub ahead of print
27. Seah I, Agrawal R. Can the coronavirus disease 2019 (COVID-19) affect the eyes? a review of coronaviruses and ocular implications in humans and animals. *Ocul Immunol Inflamm*. 2020;28(3):391–395. doi:doi:10.1080/09273948.2020.1738501
28. Marinho PM, Marcos AAA, Romano AC, Nascimento H. Retinal findings in patients with COVID-19. *Lancet*. 2020;395:1610. doi:doi:10.1016/S0140-6736(20)31014-X
29. Li Y, Li H, Fan R, et al. Coronavirus infections in the central nervous system and respiratory tract show distinct features in hospitalized children. *Intervirology*. 2017;59(3):163–169. doi:doi:10.1159/000453066
30. Yeh EA, Collins A, Cohen ME, Duffner PK, Faden H. Detection of coronavirus in the central nervous system of a child with acute disseminated encephalomyelitis. *Pediatrics*. 2004;113(1):e73–e76. doi:doi:10.1542/peds.113.1.e73
31. Murray RS, Brown B, Brain D, Cabirac GF. Detection of coronavirus RNA and antigen in multiple sclerosis brain. *Ann Neurol*. 1992;31(5):525–533. doi:doi:10.1002/ana.410310511
32. Stewart JN, Mounir S, Talbot PJ. Human coronavirus gene expression in the brains of multiple sclerosis patients. *Virology*. 1992;191(1):502–505. doi:doi:10.1016/0042-6822(92)90220-J
33. Wege H, Schluesener H, Meyermann R, Barac-Latas V, Suchanek G, Lassmann H. Coronavirus infection and demyelination: development of inflammatory lesions in Lewis rats. *Adv Exp Med Biol*. 1998;440:437–444.
34. Murray RS, MacMillan B, Cabirac G, Burks JS. Detection of Coronavirus RNA in CNS tissue of multiple sclerosis and control patients. Coronaviruses and their Diseases. *Advances in Experimental Medicine and Biology*. 1990;276:505–510. doi:doi:10.1007/978-1-4684-5823-7_70
35. Arbour N, Day R, Newcombe J, Talbot PJ. Neuroinvasion by human respiratory coronaviruses. *J Virol*. 2000;74(19):8913–8921. doi:doi:10.1128/JVI.74.19.8913-8921.2000
36. Asadi-Pooya AA, Simani L. Central nervous system manifestations of COVID-19: A systematic review. *J Neurol Sci*. 2020;413:116832. doi:doi:10.1016/j.jns.2020.116832
37. Mao L, Jin H, Wang M, et al. Neurologic manifestations of hospitalized patients with coronavirus disease 2019 in Wuhan, China. *JAMA Neurol*. 2020. doi:doi:10.1001/jamaneurol.2020.1127
38. Werner C, Scullen T, Mathkour M, et al. Neurological impact of coronavirus disease (COVID-19): practical considerations for the neuroscience community. *World Neurosurg*. 2020. doi:doi:10.1016/j.wneu.2020.04.222
39. Goldberg MF, Goldberg MF. Cerebrovascular Disease in COVID-19. *American Journal of Neuroradiology*. 2020;41(7).
40. Brouwer MC, Ascione T, Pagliano P. Neurologic aspects of COVID-19: A concise Review. *Infez Med*. 2020;28:42–45.
41. Saxena R, Singh D, Jethani J, et al. Pediatric ophthalmology, strabismus and neuro-ophthalmology practice in the COVID-19 era: all India Ophthalmological Society guidelines. *Indian J Ophthalmol*. 2020;68(7):1300–1305. doi:doi:10.4103/ijo.IJO_1789_20
42. Cariddi LP, Damavandi PT, Carimati F, et al. Reversible Encephalopathy Syndrome (PRES) in a COVID - 19 patient. *J Neurol*. 2020;0123456789:5–8. doi:doi:10.1007/s00415-020-10001-7
43. Hanafi R, Roger P-A, Perin B, et al. COVID-19 neurologic complication with CNS vasculitis-like pattern. *AJNR Am J Neuroradiol*. 2020;1–4.
44. Sotoca J, Rodríguez-Álvarez Y. COVID-19-associated acute necrotizing myelitis. *Neurol Neuroimmunol Neuroinflamm*. 2020;7:e803. doi:doi:10.1212/NXI.0000000000000803
45. Dinkin M, Gao V, Kahan J, et al. COVID-19 presenting with ophthalmoparesis from cranial nerve palsy. *Neurology*. 2020. doi:doi:10.1212/WNL.0000000000009700
46. Juliao Caamaño DS, Alonso Beato R. Facial diplegia, a possible atypical variant of Guillain-Barré syndrome as a rare neurological complication of SARS-CoV-2. *J Clin Neurosci*. 2020. doi:doi:10.1016/j.jocn.2020.05.016
47. Hutchins KL, Jansen JH, Comer AD, Scheer RV. COVID-19 – associated bifacial weakness with paresthesia subtype of Guillain-Barré syndrome. *AJNR Am J Neuroradiol*. 2020;1–5.
48. Webb S, Wallace VCJ, Martin- D, Yogarajah M. Guillain-Barré syndrome following COVID-19: a newly emerging post-infectious complication. *BMJ Case Rep*. 2020;3:e236182. doi:doi:10.1136/bcr-2020-236182
49. Riva N, Russo T, Falzone YM, et al. Post-infectious Guillain-Barré syndrome related to SARS-CoV-2 infection: a case report. *J Neurol*. 2020. doi:doi:10.1007/s00415-020-09907-z
50. Li Z, Liu T, Yang N, et al. Neurological manifestations of patients with COVID-19: potential routes of SARS-CoV-2 neuroinvasion from the periphery to the brain. *Front Med*. 2020. doi:doi:10.1007/s11684-020-0786-5

51. Kim JE, Heo JH, Kim HO, et al. Neurological complications during treatment of middle east respiratory syndrome. *J Clin Neurol.* 2017;13(3):227–233. doi:doi:10.3988/jcn.2017.13.3.227
52. Huang C, Wang Y, Li X, et al. Clinical features of patients infected with 2019 novel coronavirus in Wuhan, China. *Lancet.* 2020. doi:doi:10.1016/S0140-6736(20)30183-5
53. Li R, Tian J, Yang F, et al. Clinical characteristics of 225 patients with COVID-19 in a tertiary Hospital near Wuhan, China. *J Clin Virol.* 2020;127(April):1–3. doi:doi:10.1016/j.jcv.2020.104363
54. Zheng Y, Xiong C, Liu Y, et al. Epidemiological and clinical characteristics analysis of COVID-19 in the surrounding areas of Wuhan, Hubei Province in 2020. *Pharmacol Res.* 2020:104821. doi:10.1016/j.phrs.2020.104821.
55. Tostmann A, Bradley J, Bousema T, et al. Strong associations and moderate predictive value of early symptoms for SARS-CoV-2 test positivity among healthcare workers, the Netherlands, March 2020. *Eurosurveillance.* 2020;25:16. doi:doi:10.2807/1560-7917.es.2020.25.16.2000508
56. Gutiérrez-Ortiz C, Méndez A, Rodrigo-Rey S, et al. Miller Fisher Syndrome and polyneuritis cranialis in COVID-19. *Neurology.* 2020. doi:doi:10.1212/wnl.00000000000009619
57. Pellitero SE, Ferrer-Bergua LG. Paciente Con Clínica Neurológica Como Única Manifestación De Infección Por Sars-Cov-2. *Neurología.* 2020. doi:doi:10.1016/j.nrl.2020.04.010
58. Xiang P, Xu X, Gao L, Wang H, Xiong H, Li R. First case of 2019 novel coronavirus disease with encephalitis. *ChinaXiv.* 2020.
59. Bolay H, Gul A, Baykan B. COVID-19 is a real headache! 2020. doi:doi:10.1111/head.13856
60. Zhu J. Clinical characteristics of 3062 COVID-19 patients: a meta-analysis Clinical characteristics of COVID-19: a meta-analysis. *J Med Virol.* 2020. doi:10.1002/jmv.25884
61. Bigaut K, Mallaret M, Baloglu S, et al. Guillain-Barré syndrome related to SARS-CoV-2 infection. *Neurol Neuroimmunol Neuroinflamm.* 2020;(7):e785. doi:doi:10.1212/NXI.0000000000000785
62. Toscano G, Palmerini F, Ravaglia S, et al. Guillain-barré syndrome associated with SARS-CoV-2. *N Engl J Med.* 2020. doi:doi:10.1056/NEJMc2009191
63. Scheidl E, Canseco DD, Hadji-Naumov A, Berezna B. Guillain-Barre syndrome during SARS-CoV-2 pandemic: a case report and review of recent literature. *J Peripher Nerv Syst.* 2020. doi:doi:10.1111/jns.12382
64. Zhao H, Shen D, Zhou H, Liu J, Chen S. Guillain-Barré syndrome associated with SARS-CoV-2 infection: causality or coincidence? *Lancet Neurol.* 2020;19(5):383–384. doi:doi:10.1016/S1474-4422(20)30109-5
65. Marta-Enguita J, Rubio-Baines I, Gastón-Zubimendi I. Síndrome de Guillain-Barré fatal tras infección por el virus SARS-CoV-2. *Neurología.* 2020. doi:doi:10.1016/j.nrl.2020.04.004
66. Sedaghat Z, Karimi N. Guillain-Barre syndrome associated with COVID-19 infection: A case report. *J Clin Neurosci.* 2020. doi:doi:10.1016/j.jocn.2020.04.062
67. Verdoni L, Mazza A, Gervasoni A, et al. An outbreak of severe Kawasaki-like disease at the Italian epicentre of the SARS-CoV-2 epidemic: an observational cohort study. *Lancet.* 2020:1–8. doi:10.1016/S0140-6736(20)31103-X.

Eye and Brain

Publish your work in this journal

Eye and Brain is an international, peer-reviewed, open access journal focusing on clinical and experimental research in the field of neuro-ophthalmology. All aspects of patient care are addressed within the journal as well as basic research. Papers covering original research, basic science, clinical and epidemiological studies, reviews and

Submit your manuscript here: <https://www.dovepress.com/eye-and-brain-journal>

Dovepress

evaluations, guidelines, expert opinion and commentary, case reports and extended reports are welcome. The manuscript management system is completely online and includes a very quick and fair peer-review system, which is all easy to use. Visit <http://www.dovepress.com/testimonials.php> to read real quotes from published authors.