Protective role of quercetin against manganeseinduced injury in the liver, kidney, and lung; and hematological parameters in acute and subchronic rat models

Entaz Bahar¹
Geum-Hwa Lee²
Kashi Raj Bhattarai²
Hwa-Young Lee²
Hyun-Kyoung Kim²
Mallikarjun Handigund³
Min-Kyung Choi²
Sun-Young Han¹
Han-Jung Chae²
Hyonok Yoon¹

¹College of Pharmacy, Research Institute of Pharmaceutical Sciences, Gyeongsang National University, Jinju, ²Department of Pharmacology, Medical School, Chonbuk National University, ³Department of Laboratory Medicine, Chonbuk National University Hospin, Jeonju, Republic of Korea

Correspondence: Handling Charles
Departs of of Pharmacology, Chonbuk
National Correspondence: , 567 Barring, daero,
Geumam-il-out, Deokjin-gu, Jeonju,
Jeollabuk 5489b, expublic of Korea
Tel +82 63 270 30
Fax +82 63 275 2855
Email hjchae@jbnu.ac.kr

Hyonok Yoon
College of Pharmacy, Research
Institute of Pharmaceutical Sciences,
Gyeongsang National University, 501
Jinju-daero, Jinju, Gyeongsangnam 52828,
Republic of Korea
Tel +82 55 772 2422
Fax +82 55 772 2409
Email hoyoon@gnu.ac.kr

a mineral ement r **Abstract:** Manganese (Mn) is an import dired in trace amounts for r- or chronic sure can cause serious organ development of the human body, whi toxicity. The current study was designed to duate the protective role of quercetin (Qct) against Mn-induced toxicity in , kidney, lun and hematological parameters in acute and subchronic rat models. Male prague Dawley rats were divided into control, Mn (100 mg/kg for acute model and 15 mg/kg r subchronic odel), and Mn + Qct (25 and 50 mg/kg) groups in both acute and subchronic m els. Our resu revealed that Mn + Qct groups effectively reduced evels. However, Mn + Qct groups had effectively Mn-induced AL reversed Mn-indu dant ion of complete blood count, including red blood cells, hemoglobin, hematocrit, mean c bus dar ve die, mean corpuscular hemoglobin, mean corpuscular hemolatelets, and white blood cells. Meanwhile, the Mn + Qct groups had .⁄iicantly eutrophil and eosinophil and increased lymphocyte levels relative to ally, Mn + Qct groups showed a beneficial effect against Mn-induced ages and neutrophils. Our result demonstrated that Mn + Qct groups exhibited protecon Mn-induced alteration of GRP78, CHOP, and caspase-3 activities. Furthermore, histopathological observation showed that Mn + Qct groups effectively counteracted Mn-induced phological change in the liver, kidney, and lung. Moreover, immunohistochemically Mn Qct groups had significantly attenuated Mn-induced 8-oxo-2'-deoxyguanosine immunoreactivity. Our study suggests that Qct could be a substantially promising organ-protective agent against toxic Mn effects and perhaps against other toxic metal chemicals or drugs.

Keywords: manganese, quercetin, liver, kidney, lung, hematological parameters

Introduction

Manganese (Mn) is a mineral element that is both nutritionally essential and potentially toxic. In a number of physiologic processes, Mn plays an important role as an element of various enzymes and an activator of other enzymes, like Mn superoxide dismutase (Mn-SOD), the principal antioxidant enzyme in mitochondria. Mn is potentially toxic and especially neurotoxic, which leads to a Parkinson's disease-like syndrome called manganism. Mn causes toxic effects mainly in the brain, and also produces toxicity in liver, lungs, and heart, as well as reproductive organs. Mn is metabolized in the liver; therefore, excessive amounts may cause liver toxicity. Mn can cause an inflammatory response in the lungs, with clinical symptoms including cough, acute bronchitis, and decreased lung functions. Il, Il Our previous study showed that endoplasmic reticulum (ER)

stress and stress-mediated apoptosis involved in Mn neurotoxicity, while 3-, 4-, or 5-aminosalicylic acids and polyphenolic extract of *Euphorbia supina* attenuate this effect. 13-16

Flavonoids are phytophenolic compounds with strong antioxidant effects that function against oxidative stress. 17 The flavonoid quercetin (Qct; 3,3',4',5,7-pentahydroxyflavone) is a typical polyphenolic compound found ubiquitously in fruit, vegetables, nuts, and plant-origin beverages like tea and wine.¹⁷ A number of studies have shown that Qct exhibits potential benefits for human health, due to its antioxidative, anti-inflammatory, antimicrobial, antiviral, antiulcerogenic, cytotoxic, antineoplastic, mutagenic, antioxidant, antihepatotoxic, antihypertensive, hypolipidemic, and antiplatelet properties. 18-21 Oct blocks both the cyclooxygenase and lipoxygenase pathways at relatively high concentrations, while at lower concentrations the lipoxygenase pathway is the primary target of inhibitory anti-inflammatory activity.²² Qct has been reported to reduce both oxidative stress in streptozotocin-induced diabetic rats and cisplatin-induced nephrotoxicity.^{23,24} Qct also plays a protective role in leadinduced inflammatory responses in rat kidney through the reactive oxygen species (ROS)-mediated MAPK and NFkB pathways.²⁵ Oct has a protective effect against acrylamideinduced oxidative stress in rats.²⁶ Recently, the protective ro of Qct against hemotoxic and immunotoxic effects of furan i rats was reported.²⁷ Oct has protective effects again injury by increasing plasma antioxidant capag t has been reported as radioprotective in mice lung ia sup of NFκB and MAPK pathways.³⁰ Therefore, w estigated the protective effects of Qct again n-induced. the liver, kidney, and lung and kematole ical parameters in acute and subchronic rat m

Materials and methods Experimental primes

Seven-week Ad Sp y male rats weighing igue L 220–250 sach w purchased from Damool Science rea). They were kept in clean and dry poly-(Daejeon, Sou 12-hour light–dark cycle at 25°C±2°C propylene cages and 45%–55% relative humidity in the animal house of the Pharmacology Department, Chonbuk National University. The rats were fed a standard laboratory diet and water ad libitum. After a week of adaptation, the rats were randomly divided into four groups. The protocol used for this study in the rat as an animal model was carried out with the guidelines of the Institutional Animal Care and Usage Committee (IACUC), and approval was gained from the ethical committee of Chonbuk National University (CBNU 2016-45).

Acute treatment

The rats were divided into four groups of six rats each. Rats in group 1 (control group) were injected intraperitoneally (IP) with 0.3 mL of normal saline solution (the solvent for Mn). Rats in group 2 (the Mn group) were injected IP with 0.3 mL of MnCl₂ (100 mg/kg body weight) in normal saline for 4.5-hour exposure in a single dose. Rats in group 3 (the Mn + Qct_{2s} group) were administered MnCl₂ (100 mg/kg in normal saline) by injection IP after administration of Qct orally (per os [PO]; 25 mg/kg in normal saline) for 2.5 hours. Rats in group 4 (the Mn group) were administered MnCl, (100 mg/kg in normal aline) by injection IP after administration of Oct PO (50 ng/kg in normal saline) for 2.5 hours the rats we decay lated after 4.5 hours of injection IP and bloomsamp. vere obtained for biochemical and being along all analyses. Liver, kidney, and lung specimes, were fix in 4% affered formalin and embedded in

Subclimic treatment

chronic in vivo assay was performed according to the foll ving protoco Rats were divided into four groups of six rats each Group (control group) was treated with normal line solution (every 24 hours for 8 days). Group 2 (Mn s administered eight doses of MnCl, (15 mg/kg n normal saline) by injection IP every 24 hours for 8 days. Group 3 (Mn + Qct₂₅ group) was administered eight doses of MnCl₂ (15 mg/kg in normal saline) by injection IP after administration of Qct PO (25 mg/kg in normal saline) every 24 hours for 8 days. Group 4 (Mn + Qct₅₀ group) was administered eight doses of MnCl₂ (15 mg/kg in normal saline) by injection IP after administration of Qct PO (50 mg/kg in normal saline) every 24 hours for 8 days. The rats were killed at the end of the tests. Blood samples were obtained for biochemical and hematological analyses. Liver, kidney, and lung specimens were fixed in 4% buffered formalin and embedded in paraffin.

Biochemical assays

ALT, AST, and creatinine levels were assessed using detection kits (Jiancheng Institute of Biotechnology, Nanjing, China), based on the manufacturer's instructions.

Hematological studies

Measurement of hematological parameters

An animal blood counter (ABX; Horiba, Kyoto, Japan) was used to analyze the hematological parameters red blood cells (RBCs), hemoglobin (Hb), hematocrit (Hct), mean

corpuscular volume (MCV), mean corpuscular hemoglobin (MCH), MCH concentration (MCHC), platelets, and white blood cells (WBCs). Analyses were carried out based on standard methods.⁵⁴

Differential counts of white blood cells

Blood samples were analyzed for differential WBC counts, including lymphocytes, neutrophils, and eosinophils, according to standard methods using the ABX.

Preparation of peripheral blood smears for visualization of neutrophils and macrophages

Blood neutrophils and macrophages were visualized by peripheral blood smears.⁵⁸ A blood film or peripheral blood smear is a thin layer of blood smeared on a glass microscope slide and then stained in such a way as to allow the various blood cells (BCs) to be examined microscopically. Briefly, blood films were made by placing a drop of blood on one end of a slide and using a spreader slide to disperse the blood over the slide's length. The slides were left to air-dry, after which the blood was fixed to the slide by immersing it slightly in methanol. After fixation, the slide was stained to distinguish the cells from one another. Diff-Quik, a commercial Romanowsky stain variant, was used to stain and differentiate a variety of smears, commonly blood nongynecological smears, including those aspirates.⁵⁹⁻⁶¹ Briefly, dipped peripheral ood sn slid into fixative reagent (triarylmethal lye an then slides dipped into stain solution (eos in phosphate buffer), followed by stain solution 2 (thiazing we in phosphate buffer), and excess was allowed to drain after each dip. Slides were rinsed in dialled water (p. 2) and allowed to dry in air, then visuazed under microscopy (Eclipse E600; Nikon, Tokyo, Jap

Western bld analysis

Protein extract of from tissues (80 μg) were analyzed by Western . Briefly, total proteins were extracted and protein concentrations determined using a bicinchoninic acid kit (Intron Biotechnology, Seongnam, South Korea). Protein samples were separated on 10% and 12% polyacrylamide gels and electrotransferred onto nitrocellulose membranes (Bio-Rad, Hercules, CA, USA) in a semidried environment. Blots were blocked by 5% defatted milk in Tris buffer containing 0.1% Tween 20 and then incubated with primary antibodies: anti-GRP78 (1:1,000, SC-13539; Santa Cruz Biotechnology, Dallas, TX, USA), anti-CHOP (1:1,000, L63F7, 2895s; Cell Signaling Technology, Danvers,

MA, USA), anti-cleaved caspase-3 (1:1,000, Asp175, 9661s; Cell Signaling Technology), and β -actin (A5441; Sigma-Aldrich, St Louis, MO, USA) at 4°C overnight. Subsequently, the blots were incubated with antimouse (#115-035-003; Jackson ImmunoResearch, West Grove, PA, USA), antigoat (SC-2020; Santa Cruz Biotechnology), and/or antirabbit (SC-2004; Santa Cruz Biotechnology) secondary antibodies at room temperature for 1 hour. Then, blots were developed with EZ-WestLumi Plus solution (Atto, Tokyo, Japan) and analyzed with Ez-Capture ST (Atto).

Collection of tissue aces

The rats were deeply anotherized with keta line and perfused transcardially with 100 mb corms saline (0.9%). Liver, kidney, and long specifiens were used in 4% buffered formalin and excluded by paraffin elections (14 μ m) from paraffin-em's ided tissue clocks here cut using a microtome (RM212 rotate Leica Microsystems, Wetzlar, Germany) and collected on some-coated slides (Muto Pure Chemical, 70 kyo, Japan) for historogy and immunohistochemistry and tored at -70° C.

His alegical assays

iver, kidney, and lung samples were fixed in formalin, paramin-embedded, and sectioned. Liver, kidney, and lung sections were stained with H&E for routine histological examination. Pathological changes were viewed under light microscopy after staining, and images taken by differential interference contrast inverted microscopy (Nikon) equipped with micromanipulators (Narishige, Tokyo, Japan).

Immunohistochemical staining of 8-OHdG

Paraffin-fixed liver, kidney, and lung slices were sectioned, deparaffinized, and rehydrated, and antigen retrieval was performed with Dako retrieval solution (pH 6) in a microwave oven for 30 minutes. Dako peroxidase-blocking solution was used to block endogenous peroxidase activity for 10 minutes. Dako protein-blocking solution was used to block aspecific protein binding, and tissues were treated with mouse polyclonal anti-8-OHdG (1:500, N45.1, ab48508; Abcam, Cambridge, UK). Subsequently, these were incubated with biotinylated goat antimouse (1:30, D 0314; Dako) immunoglobulins and later visualized with substrate chromogen (K3464; Dako), followed by hematoxylin and mounted with aqueous mount medium. The sections were dehydrated and placed under coverslips, viewed under microscopy, and

images taken with differential interference contrast inverted microscopy equipped with micromanipulators.

Statistical analysis

All data are expressed as means \pm SD, and one-way analysis of variance (ANOVA) followed by Dunnett's test was used for statistical analysis using SPSS software (version 16). P<0.01 and P<0.001 were considered significant.

Results

Effect of Qct on blood biochemical parameters in Mn-treated rats

Mn treatment resulted in significant (P<0.001) increases in ALT, AST, and creatinine levels when compared with controls in acute (Figure 1) and subchronic (Figure 2) rats. Interestingly, Qct pretreatment significantly (P<0.01 or 0.001) reduced ALT (Figures 1A and 2A), AST (Figures 1B and 2B), and creatinine (Figures 1C and 2C) levels relative to the Mn group.

Effect of Qct on hematological parameters Effect of Qct on complete blood count in Mn-treated rats

A complete blood count (CBC) is a blood test used to evaluate our overall health and detect a wide range of disorders. Abnormal increases or decreases in cell counts and led in a CBC may indicate medical conditions that all for in ther

evaluation. The effect of Qct on CBC – RBCs, Hb, Hct, MCV, MCH, MCHC, platelets, and WBCs – in acute and subchronic Mn-treated rats are shown in Tables 1 and 2. Treatment with Mn significantly (P<0.001) altered CBC, while Mn + Qct groups significantly (P<0.01 or 0.001) reversed Mn-induced alterations in RBCs, Hb, Hct, MCV, MCH, MCHC, platelets, and WBCs.

Effect of Qct on blood lymphocytes, neutrophils, and eosinophils in Mn-treated rats

Hematological properties of rats exp Mn in acute and subchronic groups are shown rigures 3 a. 4. Treatment with Mn significantly (P < 0. eutrophil increased (Figures 3A and 4A) and eog Jophil (Figures 3C) d 4C) and decreased lymphocyte gures 3 and 4. vels relative H vever, the Mn + Qct groups to the normal control gro \sqrt{P} (P<0.0 r 0.00 decreased neutrophil showed significant (Figures 3A and eosit (Figures 3C and 4C) te (Figures 3B and 4B) levels when and increased lympho a the Mn gro

Contereffect co Qct on blood macrophages and neutrophils in in-treated rats

of an immunity, and represent hallmarks of toxicity. Our results showed that macrophages and neutrophils were nore abundant in Mn-treated rats, while Qct treatment

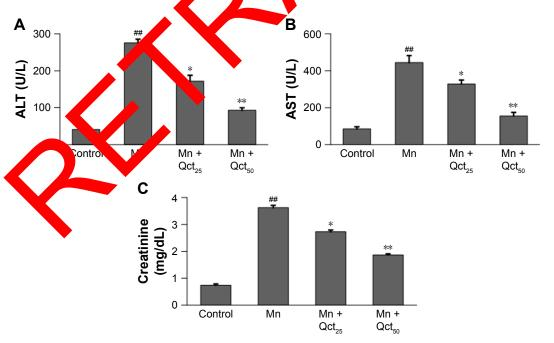

Figure I Effect of Qct on blood ALT, AST, and creatinine in acute treatment.

Notes: (A) Blood ALT level; (B) blood AST level; (C) blood creatinine level. Values presented as means \pm SD (n=6). ***P<0.001 versus control group; *P<0.01, ***P<0.001 versus Mn group.

Abbreviations: Mn, manganese; Qct, quercetin.

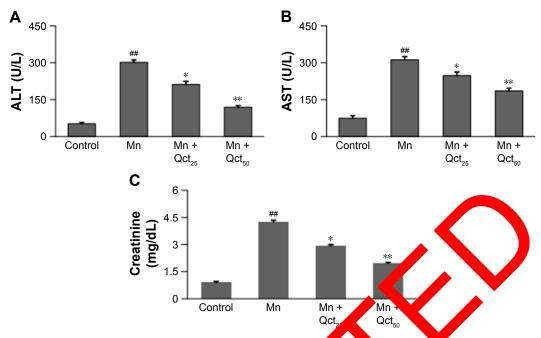

Figure 2 Effect of Qct on blood ALT, AST, and creatinine in subchronic treatment.

Notes: (A) Blood ALT level; (B) blood AST level; (C) blood creatinine level. Values presented as means ± SD | ##P<0.001 versus control group; *P<0.01, **P<0.001 versus Mn group.

Abbreviations: Mn, manganese; Qct, quercetin.

countered the effect in both the acute (Figure 5) and subchronic (Figure 6) models.

Beneficial effect of Qct against Mninduced ER stress and ER stress-in diated apoptosis in acute and subgrounded

Western blot analyses were perfective in estigate and effects of Mn and Qct on the excession of the ER-resident protein GRP78, transcription factor CHOP, and apoptotic hallmark protein caspach-3 in acute Figure 7) and subchronic (Figure 8) models. Our results evealed that Mn treatment significantly (P. 0.001) increased expression of GRP78, CHOP, and aspase-2 proteins. However, Qct

atment significantly (P<0.01 or 0.001) reversed GRP78, Characteristics.

Histopathological observation of Qct treatment in acute and subchronic models

In both acute (Figure 9) and subchronic (Figure 10) models, histopathological observation showed that there were no abnormal morphological changes in the liver, kidney, or lung tissues of the control rats, but the Mn group showed necrosis and tissue degeneration. However, the Mn + Qct groups protected tissues from Mn toxicity and maintained normal tissue architecture (Figures 9 and 10). In liver histopathology, the control group exhibited normal hepatic histological

Table Complete blood count of different treatment groups in acute model

Paramete	Groups				
	Control	Mn	Mn + Qct ₂₅	Mn + Qct _{so}	
RBC count, ×10 ⁶ /μL	6.29±0.43	3.88±0.12##	4.92±0.06*	5.52±0.11**	
Hb, g/dL	12.02±0.62	9.75±0.53##	10.79±0.07*	11.21±0.5**	
Hct, %	32.2±0.57	21.74±0.47##	26.2±0.1**	28.56±0.58**	
MCV, fL	50±1.1	56±1.19##	53±1.8*	51±1.1**	
MCH, pg	19±1.05	25±1.04##	21±0.21**	20±0.97**	
MCHC, gm/dL	37.55±0.59	44.89±0.44***	41.18±0.26*	39.26±1.03**	
Platelets, $\times 10^3/\mu L$	914.6±8.29	1,418.8±12.69##	1,269±10.97*	1,168.8±13.5**	
WBC count, $\times 10^3/\mu L$	11.52±0.81	17.43±0.6##	15.05±0.71*	13.56±0.47**	

Notes: ***P<0.001 compared to control group; *P<0.01, ***P<0.001, compared to Mn group. Values expressed as means ± SD (n=6).

Abbreviations: RBC, red blood cell; Hb, hemoglobin; Hct, hematocrit; MCV, mean corpuscular volume; MCH, mean corpuscular hemoglobin; MCHC, mean corpuscular hemoglobin concentration; Mn, manganese; Qct, quercetin; WBC, white blood cell.

Bahar et al Dovepress

Table 2 Complete blood count of different treatment groups in subchronic model

Parameters	Groups					
	Control	Mn	Mn + Qct ₂₅	Mn + Qct _{s0}		
RBC count, ×10 ⁶ /μL	7.32±0.16	4.53±0.16##	5.19±0.05*	6.16±0.45**		
Hb, g/dL	14.32±0.84	II.77±0.I2##	12.53±0.38*	13.41±0.12**		
Hct, %	42.64±0.55	32.98±0.5##	36.16±0.67*	39.16±0.55**		
MCV, fL	58.30±1.35	72.98±4.07##	64.05±2.95*	60.79±4.12**		
MCH, pg	19.57±0.57	25.99±0.53##	22.17±0.33*	20.75±0.65**		
MCHC, gm/dL	35.06±2.72	44.58±1.56##	38.45±0.78*	37.09±0.62**		
Platelets, $\times 10^3/\mu L$	1,045.6±8.08	1,710.8±9.44##	1,575.2±7.29*	1,372.6±10.69**		
WBC count, $\times 10^3/\mu L$	18.32±1.09	27.12±0.69##	23.93±0.55*	21.61±0.42**		

Notes: ***P<0.001 compared to control group; *P<0.01, ***P<0.001 compared to Mn group. Values are expressed as means ± SD (n=6).

Abbreviations: RBC, red blood cell; Hb, hemoglobin; Hct, hematocrit; MCV, mean corpuscular volume; MCH, mean corpuscular hemoglobin concentration; Mn, manganese; Qct, quercetin; WBC, white blood cell.

architecture, but the Mn group displayed morphological alteration of hepatic features, including aggregation of necrotic hepatocytes, inflammation, and necrosis, which were most prominent in the centrilobular region of the hepatic acinus. However, the Mn + Qct groups showed an improvement in hepatic alterations. In kidney histopathology, the control rats exhibited normal renal histological architecture, but the Mn group displayed morphological alteration of renal features, including necrosis in proximal and distal tubules, fragmentation or even disappearance of the brush border, disruption cytoplasmic organelles, and glomerular injury. Moreover, t Mn + Qct groups showed protection against renal damage with mild-moderate recovery. In lung histopatholog cture, b group exhibited normal pulmonary archi t the Mn group displayed morp's logical alteration apulmonary features, including mode at period cular analyseribronchiolar inflammation with grant creatous agreegation and mild neutrophil infiltration in the acrolic aterestingly, the Mn + Qct groups cowed as improvement in pulmonary damage with mild moderate metabological change.

Immunohistochemical staining of 8-CHdG on Oct treatment in acute and subcoming nodels

dation of DNA bases. 8-OHdG immunoreactivity was significantly increased in rats treated with Mn compared the control group. Moreover, immunoreactivity was

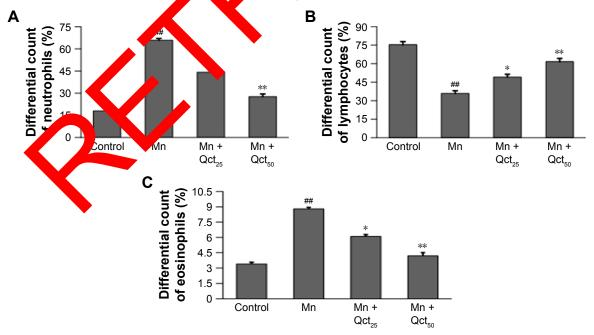

Figure 3 Effect of Qct on lymphocytes, neutrophils, and eosinophils in acute treatment.

Notes: (**A**) Neutrophil levels; (**B**) lymphocyte levels; (**C**) eosinophil levels. Values presented as means \pm SD (n=6). ***P<0.001 versus control group; **P<0.001 versus Mn group.

Abbreviations: Mn, manganese; Qct, quercetin.

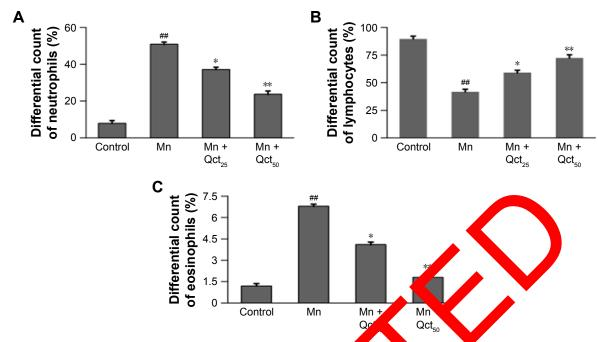

Figure 4 Effect of Qct on lymphocytes, neutrophils, and eosinophils in subchronic treatment.

Notes: (A) Neutrophil levels; (B) lymphocyte levels; (C) eosinophil levels. Values presented as means ± SD (n= +**p<0.001 versus control group; *p<0.01, **p<0.001 versus Mn group.

Abbreviations: Mn, manganese; Qct, quercetin.

significantly inhibited in groups treated with Qct in the acute and subchronic models (Figures 11 and 12).

Discussion

Acute and subchronic treatments with Mn is acec. Ignifical alterations in organ-appearance, biocher cal, hep-tological

d histopat blogy parameters. Significant progress has been end wer the past decade regarding the mechanism by hich Mn induces toxicity. Necrosis due to oxidative events has been implicated in provoking Mn-induced toxicity, with differences in mechanisms depending on signaling processes and disposition of Mn in different tissues.^{31–33}

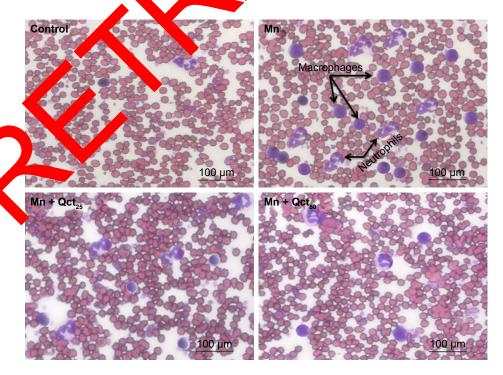

Figure 5 Microscopic observations of the beneficial effect of Qct on blood macrophages and neutrophils in acute Mn-treated rat model. Abbreviations: Mn, manganese; Qct, quercetin.

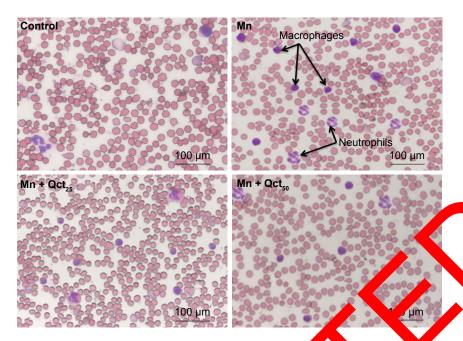

Figure 6 Microscopic observation of the beneficial effect of Qct on blood macrophages and neutrophils is about Mn-treated rate of Abbreviations: Mn, manganese; Qct, quercetin.

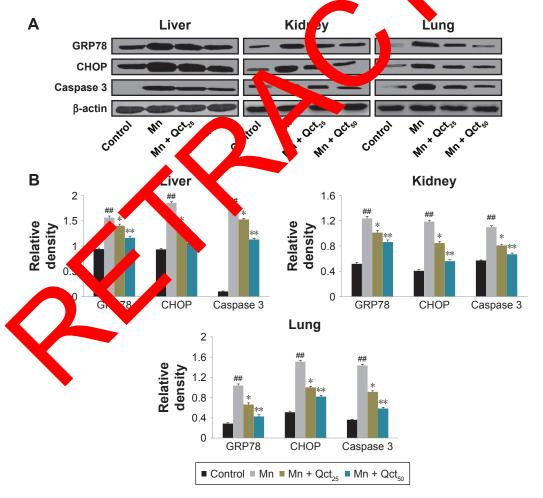

Figure 7 Western blot analysis of effect of Qct on Mn-induced endoplasmic reticulum stress and stress-mediated apoptosis markers in acute rat model.

Notes: (A) Expression of GRP78, CHOP, and caspase-3 proteins in the liver, kidney and lung in different treatment groups; (B) normalization of protein expression by relative density analysis of GRP78, CHOP, and caspase-3. Relative density expressed as ratios (GRP78, CHOP, and caspase-3/β-actin). **P<0.001 versus control group; *P<0.01, **P<0.001 versus Mn group.

Abbreviations: Mn, manganese; Qct, quercetin.

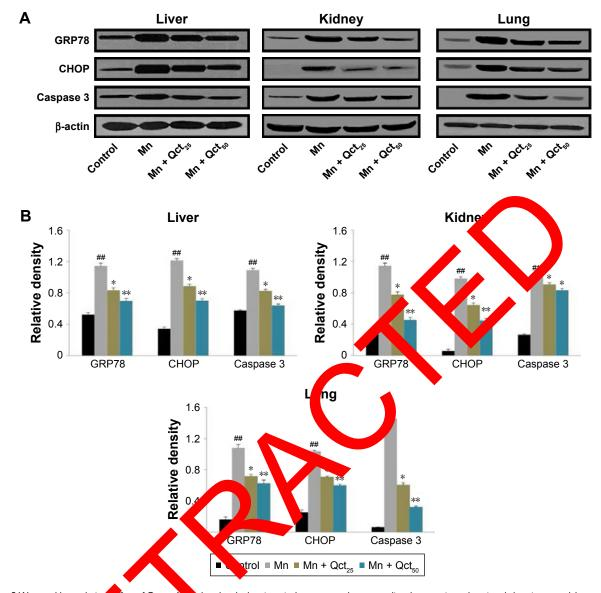

Figure 8 Western blot analysis defect of Qct on No duced endoplasmic reticulum stress and stress-mediated apoptosis markers in subchronic rat model.

Notes: (A) Expression of G10-8, CHOP, and caspases oteins in the liver, kidney, and lung in different treatment groups; (B) normalization of protein expression by relative density analysis of KP78, CHOP, and caspase-3. Relative density expressed as ratios (GRP78, CHOP, and caspase-3/β-actin). ##P<0.001 versus control group; *P<0.01, **P<0.001 versus 4n group.

Abbreviations: Mn, mangan tt, quercetir

Studies have sughted a peter antioxidant capable of suppressit poxidate crimitated events within tissue.^{34,35} The protective sect of natural antioxidants, of which Qct is one, is remarkable on Mn toxicity. Recently, it was found that Qct exhibited beneficial effects in preclinical research against Mn toxicity.³⁴

Several serum enzymes are used as indicators or markers for hepatocellular injuries, such as ALT and AST. ³⁶ Injured on liver release those cytosolic enzymes (ie, ALT and AST) in the blood cause elevation of their concentration in blood. ^{37,38} From liver-function tests, we found that serum ALT and AST were significantly increased in rats treated with Mn. Interestingly, Qct treatment significantly reduced elevated ALT and AST levels in the acute and subchronic models (Figures 1 and 2).

The kidney is one of the most commonly affected organs after exposure to toxic metals.³⁹ Creatinine, an indicator of kidney function, is increased during kidney failure or nephrotoxicity.⁴⁰ Our results showed increased creatinine levels in the group treated with Mn, which may have been due to its nephrotoxic effect. Furthermore, Qct treatment significantly reduced creatinine levels in the acute and chronic models (Figures 3 and 4).

A CBC test measures several components and features of blood, gives information about the production of all BCs, and identifies the patient's oxygen-carrying capacity through the evaluation of RBCs, Hb, Hct, MCV, MCH, MCHC, platelets and WBCs.⁴¹ Our result showed that Qct treatment significantly reversed Mn-induced alteration of

Bahar et al Dovepress

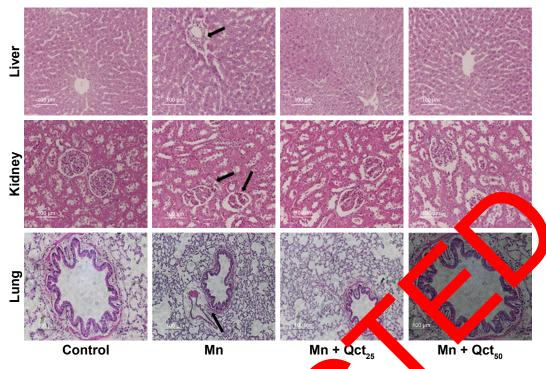

ver, kidney, and lung in a model. Figure 9 Histopathological images showing beneficial effect of Qct against Mn-induced damage Notes: Hepatic histopathology revealed that Mn treatment led to morphological alteration of patic features (arrow indicates zonal necrosis around central vein) compared topathology revealed that control Mn treatment led to to control group, while Mn + Qct groups showed an improvement tissue, with mild necro changes. Renal morphological alteration of renal features (arrows indicate glomerular injury) compared with trol group, while n + Qct groups exhibited protection of tissue, with mild ung features (arrow indicates granulomatous aggregation glomerular injury. Pulmonary lung histopathology revealed that Mn treatment led to morphology alteration around bronchiole) while Mn + Qct groups exhibited protection of tissue with round bronchioles. Abbreviations: Mn, manganese; Qct, quercetin.

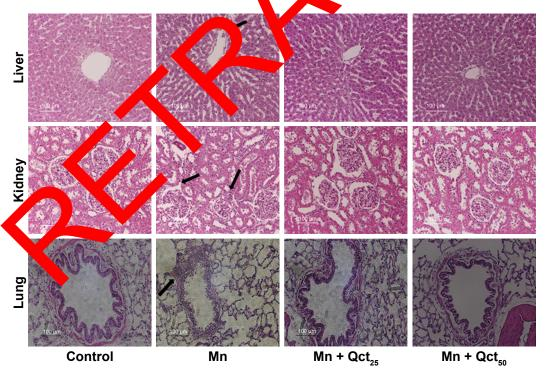

Figure 10 Histopathological images showing beneficial effect of Qct against Mn-induced damage in liver, kidney, and lung in subchronic model.

Notes: Hepatic histopathology revealed that Mn treatment led to morphological alteration of hepatic features (arrow indicates zonal necrosis around central vein) compared to control group, while Mn + Qct groups showed an improvement in tissue, with mild necrotic changes. Renal histopathology revealed that control Mn treatment led to morphological alteration of renal features (arrows indicate glomerular injury) compared with control group, while Mn + Qct groups exhibited protection of tissue, with mild glomerular injury. Pulmonary lung histopathology revealed that Mn treatment led to morphological alteration of lung features (arrow indicates granulomatous aggregation around bronchiole), while Mn + Qct groups exhibited protection of tissue, with mild granulomatous aggregation around bronchioles.

Abbreviations: Mn, manganese; Qct, quercetin.

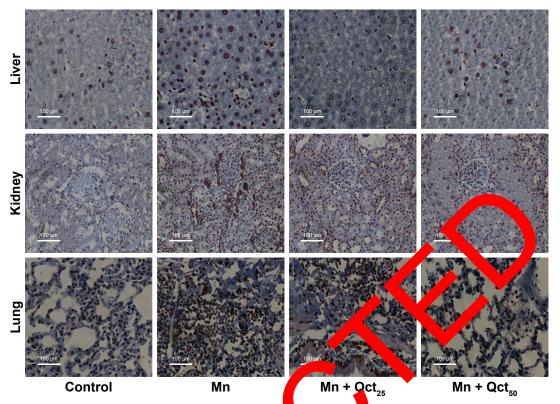

Figure 11 Immunohistochemical observation of the beneficial effect of Qct against Mn-luced oxidative relative to Control group, while Mn + Qct groups attenuated 8-OHdG immunoreactivity.

Abbreviations: Mn, manganese; Qct, quercetin.

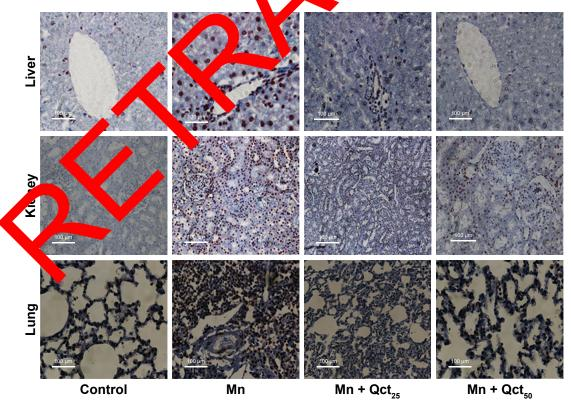

Figure 12 Immunohistochemical observation of beneficial effect of Qct against Mn-induced oxidative marker 8-OHdG in subchronic model.

Notes: Qct treatment showed protective effect of Qct on Mn-induced oxidative stress compared to control group. The Mn group exhibited 8-OHdG immunoreactivity relative to control group, while Mn + Qct groups attenuated 8-OHdG immunoreactivity.

Abbreviations: Mn, manganese; Qct, quercetin.

RBCs, Hb, Hct, MCV, MCH, MCHC, platelets, and WBCs (Tables 1 and 2).⁴¹

We found a significant increase in the number of neutrophils and eosinophils and fewer lymphocytes after treatment with Mn in the acute and subchronic model rats (Figures 3 and 4). Increased neutrophils and eosinophils and fewer lymphocytes act as a causative factor in organ toxicity. 42,43 Moreover, Qct treatment significantly attenuated Mn-induced alteration of hematological parameters. Our peripheral blood smears also showed that Mn treatment elevated the number of neutrophils and macrophages, while Qct treatment effectively counteracted this effect (Figures 5 and 6). 44,45

We examined the effect of Qct on Mn-induced ER stress and ER stress-mediated apoptosis markers, including GRP78, CHOP, and caspase-3. ER-resident protein GRP78 regulates ER stress-signaling pathways, while CHOP and caspase-3 expression is most sensitive to ER stress and led

to apoptosis.^{16,46,47} Our results demonstrated that GRP78, CHOP, and caspase-3 activities were increased with Mn treatment. However, Qct treatment effectively reversed Mn-induced GRP78, CHOP, and caspase-3 activities in acute and subchronic rat models (Figures 7 and 8).

With regard to the protective effect of Qct against Mn toxicity in acute and subchronic models, we observed histopathological features of liver, kidney, and lung tissue (Figures 9 and 10). We found that there were no abnormal histological changes in liver, kidney, or lung tissue of the control group, while the Mn group showed rep architectural changes in tissue. 48,49 The Mn + Qct coups show a protective effect against Mn toxicity and naintained t normal architecture of the tissues. Pently, it s repor d that Oct decreases liver damage a mice th nonnolic steatonti I dammatory and antioxidant hepatitis, due to its know. properties.⁵⁰ Live in the Marroup wed morphological

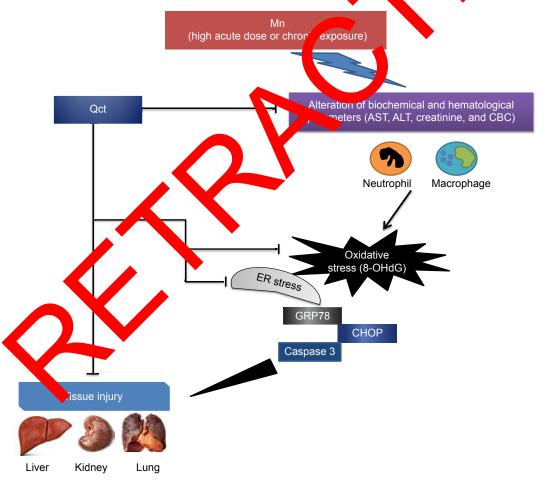

Figure 13 The proposed mechanism of the protective role of Qct against Mn-induced tissue (liver, kidney, and lung) injury.

Notes: High acute dose or chronic exposure of Mn causes alteration of biochemical and hematological parameters, including AST, ALT, creatinine, and CBC, which leads to induction of neutrophil and macrophage activities, followed by oxidative stress (8-OHdG). Oxidative stress leads to ER stress and ER stress-mediated apoptosis proteins (GRP78, CHOP, and caspase-3), resulting in tissue (liver, kidney, and lung) injury. Qct effectively attenuates Mn-induced organ (liver, kidney, and lung) injury through regulation of biochemical and hematological parameters (ALT, AST, creatinine, and CBC), followed by reduction of oxidative damage, ER stress, and ER stress-mediated apoptosis.

Abbreviations: CBC, complete blood count; ER, endoplasmic reticulum; Mn, manganese; Qct, quercetin.

alteration of hepatic features, especially zonal necrosis around the central vein, compared to the control group, while the Mn + Qct groups displayed protection of hepatic cells with mild-moderate necrotic changes. 50 Liu et al suggested that Oct could protect rat kidney against lead-induced injury by improving renal function, attenuating histopathologic changes, reducing ROS production, renewing activities of antioxidant enzymes, and decreasing DNA oxidative damage and apoptosis.51 Kidneys in the Mn group showed histological alteration of renal features, especially glomerular injury, while the Mn + Qct groups exhibited an improvement in renal damage with mild-moderate recovery. Lungs of the Mn group exhibited morphological alteration of pulmonary features, especially granulomatous aggregation around bronchioles, while the Mn + Qct groups displayed protection of pulmonary damage with mild-moderate morphological change.

Oxidative stress is an important factor in the pathogenesis of any diseases, and 8-OHdG is a specific oxidative stress marker for DNA oxidation.⁵² Our previous study showed significant elevation in 8-OHdG in an Mn-treated group when compared to the control group. 15 This elevation of 8-OHdG levels can be described by the formation of excessive ROS due to oxidative alteration of macromolecules and consequent genomic unsteadiness. 50,53 In the present we found that 8-OHdG expression in the liver, kidney lung was elevated in Mn-exposed rats compa control rats in acute and subchronic mo 8-OHdG expression was effectively course racted group rats (Figures 11 and 12). 48,51 It has reported that nt scavenge Qct is a direct antioxidant and of ROS that decrease oxidation of DNA bases modulation of antioxidant pathways.52-57 The present study uggests Qct could be a substantially prinising rgan-protective agent against toxic Mn effects approaps against other toxic metals, chemicals, o

Cordusio

Our study monstrated that Qct effectively attenuated Mn-induced van (liver, kidney, and lung) injury through regulation of blochemical and hematological parameters (ALT, AST, creatinine, and CBC), followed by reduction in oxidative damage, ER stress, and ER stress-mediated apoptosis (Figure 13). The present study suggests that Qct could be a substantially promising organ-protective agent against Mn toxic effects and perhaps against other toxic metals, chemicals, or drugs. However, additional studies are needed to determine the exact protective mechanism and long-term benefits of Qct on health.

Acknowledgments

We wish to thank Mr Raghupatil Junjappa and Hafiz Maher Ali Zeeshan, Department of Pharmacology, Medical School, Chonbuk National University, South Korea for their excellent technical assistance. This research was supported by the Basic Science Research Program through the National Research Foundation of Korea (NRF), funded by the Ministry of Education (NRF-2016R1A2B4015514).

Author contributions

This research was designed by EP and T. Y. HJC and SYH provided conceptual and tech real guidanc for all aspects of the research. EB, GHL, HYL, WKK, and M I planned and performed in vivo rat exteriments. Intopath logical examination was performed by KPC and McC. The manuscript was written by EB and JOY, and sommented on by all authors. All a more contributed to lard data analysis, drafting and critically regising the page and agree to be accountable for all aspects of the work.

Disclosure

he authors report no conflicts of interest in this work.

References

- n CL, Ensunsa JL, Watson MH, et al. Nutritional aspects of manganese from experimental studies. *Neurotoxicology*. 1999;20(2–3): 213–223
- Stephenson AP, Schneider JA, Nelson BC, et al. Manganese-induced oxidative DNA damage in neuronal SH-SY5Y cells: attenuation of thymine base lesions by glutathione and N-acetylcysteine. *Toxicol Lett*. 2013;218(3):299–307.
- Guilarte TR. Manganese and Parkinson's disease: a critical review and new findings. Environ Health Perspect. 2010;118(8):1071–1080.
- Aschner M, Aschner JL. Manganese neurotoxicity: cellular effects and blood-brain barrier transport. *Neurosci Biobehav Rev.* 1991;15(3): 333–340.
- Hudnell HK. Effects from environmental Mn exposures: a review of the evidence from non-occupational exposure studies. *Neurotoxicology*. 1999:20(2–3):379–397.
- Brurok H, Schjøtt J, Berg K, Karlsson JO, Jynge P. Manganese and the heart: acute cardiodepression and myocardial accumulation of manganese. *Acta Physiol Scand*. 1997;159(1):33–40.
- Schenkel-Brunner H, Cartron JP, Doinel C. Localization of bloodgroup A and I antigenic sites on inside-out and rightside-out human erythrocyte membrane vesicles. *Immunology*. 1979;36(1):33–36.
- Brurok H, Berg K, Sneen L, Grant D, Karlsson JO, Jynge P. Cardiac metal contents after infusions of manganese: an experimental evaluation in the isolated rat heart. *Invest Radiol*. 1999;34(7):470–476.
- Davis JM. Methylcyclopentadienyl manganese tricarbonyl: health risk uncertainties and research directions. *Environ Health Perspect*. 1998;106(Suppl 1):191–201.
- Crossgrove J, Zheng W. Manganese toxicity upon overexposure. NMR Biomed. 2004;17(8):544–553.
- Han J, Lee JS, Choi D, et al. Manganese(II) induces chemical hypoxia by inhibiting HIF-prolyl hydroxylase: implication in manganeseinduced pulmonary inflammation. *Toxicol Appl Pharmacol*. 2009; 235(3):261–267.

Dovepress

- Roels H, Lauwerys R, Buchet JP, et al. Epidemiological survey among workers exposed to manganese: effects on lung, central nervous system, and some biological indices. Am J Ind Med. 1987;11(3):307–327.
- Yoon H, Kim DS, Lee GH, Kim KW, Kim HR, Chae HJ. Apoptosis induced by manganese on neuronal SK-N-MC cell line: endoplasmic reticulum (ER) stress and mitochondria dysfunction. *Environ Health Toxicol*. 2011;26:e2011017.
- Yoon H, Lee GH, Kim DS, Kim KW, Kim HR, Chae HJ. The effects of 3, 4 or 5 amino salicylic acids on manganese-induced neuronal death: ER stress and mitochondrial complexes. *Toxicol In Vitro*. 2011; 25(7):1259–1268.
- Bahar E, Lee GH, Bhattarai KR, et al. Polyphenolic extract of *Euphorbia supina* attenuates manganese-induced neurotoxicity by enhancing anti-oxidant activity through regulation of ER stress and ER stress-mediated apoptosis. *Int J Mol Sci.* 2017;18(2):E300.
- Bahar E, Kim H, Yoon H. ER stress-mediated signaling: action potential and Ca²⁺ as key players. *Int J Mol Sci.* 2016;17(9):E1558.
- Bahar E, Akter KM, Lee GH, et al. β-Cell protection and antidiabetic activities of *Crassocephalum crepidioides* (Asteraceae) Benth. S. Moore extract against alloxan-induced oxidative stress via regulation of apoptosis and reactive oxygen species (ROS). *BMC Complement Altern Med.* 2017;17(1):179.
- Kawabata K, Kawai Y, Terao J. Suppressive effect of quercetin on acute stress-induced hypothalamic-pituitary-adrenal axis response in Wistar rats. *J Nutr Biochem.* 2010;21(5):374–380.
- Eldahshan OA, Abdel-Daim MM. Phytochemical study, cytotoxic, analgesic, antipyretic and anti-inflammatory activities of *Strychnos nux-vomica*. Cytotechnology. 2015;67(5):831–844.
- Harwood M, Danielewska-Nikiel B, Borzelleca JF, Flamm GW, Williams GM, Lines TC. A critical review of the data related to the safety of quercetin and lack of evidence of in vivo toxicity, including lack of genotoxic/carcinogenic properties. *Food Chem Toxicol*. 2007; 45(11):2179–2205.
- Formica JV, Regelson W. Review of the biology of quercetin an related bioflavonoids. Food Chem Toxicol. 1995;33(12):1061–1080.
- Li Y, Yao J, Han C, et al. Quercetin, inflammation armunity. Nutrients. 2016;8(3):167.
- Wünsch B, Diekmann H, Höfner G. Stereosele we synthetis and CNS activity of novel tricyclic amines. *Phan vie.* 19 87–91.
- 24. Mahesh T, Menon VP. Quercetin allievate and oxidative less in streptozotocin-induced diabetic rats. *Phytograps*, 2004;18(2), 3–127.
- Liu CM, Sun YZ, Sun JM, Ma JQ, Cong C. It rective role of paercetin against lead-induced inflammatory response in a clidney through the ROS-mediated MAPKs and ArkB pathway. Biot by Biophys Acta. 2012;1820(10):1693–179
- 26. Ansar S, Siddiqi NJ, Z, Yar S, G, and MA, Abudawood M. Hepatoprotective effect of quere by applement on against acrylamide-induced DNA decreases in Wis Trats. *BM Complement Altern Med.* 2016;16(1):201.
- Alam R.Z. Leid E.H., Jam TS. Presective role of quercetin against hematoto, and in the feets of furan in rats. *Environ Sci Pollut Res Inc.* 1;24(4):3780–3789.
- Camargo CA, Silva ME, da Silva RA, Justo GZ, Gomes-Marcondes MC, Ao, a H. Inhibition of tumor growth by quercetin with increase of survival and prevention of cachexia in Walker 256 tumor-bearing rats. *Biochem Biophys Res Commun.* 2011;406(4):638–642.
- Su JF, Guo CJ, Wei JY, Yang JJ, Jiang YG, Li YF. Protection against hepatic ischemia-reperfusion injury in rats by oral pretreatment with quercetin. *Biomed Environ Sci.* 2003;16(1):1–8.
- Wang J, Zhang YY, Cheng J, Zhang JL, Li BS. Preventive and therapeutic effects of quercetin on experimental radiation induced lung injury in mice. *Asian Pac J Cancer Prev*. 2015;16(7):2909–2914.
- Kitazawa M, Anantharam V, Yang Y, Hirata Y, Kanthasamy A, Kanthasamy AG. Activation of protein kinase Cδ by proteolytic cleavage contributes to manganese-induced apoptosis in dopaminergic cells: protective role of Bcl-2. *Biochem Pharmacol*. 2005;69(1):133–146.

- 32. Latchoumycandane C, Anantharam V, Kitazawa M, Yang Y, Kanthasamy A, Kanthasamy AG. Protein kinase Cδ is a key downstream mediator of manganese-induced apoptosis in dopaminergic neuronal cells. *J Pharmacol Exp Ther.* 2005;313(1):46–55.
- 33. Roth JA. Homeostatic and toxic mechanisms regulating manganese uptake, retention, and elimination. *Biol Res.* 2006;39(1):45–57.
- Gawlik M, Gawlik MB, Smaga I, Filip M. Manganese neurotoxicity and protective effects of resveratrol and quercetin in preclinical research. *Pharmacol Rep.* 2017;69(2):322–330.
- Adedara IA, Subair TI, Ego VC, Oyediran O, Farombi EO. Chemoprotective role of quercetin in manganese-induced toxicity along the brain-pituitary-testicular axis in rats. *Chem Biol Interact*. 2017;263: 88–98.
- Khoo ZY, Teh CC, Rao NK, Chin JH. Evaluation of the toxic effect of star fruit on serum biochemical parameters.
 barmacogn Mag. 2010;6(22):120–124.
- 37. Ramaiah SK. A toxicologist guide to e diagnostic interestation of hepatic biochemical parameters. *Food. them Toxicol.* 007;45(9): 1551–1557.
- Wiwi CA, Gupte M, Wax an DJ. Sexually through C P450 gene expression in liver-specify aeptaccyt caclear fact condeficient mice. *Mol Endocrinol*. 2004;18: 1975–387.
- 39. Tchounwou PB, Y Jou Co. dolla AK dtton DJ. Heavy metal toxicity and the vironment. E. 2017 J1:133–164.
- 40. Yoshizumi V. J. Larounis C. Eff. Creatine supplementation on renal function. *J Herocharmacother*. 2004;4(1):1–7.
- 41. George Cov B, Parker K, anderstanding the complete blood count with differential. *J Perianesth* 2003;18(2):96–117.
- 42. If R, Huang H, Zhang Z, Wang FS. The role of neutrophils in the velopment of his diseases. *Cell Mol Immunol*. 2014;11(3):224–231.
- 43. I rouda T, Akuts I, Nakajima K, et al. [The role of eosinophils, new phils and emphocytes for the development of bronchial hyperrespons. In a guinea pig model of asthma]. *Nihon Kyobu Shikkan kkai Zasshi*. 1990;28(10):1288–1293. Japanese.
- 44 Sen ie M, Jingzhi Y, Dongjie W, Dongming Z, Xiaoguang C. Total coumarins from *Hydrangea paniculata* protect against cisplatin-induced acute kidney damage in mice by suppressing renal inflammation and apoptosis. *Evid Based Complement Alternat Med.* 2017; 2017:5350161.
- Kang KP, Kim DH, Jung YJ, et al. Alpha-lipoic acid attenuates cisplatininduced acute kidney injury in mice by suppressing renal inflammation. Nephrol Dial Transplant. 2009;24(10):3012–3020.
- Wang M, Wey S, Zhang Y, Ye R, Lee AS. Role of the unfolded protein response regulator GRP78/BiP in development, cancer, and neurological disorders. *Antioxid Redox Signal*. 2009;11(9):2307–2316.
- 47. Yoshida H, Matsui T, Yamamoto A, Okada T, Mori K. XBP1 mRNA is induced by ATF6 and spliced by IRE1 in response to ER stress to produce a highly active transcription factor. *Cell*. 2001;107(7):881–891.
- Singh DP, Mani D. Protective effect of triphala rasayana against paracetamol-induced hepato-renal toxicity in mice. *J Ayurveda Integr* Med. 2015;6(3):181–186.
- Otuechere CA, Abarikwu SO, Olateju VI, Animashaun AL, Kale OE. Protective effect of curcumin against the liver toxicity caused by propanil in rats. *Int Sch Res Notices*. 2014;2014:853697.
- Marcolin E, Forgiarini LF, Rodrigues G, et al. Quercetin decreases liver damage in mice with non-alcoholic steatohepatitis. *Basic Clin Pharmacol Toxicol*. 2013;112(6):385–391.
- Liu CM, Ma JQ, Sun YZ. Quercetin protects the rat kidney against oxidative stress-mediated DNA damage and apoptosis induced by lead. *Environ Toxicol Pharmacol*. 2010;30(3):264–271.
- Subash P, Gurumurthy P, Sarasabharathi A, Cherian KM. Urinary 8-OHdG: a marker of oxidative stress to DNA and total antioxidant status in essential hypertension with south Indian population. *Indian J Clin Biochem.* 2010;25(2):127–132.
- Azad N, Rojanasakul Y, Vallyathan V. Inflammation and lung cancer: roles of reactive oxygen/nitrogen species. *J Toxicol Environ Health B Crit Rev.* 2008;11(1):1–15.

- Abdou RH, Saleh SY, Khalil WF. Toxicological and biochemical studies on *Schinus terebinthifolius* concerning its curative and hepatoprotective effects against carbon tetrachloride-induced liver injury. *Pharmacogn Mag.* 2015;11(Suppl 1):S93–S101.
- Boots AW, Haenen GR, Bast A. Health effects of quercetin: from antioxidant to nutraceutical. Eur J Pharmacol. 2008;585(2–3):325–337.
- Costa LG, Garrick JM, Roquè PJ, Pellacani C. Mechanisms of neuroprotection by quercetin: counteracting oxidative stress and more. *Oxid Med Cell Longev*. 2016;2016:2986796.
- Calabrese V, Cornelius C, Dinkova-Kostova AT, Calabrese EJ, Mattson MP. Cellular stress responses, the hormesis paradigm, and vitagenes: novel targets for therapeutic intervention in neurodegenerative disorders. *Antioxid Redox Signal*. 2010;13(11):1763–1811.
- Ramesh N, Dangott B, Salama ME, Tasdizen T. Isolation and two-step classification of normal white blood cells in peripheral blood smears. *J Pathol Inform*. 2012;3:13.
- Nakada K, Fujisawa K, Horiuchi H, Furusawa S. Studies on morphology and cytochemistry in blood cells of ayu *Plecoglossus altivelis altivelis*. *J Vet Med Sci.* 2014;76(5):693–704.
- Woronzoff-Dashkoff KK. The Wright-Giemsa stain: secrets revealed. Clin Lab Med. 2002;22(1):15–23.
- Horobin RW, Walter KJ. Understanding Romanowsky staining I: the Romanowsky-Giemsa effect in blood smears. *Histochemistry*. 1987; 86(3):331–336.

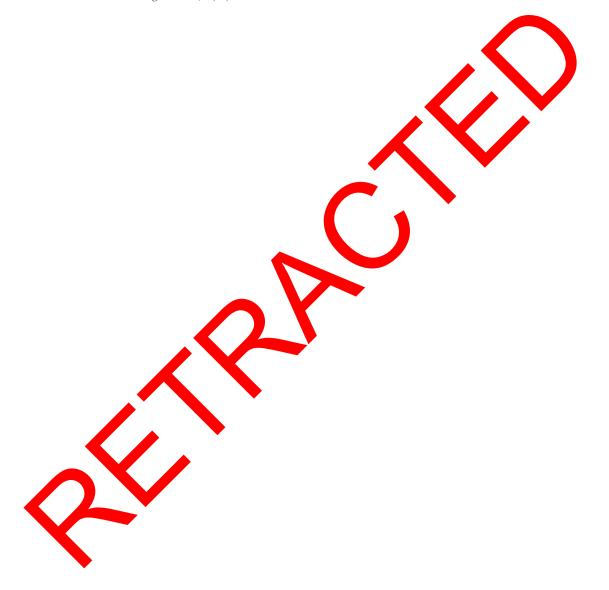

Drug Design, Development and Therapy

Publish your work in this journal

Drug Design, Development and Therapy is an international, peerreviewed open-access journal that spans the spectrum of drug design and development through to clinical applications. Clinical outcomes, patient safety, and programs for the development and effective, safe, and sustained use of medicines are the features of the journal, which has also been accepted for indexing on PubMed Central. The manuscript management system is completely online and includes a very quick and fair peer-review system, which is all easy to use. Visit http://www.dovepress.com/testimonials.php to read real quotes from published authors.

 $\textbf{Submit your manuscript here:} \ \texttt{http://www.dovepress.com/drug-design-development-and-therapy-journal} \\$

Dovepress