Aberrant CEACAMI9 expression is associated with metastatic phenotype in penile cancer

Xiheng Hu¹ Mingfeng Chen¹ Yangle Li¹ Yin Wang² Sailan Wen² Fu Jun³

¹Department of Urology, Xiangya Hospital, Central South University, Changsha, Human 410008, P.R. China; ²Department of Pathology, Xiangya Hospital, Central South University, Changsha, Human 410008, P.R. China; ³Laboratory of Oncology Research, Department of Oncology, Xiangya Hospital, Central South University, Changsha, Human 410008, P.R. China **Objective:** A greater knowledge of the mechanisms of the pathogenesis of penile cancers may assist in the development of more tailored targeted therapy. Herein, we aimed to evaluate the expression of CEACAM19 in penile cancer and to explore its regulatory mechanisms.

Material and methods: This retrospective study enrolled 64 penile cancer patients who underwent penectomy between 2011 and 2015. CEACAM19 expression in tissues was detected by immunohistochemistry, which was analyzed in association with clinicopathological parameters. Kaplan—Meier analysis was performed to evaluate the relationship between CEACAM19 expression and prognosis of patients with penile cancer. Cell Counting Kit-8 assay and clonogenic assay were used to evaluate the cell viability and tumorigenic potential of penile cancer cell line, respectively; wound healing assay and transwell invasion assay were conducted to evaluate the effect of CEACAM19 depletion on cell migration and invasion in penile cancer cells; CEACAM19 protein expression was analyzed by Western blotting. Culture supranatant matrix metalloproteinase 2/9 (MMP2/9) was detected by ELISA.

Results: CEACAM19 was differentially expressed in non-cancerous and penile cancer tissues. Over-expression of CEACAM19 was significantly associated with nodal and distant metastasis, and predicted unfavorable cancer-specific survival in penile cancer. Depletion of CEACAM19 expression suppressed cell proliferation, reduced colony formation, and attenuated cell migration and invasion in Penl1 cells. Furthermore, knockdown of CEACAM19 expression attenuated the levels of p-Smad2/3 and reduced secretion of MMP2/9 in Penl1 cells. The effects of CEACAM19 might result from its function in regulating the Smad2/3 activation, as inhibition on Smad2/3 activation suppressed cell migration and invasion and reduced MMP2/9 secretion in Penl1 cells. **Conclusion:** Over-expression of CEACAM19 might serve as a potential prognostic biomarker for clinical management of penile cancer. Strategies targeting CEACAM19-regulated signaling pathways may have a therapeutic benefit in penile cancer.

Keywords: penile cancer, CEACAM19, prognosis, metastasis

Introduction

Penile cancer, a relatively rare cancer, arises from the squamous epithelium of the glans, coronal sulcus, or inner preputial surface. Penile squamous cell carcinoma comprises the majority of cases of penile cancer. Currently, surgical operation is recommended as the major treatment for penile cancer. Besides the surgical approach, brachytherapy, chemotherapy, and targeted therapy were also applied in the clinical management of penile cancer. Clinical outcomes of penile cancer are associated with tumor grade, pathological subtype, human papilloma virus (HPV) status, and clinical stage, with the presence of inguinal nodal metastases being the most important prognostic factor for cancer-specific survival (CSS). Despite considerable progresses in clinical

Correspondence: Fu Jun Laboratory of Oncology Research, Department of Oncology, Xiangya Hospital, Central South University, 87 Xiangya road, Changsha 410008, P.R. China Email 15695743@qq.com



treatment, the survival of the patients with penile cancer has not improved during the previous 20 years.⁵

Biomarkers are increasingly used in cancer diagnosis and clinical management. Improved understanding of the molecular/genetic mechanisms relating to the development of penile cancer has allowed for the clinical use of newer biomarkers.6 Some molecular markers have already been studied in penile cancer, including HPV, p53, p16, SCC antigen, Ki-67, and Wnt/β-catenin.⁶⁻⁹ These markers are not good predictors of tumor progression/metastasis. The gene carcinoembryonic antigen related cell adhesion molecule 19 (CEACAM19) belongs to the CEACAM subfamily of the carcinoembryonic antigen family. The CEACAM19 gene is mapped to human chromosome 19q13.2 and is made up of eight exons interspaced with seven introns. The encoded protein contains two immunoglobulin-like transmembrane domains and a conserved motif of eukaryotic translation initiation factors (10). CEACAM19 is found to be mainly expressed in the prostate, uterus, fetal brain, mammary, adrenal gland, skeletal muscle, small intestine, and kidney.¹⁰ Dysregulated CEACAM19 expression was observed in breast cancer and may serve as a biomarker for breast cancer progression.^{11,12} Herein, we sought to examine the expression of CEACAM19 in penile cancer and to determine its association with clinicopathological features. Our findings suggested that over-expression CEACAM19 was significantly associated with nodal status and distant metastasis in penile cancer. Therefore, CEACAM19 might be potentially useful as a novel biomarker or therapeutic target for penile cancer.

Materials and methods

Patient cohort

The patients enrolled in this study (n=64) were performed penectomy and diagnosed with penile cancer (2011–2015) in Xiangya Hospital Central South University. Patients with known chemotherapy or brachytherapy before the surgery were excluded from the study. The research protocols were approved by the institutional research ethics committee in Xiangya Hospital with written informed consent acquired from all the patients (No. 201805847). This study was conducted in accordance with the Declaration of Helsinki. The cases were reviewed by two genitourinary pathologists (YW and SW). Representative paraffin-embedded archival blocks were used for sectioning (4 µm thickness). All patients were prescribed a follow-up regimen based on the National Comprehensive Cancer Network guidelines, with physical examination every 6 months. Cancer and vital status were recorded by clinical follow-up at our department (median

follow-up: 50.5 months). TNM staging was assigned based on the American Join Committee on Cancer, seventh edition.

Reagents and cell line

Primary antibodies are obtained from the following sources: CEACAM19 (HPA052865, Sigma, St. Louis, MO, USA); p-Smad2/3, Smad2/3, and β -actin (Cell Signaling, Beverly, MA, USA). Human penile cancer cell line Penl1 was kindly provided by Prof Hui Han (Department of Urology, Cancer hospital, Sun Yat-sen University). The use of Penl1 in this study was approved by the institutional research ethics committee in Xiangya Hospital, Central South University. Penl1 was routinely cultured in DMEI supplemented with 10% FBS (Hyclone, Logan, UT, USA), 4 mM glutamine, 100 U/mL penicillin, and 100 μ g/mL streptomycin. Lentiviral plasmids expressing scramble (Scr) or shCEACAM19 was purchased from Genecopoeia Inc. (Rockville, MD, USA). The packaging procedure for lentiviral shRNAs was conducted as described previously.

Immunohistochemistry (IHC)

IHC on tissue sections were performed as described previously.14 Briefly, the sections were dewaxed in xylene, rehydrated with graded alcohols, and subjected to heat-induced epitope retrieval. The sections were then incubated overnight at 4°C with a rabbit polyclonal anti-CEACAM19 antibody (dilution, 1:50), followed by incubation with a horseradish peroxidase conjugated goat anti-rabbit secondary antibody (DAKO Denmark A/S, Glostrup, Denmark) for 30 minutes at room temperature. Immunochemical staining were visualized by reaction with 3,3'-diaminobenzidine and hydrogen peroxide chromogen substrate (DAKO). Slides were counterstained with hematoxylin and mounted with coverslip. The negative controls were incubated with isotype rabbit IgG. CEACAM19 expression was scored by two clinical pathologists (YW and SW). Immunostaining of CEACAM19 was assessed using a scoring system as described previously. 15 The staining positivity (≥30%) was regarded as over-expression.

HPV detection

HPV detection was conducted by SPF10 polymerase chain reaction and DEIA as described previously. ¹⁶ Briefly, total genomic DNA was extracted from FFPE tissue material using Qiagen QIAamp DNA Micro Kit. Each DNA isolation run and PCR run contained HPV positive and negative controls. Specimens were tested for HPV DNA by PCR amplification/typing using the HPV SPF10 PCR DEIA assay (Labo Biomedical Products, Rijswijk, Netherlands).

Clonogenic survival assay

Clonogenic survival assay was used to measure the tumorigenic potential of Penl1 cells.¹⁷ Briefly, Penn1 cells (5×10²) were plated in 6 cm culture dishes, and cultured for 12 days, and the number of surviving colonies (defined as a colony with >50 cells) was stained with 0.5% crystal violet and counted.

Cell viability analysis

Cell viability was determined by Cell Counting Kit-8 (CCK-8) assay (Dojindo Laboratories, Kumamoto, Japan) as described previously. Briefly, Penl1 cell were seeded (2×10^3 cells/well) into 96-well plates. After different time point in culture, CCK-8 solution ($10\,\mu\text{L}$) was added and incubated for 1 hour at 37°C. The OD value (absorbance) was measured at 450 nm by Infinite F50 microplate reader (Tecan Group AG, Männedorf, Switzerland).

Western blot

Western blot was conducted as described previously. ¹⁹ Briefly, cells were lysed and quantified using Bicinchoninic Acid Protein Assay Kit (Beyotime Biotechnology, Shanghai, P.R. China). Protein lysates (15 μ g) were separated by 10% SDS-PAGE and transferred to Millipore PVDF membranes. Blots were blocked with 5% non-fat dry milk in Tris-buffered saline buffer for 2 hours at room temperature and then incubated with diluted antibodies overnight at 4°C, followed by incubation with horseradish peroxidase-conjugated secondary antibody (Abcam, Cambridge, MA, USA) for 1 hour at room temperature. The blotting signal was visualized using an enhanced chemiluminescence detection reagent (Abcam). β -Actin served as a loading control.

Wound healing assay

Wound healing assay was used to evaluate the cell migration ability as described previously. Briefly, Penl1 cells (5×10^5) were grown in six-well plates for 48 hours until the cells grew confluent. A sterile 200 μ L pipette tip was used to make a scratch wounds in the center of the well. After 24 hours, the distance between the wound sides was measured, respectively.

Transwell invasion assay

Cell invasion assay was performed based on transwell chamber with 8 μ m pores (Corning, Corning, NY, USA) as described previously. ^{22,23} Briefly, Penl1 cells (5×10⁵ cells/well) were seeded in transwell inserts pre-coated with 50 μ L Matrigel (BD Biosciences, San Jose, CA, USA). The plates were incubated for 36 hours at 37°C. The invaded

cells on the bottom surface of the membrane were fixed by dehydrated alcohol, and stained by 0.2% crystal violet solution (Sigma-Aldrich Co., St Louis, MO, USA). After wash with deionized water, Penl1 cells were photographed with Olympus BX43 microscope. The crystal violet in stained cells was eluted by 20% glacial acetic acid and measured with Infinite F50 microplate reader (Tecan, Switzerland) at 570 nm.

Luciferase reporter assay on cancerrelated signaling pathway

Analysis on cancer-related pathways activity was performed using the Cignal Finder Pathway Reporter Arrays (SA Biosciences, Fredrick, MD, USA) as described previously.¹⁴ Penl1 cells were seeded into a 96-well white plate and incubated overnight at 37°C. Transient transfection was conducted by adding plasmid construct of transcription factor-responsive reporter of each signaling pathway and controls to cells and incubated overnight in a 37°C incubator. Then, cells were further incubated for 48 hours. Each transfection condition was carried in triplicates. After 48 hours, the changes in expression of each pathway in cells with or without CEACAM19 depletion were determined by measuring the generated firefly and Renilla luminescent signals using the Dual-Glo Luciferase Assay system (Promega, Madison, WI, USA) on the Glomax machine (Promega). The relative luciferase units were determined by dividing the firefly to Renilla luciferase activity ratio. The luciferase activity of Scr shRNA control was regarded as 100%.

ELISA for MMP2 and MMP9

Cell supernatant was centrifuged at 12,000 g for 15 minutes at 4°C. MMP2 ELISA kits (Sigma) and MMP9 ELISA kits (Sigma) were used to measure the levels of secreted MMP2 and MMP9 by Penl1 cells, respectively, according to the manufacturer's instructions.²⁴

Statistical analysis

The statistical software package SPSS 16.0 was used in this study. Descriptive statistics were used to summarize clinicopathological features. Survival analysis was performed using the Kaplan–Meier method to determine overall CSS. The log-rank test was used to compare survival curves. Multivariable Cox regression analysis was conducted to identify the prognostic factors that influence CSS. Single comparisons were performed using Student's *t*-test. Two-sided *P*-values <0.05 were considered significant.

Dovepress

Results

CEACAM19 was differentially expressed in non-cancerous penile tissues and penile cancers

CEACAM19 expression in penile cancer tissues (n=64) was analyzed by immunohistochemical staining. In noncancerous penile tissues, CEACAM19 immunostaining was low or absent, and confined mostly in the basal cells of the epithelium (Figure 1A). CEACAM19 exhibited differential immunostaining in the penile cancer samples (Case 1-3, CEACAM19 over-expression; Case 4-6, CEACAM19 low expression). Overall, 30 (46.88%) cases showed CEACAM19 over-expression (staining positivity $\geq 30\%$). In most cases, CEACAM19 exhibited cytoplasmic and nuclear staining in penile cancer tissues (Figure 1A). The clinicopathological features of the study cohort are summarized in Table 1. As shown in Table 1, over-expression of CEACAM19 was significantly related to distant metastasis (P=0.021) and lymph node metastasis (P=0.000), but not to age (P=0.205), differentiation (P=0.676), histological subtype (P=0.420), T stage (P=0.380), or HPV status (P=0.384). We also conducted further analysis on the relationship between nodal status and other clinicopathological parameters. As shown in Table 2, clinicopathological parameters such as differentiation (P=0.048) and metastasis stage (P=0.001) were also significantly associated with nodal status. Kaplan-Meier survival analysis showed that over-expression of CEACAM19 was associated with unfavorable CSS (P=0.001, Figure 1B). Consistent with previous studies, the status of lymph node metastasis could also predict the prognosis in our study cohort (P<0.001, Figure 1C). We also conducted multivariable Cox regression analysis and the results were summarized in Table 3. Our results showed that HPV status (P=0.018), nodal status (P=0.030), histological subtype (P=0.015), and metastasis stage (P=0.003) could serve as independent predictor for CSS. However, CEACAM19 over-expression could not be an independent predictor of CSS (HR 2.29, 95% CI 0.709–7.400, P=0.166).

Knockdown of CEACAM19 expression suppresses cell growth and clonogenesis in PenII cells

We sought to further investigate the oncogenic function of CEACAM19 using Penl1 as cell model of penile cancer. Penl1 cells were transduced with non-targeting Scr or specific shRNA targeting CEACAM19 (shCEACAM19) As shown in

Figure 2A, CEACAM19 expression was significantly reduced in Penl1 cells transduced with shCEACAM19 lentivirus, whereas it was not significantly affected by Scr shRNA. We next examined the effect of CEACAM19 expression on the cell growth of Penl1 cells by CCK-8 assay, and the results showed that shCEACAM19 transduced-Penl1 cells grew slower than those transduced with Scr shRNA (*P*<0.05; Figure 2B). Furthermore, colony formation of Penl1 cells in shCEACAM19 group decreased greatly, as compared with Scr group, (*P*<0.05; Figure 2C).

Depletion of CEACAM19 expression attenuates cell migration and invasion in PenII cells

The metastatic process involves cell scattering, motility, ECM degradation, migration, and invasion through the basement membranes. 19-21 Since over-expression of CEACAM19 was associated with nodal/distant metastasis, we proposed that CEACAM19 might regulate the migration/invasion phenotypes in penile cancer. To examine the effect of CEACAM19 on cancer cell migration in vitro, we performed wound healing assay. We observed a significantly slower wound-healing rate in the cells expressing shCEACAM19 shRNA compared to the Scr control (*P*<0.05; Figure 3A). Transwell invasion assay was also performed in order to examine the effects of CEACAM19 on cell invasion. As shown in Figure 3B, knockdown of CEACAM19 expression attenuated the invasion of Penl1 cells, as compared with Scr control (*P*<0.05).

CEACAM19 regulates oncogenic and metastasis-related signaling pathways in PenII cells

We conducted luciferase reporter assay on cancer-related signaling pathways in penl1 cells. As shown in Figure 4A, knockdown of CEACAM19 led to a dramatic decline of luciferase reporter activity in Smad2/3 pathways (|Log₂ (fold change)|>2), as compared with Scr control (*P*<0.05). The reporter activities of other pathways such as p53, Notch, Shh/Gli displayed mild change in CEACAM19-depleted Penl1 cells (|Log₂ (fold change)|<1). Western blotting analysis confirmed the reduction of p-Smad2/3 levels in CEACAM19-depleted Penl1 cells (Figure 4B). Furthermore, ELISA revealed that depletion of CEACAM19 reduced secretion of two invasion/metastasis-related molecules MMP2 and MMP9 in Penl1 cells (*P*<0.05; Figure 4C).

submit your manuscript | www.dovepress.com

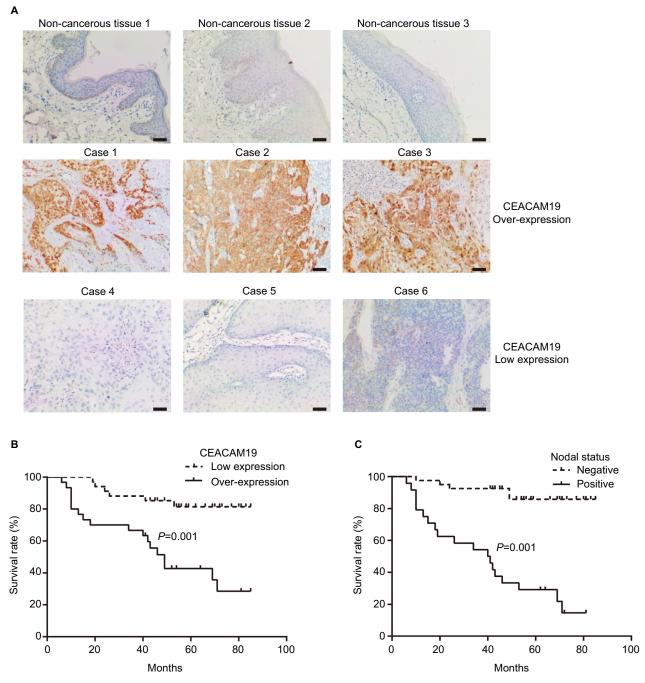

Figure 1
Notes: (A) Expression of CEACAM19 in non-cancer penile tissues and penile cancer. Bars: 100 μm. Upper panel, low expression of CEACAM19 in non-cancer penile tissues (1–3); middle panel, penile cancer cases with over-expression of CEACAM19 (Case 1–3); lower panel, penile cancer cases with low expression of CEACAM19 (Case 4–6).
(B) Over-expression of CEACAM19 in penile cancer was associated with unfavorable CSS. (C) Nodal status predicted unfavorable CSS in penile cancer. The log-rank test was used to compare survival curves.

Abbreviation: CSS, cancer-specific survival.

Inhibition on Smad2/3 activation suppressed cell migration and invasion and reduced MMP2/9 secretion

We showed that knockdown of CEACAM19 led to a decline of Smad2/3 activity in Penl1 cells. Therefore, Smad2/3

signaling might be important in mediating CEACAM19 effect on cell migration and invasion. As shown in Figure 5A, p-Smad2/3 level was potently reduced by TGF-β/Smad2/3 pathway inhibitor SB431542 (Cell Signaling). Furthermore, SB431542 suppressed cell migration and invasion in Penl1 cells (*P*<0.05; Figure 5B and C). ELISA revealed that incuba-

Hu et al Dovepress

Table I Demographic and clinicopathological characteristic of study population associated with CEACAM19 expression

Parameters	CEACAM19	CEACAMI9	χ²/ H	P	
	low expression (%)	over-expression (%)			
Age (years)			1.610	0.205	
<56	19 (55.9)	12 (40.0)			
≥56	15 (44.1)	18 (60.0)			
Differentiation			0.784	0.676	
Low	2 (5.9)	3 (10.0)			
Intermediate	4 (11.8)	5 (16.7)			
High	28 (82.4)	22 (73.3)			
Histological subtype			2.820	0.420 ^a	
Usual	20 (55.8)	21 (81.0)			
Papillary	0 (2.3)	I (0.0)			
Warty	5 (14.0)	4 (14.3)			
Verrucous	9 (27.9)	4 (4.8)			
T stage			0.769	0.380 ^a	
Ta/T1	7 (20.6)	3 (10.0)			
T2	26 (76.5)	24 (80.0)			
T3/T4	I (2.9)	3 (10.0)			
Metastasis			5.334	0.021	
Yes	0 (0.0)	6 (20.0)			
No	34 (100.0)	24 (80.0)			
Nodal status			12.198	0.000	
Negative	28 (82.4)	12 (62.5)			
Positive	6 (17.6)	18 (37.5)			
HPV			0.758	0.384	
Negative	26 (76.5)	20 (66.7)			
Positive	8 (23.5)	10 (33.3)			

Note: ^aNonparametric test.

Abbreviation: HPV, human papilloma virus.

Table 2 Demographic and clinicopathological characteristic of study cohort associated with nodal status

Parameters	Nodal positive (%)	Nodal negative (%)	χ²/ H	P
Age (years)			1.839	0.175
<56	9 (37.5)	22 (55.0)		
≥56	15 (62.5)	18 (45.0)		
Differentiation			3.923	0.048
Low	5 (20.8)	0 (0.0)		
Intermediate	3 (12.5)	6 (15.0)		
High	16 (66.7)	34 (85.0)		
Histological subtype			2.424	0.134ª
Usual	18 (75.0)	23 (57.5)		
Papillary	I (4.2)	0 (0.0)		
Warty	2 (8.3)	7 (17.5)		
Verrucous	3 (12.5)	10 (25.0)		
T stage			0.403	0.525ª
Ta/T1	4 (15.0)	6 (16.7)		
T2	7 (82.5)	33 (70.8)		
T3/T4	13 (2.5)	I (I2.5)		
M stage			11.034	0.001
Yes	6 (25.0)	0 (0.0)		
No	18 (75.0)	40 (100.0)		
HPV			2.494	0.114
Negative	20 (83.3)	26 (65.0)		
Positive	4 (16.7)	14 (32.0)		

Note: ^aNonparametric test.

Abbreviation: HPV, human papilloma virus.

Table 3 Cox proportional hazard model for prognosis associated with clinicopathological parameters and CEACAMI9 expression

Parameters	В	SE	Wald χ²	P	HR	95% CI
HPV status	-1.640	0.692	5.615	0.018	0.194	0.050-0.753
Age	0.033	0.023	1.964	0.161	1.033	0.987-1.081
Differentiation	-0.130	0.380	0.117	0.732	0.878	0.417–1.848
Histological subtype	-0.668	0.274	5.965	0.015	0.513	0.300–0.876
Nodal status	1.365	0.630	4.704	0.030	3.918	1.140-13.457
pT stage	0.785	0.608	1.668	0.197	2.193	0.666–7.217
M stage	2.251	0.755	8.901	0.003	9.498	2.165-41.679
CEACAMI9 expression	0.829	0.598	1.918	0.166	2.290	0.709–7.400

Abbreviation: HPV, human papilloma virus.

Dovepress

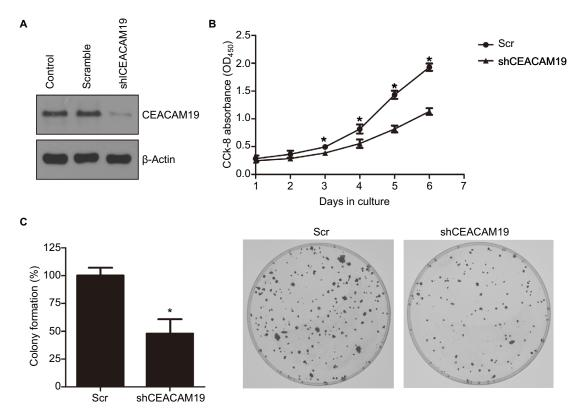

Figure 2 Knockdown of CEACAM19 expression suppresses cell growth and clonogenesis in PenII cells.

Notes: (A) CEACAM19 expression was significantly reduced in PenII cells transduced with shCEACAM19 lentivirus. β-Actin served as a loading control. (B) Knockdown of CEACAM19 expression attenuated cell growth of PenI cells. The CCK-8 absorbance was measured at 450 nm (OD₄₅₀). *P<0.05, Scr vs shCEACAM19. (C) Depletion of CEACAM19 expression reduced clonogenesis of PenII cells. The colony formed in Scr control was regarded as 100%. *P<0.05, Scr vs shCEACAM19. All experiments were performed three times, and data are presented as mean \pm SD. values. *P<0.05, Scr vs shCEACAM19.

Abbreviations: CCK-8, Cell Counting Kit-8; Scr, scramble; shCEACAM19, shRNA targeting CEACAM19.

tion with SB431542 reduced secretion of MMP2 and MMP9 in Penl1 cells (*P*<0.05; Figure 5D).

Discussion

The primary treatment for penile cancer is surgery.²⁵ Although surgery alone can cure most of patients with local disease, the clinical outcome for patients with advanced penile cancer still remains poor.²⁶ Regional lymph node

metastasis is the most important prognostic factor for predicting cancer-related survival.²⁶ Other clinicopathological factors such as HPV status and histological subtype could also serve as predictor for patient survival in penile cancer.^{26–28} Prognostic biomarkers for the development of lymph node metastasis are being intensively investigated. Squamous cell carcinoma antigen, proliferating cell nuclear antigen, cyclin D1, as well as other markers have been studied with limited

Hu et al Dovepress

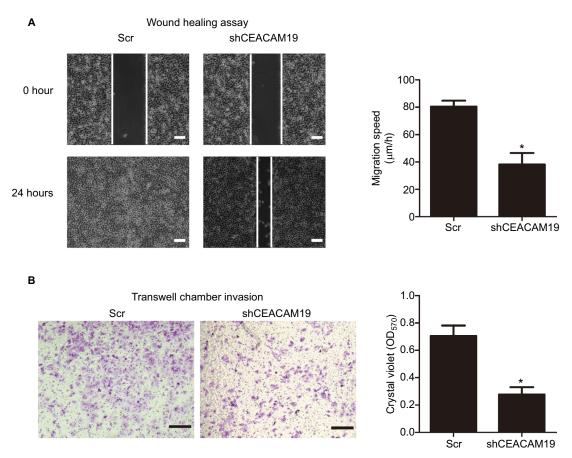

Figure 3 Depletion of CEACAM19 expression inhibits cell migration and invasion in PenII cells.

Notes: (A) Wound healing assay. The migration of the cells to the wound was measured at 0 and 24 hours after scratch. The representative fields were photographed; the relative healing rates were quantified with measurements of the gap sizes after the culture. Three different areas in each assay were chosen to measure the distances of migrating cells to the origin of the wound. Bars: 100 μm. *P<0.05, Scr vs shCEACAM19. (B) Transwell invasion assays with PenII cells were performed in Scr control and shCEACAM19 group. Crystal violet assay (OD₅₇₀) was conducted to evaluate cell migration and invasion capability. Bars: 100 μm. All experiments were performed three times, and data are presented as mean ± SD. values. *P<0.05, Scr vs shCEACAM19.

Abbreviations: Scr, scramble; shCEACAM19, shRNA targeting CEACAM19.

clinical utility in penile cancer.⁶ However, none of them can predict lymph node status or exhibit prognostic value.⁶ It is urgent to identify reliable biomarkers for the early diagnosis of nodal metastasis of penile cancer.

Several biomarkers have been under clinical investigation for their potential of predicting lymph node metastasis. Lopes et al showed that p53 expression could serve as a new prognostic factor for lymph node metastasis in penile carcinoma.²⁹ Ferrandiz-Pulido et al recently unveiled the mammalian target of rapamycin pathway in the development of lymph node metastasis.³⁰ Poetsch et al indicated that loss of tumor suppressor gene p16^{INK4A} is associated with aggressive behavior of penile carcinomas; elevated C-reactive protein values predict nodal metastasis in patients with penile cancer.^{31,32} In this study, we evaluated CEACAM19 expression in penile cancer and analyzed its association with clinicopathological features. We showed that CEACAM19 is differentially expressed

in non-cancerous tissues and penile cancer; CEACAM19 over-expression was significantly associated with nodal and distant metastasis, and could serve as a prognostic factor to predict unfavorable CSS in penile cancer. However, due to the limits of small cohort (n=64) enrolled in this study, larger cohort would be warranted in order to further elucidate the usefulness of CEACAM19 as a biomarker for the prediction of prognosis or nodal status in penile cancer.

Tumor progression is mechanistically driven by alterations in the regulatory mechanisms of proliferation and migration/invasion. However, the molecular alterations involved in penile cancer progression still await investigation, although significant advances have been made in discovering the molecular pathways driving tumor progression. It has previously shown that CEACAM19 was over-expressed in breast cancer tissues, and was proposed as a key factor of tumor progression. 11,12 Zhao et al found that CEACAM19 was

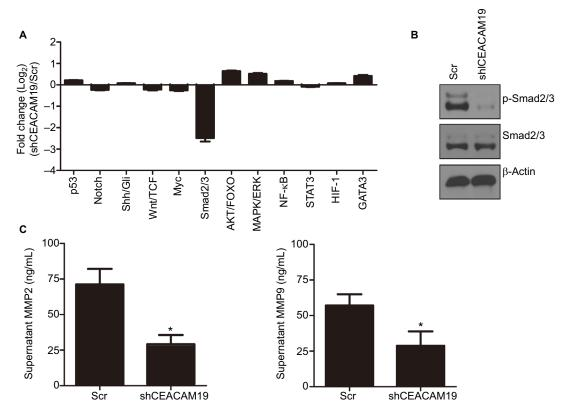

Figure 4

Notes: (A) Multiple pathway reporter analysis identified potential cancer-related pathways regulated by CEACAM19 in PenII cells. (B) Knockdown of CEACAM19 expression attenuated p-Smad2/3 expression in PenII cells. β-Actin served as a loading control. (C) Knockdown of CEACAM19 expression reduced MMP2/9 secretion in PenII cells. All experiments were performed three times, and data are presented as mean ± SD values. *P<0.05, Scr vs sh CEACAM19.

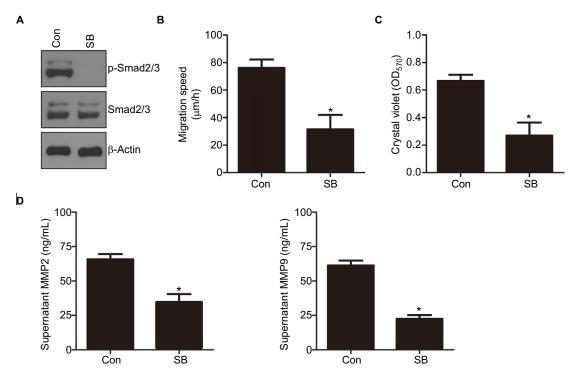

Figure 5
Notes: (A) The effect of SB431542 (SB) on p-Smad2/3 levels in PenII cells. PenII cells were treated with 10 μM SB for 24 hours. β-Actin served as a loading control. (B) The effect of SB431542 on wound healing of PenII cells. Three different areas in each assay were chosen to measure the distances of migrating cells to the origin of the wound. *P<0.05, Control vs SB. (C) The effect of SB431542 on cell invasion of PenII cells. Transwell invasion assay was conducted to evaluate cell migration and invasion capability. *P<0.05, Control vs SB. (D) Inhibition on TGF-β/Smad2/3 activity by SB431542 reduced MMP2/9 secretion in PenII cells. All experiments were performed three times, and data are presented as mean ± SD. values. *P<0.05, Control vs SB.

over-expressed in gastric cancer.³³ However, the function of CEACAM19 in the malignant progression of penile cancer still remains unclear.

In a series of experiments in penile cancer cell line model, we showed that depletion of CEACAM19 attenuated the cell proliferation and clonogenesis in Penl1 cells, highlighting the important role of CEACAM19 in the regulation of tumorigenesis in penile cancer. Our study also revealed the critical role of CEACAM19 in maintaining the metastatic phenotype of penile cancer, as knockdown of CEACAM19 impaired the migration and invasiveness of penl1 cells. Furthermore, depletion of CEACAM19 markedly attenuated p-Smad2/3 in Penl1 cells, suggesting CEACAM19 might exert its oncogenic function via regulating the activation of Smad2/3 in penile cancer cells. As activation of TGF-β/Smad2/3 pathway has already been demonstrated to be involved in the malignant progression and dissemination of various cancer types, it would be reasonable to propose that the effects of CEACAM19 might partly result from its function in regulating the Smad2/3 activation, thus promoting the metastasis of penile cancer.³⁴ Soares et al showed that penile cancers with over-expression of two metastasis-related molecules MMP2 and MMP9 were deeply invasive.³⁵ Similarly, we observed that the secretion of MMP2 and MMP9 was markedly downregulated in Penl1 cells with CEACAM19 knockdown or treated with TGF-β/Smad2/3 inhibitor SB431542, suggesting CEACAM19 might regulate the metastatic phenotype of penile cancer via modulating Smad2/3 and its downstream MMP2/9 expression. Although high expression of p53 was previously shown to be significantly associated with metastasis and poor survival in penile cancer, 36,37 we did not observe considerable reduction of p53 activities in CEACAM19depleted cells, suggesting the mechanism of CEACAM19 might be independent of p53 function.

Conclusion

In this study, we showed that over-expression of CEACAM19 was significantly associated with nodal and distant metastasis, and predicted unfavorable CSS in penile cancer. Based on in vitro cell line model study, we showed that depletion of CEACAM19 expression suppressed cell proliferation, reduced colony formation, and attenuated cell migration and invasion in Penl1 cells. Furthermore, we showed that the effects of CEACAM19 might result from its function in regulating the Smad2/3 activation, thus promoting cell migration and invasion, and stimulating MMP2/9 secretion in penile cancer cells. Cumulatively, our findings would highlight the importance of CEACAM19 in the regulation

of cell proliferation and metastasis of penile cancer, and suggest that CEACAM19 expression might serve as a valuable prognostic biomarker and therapeutic target for patients with penile cancers. Future prospective study with a greater number of patients would be required to validate the clinical usefulness of CEACAM19 in penile cancer.

Acknowledgment

This work was supported by National Nature Science Foundation of China (81672510).

Disclosure

The authors report no conflicts of interests in this work.

References

- Paner GP, Stadler WM, Hansel DE, Montironi R, Lin DW, Amin MB. Updates in the eighth edition of the tumor-node-metastasis staging classification for urologic cancers. *Eur Urol.* 2018;73(4):560-569.
- Douglawi A, Masterson TA. Updates on the epidemiology and risk factors for penile cancer. *Transl Androl Urol*. 2017;6(5):785–790.
- Ottenhof SR, Leone AR, Horenblas S, Spiess PE, Vegt E. Advancements in staging and imaging for penile cancer. *Curr Opin Urol*. 2017;27(6):612–620.
- 4. Barski D, Georgas E, Gerullis H, Ecke T. Metastatic penile carcinoma an update on the current diagnosis and treatment options. *Cent European J Urol*. 2014;67(2):126–132.
- Ficarra V, Novara G, Boscolo-Berto R, Artibani W, Kattan MW. How accurate are present risk group assignment tools in penile cancer? *World J Urol*. 2009;27(2):155–160.
- Zargar-Shoshtari K, Sharma P, Spiess PE. Insight into novel biomarkers in penile cancer: redefining the present and future treatment paradigm? *Urol Oncol*. 2018;36(10):433–439.
- Stankiewicz E, Ng M, Cuzick J, et al. The prognostic value of Ki-67 expression in penile squamous cell carcinoma. *J Clin Pathol*. 2012;65(6):534–537.
- 8. Mannweiler S, Sygulla S, Winter E, Regauer S. Two major pathways of penile carcinogenesis: HPV-induced penile cancers overexpress p16ink4a, HPV-negative cancers associated with dermatoses express p53, but lack p16ink4a overexpression. *JAmAcad Dermatol*. 2013;69(1): 73–81
- Arya M, Thrasivoulou C, Henrique R, et al. Targets of Wnt/β-catenin transcription in penile carcinoma. PLoS One. 2015;10(4):e0124395.
- Scorilas A, Chiang PM, Katsaros D, Yousef GM, Diamandis EP. Molecular characterization of a new gene, CEAL1, encoding for a carcinoembryonic antigen-like protein with a highly conserved domain of eukaryotic translation initiation factors. *Gene*. 2003;310: 79–89.
- Michaelidou K, Tzovaras A, Missitzis I, Ardavanis A, Scorilas A. The expression of the CEACAM19 gene, a novel member of the CEA family, is associated with breast cancer progression. *Int J Oncol*. 2013;42(5):1770–1777.
- Estiar MA, Esmaeili R, Zare AA, et al. High expression of CEACAM19, a new member of carcinoembryonic antigen gene family, in patients with breast cancer. Clin Exp Med. 2017;17(4):547–553.
- Chen J, Yao K, Li Z, et al. Establishment and characterization of a penile cancer cell line, penl1, with a deleterious TP53 mutation as a paradigm of HPV-negative penile carcinogenesis. *Oncotarget*. 2016;7(32): 51687–51698.
- 14. Jun F, Hong J, Liu Q, et al. Epithelial membrane protein 3 regulates TGF- β signaling activation in CD44-high glioblastoma. *Oncotarget*. 2017;8(9):14343–14358.

- Wolff AC, Hammond ME, Schwartz JN, et al. American Society of Clinical Oncology/College of American Pathologists guideline recommendations for human epidermal growth factor receptor 2 testing in breast cancer. J Clin Oncol. 2007;25(1):118–145.
- Faraj SF, Chaux A, Gonzalez-Roibon N, et al. Immunohistochemical expression of ARID1A in penile squamous cell carcinomas: a tissue microarray study of 112 cases. *Hum Pathol*. 2015;46(5):761–766.
- Yang Y, Huang JQ, Zhang X, Shen LF. MiR-129-2 functions as a tumor suppressor in glioma cells by targeting HMGB1 and is down-regulated by DNA methylation. *Mol Cell Biochem*. 2015;404(1–2):229–239.
- Li P, Tian W, Ma X. Alpha-mangostin inhibits intracellular fatty acid synthase and induces apoptosis in breast cancer cells. *Mol Cancer*. 2014;13:138.
- Yang C, Xu Y, Cheng F, et al. miR-1301 inhibits hepatocellular carcinoma cell migration, invasion, and angiogenesis by decreasing Wnt/β-catenin signaling through targeting BCL9. *Cell Death Dis*. 2017;8(8):e2999.
- He J, Xu Q, Wang M, et al. Oral administration of apigenin inhibits metastasis through AKT/P70S6K1/MMP-9 pathway in orthotopic ovarian tumor model. *Int J Mol Sci.* 2012;13(6):7271–7282.
- Shan N, Shen L, Wang J, He D, Duan C. MiR-153 inhibits migration and invasion of human non-small-cell lung cancer by targeting ADAM19. *Biochem Biophys Res Commun.* 2015;456(1):385–391.
- Fang F, Chang RM, Yu L, et al. MicroRNA-188-5p suppresses tumor cell proliferation and metastasis by directly targeting FGF5 in hepatocellular carcinoma. *J Hepatol*. 2015;63(4):874–885.
- Zhang J, Fu J, Pan Y, Zhang X, Shen L. Silencing of miR-1247 by DNA methylation promoted non-small-cell lung cancer cell invasion and migration by effects of STMN1. Onco Targets Ther. 2016;9:7297–7307.
- Hu J, Ni S, Cao Y, et al. The angiogenic effect of microRNA-21 targeting TIMP3 through the regulation of MMP2 and MMP9. *PLoS One*. 2016;11(2):e0149537.
- Hu X, Huang J, Wen S, Fu J, Chen M. Comparison of efficacy between brachytherapy and penectomy in patients with penile cancer: a metaanalysis. *Oncotarget*. 2017;8(59):100469–100477.
- Wang JY, Gao MZ, Yu DX, et al. Histological subtype is a significant predictor for inguinal lymph node metastasis in patients with penile squamous cell carcinoma. *Asian J Androl*. 2018;20(3):265–269.

- Bezerra SM, Chaux A, Ball MW, et al. Human papillomavirus infection and immunohistochemical p16(INK4a) expression as predictors of outcome in penile squamous cell carcinomas. *Hum Pathol*. 2015;46(4):532–540.
- Cubilla AL. The role of pathologic prognostic factors in squamous cell carcinoma of the penis. World J Urol. 2009;27(2):169–177.
- Lopes A, Bezerra AL, Pinto CA, Serrano SV, de Mello CA, Villa LL.
 p53 as a new prognostic factor for lymph node metastasis in penile carcinoma: analysis of 82 patients treated with amputation and bilateral lymphadenectomy. *J Urol*. 2002;168(1):81–86.
- Ferrandiz-Pulido C, Masferrer E, Toll A, et al. mTOR signaling pathway in penile squamous cell carcinoma: pmTOR and peIF4E over expression correlate with aggressive tumor behavior. *J Urol*. 2013;190(6):2288–2295.
- Poetsch M, Hemmerich M, Kakies C, et al. Alterations in the tumor suppressor gene p16(INK4A) are associated with aggressive behavior of penile carcinomas. *Virchows Arch.* 2011;458(2):221–229.
- Al Ghazal A, Steffens S, Steinestel J, et al. Elevated C-reactive protein values predict nodal metastasis in patients with penile cancer. BMC Urol. 2013;13:53.
- Zhao H, Xu J, Wang Y, et al. Knockdown of CEACAM19 suppresses human gastric cancer through inhibition of PI3K/Akt and NF-κB. Surg Oncol. 2018;27(3):495–502.
- Bellomo C, Caja L, Moustakas A. Transforming growth factor β as regulator of cancer stemness and metastasis. Br J Cancer. 2016;115(7):761-769.
- 35. Soares FA, da Cunha IW, Guimarães GC, Nonogaki S, Campos RS, Lopes A. The expression of metaloproteinases-2 and -9 is different according to the patterns of growth and invasion in squamous cell carcinoma of the penis. *Virchows Arch.* 2006;449(6):637–646.
- 36. Zhu Y, Zhou XY, Yao XD, Dai B, Ye DW. The prognostic significance of p53, Ki-67, epithelial cadherin and matrix metalloproteinase-9 in penile squamous cell carcinoma treated with surgery. *BJU Int.* 2007;100(1):204–208.
- Gunia S, Kakies C, Erbersdobler A, Hakenberg OW, Koch S, May M. Expression of p53, p21 and cyclin D1 in penile cancer: p53 predicts poor prognosis. *J Clin Pathol*. 2012;65(3):232–236.

Cancer Management and Research

Publish your work in this journal

Cancer Management and Research is an international, peer-reviewed open access journal focusing on cancer research and the optimal use of preventative and integrated treatment interventions to achieve improved outcomes, enhanced survival and quality of life for the cancer patient. The manuscript management system is completely online and includes

a very quick and fair peer-review system, which is all easy to use. Visit http://www.dovepress.com/testimonials.php to read real quotes from published authors.

Submit your manuscript here: https://www.dovepress.com/cancer-management-and-research-journal

