

# 360° ab-interno trabeculotomy in refractory primary open-angle glaucoma

This article was published in the following Dove Press journal:  
Clinical Ophthalmology

Steven R Sarkisian<sup>1</sup>  
Basil Mathews<sup>2</sup>  
Kai Ding<sup>2</sup>  
Aashka Patel<sup>2</sup>  
Zachary Nicek<sup>2</sup>

<sup>1</sup>University of Oklahoma College of Medicine, Dean McGee Eye Institute, Oklahoma City, OK, USA; <sup>2</sup>University of Oklahoma, Oklahoma City, OK, USA

**Purpose:** The purpose of this study was to evaluate the safety and efficacy of microinvasive glaucoma surgery (MIGS) with 360° ab-interno trabeculotomy using the TRAB360 device as a stand-alone procedure in patients with refractory primary open-angle glaucoma (POAG) and preoperative IOP  $\geq 18$  mmHg.

**Setting:** This study evaluated patients treated in a tertiary-referral clinical practice setting.

**Design:** This study is a retrospective analysis of 81 eyes.

**Methods:** Patients with refractory open-angle glaucoma underwent stand-alone 360° ab-interno trabeculotomy using the TRAB360 device. Effectiveness was determined by reduction in medicated IOP and the use of medications from baseline. Safety was determined by the rate of adverse events and secondary surgical interventions. The time points assessed were baseline and postoperative day 1, week 1, and months 1, 3, 6, and 12. A subgroup analysis was performed on eyes with medicated preoperative IOP values of  $\geq 25$  mmHg.

**Results:** The reductions in IOP from 1 day to 12 months postoperatively were statistically significant compared to baseline values. The mean reduction in IOP at 12 months was  $7.3 \pm 6.7$  mmHg from baseline. At 12 months, 59% eyes achieved  $\geq 20\%$  reduction in IOP and IOP  $< 18$  mmHg with the same or fewer numbers of IOP-lowering medications compared with those at baseline. The mean number of IOP-lowering medications was reduced from  $1.7 \pm 1.3$  at baseline to  $1.1 \pm 1.0$  at 12 months. At 12 months, 67% of eyes with preoperative IOP values of  $\geq 25$  mmHg achieved  $\geq 20\%$  reduction in IOP and IOP  $< 18$  mmHg with the same or fewer numbers of IOP-lowering medications compared with those at baseline. The most common adverse event for all eyes was mild, transient hyphema (57 eyes). During the first year after the procedure, 20 (25%) eyes were considered failures since they required reinterventions.

**Conclusion:** Trabeculotomy using the TRAB360 device resulted in significant IOP reductions up to 1 year with a favorable safety profile. The device is an effective stand-alone MIGS procedure for patients with refractory POAG.

**Keywords:** 360 degree trabeculotomy, glaucoma, Schlemm's canal, blebless MIGS, TRAB360

## Introduction

Microinvasive glaucoma surgery (MIGS) has emerged as an option for treating primary open-angle glaucoma (POAG) in recent years.<sup>1</sup> Several of these procedures used an ab-interno approach.<sup>2</sup> MIGSs are less invasive than traditional trabeculectomy surgeries and have demonstrated a favorable safety profile.<sup>1</sup> Only a few of these procedures are available as stand-alone procedures although most can be used in combination with cataract surgery.<sup>1,3,4</sup>

Refractory glaucoma patients present additional challenges to the clinicians in terms of treatment strategy decisions. These patients often require the use of several different types of treatment. A step-wise approach starting with less-invasive methods to more

Correspondence: Steven R Sarkisian  
University of Oklahoma College of Medicine, Dean McGee Eye Institute, University of Oklahoma, 608 Stanton L. Young Boulevard, Oklahoma City, OK 73104, USA  
Tel +1 405 271 1093  
Email [steven-sarkisian@dmei.org](mailto:steven-sarkisian@dmei.org)

invasive techniques may be required (eg, beginning with medications; progressing to Schlemm's canal-based minimally invasive procedures, microstents, trabeculotomy, and trabeculectomy/tube shunt, and finally filtration surgery/tube shunts).<sup>1,5</sup> Patients with refractory glaucoma must be carefully managed and the broadest possible options preserved so that alternative treatments can be implemented, if needed, to prevent further optic nerve damage and vision loss.

The current study evaluated postoperative outcomes of MIGS with 360° ab-interno trabeculotomy using the TRAB360 device (Sight Sciences, Inc., Menlo Park, CA, USA) as a stand-alone procedure in a consecutive series of patients with refractory POAG who had a medicated, preoperative IOP  $\geq$  18 mmHg. This study evaluated patients treated in a real-world, high-volume, tertiary-referral clinical practice setting.

## Methods

This was a retrospective study of 69 patients with refractory glaucoma undergoing ab-interno trabeculotomy using the TRAB360 device. This consecutive series included 81 eyes (one eye of 57 patients and both eyes of 12 patients) that had several types of glaucoma (POAG, pigmentary glaucoma, congenital glaucoma, neovascular glaucoma, and others; Table 1). The study was conducted at a single center (Dean McGee Eye Institute) and approved by the University of Oklahoma Institutional Review Board. The institutional review board waived the need of patients' consent for this retrospective chart review. The data review was performed in compliance with the Declaration of Helsinki, and personal identifiers were masked to ensure patients' confidentiality.

Patients underwent stand-alone 360° ab-interno trabeculotomy using the TRAB360 device (Sight Sciences, Inc.; Figure 1).<sup>6,7</sup> Eyes were included in the analysis if they had a medicated preoperative IOP  $\geq$  18 mmHg and had follow-up data available at  $\geq$  1 month. To assess the efficacy of the device in patients with a higher preoperative IOP, a subgroup analysis was conducted in 26 eyes from 26 patients with baseline IOP values  $\geq$  25 mmHg. The time points assessed were baseline and 1 day, 1 week, and 1, 3, 6, and 12 months postoperatively. A single measure of IOP without washout was taken using a Goldmann applanation tonometer by the first author (SRS) at each visit with a few measurements reported by the referring doctors.

## Trabeculotomy procedure

A cannula was advanced across the anterior chamber toward the nasal iridocorneal angle through a clear corneal incision. A gonioprism was applied at this time. The cannula tip was

**Table 1** Patient demographics

Patients	N=69
Mean age (years)	64.0
Gender	n (%)
Female	35 (50.7)
Male	34 (49.3)
Eyes	n (%)
Study eye	N=81
OD	34 (42.0)
OS	47 (58.0)
Lens	
Pseudophakic	54 (66.7)
Phakic	26 (32.1)
Aphakic	1 (1.2)
Preoperative IOP $\geq$ 18 mmHg	81 (100)
Glaucoma type	
Chronic angle-closure glaucoma	1 (1.2)
Congenital glaucoma	2 (2.5)
Inflammatory glaucoma	1 (1.2)
Neovascular glaucoma	2 (2.5)
Open-angle, unspecified	2 (2.5)
POAG	67 (82.7)
Pigmentary glaucoma	5 (6.2)
Steroid-induced glaucoma	1 (1.2)
Number of IOP-lowering medications	
0	20 (24.7)
1	16 (19.8)
2	15 (18.5)
3	25 (30.9)
4	5 (6.2)
Prior ocular procedure	
Any ocular procedure	50 (61.7)
Glaucoma drainage implant	6 (7.4)
Canaloplasty	1 (1.2)
CPC	2 (2.5)
Trabeculectomy w/ or w/o Ex-Press shunt	9 (11.1)
Laser trabeculoplasty	42 (51.9)
Peripheral iridotomy	1 (1.2)
Bleb revision	3 (3.7)
ECP	3 (3.7)

**Abbreviations:** POAG, primary open-angle glaucoma; CPC, cyclophotocoagulation; w/, with; w/o, without; ECP, endoscopic cyclophotocoagulation.

used to pierce the trabecular meshwork and gain access into Schlemm's canal (Figure 2). The microcatheter was advanced into and 180° around the canal. The microcatheter was then withdrawn to tear trabecular meshwork exposing the external wall of Schlemm's canal, providing an up to 180° trabeculotomy. These steps were repeated in the oppo-



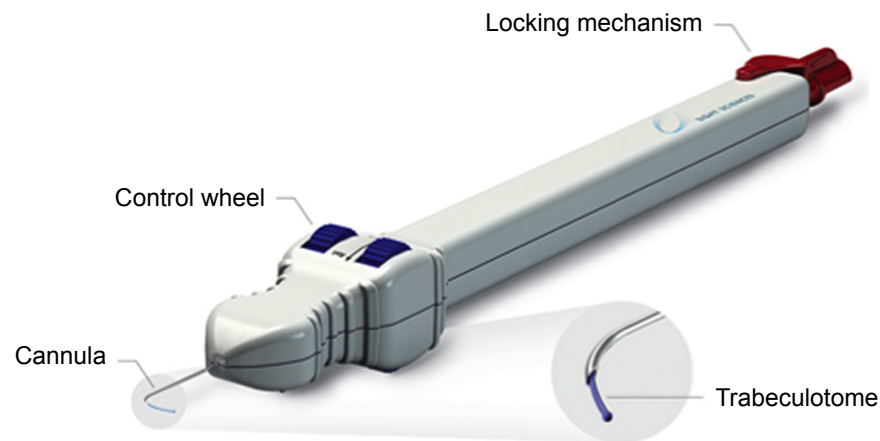

**Figure 1** TRAB360 device.

**Notes:** The device consists of a handpiece with a trabeculotome, a control wheel for advancing and retracting the trabeculotome, and a locking mechanism. Reproduced with permission from Sight Sciences, Inc., <http://sightssciences.com>.<sup>23</sup> Images were used with permission.

site direction for the remaining 180° of meshwork, creating a 360° transluminal trabeculotomy. A 360° trabeculotomy was typically achieved in the eyes included in the study.

## Postoperative medical management of IOP

All the patients were taken off their IOP-lowering medications after the surgery. The IOP-lowering medications were reintroduced as required in physician's judgment. Loteprednol ophthalmic gel was administered for twice a day for 3 weeks, and fluoroquinolone eye drops were administered four times a day for 1 week.

## Statistics

Effectiveness was determined by a reduction in medicated IOP and reduction in the use of medications from baseline. Safety was determined by the rate of adverse events and secondary surgical interventions. The proportion of eyes achieving  $\geq 20\%$  reduction in IOP at 12 months and

IOP  $< 18$  mmHg with the same or fewer numbers of IOP-lowering medications compared with those at baseline was reported. The proportion of eyes requiring secondary surgical reintervention was reported as failures. For the patients in whom both eyes were included in the study, each eye was considered independent for endpoint analysis. Trabeculotomy being a surgical intervention, contralateral effect of treatment was overruled. Descriptive statistics were used to summarize the data. Patients who required secondary surgical interventions to treat their glaucoma or surgical interventions that could affect IOP were censored from the analysis from the time of the surgical intervention. Ninety-five percent (95%) CI of the percent per binomial distribution were calculated for the changes over time in the categorical values. In all, 95% CIs of the mean per *t*-distribution were calculated for change over time in the numeric values. SAS (version 9.3; SAS Institute Inc., Cary, NC, USA) was used for analysis of the data.

## Results

A total of 81 eyes were treated using the TRAB 360 device as a stand-alone procedure. At 1 year, 44 (54%) eyes were available for analysis of endpoints related to medicated IOP and 41 (51%) eyes were available for the analysis of endpoints related to use of medication. For 41 eyes that had both IOP and medication use data at 1 year, the proportion of eyes achieving  $\geq 20\%$  reduction in IOP at 12 months and IOP  $< 18$  mmHg with the same or fewer numbers of IOP-lowering medications compared with those at baseline was calculated. The missing data for remaining eyes were due to patients being sent back to their referring eye doctor and failure in getting the updated records or due to patients who were censored from analysis due to secondary surgical interventions.



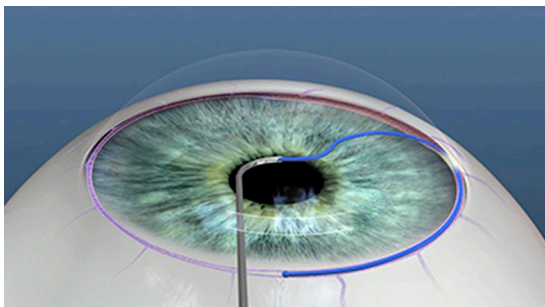

**Figure 2** Cannula tip of the device is used to gain access into Schlemm's canal.

**Notes:** The figure depicts the microcatheter advancing into and around Schlemm's canal. The process can be repeated in an opposite direction for the remaining 180° of the trabecular meshwork. The microcatheter is withdrawn to unroof Schlemm's canal providing a 360° trabeculotomy. Reproduced with permission from Sight Sciences, Inc., <http://sightssciences.com>.<sup>23</sup>



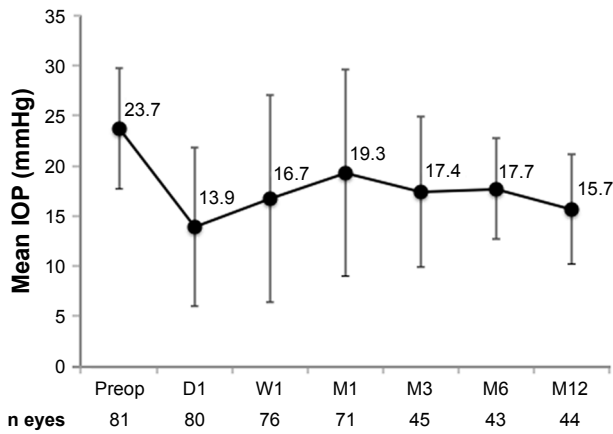

**Figure 3** Mean IOP (in mmHg) before and after 360° ab-interno trabeculotomy using the TRAB360 device as a stand-alone procedure for eyes with preoperative IOP values ≥ 18 mmHg.

**Abbreviations:** Preop, preoperation; D, day; W, week; M, month.

Demographics and disease characteristics for this refractory glaucoma patient cohort are shown in Table 1. The average age of the patients was 64.0 years, and 50.7% of the patients were females. Most of the eyes (54/81, 66.7%) were pseudophakic, and the vast majority (67/81, 82.7%) was diagnosed with POAG. Medicated IOP at baseline was ≥ 18 mmHg for all eyes. Prior to the trabeculotomy procedure, more than one-third (30/81, 37.0%) of the eyes were being treated with three or more IOP-lowering medications. Nearly two-thirds of the eyes (50/81, 61.7%) had undergone a prior glaucoma procedure, with laser trabeculoplasty being the most common (42/81, 51.9%).

Mean IOP reductions from preoperative values were statistically significant at all postoperative visits (Figure 3). At 12 months, the mean IOP reduction from baseline was 7.3±6.7 mmHg and 59% eyes (24/41) achieved ≥20% reduction in IOP and IOP < 18 mmHg with the same or fewer IOP-lowering medications compared with baseline (Table 2; Figure 4).

**Table 2** Postoperative IOP reduction ≥20% and IOP < 18 mmHg with the same or fewer numbers of medications than preoperation, n (%)

	N=81
	n (%), 95% CI
Day 1	64/79 (81), (70, 89)
Week 1	47/76 (62), (50, 72)
Month 1	30/71 (42), (30, 54)
Month 3	25/44 (57), (41, 71)
Month 6	19/42 (45), (29, 61)
Month 12	24/41 (59), (42, 73)

**Note:** 95% CI per binomial distribution.



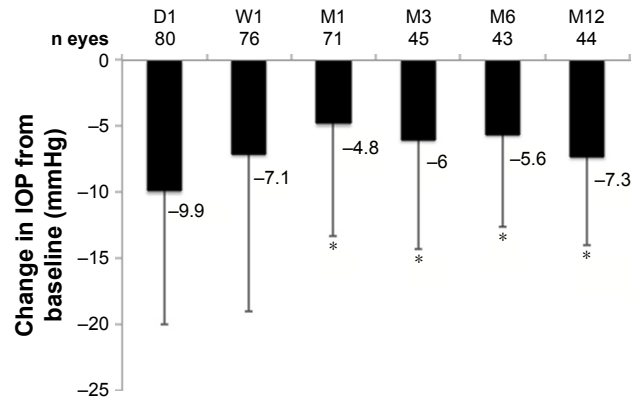

**Figure 4** Mean IOP change from preoperation (in mmHg) after 360° ab-interno trabeculotomy using the TRAB360 device as a stand-alone procedure.

**Notes:** \*Statistically significant decrease based on 95% CIs. Statistics were not performed on Day 1 and Week 1 due to the possibility that the IOP values can be confounded by medication administered postoperatively.

**Abbreviations:** D, day; W, week; M, month.

A reduction in the number of ocular hypotensive medications needed was observed following the procedure from a mean of 1.7±1.3 at baseline to 1.1±1.0 at 12 months (Figure 5). At 12 months, 37% (15/41) of the eyes still did not require IOP-lowering medications.

The subgroup analysis for patients with medicated IOP values of ≥25 mmHg at baseline showed clinically meaningful reductions in IOP following the trabeculotomy procedure that were sustained for 12 months (Figure 6). The mean IOP was reduced from 30.2±6.7 mmHg at baseline to 16.1±6.0 mmHg at 12 months. Owing to their high baseline IOP, even higher proportions (8/12 eyes, 67%) of these eyes, compared with the full cohort of eyes, achieved ≥20% or greater reduction in IOP and IOP < 18 mmHg with the same or fewer IOP-lowering medications than baseline (Figure 7). The reductions in the mean number of medications showed

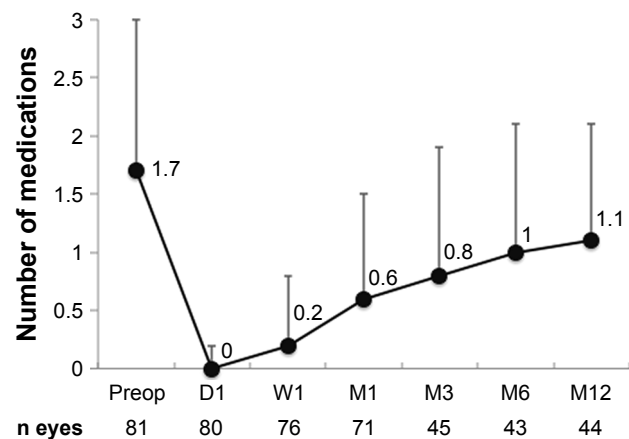

**Figure 5** Mean number of IOP-lowering medications before and after 360° ab-interno trabeculotomy using the TRAB360 device as a stand-alone procedure.

**Abbreviations:** Preop, preoperation; D, day; W, week; M, month.



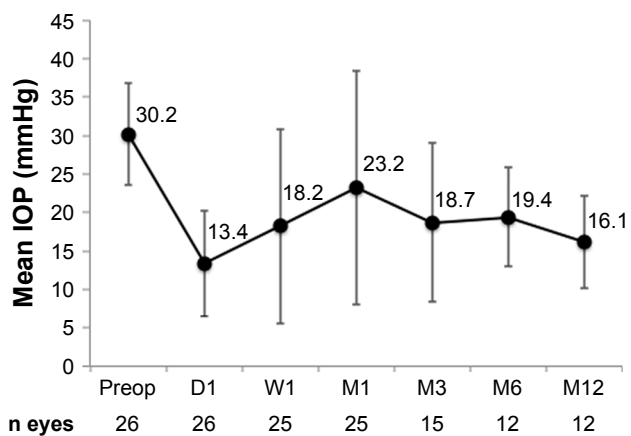

**Figure 6** Mean IOP (in mmHg) before and after 360° ab-interno trabeculotomy using the TRAB360 device as a stand-alone procedure.  
**Note:** Subgroup of eyes with a preoperative IOP  $\geq 25$  mmHg at baseline.  
**Abbreviations:** Preop, preoperation; D, day; W, week; M, month.

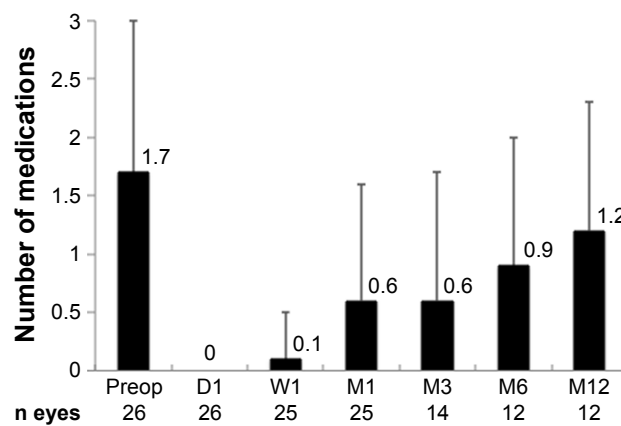

**Figure 8** Mean number of IOP-lowering medications before and after 360° ab-interno trabeculotomy using the TRAB360 device as a stand-alone procedure.  
**Note:** Subgroup of eyes with a preoperative IOP  $\geq 25$  mmHg at baseline.  
**Abbreviations:** Preop, preoperation; D, day; W, week; M, month.

a similar trend in these eyes with a higher baseline IOP compared to those from the full cohort of eyes (Figure 8).

The most common adverse event following the procedure was transient hyphema, which resolved within an average of 36.1 days (Table 3). In most instances (53/57; 93% of hyphema), this reaction was mild. The majority of the clinically significant hyphema was resolved by postoperative week 1. In all, 16 of the 57 eyes with hyphema were classified as having microhyphema. Transient, corneal edema was reported in five (6.2%) eyes.

During the first year after the procedure, 20 (25%) eyes were considered failures since they required reinterventions, the most common being implantation of the Ex-Press shunt (8/20; Table 4).



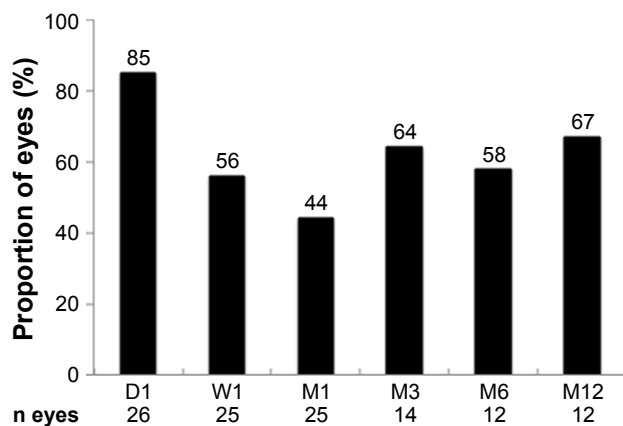

**Figure 7** Proportion of eyes achieving  $\geq 20\%$  reduction in IOP and IOP  $< 18$  mmHg with the same or fewer IOP-lowering medications compared with those at baseline after 360° ab-interno trabeculotomy using the TRAB360 device as a stand-alone procedure.  
**Note:** Subgroup of eyes with a preoperative IOP  $\geq 25$  mmHg at baseline.  
**Abbreviations:** Preop, preoperation; D, day; W, week; M, month.

## Discussion

This study demonstrated the efficacy of stand-alone 360° ab-interno trabeculotomy using the TRAB360 device in a cohort of patients with refractory glaucoma. Many of these patients had undergone prior surgeries to treat their glaucoma. Clinically meaningful reductions in IOP and medication use were observed up to 12 months.

The 360° ab-interno trabeculotomy using the TRAB360 device produced an acceptable safety profile.

As was pointed out previously, chronic pharmacologic treatment of glaucoma carries some caveats. Issues with compliance/adherence arise due to the fact that the disease typically affects the elderly, who may tend to forget to take their medications. For patients with severe or refractory disease, this is particularly important since they often

**Table 3** Adverse events through 12 months

Adverse events	n (%)
	<b>N=81</b>
Hyphema	41 (50.6)
Mild	37 (45.7)
Moderate	3 (3.7)
Severe	1 (1.2)
Microhyphema	16 (19.8)
Corneal edema	5 (6.2)
Posterior vitreous detachment	2 (2.5)
Iris trauma	1 (1.2)
Neovascularization	1 (1.2)
Pain	1 (1.2)
Steroid responder	1 (1.2)
Keratic precipitates	1 (1.2)
Retinal detachment	1 (1.2)

**Table 4** Type of surgical reintervention used to treat glaucoma and other ocular conditions

	0–12 months
	n
Reinterventions to treat glaucoma	20
Ex-Press shunt	8
Aqueous shunt (Ahmed, Baerveldt)	2
CPC	2
ECP	2
SLT	2
Xen	2
Goniosynechialysis	1
Other reinterventions	3
Cataract surgery (primary reason) with CyPass	2
YAG laser for posterior capsule opacification	1

**Abbreviations:** CPC, cyclophotocoagulation; ECP, endoscopic cyclophotocoagulation; SLT, selective laser trabeculoplasty; YAG, yttrium aluminum garnet.

have complicated regimens. Elderly patients can have reduced dexterity, which interferes with their application of topical drops. Economic challenges may result in the patients' discontinuing their therapy. Numerous preservative effects on the ocular surface have been reported such as the exacerbation of dry eye and an increased risk of failure in later trabeculectomy surgery.<sup>8–10</sup> For patients with moderate-to-severe glaucoma, pharmacologic therapy alone may not adequately control IOP.<sup>11</sup>

The results from the current study with medication reduction are important because the patients are less reliant on IOP-lowering medications following the 360° ab-interno trabeculotomy procedure. This allows for simplification or elimination of their topical medication regimens. This decrease in ocular hypotensive medications serves to reduce the “preservative load” and its deleterious effects on the ocular surface. Eyes treated using ab-interno trabeculotomy have shown improvements in corneal defects, tear spreading, and tear interferometry grades.<sup>12</sup>

While trabeculectomy is the most common surgical intervention,<sup>11</sup> it is still associated with a relatively high risk of complications.<sup>10,13,14</sup> However, minimally invasive glaucoma surgeries tend to be associated with less risk of sight-threatening complications.<sup>15,16</sup> Currently, a step-wise approach starting with less-invasive methods to more invasive techniques is commonly used for managing patients with refractory disease (ie, medications, laser trabeculoplasty, minimally invasive/ab-interno procedures, repeat anterior filtration, tube/shunts).<sup>1,5</sup>

Innovations made in the past few years have advanced MIGS as an option for treating POAG.<sup>1</sup> The TRAB360 device utilized a 360° ab-interno trabeculotomy approach in this consecutive series of 81 eyes treated using stand-alone procedure.<sup>2</sup>

The eyes in this study had glaucoma that was refractory to treatment. Two-thirds of the eyes had undergone a previous ocular procedure, such as cataract surgery, and some had multiple prior interventions (including glaucoma drainage implants, canaloplasty, cyclophotocoagulation (CPC), endoscopic cyclophotocoagulation (ECP), trabeculectomy, trabeculoplasty, iridotomy, and bleb revision). Cataract surgery is known to have an IOP-lowering effect.<sup>17</sup> The fact that most of the eyes in this study had prior cataract surgery and yet their glaucoma was still refractory to treatment underscores the challenges in treating their disease. However, a significant proportion of these eyes still achieved therapeutic benefit exhibited in significant reductions in IOP and use of medications, which was comparable to those observed in cohorts of eyes with less severe disease.<sup>18,19</sup>

Although most patients in this study had POAG, other secondary glaucoma types such as pigmentary glaucoma, congenital glaucoma, and neovascular glaucoma were present. Compared with POAG, it is more difficult to reach IOP targets in pigmentary glaucoma patients using medical therapy alone.<sup>20</sup>

In the current study, with the 360° ab-interno trabeculotomy performed as stand-alone procedure, IOP was reduced for up to 12 months. This sustained IOP reduction is particularly important for patients with severe or refractory disease who are at an increased risk for vision loss. These patients often need additional surgical intervention beyond topical medications to manage their elevated IOP. The magnitude of the IOP reduction and the reduction in IOP-lowering medication use were consistent with those observed with other MIGS,<sup>2,18</sup> specifically with the results of gonioscopy-assisted transluminal trabeculotomy (GATT).<sup>19</sup> In the retrospective review of the GATT procedure performed by Grover et al in patients with open-angle glaucoma, the mean IOP was reduced from 25.6±6.1 to 15.7±4.5 at 12 months. In this study, the mean IOP was reduced from 23.7±6.0 to 15.7±5.5 at 12 months. The mean number of IOP-lowering medications was reduced from 3.2±0.9 at baseline to 1.5±1.2 at 12 months in the GATT study vs 1.7±1.3 at baseline to 1.1±1.0 at 12 months in this study. The 360° ab-interno trabeculotomy with the TRAB360 device demonstrated a favorable safety profile. Most adverse events were classified as mild in severity. The most common adverse event, transient hyphema, observed in the current study was consistent with other 360° ab-interno trabeculotomy procedures.<sup>3,18,19,21</sup>

A total of 56 (69.1%) eyes had adequate control of IOP up to 1 year following the procedure without reintervention. Of those that did require reintervention, many had a less-invasive procedure (MIGS or laser). A smaller subset of these eyes required more invasive trabeculectomy, tube, or shunt procedures.

In the refractory glaucoma patients, the decision of treatment strategy for each individual is important as there is an increased sense of urgency compared with the patients who respond to treatment. These treatment decisions are based on the extent of optic nerve damage, visual field loss, and the degree of IOP elevation. The physician often does not have the luxury of waiting to see if a patient's IOP will improve over time. Target IOP in these patients is typically lower than for mild–moderate POAG.<sup>22</sup> In the clinical setting, this can lead to more aggressive reintervention.

The TRAB360 device provides several advantages for the treatment of glaucoma. Using an ab-interno approach, the device allows for access to 360° of Schlemm's canal. Keeping the target area restricted to the canal helps to preserve the patient's options for future interventions. The trabeculotomy procedure is implant free and sutureless, which helps to minimize complications. It is also blebless, which allows for easier management for long term compared with more invasive procedures. This 360° blebless ab-interno trabeculotomy can be performed as a stand-alone procedure or as one combined with cataract surgery. The single-handed design of the instrument provides good control during the procedure.

The current study was limited by its retrospective, nonrandomized, uncontrolled design. The study encompassed a relatively small sample size at only one surgical center. A wide variety of glaucoma types were included in the analysis. However, the study does provide real-world data on the safety and efficacy of the TRAB360 device.

## Conclusion

The TRAB360 was an effective stand-alone MIGS procedure for patients with moderate-to-severe refractory glaucoma. Surgical intervention using the device was associated with a favorable efficacy (eg, sustained reductions in IOP and medication use) and safety profile.

## Acknowledgments

The authors would like to thank Robert Stamper, MD, for providing editorial assistance on the manuscript, Yi-Jing Duh, PhD, for performing the statistical analysis of the data, and Julie Crider, PhD, for her assistance in preparing and editing the manuscript. This research was supported by a grant from Sight Sciences, Inc.

## Disclosure

Dr Sarkisian is a consultant/advisor to and equity owner in Sight Sciences, Inc. The authors report no other conflicts of interest in this work.

## References

1. American Academy of Ophthalmology. *Preferred Practice Pattern®. Primary Open-Angle Glaucoma*. San Francisco, CA: American Academy of Ophthalmology; 2015.
2. Lavia C, Dallorto L, Maule M, Ceccarelli M, Fea AM. Minimally-invasive glaucoma surgeries (MIGS) for open angle glaucoma: a systematic review and meta-analysis. *PLoS One*. 2017;12(8):e0183142.
3. Brandão LM, Grieshaber MC. Update on minimally invasive glaucoma surgery (MIGS) and new implants. *J Ophthalmol*. 2013;2013:1–12.
4. Vold S, Ahmed II, Craven ER, et al. Two-Year COMPASS trial results: supraciliary microstenting with phacoemulsification in patients with open-angle glaucoma and cataracts. *Ophthalmology*. 2016;123(10):2103–2112.
5. Richter GM, Coleman AL. Minimally invasive glaucoma surgery: current status and future prospects. *Clin Ophthalmol*. 2016;10:189–206.
6. Sarkisian S, Allan E. *New Way for Ab Interno Trabeculotomy*. San Diego, CA: American Society of Cataract and Refractive Surgery; 2015.
7. Sheybani A, Ahmed IK, Samples J. Glaucoma research and clinical advances 2016 to 2018. In: Knepper PA, Samples JR, editors. *Glaucoma Research and Clinical Advances 2016 to 2018*. Amsterdam, Netherlands: Kugler Publications; 2016.
8. Baudouin C, Labbé A, Liang H, Pauly A, Brignole-Baudouin F. Preservatives in eyedrops: the good, the bad and the ugly. *Prog Retin Eye Res*. 2010;29(4):312–334.
9. Rosin LM, Bell NP. Preservative toxicity in glaucoma medication: clinical evaluation of benzalkonium chloride-free 0.5% timolol eye drops. *Clin Ophthalmol*. 2013;7:2131–2135.
10. Landers J, Martin K, Sarkies N, Bourne R, Watson P. A twenty-year follow-up study of trabeculotomy: risk factors and outcomes. *Ophthalmology*. 2012;119(4):694–702.
11. Weinreb RN, Aung T, Medeiros FA. The pathophysiology and treatment of glaucoma: a review. *JAMA*. 2014;311(18):1901–1911.
12. Kashiwagi K, Matsubara M. Reduction in ocular hypotensive eyedrops by Ab Interno trabeculotomy improves not only ocular surface condition but also quality of vision. *J Ophthalmol*. 2018;2018:1–8.
13. Tan YL, Tsou PF, Tan GS, et al. Postoperative complications after glaucoma surgery for primary angle-closure glaucoma vs primary open-angle glaucoma. *Arch Ophthalmol*. 2011;129(8):987–992.
14. Vijaya L, Manish P, Ronnie G, Shantha B. Management of complications in glaucoma surgery. *Indian J Ophthalmol*. 2011;59(7):131–140.
15. Ayyala RS, Chaudhry AL, Okogbaa CB, Zurakowski D. Comparison of surgical outcomes between canaloplasty and trabeculotomy at 12 months' follow-up. *Ophthalmology*. 2011;118(12):2427–2433.
16. Rulli E, Biagioli E, Riva I, et al. Efficacy and safety of trabeculotomy vs nonpenetrating surgical procedures: a systematic review and meta-analysis. *JAMA Ophthalmol*. 2013;131(12):1573–1582.
17. Melancia D, Abegão Pinto L, Marques-Neves C. Cataract surgery and intraocular pressure. *Ophthalmic Res*. 2015;53(3):141–148.
18. Sato T, Kawaji T, Hirata A, Mizoguchi T. 360-degree suture trabeculotomy ab interno to treat open-angle glaucoma: 2-year outcomes. *Clin Ophthalmol*. 2018;12:915–923.
19. Grover DS, Godfrey DG, Smith O, Feuer WJ, Montes de Oca I, Fellman RL. Gonioscopy-assisted transluminal trabeculotomy, ab interno trabeculotomy: technique report and preliminary results. *Ophthalmology*. 2014;121(4):855–861.
20. Holló G, Katsanos A, Konstas AG. Management of exfoliative glaucoma: challenges and solutions. *Clin Ophthalmol*. 2015;9:907–919.
21. Toshev AP, Much MM, Klink T, Pfeiffer N, Hoffmann EM, Grehn F. Catheter-assisted 360-degree trabeculotomy for congenital glaucoma. *J Glaucoma*. 2018;27(7):572–577.
22. The Advanced Glaucoma Intervention Study (AGIS): 7. The relationship between control of intraocular pressure and visual field deterioration. The AGIS Investigators. *Am J Ophthalmol*. 2000;130:429–440.
23. Sight Sciences. The TRAB360 Trabeculotomy System. Available from: <https://sightsciences.com/us/products/trab-360/>. Accessed December 18, 2018.

## Clinical Ophthalmology

Dovepress

### Publish your work in this journal

Clinical Ophthalmology is an international, peer-reviewed journal covering all subspecialties within ophthalmology. Key topics include: Optometry; Visual science; Pharmacology and drug therapy in eye diseases; Basic Sciences; Primary and Secondary eye care; Patient Safety and Quality of Care Improvements. This journal is indexed on

PubMed Central and CAS, and is the official journal of The Society of Clinical Ophthalmology (SCO). The manuscript management system is completely online and includes a very quick and fair peer-review system, which is all easy to use. Visit <http://www.dovepress.com/testimonials.php> to read real quotes from published authors.

Submit your manuscript here: <http://www.dovepress.com/clinical-ophthalmology-journal>