

Bilateral idiopathic orbital inflammation 3 years before systemic Wegener's granulomatosis in a 7-year-old girl

Juan D Martínez-Gutiérrez¹
 Enrique Mencía-Gutiérrez¹
 Esperanza Gutiérrez-Díaz¹
 José L Rodríguez-Peralto²

Departments of ¹Ophthalmology
 and ²Pathology, 12 de Octubre
 Hospital, Complutense University,
 Madrid, Spain

Abstract: Wegener's granulomatosis (WG) is a necrotizing granulomatous vasculitis characterized by the involvement of the upper or lower airways, lungs, and kidneys, but it can affect almost any organ including the orbit. WG is rare in childhood. This case report describes a 7-year-old girl who presented bilateral idiopathic orbital inflammation and antineutrophil cytoplasmic antibodies-negative titres. Computed tomography scan and magnetic resonance imaging showed enlargement of both lacrimal glands with infiltration. Treatment with corticosteroids achieved remission of the disease. Three years later, she developed a systemic affection with tracheal stenosis, pulmonary affection, renal failure, and respiratory tract mucosa inflammation. Lacrimal gland biopsy showed perivascular nonspecific granulomas and ANCA titres remain negative. Treatment with corticosteroids and cyclophosphamide was done. A relapse occurred 2 years later, with complete remission with antitumor necrosis factor-alpha. No other symptoms have appeared after 9 years of follow-up. Early diagnosis and treatment is crucial to increase the survival rate in these patients.

Keywords: ANCA, children, idiopathic orbital inflammation, exophthalmos, vasculitis, Wegener's granulomatosis

Introduction

Wegener's granulomatosis (WG) is a chronic inflammatory autoimmune disease of unknown etiology. It is a multisystem necrotizing vasculitis that primarily involves the upper and lower respiratory tract and kidneys but it can affect almost any organ, including the orbit and eye. The involvement of the upper airway is the most common symptom though kidney involvement can be the first one. WG in children is a rare disease.

Only one case has been described previously with cytoplasmic antineutrophil cytoplasmic antibodies (ANCA)-negative titres in the orbit in a child; it was a case of idiopathic orbital inflammation (IOI), also known as orbital pseudotumor (Wardyn et al 2003). However, a few cases in childhood with positive ANCA (Ziakas et al 2004) have been described.

Case report

A 7-year-old girl presented with a acute mild proptosis of the left eye pain, along with downwards and medial displacement of the globe and eyelid swelling (Figure 1A), but no diplopia or visual loss. The patient also showed chronic nonspecific constitutional symptoms such as weight loss and height below normal limits. Family history included mother with rheumatoid arthritis. In a few weeks the clinical signs progressed to both orbits. Orbital computed tomography scan (Figure 1B) and magnetic resonance imaging showed infiltration and enlargement of both lacrimal glands and sinusitis. Chest X-

Correspondence: Enrique
 Mencía-Gutiérrez
 Cedro 23, 28250 Torrelodones, Madrid,
 Spain
 Tel +34 918594969
 Fax +34 91 3908358
 Email emencia.hdoc@salud.madrid.org

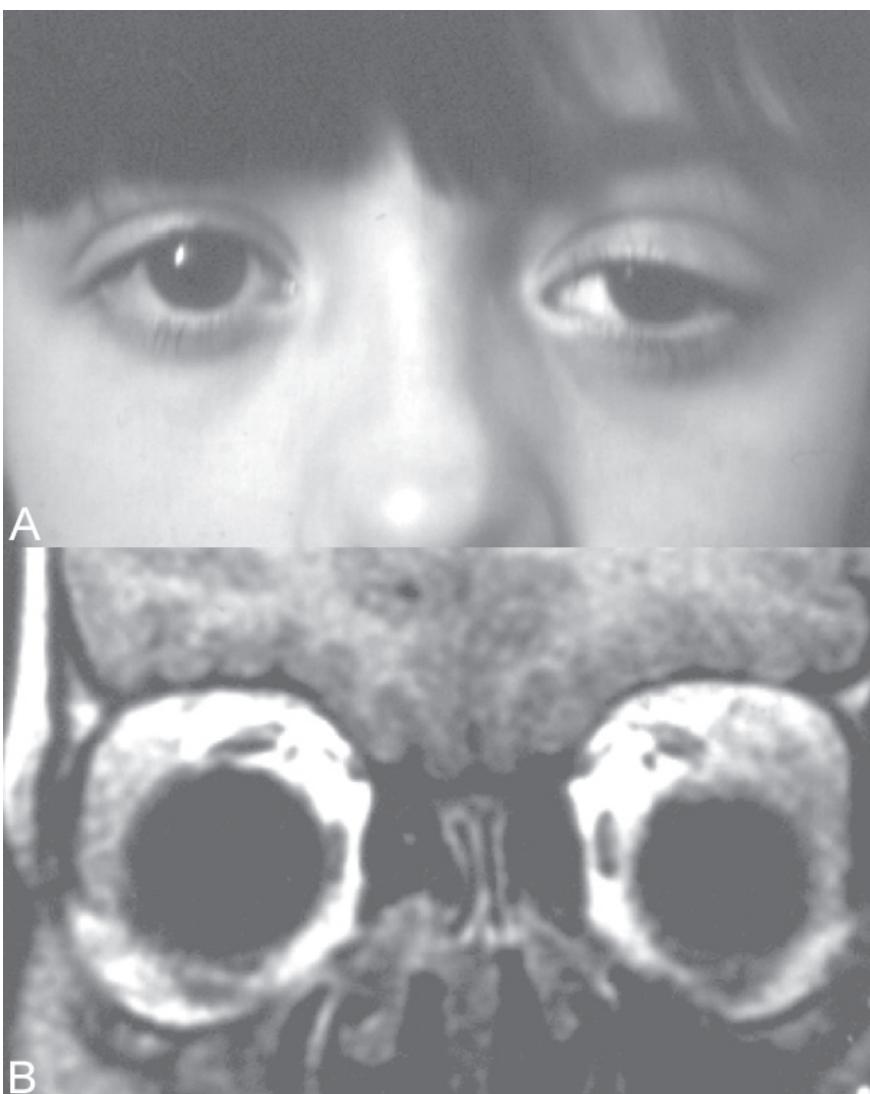

Figure 1 **A** Patient at presentation showed eyelid swelling with downward and medial displacement of the eye on the left side. **B** Coronal magnetic resonance imaging showed enlarged lacrimal glands.

rays were normal. Immunologic studies showed negative cytoplasmic ANCA and perinuclear ANCA; immunofluorescence and specificities were confirmed by antiproteinase 3, and antimyeloperoxidase. Antinuclear antibodies were positive to a 1/160 dilution (1/20–1/40). C-reactive protein was 0.3 mg/dL (0.0–0.8), rheumatoid factor <20 IU/mL (0–30), erythrocyte sedimentation rate 18 mm/h (0–20), and creatinine clearance was 95 mL/min/1.73 m² (88–128). Urinalysis showed normal results. Incisional biopsy of the lacrimal gland showed a nonspecific lymphoplasmacytic infiltrate consistent with IOI. Immunohistochemical studies showed positive CCA, MAC387, lysozyme, and CD68. Special stains for micro-organisms such as fungi and acid-fast bacteria were negative. Hepatitis B and C infections and human immunodeficiency virus tests were negative.

Treatment with corticosteroids, prednisone 1 mg/kg/day for 3 weeks orally and then a tapered dosage to zero over 12 weeks, obtained remission of the disease with disappearance of the orbital symptoms. After 3 years without signs or symptoms, she presented again with the previous ocular symptoms, but also subglottic tracheal stenosis and bilateral basal pulmonary infiltrates, as well as decreased renal function (47 mL/min/1.73 m²), and erythrocyte sedimentation rate of 77. Incisional biopsies of the lacrimal gland, nasal and oral mucosa showed non-specific histiocytic infiltrate with a large compound of plasmacytoid, lymphocytes and eosinophilic cells without anaplasia. The acinar compound of the lacrimal gland was destroyed and the cell infiltrate was located in a perivascular and periductal disposition, with a granulomatous aspect (Figure 2). The ANCA titres remained

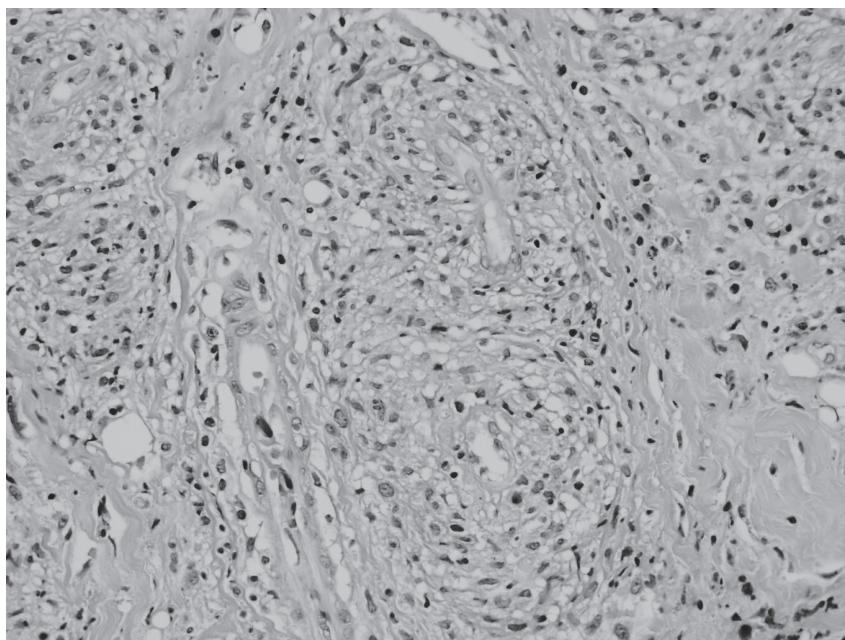

Figure 2 Histopathological examination of lacrimal gland: lymphoplasmacytoid infiltrate with perivascular granulomas (hematoxylin-eosin, 40×).

within normal limits. At that moment WG was established as a diagnostic, and treatment with oral prednisone 1mg/kg/day, intravenous cyclophosphamide 0.7 gr/m²/month/12 months, 0.5 gr/m²/month/2 months induced remission of the disease. Two years later the patient presented a relapse with new orbital IOI, tracheal stenosis and pulmonary infiltrates, and the treatment applied was an antitumor necrosis factor-alpha (TNF- α), infliximab 5 mg/kg six infusions for 34 weeks, which stabilized the clinical course. After a follow-up of 8 years, the patient is free from any sign of the disease.

Discussion

WG is a systemic granulomatous vasculitis that typically affects the upper airways, lungs, and kidneys. This form of vasculitis is extremely rare in children, the most common form of pediatric systemic vasculitis being Henoch-Schonlein purpura. In the two published case series, the disease was more frequent in females than in males with a proportion (3:1) (Reinhold-Keller et al 2001; Fechner et al 2002). Ophthalmic involvement is relatively common in the course of the disease and may in fact be the initial presenting feature in some patients. It is therefore imperative to considerer WG in the differential diagnosis when more common disorders are ruled out.

In these patients it is important to rule out the existence of hepatitis B and hepatitis C infections, human immunodeficiency virus, immunodeficiency disorders, and malignant diseases, which can produce similar manifestations. Nowadays there are data that suggest a possible toxic exposure,

which should be a potentially correctable risk factor (Albert et al 2005). WG is commonly ANCA-positive but some cases may be ANCA-negative (Langford 1998). WG in the systemic form is commonly cytoplasmic ANCA-positive (95%), while the localized form is usually negative to cytoplasmic ANCA and highly positive to perinuclear ANCA. WG with ANCA has led to its designation as ANCA-associated vasculitis. However, there are patients without ANCA whose clinical and pathological features meet both the American College of Rheumatology 1990 (Leavitt et al 1990) classification criteria for WG and the 1993 (Jennette et al 1994) Chapel Hill Consensus Conference on the Nomenclature of Systemic Vasculitis definition of WG. Only 14 cases of active generalized WG without ANCA have been described in the English literature and one in a girl presenting with episcleritis. It is remarkable that most of these patients had cerebral and/or meningeal involvement, but none presented orbital involvement (Reinhold-Keller et al 2001).

Histological evaluation usually shows an acute and chronic inflammation, necrotizing vasculitis, poorly formed granulomas, microabscesses, and fibrinoid degeneration of collagen. Nevertheless, the presence of these findings can vary greatly, and small biopsies, especially from the head and neck region, often lack all of them. Therefore, the diagnosis of WG must rest on the finding of a constellation of histological and clinical features (Pakrou et al 2006).

The disease is usually fatal if untreated, although WG limited to the orbit and adnexal structures without systemic

involvement have a good overall prognosis. The prevention of relapses and treatment of refractory cases remain the greatest challenges in the treatment of WG (Hellmich et al 2006). Open-label clinical studies suggest a beneficial effect of anti-TNF- α , infliximab, in addition to standard therapy in refractory WG. In contrast, a recent randomized controlled trial showed an increased risk of serious infections and a dose-dependent increased anti-TNF antibody therapy, with higher dosages leading to more remissions (WGET 2005; Hellmich et al 2006; Bongartz et al 2006). The combination of TNF inhibition and cyclophosphamide may heighten the risk of cancer beyond that observed with cyclophosphamide alone; six cases of solid cancer have been identified with the use of etanercept (Stone et al 2006) and the development of a lymphoma with infliximab (Booth et al 2004). Infliximab represents a new therapeutic option and offers better perspectives for a patient group with a previously bad prognosis (Bartolucci et al 2002). However, the current data are conflicting and difficult to interpret. As a result, the newer agents cannot be recommended for routine use until a vigorous clinical study confirms their efficacy (White and Lynch 2006). While early diagnosis and treatment with immunosuppressives such as cyclophosphamide can induce long term remission, there are also serious toxicities associated (Fauci and Wolff 1973). Treatment for maintenance of remission is mandatory.

Our case consisted in a bilateral IOI of the lacrimal gland. WG must be considered in this condition, but the absence of systemic involvement or necrotizing granulomas in the biopsy and the negativity of ANCA made confirmation of the diagnosis impossible. Furthermore, WG rarely affects children and most of the published cases were ANCA-positive. Although there may be ANCA-negative cases in children, the diagnosis is difficult if the histological features are not specific to the disease.

We also point out the lack of aggressiveness of this case, despite its late diagnosis three years after the initial manifestation, and the good response to infliximab, with no relapses after 8 years of follow-up.

Disclosure

The authors do not have any possible financial conflict or interest in this work.

References

- Albert DA, Albert AN, Vernace M, et al. 2005. Analysis of a cluster of cases of Wegener granulomatosis. *J Clin Rheumatol*, 11:188–93.
- Bartolucci P, Ramanoelina J, Cohen P, et al. 2002. Efficacy of the anti-TNF- α antibody infliximab against refractory systemic vasculitides: an open pilot study on 10 patients. *Rheumatology (Oxford)*, 41:1126–32.
- Bongartz T, Sutton AJ, Sweeting MJ, et al. 2006. Anti-TNF antibody therapy in rheumatoid arthritis and the risk of serious infections and malignancies: systematic review and meta-analysis of rare harmful effects in randomized controlled trials. *JAMA*, 295:2275–85.
- Booth A, Harper L, Hammad T, et al. 2004. Prospective study of TNFalpha blockade with infliximab in anti-neutrophil cytoplasmic antibody-associated systemic vasculitis. *J Am Soc Nephrol*, 15:717–21.
- Fauci AS, Wolff SM. 1973. Wegener's granulomatosis: studies in eighteen patients and a review of the literature. *Medicine (Baltimore)*, 52:535–61.
- Fechner FP, Faquin WC, Pilch BZ. 2002. Wegener's granulomatosis of the orbit: a clinicopathological study of 15 patients. *Laryngoscope*, 112:1945–50.
- Hellmich B, Lamprecht P, Gross WL. 2006. Advances in the therapy of Wegener's granulomatosis. *Curr Opin Rheumatol*, 18:25–32.
- Jennette JC, Falk RJ, Andrassy K, et al. 1994. Nomenclature of systemic vasculitides. Proposal of an international consensus conference. *Arthritis Rheum*, 37:187–92.
- Langford CA. 1998. The diagnostic utility of c-ANCA in Wegener's granulomatosis. *Cleve Clin J Med*, 65:135–40.
- Leavitt RY, Fauci AS, Bloch DA, et al. 1990. The American College of Rheumatology 1990 criteria for the classification of Wegener's granulomatosis. *Arthritis Rheum*, 33:1101–7.
- Pakrou N, Selva D, Leibovitch I. 2006. Wegener's granulomatosis: ophthalmic manifestations and management. *Semin Arthritis Rheuma*, 35:284–92.
- Reinhold-Keller E, de Groot K, Holl-Ulrich K, et al. 2001. Severe CNS manifestations as the clinical hallmark in generalized Wegener's granulomatosis consistently negative for antineutrophil cytoplasmic antibodies (ANCA). A report of 3 cases and review of the literature. *Clin Exp Rheumatol*, 19:541–9.
- Stone JH, Holbrook JT, Marriot MA, et al. 2006. Solid malignancies among patients in the Wegener's Granulomatosis Etanercept trial. *Arthritis Rheuma*, 54:1608–18.
- Wardyn KA, Ycińska K, Matuszkiewicz-Rowinska J, et al. 2003. Pseudotumour orbitae as the initial manifestation in Wegener's granulomatosis in a 7-year-old girl. *Clin Rheumatol*, 22:472–4.
- [WGET] Wegener's Granulomatosis Etanercept Trial Research Group. 2005. Etanercept plus standard therapy for Wegener's granulomatosis. *N Engl J Med*, 352:351–61.
- White ES, Lynch JP. 2006. Pharmacological therapy for Wegener's granulomatosis. *Drugs*, 66:1209–28.
- Ziakas NG, Boboridis K, Gratzonidis A, et al. 2004. Wegener's granulomatosis of the orbit in a 5-year-old child. *Eye*, 18:658–60.