

Abnormal regional spontaneous neural activity in visual pathway in retinal detachment patients: a resting-state functional MRI study

Xin Huang^{1,2,*}Dan Li^{3,*}Hai-Jun Li³Yu-Lin Zhong¹Shelby Freeberg⁴Jing Bao¹Xian-Jun Zeng³Yi Shao¹

¹Department of Ophthalmology, The First Affiliated Hospital of Nanchang University, Jiangxi Province Clinical Ophthalmology Institute, Nanchang, Jiangxi, People's Republic of China; ²Department of Ophthalmology, Eye Center, Renmin Hospital of Wuhan University, Wuhan University, Wuhan, Hubei, People's Republic of China; ³Department of Radiology, The First Affiliated Hospital of Nanchang University, Nanchang, Jiangxi, People's Republic of China; ⁴Department of Ophthalmology, University of Florida, Gainesville, FL, USA

³Department of Radiology, The First Affiliated Hospital of Nanchang University, Nanchang, Jiangxi, People's Republic of China; ⁴Department of Ophthalmology, University of Florida, Gainesville, FL, USA

*These authors contributed equally to this work

Correspondence: Xian-Jun Zeng
Department of Radiology, The First Affiliated Hospital of Nanchang University, No 17 Yongwaizheng Street, Donghu District, Nanchang 330006, Jiangxi, People's Republic of China
Email 375135747@qq.com

Yi Shao
Department of Ophthalmology, The First Affiliated Hospital of Nanchang University, No 17 Yongwaizheng Street, Donghu District, Nanchang 330006, Jiangxi, People's Republic of China
Email freebee99@163.com

Objective: The aim of the study was to investigate changes of brain neural homogeneity in retinal detachment (RD) patients using the regional homogeneity (ReHo) method to understand their relationships with clinical features.

Materials and methods: A total of 30 patients with RD (16 men and 14 women), and 30 healthy controls (HCs) (16 men and 14 women) closely matched in age and sex were recruited. Resting-state functional magnetic resonance imaging scans were performed for all subjects. The ReHo method was used to investigate the brain regional neural homogeneity. Patients with RD were distinguished from HCs by receiver operating characteristic curve. The relationships between the mean ReHo signal values in many brain regions and clinical features in RD patients were calculated by Pearson correlation analysis.

Results: Compared with HCs, RD patients had significantly decreased ReHo values in the right occipital lobe, right superior temporal gyrus, bilateral cuneus and left middle frontal gyrus. Moreover, we found that the mean ReHo signal of the bilateral cuneus showed positive relationships with the duration of the RD ($r=0.392$, $P=0.032$).

Conclusion: The RD patients showed brain neural homogeneity dysfunction in the visual pathway, which may underline the pathological mechanism of RD patients with acute vision loss. Besides, the ReHo values can reflect the progress of the RD disease.

Keywords: retinal detachment, neural regional homogeneity, resting state, functional magnetic resonance imaging

Introduction

Retinal detachment (RD) is a severe eye disease in which the retina separates from the layer underneath. RD is often characterized by floaters, flashes and visual field defects.¹ According to a survey in Scotland, the annual incidence of rhegmatogenous RD is 12.05 per 100,000 in Scotland.² The occurrence of RD is associated with various risks including high myopia,³ ocular trauma⁴ and vitreous detachment.⁵ The RD is accompanied by a variety of complications such as proliferative vitreoretinopathy (PVR),⁶ vitreous hemorrhage⁷ and even blindness.⁸ At present, surgery is the main treatment of RD.⁹

Currently, ocular ultrasound and optical coherence tomography (OCT) are the noninvasive technologies used to detect RD. The ocular ultrasound was effective for diagnosis of RD.¹⁰ However, ultrasound can only roughly judge for RD, as it cannot indicate the scope and degree of RD. The OCT can not only make effective diagnoses of RD,¹¹ but it can also provide useful information about the microstructure changes of the retinal layers in RD patients.¹² Besides, the OCT can help in surgical planning

of RD.¹³ Moreover, the spectral-domain OCT can reveal the integrity of the intermediate line and changes in the thickness of the outer nuclear layer, which is an important index for the recovery of visual outcomes after RD repair.¹⁴ The abovementioned researches only focus on the abnormal ocular changes in RD patients. Visual pathways include the retina through the optic nerve to the visual cortex. However, whether RD leads to abnormalities of other visual systems, including the visual pathways and the visual cortex, remains unknown.

Resting-state functional magnetic resonance imaging (rs-fMRI) is an effective method, which has been applied successfully to evaluate the changes of brain activity. The regional homogeneity (ReHo) method, an rs-fMRI measurement method, is thought to be a reliable and sensitive measurement, which can be used to evaluate coherence of the blood oxygen level-dependent signal among neighboring voxels of the whole brain at rest.^{15,16} The ReHo method is widely used to investigate the local synchronization of spontaneous fMRI signals. In our previous studies, the ReHo method has been successfully used to assess the neurological conditions in some eye diseases such as optic neuritis¹⁷ and comitant strabismus.¹⁸

Here, our study is the first to evaluate regional spontaneous neural activity changes in RD patients using the ReHo method. We hypothesized that RD might lead to abnormal visual cortex activity.

Materials and methods

Subjects

A total of 30 patients with RD (16 men and 14 women) were recruited from the Ophthalmology Department of the First Affiliated Hospital of Nanchang University. The inclusion criteria of the study in RD patients were 1) idiopathic RD patients with one or two retinal tear(s); 2) the range of RD being no more than two quadrants; and 3) bilateral eye without any ocular diseases (cataracts, glaucoma, optic neuritis, maculopathy, and so on).

The exclusion criteria of RD in the study were 1) recurrent RD or recurrent after RD repairment operation; 2) RD due to ocular trauma; 3) RD with serious related complications (PVR, vitreous hemorrhage, macular degeneration, and so on); 4) RD patients with a history of laser treatment or surgery; 5) with cardiovascular system diseases such as heart disease and hypertension and 6) with psychiatric disorders and cerebral infarction diseases.

Thirty healthy controls (HCs) (16 men and 14 women) who were age-, sex- and status-matched to subjects in the RD group were also enrolled for this study. All HCs

met the following criteria: 1) no ocular disease with uncorrected visual acuity (VA) >1.0; 2) no psychiatric disorders (depression, bipolar disorder); and 3) ability to be scanned with an MRI (eg, no cardiac pacemaker or implanted metal devices).

The protocol of this research was approved by the First Affiliated Hospital of Nanchang University Medical Ethics Committee, and followed the tenets of the Declaration of Helsinki. All subjects provided written informed consent to participate.

MRI parameters

MRI scanning was performed on a 3-Tesla MR scanner (Trio, Siemens, Munich, Germany). The whole-brain T1-weighted images were obtained with spoiled gradient-recalled echo sequence with the parameters: (repetition time =1,900 ms, echo time =2.26 ms, thickness =1.0 mm, gap =0.5 mm, acquisition matrix =256×256, field of view =250×250 mm, flip angle =9°). Functional images with the parameters (repetition time =2,000 ms, echo time =30 ms, thickness =4.0 mm, gap =1.2 mm, acquisition matrix =64×64, flip angle =90°, field of view =220×220 mm, 29 axial) were corrected.

fMRI data processing

The functional images were analyzed as described previously.¹⁸ Briefly, the data were filtered by software and preprocessed using Statistical Parametric Mapping SPM8 (The MathWorks, Inc., Natick, MA, USA) and Data Processing Assistant for rs-fMRI DPARSFA (Institute of Psychology, CAS., Beijing, People's Republic of China) software.¹⁹ The first 10 volumes of each subject were discarded because of the signal reaching equilibrium. After head motion was corrected, spatial smoothing was done. The fMRI images were detrended and band-pass-filtered (0.01–0.08 Hz) to reduce the effects of low-frequency drift and physiological high-frequency respiratory and cardiac noise.²⁰ Based on Kendall's coefficient of concordance (KCC), each voxel in the brain was calculated voxelwise by applying a cluster size of 26 voxels. We did not regress the global signal out according to a previous study.²¹ Finally, the remaining data were smoothed with a Gaussian kernel of 6×6×6 mm 3 full-width at half-maximum.

ReHo statistical analysis

ReHo computation was performed with REST software (Institute of Psychology, CAS.).¹⁶ ReHo analysis was performed to assess the consistency and similarity for each individual by calculating the KCC of the time series of one given voxel with those of its adjacent voxels in a voxelwise

analysis based on the assumption that a voxel was temporally similar to those of its neighbors.

Statistical analysis

The cumulative clinical measurements, including the duration of the onset of RD, were analyzed in the study with an independent-sample *t*-test using SPSS version 16.0 (SPSS Inc, Chicago, IL, USA) ($P < 0.05$ significant differences).

Statistical analysis was performed with a general linear model analysis using the SPM8 toolkit. The two-sample *t*-tests were used to examine the differences in the ReHo maps between the RD groups and the health controls ($P < 0.01$) for multiple comparisons using Gaussian random field theory ($z > 2.3$, $P < 0.01$, cluster > 40 voxels, AlphaSim corrected).

The mean ReHo values in the different brain regions between the two groups were analyzed by the receiver operating characteristic (ROC) curves method. Pearson correlation was used to evaluate the relationship between the mean ReHo values in different brain regions in the RD group and behavioral performances ($P < 0.05$ significant differences).

Results

Demographics and visual measurements

We did not find any significant differences in age ($P = 0.903$) and weight ($P = 0.816$), and there were significant differences in best-corrected VA-right ($P < 0.001$) and best-corrected VA-left ($P = 0.001$) between the two groups. Meanwhile, the mean values of the duration of RD were 24.05 ± 19.61 days (Table 1).

ReHo differences

Compared with HCs, RD patients had significantly decreased ReHo values in the right occipital lobe, right superior

temporal gyrus (STG), bilateral cuneus and left middle frontal gyrus (MFG) (Figure 1A and B [blue]; Table 2) ($z > 2.3$, $P < 0.01$, cluster > 40 voxels, AlphaSim corrected). The mean values of altered ReHo between the two groups are shown in Figure 1C. In the RD group, the mean ReHo signal of the bilateral cuneus showed the positive relationships with the duration of the RD ($r = 0.392$, $P = 0.032$) (Figure 2).

Receiver operating characteristic curve

We speculated that the ReHo differences between the two groups might be useful diagnostic markers. Thus, the mean ReHo values in the different brain regions were analyzed by the ROC curves method. The areas under the ROC curve were as follows: the right occipital lobe (0.807); right STG (0.764); bilateral cuneus (0.744) and left MFG (0.750) (RDs $<$ HCs) (Figure 3).

Discussion

To our knowledge, the study is the first to investigate the regional spontaneous neural activity changes in RD patients using the ReHo method. In our study, RD patients had significantly decreased ReHo values in the right occipital lobe, right STG, bilateral cuneus and left MFG. Moreover, we found that the mean ReHo signal of the bilateral cuneus showed positive relationships with the duration of the RD ($r = 0.392$, $P = 0.032$).

The occipital lobe is the anatomical region of the visual cortex, which plays a critical role in visual processing. The primary visual cortex is an important part of the occipital lobe, which receives the visual signals from the lateral geniculate body through visual radiation.²² The normal function of the retinal ganglion cells plays a critical role in visual stimulation. The pathological mechanism of RD is when the retinal neuroepithelium separates from the pigment epithelium.²³ The RD may lead to impaired visual evoked potentials.²⁴ Besides, the RD patients were associated with visual loss.²⁵ In our study, we found that the RD patients had significantly decreased ReHo values in the right occipital lobe, which reflected the dysfunction of the local synchronization of brain activities in the brain region. Therefore, we speculated that RD not only leads to abnormal function of the retina, but also affects the function of the visual cortex.

The cuneus is a part of the occipital lobe, which plays an important role in visual processing. The anteromedial cuneus is needed to interact with the primary visual cortex V1 to encode visual information to the extrastriate cortices.²⁶ Meanwhile, the cuneus is part of the visual pathway, which is involved in spatial location.²⁷ Moreover, the dysfunction

Table 1 Demographics and clinical measurements by group

Condition	RD	HC	t	P-value*
Male/female	16/14	16/14	N/A	> 0.99
Age (years)	51.40 ± 7.72	51.17 ± 6.95	0.123	0.903
Weight (kg)	67.17 ± 3.21	66.93 ± 4.42	0.234	0.816
Handedness	30R	30R	N/A	> 0.99
Duration of RD (days)	24.05 ± 19.61	N/A	N/A	N/A
Best-corrected VA-right eye	0.60 ± 0.55	1.03 ± 0.28	-3.729	< 0.001
Best-corrected VA-left eye	0.61 ± 0.59	1.01 ± 0.28	-3.370	0.001

Notes: * $P < 0.05$ independent *t*-tests comparing two groups. Data shown as mean \pm standard deviation.

Abbreviations: RD, retinal detachment; HC, healthy control; N/A, not applicable; VA, visual acuity.

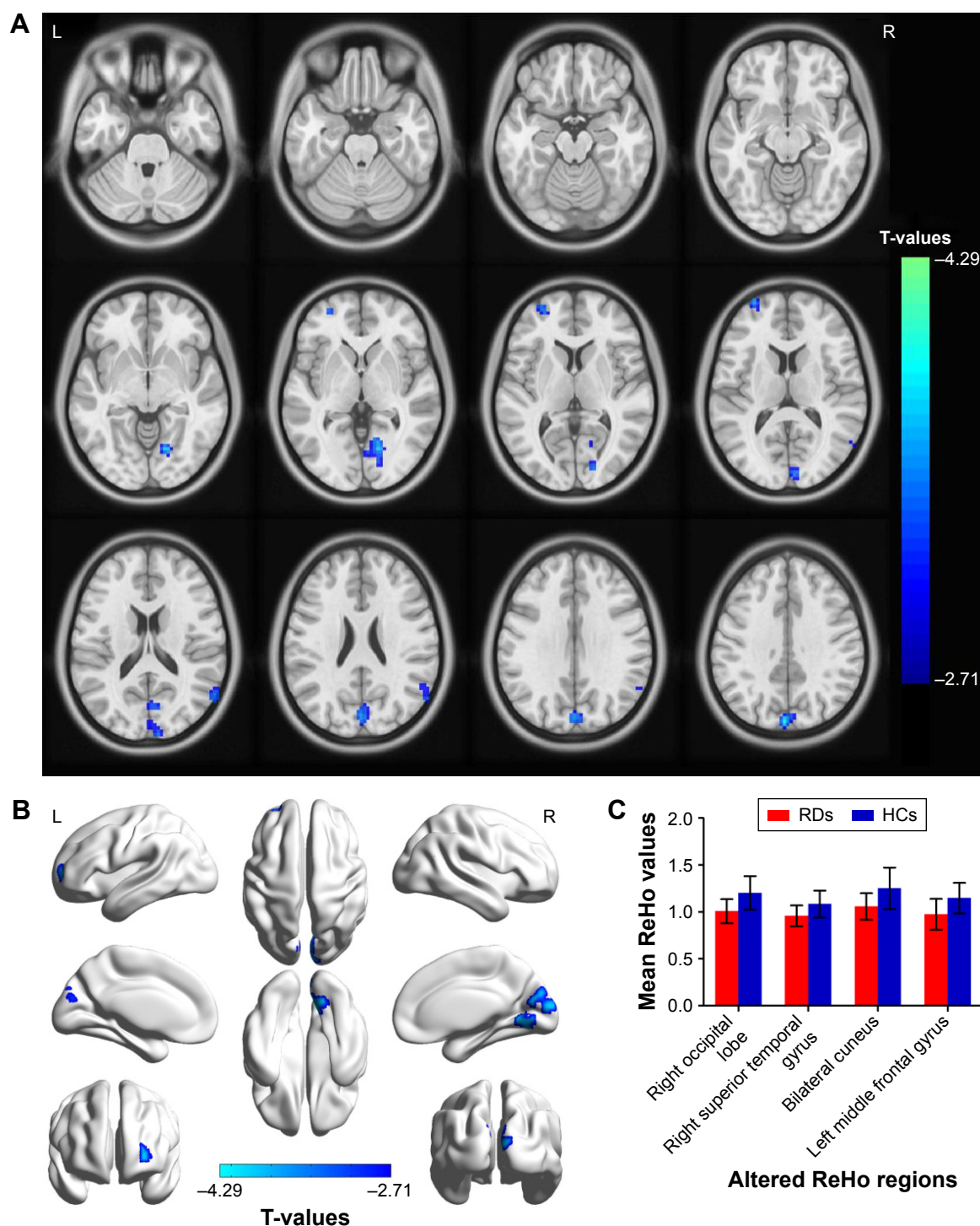

Figure 1 Spontaneous brain activity in the RDs and HCs. Significant activity differences were observed in the right occipital lobe, right superior temporal gyrus, bilateral cuneus and left middle frontal gyrus for multiple comparisons using Gaussian random field theory ($z > 2.3$, $P < 0.01$, cluster > 40 voxels, AlphaSim corrected). (A) and (B) The mean values of altered ReHo values between the RD and HC groups (C).

Abbreviations: ReHo, regional homogeneity; RD, retinal detachment; HC, healthy controls; L, left; R, right.

of the cuneus is seen in many diseases, such as trigeminal neuralgia²⁸ and panic disorder.²⁹ In our study, we found that the RD patients showed significantly decreased ReHo values in the bilateral cuneus, which indicated the dysfunction of the local synchronization of brain activities. Moreover, the ReHo

signal of the bilateral cuneus showed positive relationships with the duration of the RD ($r = 0.392$, $P = 0.032$). Thus, we speculated that the RD patients were associated with impaired brain activities in the cuneus. Besides, the degree of impaired cuneus may reflect the progress of the RD disease.

Table 2 Brain areas with significantly different ReHo values between two groups

Brain areas	MNI			Cluster size	BA	L/R	Peak T-values
	coordinates						
	x	y	z				
RDs < HCs							
Occipital lobe	18	-69	-3	110	18	R	-4.193
Superior temporal gyrus	60	-63	15	54	39	R	-3.462
Cuneus	-3	-87	39	181	19	B	-4.295
Middle frontal gyrus	-30	63	12	41	10	L	-3.554

Note: The statistical threshold was set at the voxel level with $P < 0.05$ for multiple comparisons using Gaussian random field theory ($z > 2.3$, $P < 0.01$, cluster > 40 voxels, AlphaSim corrected).

Abbreviations: B, bilateral; BA, Brodmann area; HCs, healthy controls; L, left; MNI, Montreal Neurological Institute; R, right; RD, retinal detachment; ReHo, regional homogeneity.

The STG is located in the temporal lobe, which plays an important role in auditory processing³⁰ and auditory memory.³¹ The STG is also involved in visual search insights³² and visual information processing.³³ In our study, we found that the RD patients showed decreased ReHo values in the right STG, which reflects the impaired synchronization of brain activities in the STG. We speculated that RD might lead to the dysfunction of auditory and visual information processing.

The MFG is a part of frontal gyrus, which is involved in the contingency awareness³⁴ and cognition.³⁵ Besides, the MFG is associated with executive attention.³⁶ In our study, we found that the RD patients had significantly decreased ReHo values in the left MFG, which might indicate that RD leads to the dysfunction of cognitive activities.

Conclusion

In summary, our results showed that the RD patients had brain neural homogeneity dysfunction in the visual pathway,

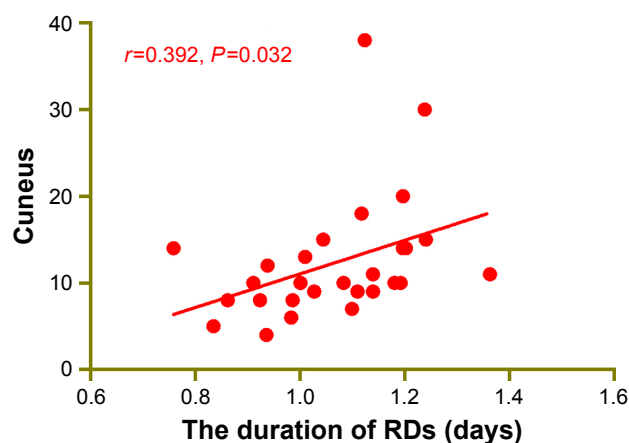

**Figure 2** Correlations between the mean ReHo signal values and behavioral performance.

Note: In the RDs group, the mean ReHo signal of the bilateral cuneus showed positive relationships with the duration of the RD ($r=0.392$, $P=0.032$).

Abbreviations: ReHo, regional homogeneity; RD, retinal detachment.

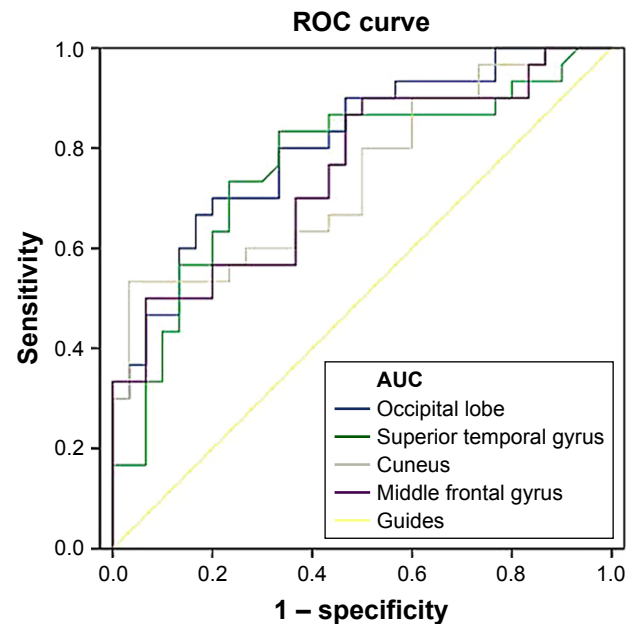

**Figure 3** ROC curve analysis of the mean ReHo values for altered brain regions.

Notes: The areas under the ROC curve were 0.807 ($P < 0.001$; 95% CI: 0.698–0.915) for the right occipital lobe; 0.764 ($P < 0.001$; 95% CI: 0.640–0.889) for the right superior temporal gyrus; and 0.744 ($P = 0.001$; 95% CI: 0.620–0.869) for the bilateral cuneus; 0.750 ($P = 0.001$; 95% CI: 0.627–0.873) for the left middle frontal gyrus (RDs < HCs).

Abbreviations: HCs, healthy controls; RD, retinal detachment; ReHo, regional homogeneity; ROC, receiver operating characteristic.

which may underline pathological mechanisms of the RD patients with acute vision loss. Besides, the ReHo values can reflect the progress of the RD disease.

Acknowledgments

This work was supported by grants from the National Natural Science Foundation of China (No: 81660158, 81160118, 81460092, 81400372); Jiangxi Province Voyage Project (No: 2014022); Natural Science Key Project of Jiangxi Province (No: 20161ACB21,017); Youth Science Foundation of Jiangxi Province (No: 20151BAB215016); Technology and Science Foundation of Jiangxi Province (No: 20151BBG70223); Health Development Planning Commission Science Foundation of Jiangxi Province (No: 20175115, 20175116).

Disclosure

The authors report no conflicts of interest in this work.

References

1. Lumi X, Hawlina M, Glavač D, et al. Aging of the vitreous: from acute onset floaters and flashes to retinal detachment. *Aging Res Rev*. 2015; 21:71–77.
2. Mitry D, Charteris DG, Yorston D, et al. The epidemiology and socio-economic associations of retinal detachment in Scotland: a two-year prospective population-based study. *Invest Ophthalmol Vis Sci*. 2010; 51(10):4963–4968.

3. Baba T, Ohno-Matsui K, Futagami S, et al. Prevalence and characteristics of foveal retinal detachment without macular hole in high myopia. *Am J Ophthalmol*. 2003;135(3):338–342.
4. Lee TH, Chen YH, Kuo HK, et al. Retinal detachment associated with basketball-related eye trauma. *Am J Ophthalmol*. 2017;180:97–101.
5. Williams KM, Watt L, Williamson TH. Acute symptomatic posterior vitreous detachment and delayed retinal breaks. *Acta Ophthalmol*. 2011;89(1):e100–e101.
6. Joeres S, Kirchhof B, Jousen AM. PVR as a complication of rhegmatogenous retinal detachment: a solved problem? *Br J Ophthalmol*. 2006;90(6):796–797.
7. Sarrafizadeh R, Hassan TS, Ruby AJ, et al. Incidence of retinal detachment and visual outcome in eyes presenting with posterior vitreous separation and dense fundus-obscuring vitreous hemorrhage. *Ophthalmology*. 2001;108(12):2273–2278.
8. Chen KH, Chen LR. Bilateral retinal detachment with subsequent blindness in a pregnant woman with severe pre-eclampsia. *Taiwan J Obstet Gynecol*. 2013;52(1):142–144.
9. Manners S, Ng JQ, Kemp-Casey A, Chow K, Kang CY, Preen DB. Retinal detachment surgery in Western Australia (2000–2013): a whole-population study. *Br J Ophthalmol*. Epub 2017 Apr 8.
10. Yoonessi R, Hussain A, Jang TB. Bedside ocular ultrasound for the detection of retinal detachment in the emergency department. *Acad Emerg Med*. 2010;17(9):913–917.
11. Akiba J, Konno S, Sato E, Yoshida A. Retinal detachment and retinoschisis detected by optical coherence tomography in a myopic eye with a macular hole. *Ophthalmic Surg Lasers*. 2000;31(3):240–242.
12. Kim JH, Park DY, Ha HS, Kang SW. Topographic changes of retinal layers after resolution of acute retinal detachment. *Invest Ophthalmol Vis Sci*. 2012;53(11):7316–7321.
13. Auger G, Winder S. Spectral domain OCT: an aid to diagnosis and surgical planning of retinal detachments. *J Ophthalmol*. 2011;2011:725362.
14. Gharbiya M, Grandinetti F, Scavella V, et al. Correlation between spectral-domain optical coherence tomography findings and visual outcome after primary rhegmatogenous retinal detachment repair. *Retina*. 2012;32(1):43–53.
15. Zang Y, Jiang T, Lu Y, He Y, Tian L. Regional homogeneity approach to fMRI data analysis. *Neuroimage*. 2004;22(1):394–400.
16. Tononi G, McIntosh AR, Russell DP, Edelman GM. Functional clustering: identifying strongly interactive brain regions in neuroimaging data. *Neuroimage*. 1998;7(2):133–149.
17. Shao Y, Cai FQ, Zhong YL, et al. Altered intrinsic regional spontaneous brain activity in patients with optic neuritis: a resting-state functional magnetic resonance imaging study. *Neuropsychiatr Dis Treat*. 2015;11:3065–3073.
18. Huang X, Li SH, Zhou FQ, et al. Altered intrinsic regional brain spontaneous activity in patients with comitant strabismus: a resting-state functional MRI study. *Neuropsychiatr Dis Treat*. 2016;12:1303–1308.
19. Chao-Gan Y, Yu-Feng Z. DPARSF: A MATLAB toolbox for “pipeline” data analysis of resting-state fMRI. *Front Syst Neurosci*. 2010;4:13.
20. Lowe MJ, Mock BJ, Sorenson JA. Functional connectivity in single and multislice echoplanar imaging using resting-state fluctuations. *Neuroimage*. 1998;7(2):119–132.
21. Murphy K, Birn RM, Handwerker DA, Jones TB, Bandettini PA. The impact of global signal regression on resting state correlations: are anti-correlated networks introduced? *Neuroimage*. 2009;44(3):893–905.
22. Chen W, Zhu XH. Correlation of activation sizes between lateral geniculate nucleus and primary visual cortex in humans. *Magn Reson Med*. 2001;45(2):202–205.
23. Schubert HD. Structural organization of choroidal colobomas of young and adult patients and mechanism of retinal detachment. *Trans Am Ophthalmol Soc*. 2005;103:457–472.
24. Özgür S, Eşgin H. Macular function of successfully repaired macula-off retinal detachments. *Retina*. 2007;27(3):358–364.
25. Di Lauro S, Castrejón M, Fernández I, et al. Loss of visual acuity after successful surgery for macula-on rhegmatogenous retinal detachment in a prospective multicentre study. *J Ophthalmol*. 2015;2015:821864.
26. Vanni S, Tanskanen T, Seppä M, Uutela K, Hari R. Coinciding early activation of the human primary visual cortex and anteromedial cuneus. *Proc Natl Acad Sci U S A*. 2001;98(5):2776–2780.
27. Rao H, Zhou T, Zhuo Y, Fan S, Chen L. Spatiotemporal activation of the two visual pathways in form discrimination and spatial location: a brain mapping study. *Hum Brain Mapp*. 2003;18(2):79–89.
28. Parise M, Kubo TT, Doring TM, Takamoto G, Vincent M, Gasparetto EL. Cuneus and fusiform cortices thickness is reduced in trigeminal neuralgia. *J Headache Pain*. 2014;15:17.
29. Lai CH, Wu YT. Decreased regional homogeneity in lingual gyrus, increased regional homogeneity in cuneus and correlations with panic symptom severity of first-episode, medication-naïve and late-onset panic disorder patients. *Psychiatry Res*. 2013;211(2):127–131.
30. Howard MA, Volkov IO, Mirsky R, et al. Auditory cortex on the human posterior superior temporal gyrus. *J Comp Neurol*. 2000;416(1):79–92.
31. Muñoz-López M, Insausti R, Mohedano-Moriano A, Mishkin M, Saunders RC. Anatomical pathways for auditory memory II: information from rostral superior temporal gyrus to dorsolateral temporal pole and medial temporal cortex. *Front Neurosci*. 2015;9:158.
32. Gharabaghi A, Fruhmann Berger M, Tagatiba M, Karnath HO. The role of the right superior temporal gyrus in visual search-insights from intraoperative electrical stimulation. *Neuropsychologia*. 2006;44(12):2578–2581.
33. Beauchamp MS, Lee KE, Argall BD, Martin A. Integration of auditory and visual information about objects in superior temporal sulcus. *Neuron*. 2004;41(5):809–823.
34. Carter RM, O’Doherty JP, Seymour B, Koch C, Dolan RJ. Contingency awareness in human aversive conditioning involves the middle frontal gyrus. *Neuroimage*. 2006;29(3):1007–1012.
35. Achiron A, Chapman J, Tal S, Bercovich E, Gil H, Achiron A. Superior temporal gyrus thickness correlates with cognitive performance in multiple sclerosis. *Brain Struct Funct*. 2013;218(4):943–950.
36. Andersson M, Ystad M, Lundervold A, Lundervold AJ. Correlations between measures of executive attention and cortical thickness of left posterior middle frontal gyrus – a dichotic listening study. *Behav Brain Funct*. 2009;5:41.

Neuropsychiatric Disease and Treatment

Publish your work in this journal

Neuropsychiatric Disease and Treatment is an international, peer-reviewed journal of clinical therapeutics and pharmacology focusing on concise rapid reporting of clinical or pre-clinical studies on a range of neuropsychiatric and neurological disorders. This journal is indexed on PubMed Central, the ‘PsycINFO’ database and CAS,

Submit your manuscript here: <http://www.dovepress.com/neuropsychiatric-disease-and-treatment-journal>

Dovepress

and is the official journal of The International Neuropsychiatric Association (INA). The manuscript management system is completely online and includes a very quick and fair peer-review system, which is all easy to use. Visit <http://www.dovepress.com/testimonials.php> to read real quotes from published authors.