

Pediatric endogenous *Haemophilus influenzae* endophthalmitis with presumed hyposplenism

Masatoshi Haruta
Yumiko Yoshida
Ryoji Yamakawa

Department of Ophthalmology,
Kurume University School of
Medicine, Kurume, Japan

Background: Endogenous bacterial endophthalmitis is a rare but potentially devastating intraocular infection that can have severe sight-threatening complications. Most patients with endogenous bacterial endophthalmitis have underlying infectious conditions, such as diabetes or malignancy, which predispose them to infection.

Case report: A 1-year-old girl presented with cloudiness of the right eye. Ocular examination showed a cloudy cornea in the right eye with conjunctival injection and hypopyon. The intraocular pressure was 43 mmHg, and the fundus could not be visualized. She had an 8-day history of fever, and cerebrospinal fluid analysis showed typical findings of bacterial meningitis. She was clinically diagnosed with bacterial meningitis and endophthalmitis in the right eye and was treated with intravenous, topical, and intravitreal antibiotics and vitrectomy. *Haemophilus influenzae* was isolated from the blood and cerebrospinal fluid cultures, but not from the aqueous and vitreous cultures. Four months later, her pediatrician diagnosed *Streptococcus pneumoniae* meningitis, but she had no clinical signs of endophthalmitis. Seven years after the initial presentation, the best-corrected visual acuity was 20/40 in the right eye.

Discussion: Endophthalmitis caused by *H. influenzae* is generally associated with poor visual outcomes; however, the patient in the current case responded well to the treatment. The patient had recurrent bacterial meningitis caused by *H. influenzae* and *S. pneumoniae* within a 4-month period. Magnetic resonance imaging was performed to search for underlying infectious causes and revealed that the patient had an extremely small spleen for her age. Because the spleen is critical for clearing encapsulated bacteria such as *H. influenzae* or *S. pneumoniae*, we speculated that hyposplenism led to the bloodstream infection of *H. influenzae* and then endogenous endophthalmitis in the right eye.

Keywords: intravitreal antibiotics, meningitis, *Streptococcus pneumoniae*, vitrectomy

Introduction

Endogenous bacterial endophthalmitis is a rare but potentially devastating intraocular infection that can have severe sight-threatening complications.¹⁻³ Most patients with endogenous bacterial endophthalmitis have underlying infectious conditions, such as diabetes or malignancy, which predispose them to infection.

We report the case of a 1-year-old girl who developed *Haemophilus influenzae* meningitis with endogenous endophthalmitis in the right eye. Although endophthalmitis caused by *H. influenzae* is generally associated with poor visual outcomes, the patient responded well to the treatment. Magnetic resonance imaging showed the presence of an extremely small spleen considering the patient's age. Because the spleen is critical

Correspondence: Masatoshi Haruta
Department of Ophthalmology,
Kurume University School of
Medicine, 67 Asahi-machi, Kurume,
Fukuoka 830-0011, Japan
Tel +81 942 31 7574
Fax +81 942 37 0324
Email haruta_masatoshi@med.kurume-u.
ac.jp

for clearing encapsulated bacteria such as *H. influenzae* or *Streptococcus pneumoniae*, we speculate that hyposplenism led to the bloodstream infection of *H. influenzae* and then endogenous endophthalmitis in the right eye.

Case report

A 1-year-old girl was referred to Kurume University Hospital because her mother noticed cloudiness of the right eye 8 hours earlier. Examination showed a cloudy cornea in the right eye with severe conjunctival injection and hypopyon. The intraocular pressure was 43 mmHg, and the fundus could not be visualized. Her left eye was normal.

The patient had an 8-day history of fever and was treated with oral cefditoren pivoxil for 5 days followed by oral azithromycin for 3 days before admission. She seemed uncomfortable. Her temperature was 38.3°C, pulse 128 beats per minute, blood pressure 118/70 mmHg, and respiratory rate 48 breaths per minute. The white cell count was 45,000 per cubic millimeter, and the C-reactive protein value was 15.4 mg/dL. Cerebrospinal fluid analysis showed typical findings of bacterial meningitis, including a white cell count of 6,400 per cubic millimeter, a protein level of 148 mg/dL, and a glucose level of 24 mg/dL.

The patient was clinically diagnosed with bacterial meningitis and endophthalmitis in the right eye. Her mother was informed of the treatment and provided written informed consent for this case report. She was treated with intravenous meropenem and vancomycin for 7 days and then with meropenem alone for another 8 days. She also received topical gatifloxacin and cefmenoxime hydrochloride eye drops and received an injection of intravitreal imipenem/cilastatin and vancomycin on the third day (Figure 1A). Although the hypopyon in the right eye improved after the intravitreal injection, B-scan ultrasonography showed increased vitreous opacities in the right eye. She underwent a 25-gauge vitrectomy and received an additional intravitreal injection of

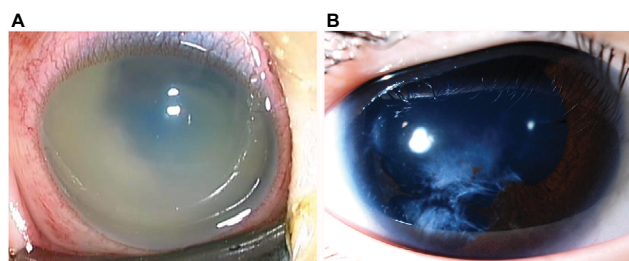

Figure 1 (A) External photograph of the right eye of a 1-year-old girl patient shows a cloudy cornea, hypopyon, and no posterior view on the third day after the initial presentation. (B) External photograph of the right eye 7 years after the treatment with intravenous, topical, and intravitreal antibiotics and vitrectomy shows focal iris atrophy and cortical lens opacities.

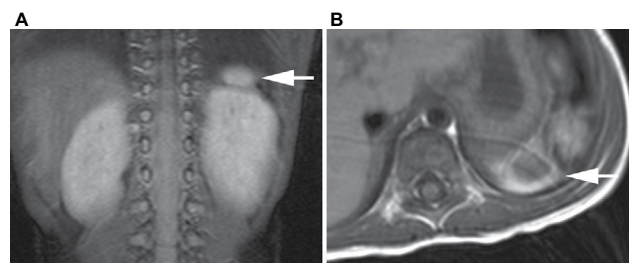

Figure 2 (A) Coronal and (B) axial abdominal magnetic resonance images show a 1 cm soft-tissue density (arrows) that was thought to be a hypoplastic spleen in the normal location of the spleen.

imipenem/cilastatin and ceftazidime on the sixth day. During vitrectomy, the retina seemed to be intact and no tamponade was used. The appearance of the right eye returned to normal 1 month after the vitrectomy. *H. influenzae* was isolated from the blood and cerebrospinal fluid cultures but not from the aqueous and vitreous cultures.

Four months later, her pediatrician diagnosed *S. pneumoniae* meningitis, but she had no clinical signs of endophthalmitis. She was treated with intravenous panipenem/betamipron for 7 days and then with ampicillin for another 7 days. Magnetic resonance imaging showed a 1 cm soft-tissue density that was thought to be a hypoplastic spleen in the normal location of the spleen (Figure 2). After her infection, she received *H. influenzae* type b conjugate vaccine which was introduced in Japan in 2008. Seven years after the initial presentation, her best-corrected visual acuity was 20/40 and her intraocular pressure was 17 mmHg in the right eye (Figure 1B).

The Ethical Committee of Kurume University approved this retrospective case report.

Discussion

Bacterial endophthalmitis can be classified as either exogenous or endogenous, depending on the route of infection. Exogenous bacterial endophthalmitis usually occurs after ocular surgery or penetrating ocular trauma. However, endogenous bacterial endophthalmitis occurs when bacteria enter the bloodstream from distant foci of infections and then cross the blood–ocular barrier into the eye. In the current case, the diagnosis of endogenous *H. influenzae* endophthalmitis was made because *H. influenzae* was isolated from the blood and cerebrospinal fluid cultures and the patient had no history of ocular surgery or trauma.

In general, endophthalmitis caused by *H. influenzae* is associated with poor visual outcomes despite prompt treatment with appropriate antibiotics and often with vitrectomy. Yoder et al reported that 6 of 16 eyes with endophthalmitis caused by *H. influenzae* had a final visual acuity of no

light perception.⁴ Gupta et al reported that infection with *H. influenzae* was associated strongly with a final outcome of enucleation or evisceration.⁵ However, in studies that focused only on endogenous *H. influenzae* endophthalmitis involving children younger than 3 years of age, the prognosis with antibiotic treatment was more favorable, and enucleation was necessary in only one of seven eyes.^{1,6,7} The patient in the current case also responded well to the antibiotic treatment and vitrectomy despite infection with *H. influenzae*.

The pathogens that most commonly cause sepsis in patients who have undergone splenectomy are *H. influenza* and *S. pneumoniae*.⁸ The current patient had recurrent bacterial meningitis caused by *H. influenzae* and *S. pneumoniae* within a 4-month period. Magnetic resonance imaging was performed to search for underlying infectious causes and also revealed that the patient had an extremely small spleen for her age. If a small spleen is functionally impaired, a patient might be more susceptible to an infection with encapsulated bacteria, such as *H. influenzae* or *S. pneumoniae*. Therefore, in the current patient, we speculated that hyposplenism led to the bloodstream infection of *H. influenza* and subsequent endogenous endophthalmitis in the right eye.

Diagnosing endogenous bacterial endophthalmitis remains challenging. Jackson et al reported that the rate of diagnostic delay was as high as 26%.^{2,3} Due to its rarity, endogenous bacterial endophthalmitis in the pediatric population is often unsuspected and misdiagnosed.^{9,10} In addition, it is usually difficult to perform a detailed clinical examination on uncooperative patients. Furthermore, young children may not be able to recognize or verbalize their symptoms, making early diagnosis even more difficult. Nevertheless, early

diagnosis and prompt treatment of pediatric endogenous bacterial endophthalmitis, which may lead to improved visual outcomes, should always be pursued.

Acknowledgment

The authors thank Lynda Charters for her contribution to the manuscript.

Disclosure

The authors report no conflicts of interest in this work.

References

1. Greenwald MJ, Wohl LG, Sell CH. Metastatic bacterial endophthalmitis: a contemporary reappraisal. *Surv Ophthalmol*. 1986;31(2):81–101.
2. Jackson TL, Eykyn SJ, Graham EM, Stanford MR. Endogenous bacterial endophthalmitis: a 17-year prospective series and review of 267 reported cases. *Surv Ophthalmol*. 2003;48(4):403–423.
3. Jackson TL, Paraskevopoulos T, Georgalas I. Systematic review of 342 cases of endogenous bacterial endophthalmitis. *Surv Ophthalmol*. 2014;59(6):627–635.
4. Yoder DM, Scott IU, Flynn HW, Miller D. Endophthalmitis caused by *Haemophilus influenzae*. *Ophthalmology*. 2004;111(11):2023–2026.
5. Gupta A, Orlans HO, Hornby SJ, Bowler IC. Microbiology and visual outcomes of culture-positive bacterial endophthalmitis in Oxford, UK. *Graefes Arch Clin Exp Ophthalmol*. 2014;252(11):1825–1830.
6. Sastry RV, Baker CJ. Endophthalmitis associated with *Haemophilus influenzae* type b bacteremia and meningitis. *Am J Dis Child*. 1979;133(6):606–608.
7. Taylor JR, Cibis GW, Hamtil LW. Endophthalmitis complicating *Haemophilus influenzae* type B meningitis. *Arch Ophthalmol*. 1980;98(2):324–326.
8. Rubin LG, Schaffner W. Clinical practice. Care of the asplenic patient. *N Engl J Med*. 2014;371(4):349–356.
9. Khan S, Athwal L, Zarbin M, Bhagat N. Pediatric infectious endophthalmitis: a review. *J Pediatr Ophthalmol Strabismus*. 2014;51(3):140–153.
10. Chaudhry IA, Shamsi FA, Al-Dhibi H, Khan AO. Pediatric endogenous bacterial endophthalmitis: case report and review of the literature. *JAAPOS*. 2006;10(5):491–493.

International Medical Case Reports Journal

Publish your work in this journal

The International Medical Case Reports Journal is an international, peer-reviewed open-access journal publishing original case reports from all medical specialties. Previously unpublished medical posters are also accepted relating to any area of clinical or preclinical science. Submissions should not normally exceed 2,000 words or

Submit your manuscript here: <https://www.dovepress.com/international-medical-case-reports-journal-journal>

4 published pages including figures, diagrams and references. The manuscript management system is completely online and includes a very quick and fair peer-review system, which is all easy to use. Visit <http://www.dovepress.com/testimonials.php> to read real quotes from published authors.

Dovepress