

Spectral domain optical coherence tomography imaging of subretinal bands associated with chronic retinal detachments

Nikisha Kothari
Ajay E Kuriyan
Harry W Flynn Jr

Department of Ophthalmology,
Bascom Palmer Eye Institute,
Miller School of Medicine, University
of Miami, Miami, FL, USA

Abstract: We report three patients with subretinal bands associated with retinal detachment in chronic retinal detachments who underwent successful retinal reattachment. Subretinal bands before and after surgery can be identified on clinical examination and spectral domain optical coherence tomography. Removal of subretinal bands is not mandatory to achieve retinal reattachment.

Keywords: subretinal bands, retinal detachment, optical coherence tomography

Introduction

Proliferative vitreoretinopathy (PVR) occurs in 5%–10% of patients and is the most common cause of failure of retinal detachment (RD) surgery. The Silicone Study further classified PVR into focal or diffuse posterior PVR, subretinal PVR, and anterior PVR.¹ Subretinal fibrosis is reported to occur in up to 15% of rhegmatogenous RDs.^{2–4} Retinal pigment epithelial cells may migrate on the detached outer retinal surface, proliferate, and differentiate into mesenchymal cells.^{5,6}

The advent of spectral domain optical coherence tomography (SD-OCT) enables imaging of hyperreflective subretinal fibrotic bands in chronic RDs. To our knowledge, this is the first report of using SD-OCT to document subretinal bands associated with chronic RD. We did not have approval from our institutional review board as it is not required at our institution (University of Miami- Miller School of Medicine) for up to 3 patients. All procedures were performed in accordance with the Declaration of Helsinki.

Case I

A 20-year-old female with high myopia presented with diminished peripheral vision in her right eye. Her best-corrected visual acuity (BCVA) was 20/25 oculus dexter (OD) and 20/20 oculus sinister (OS). Dilated fundus examination revealed a nasal shallow RD, lattice degeneration with multiple breaks superonasally, and a subretinal band inferiorly (Figure 1A). SD-OCT demonstrated a band of subretinal fibrosis along with subretinal fluid (Figure 1B). After lengthy discussion of management options, the patient elected for observation. However, 1 month later her BCVA diminished from 20/25 to 20/40 OD, which corresponded to progression of her detachment into the macula. The patient underwent a scleral buckling procedure and external drainage of subretinal fluid. Her BCVA improved to 20/25 and her retina remained attached with a persistent subretinal fibrotic band (Figure 1C) at her 3-year follow-up. SD-OCT confirmed the presence of persistent subretinal bands and resolution of subretinal fluid (Figure 1D).

Correspondence: Harry W Flynn Jr
Bascom Palmer Eye Institute, 900 NW
17th Avenue, Miami, FL 33136, USA
Tel +1 305 326 6118
Fax +1 305 326 6417
Email hflynn@med.miami.edu

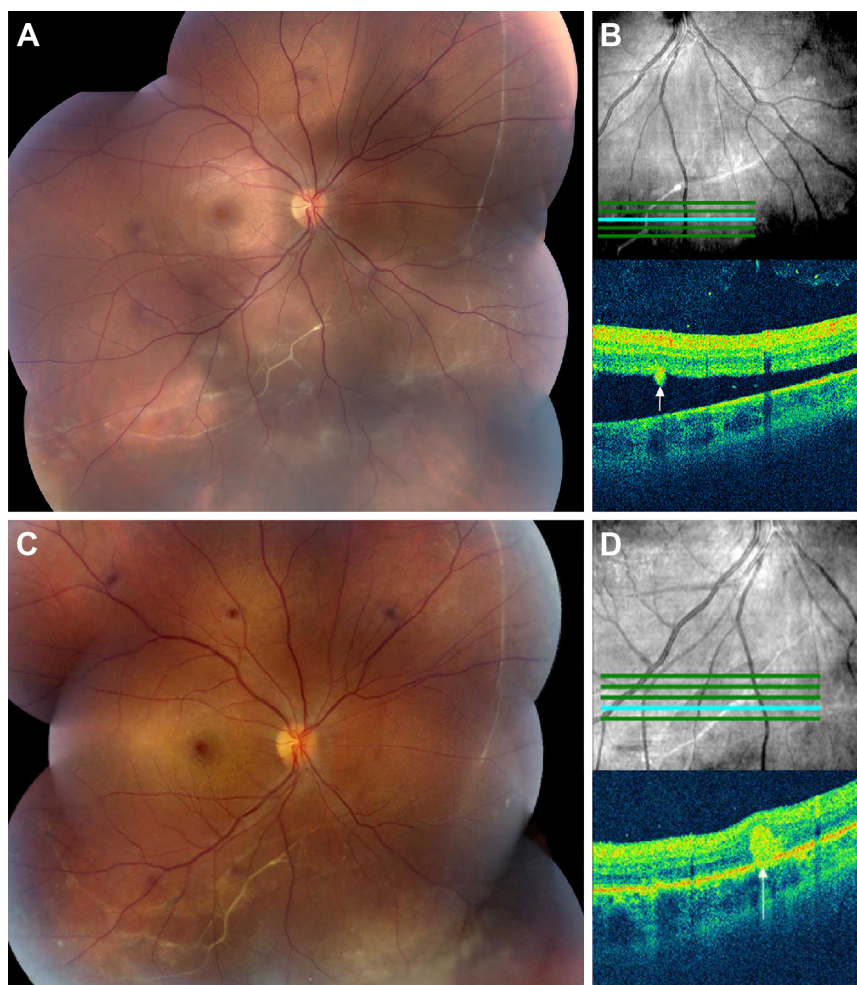

Figure 1 Fundus photography and SD-OCT imaging, case 1.

Notes: (A) Preoperative fundus photograph demonstrated an inferonasal retinal detachment with extensive subretinal fibrotic band formation. (B) Preoperative SD-OCT in the right eye demonstrated subretinal fluid and a subretinal band (Cirrus OCT). (C) Fundus photography 7 months after scleral buckling procedure demonstrated persistent subretinal bands. (D) Postoperative SD-OCT demonstrated resolution of subretinal fluid, a persistent subretinal band, and thinning of the outer retina (Cirrus OCT).

Abbreviation: SD-OCT, spectral domain optical coherence tomography.

Case 2

A 24-year-old male presented with no light perception vision in the right eye due to previous trauma and an RD in his left eye related to toxoplasmosis. He initially underwent a scleral buckling procedure and received treatment for toxoplasmosis. The patient underwent three subsequent operations for recurrent RD including: 1) revision of the scleral buckle, 2) pars plana vitrectomy, sulfur hexafluoride (SF_6) gas injection, and repeat revision of the scleral buckle 1 month later, and 3) a pars plana vitrectomy, fluid–air exchange, membrane peel, endolaser, and perfluoropropane (C_3F_8) gas injection 9 years later. His BCVA has remained 20/50 OS, and the posterior segment examination revealed an encircling scleral buckle, peripheral laser scars, subretinal bands, and no recurrence of active toxoplasmosis was observed during

his follow-up visit 37 years later (Figure 2A). SD-OCT demonstrated a hyperreflective subretinal band corresponding to the subretinal fibrosis (Figure 2B).

Case 3

A 43-year-old female with history of high myopia and LASIK (laser-assisted in situ keratomileusis) in both eyes presented after she noticed a visual field defect in her right eye. Her BCVA was 20/20 in both eyes. Dilated fundus examination revealed an RD with a subretinal band temporally associated with lattice and multiple holes in the right eye (Figure 3A). She underwent a scleral buckling procedure with successful reattachment of her retina (Figure 3C). Her BCVA was 20/20 OU (oculus uterque), and her examination by SD-OCT at the 2-year follow-up showed a stable subretinal band temporally (Figure 3D).

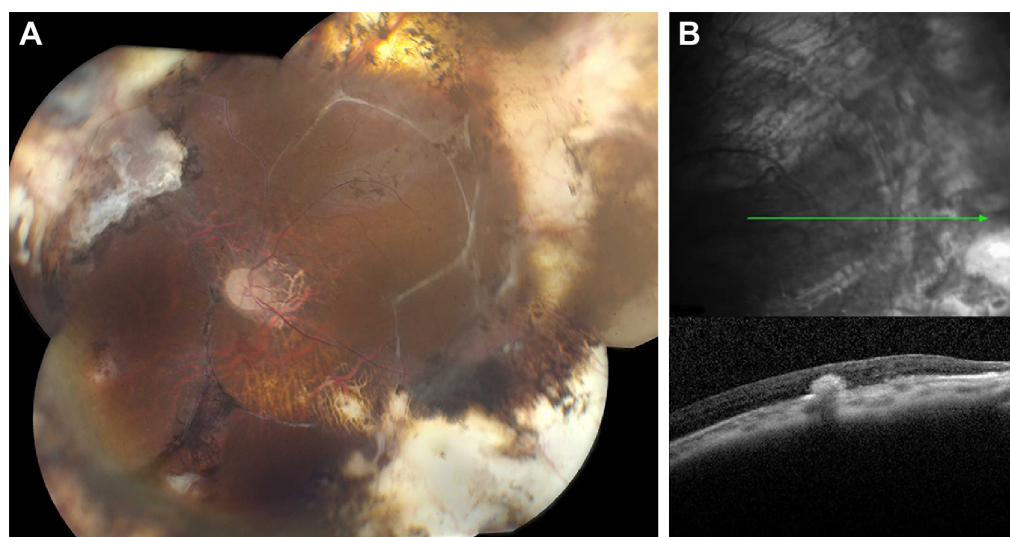

Figure 2 Fundus photography and SD-OCT imaging, case 2.

Notes: (A) Postoperative fundus photography of the left eye demonstrated endolaser scars, scleral buckle, subretinal fibrotic bands, and attached retina. (B) Postoperative SD-OCT demonstrated a subretinal band with thinning of the outer retina and traction (Heidelberg OCT).

Abbreviation: SD-OCT, spectral domain optical coherence tomography.

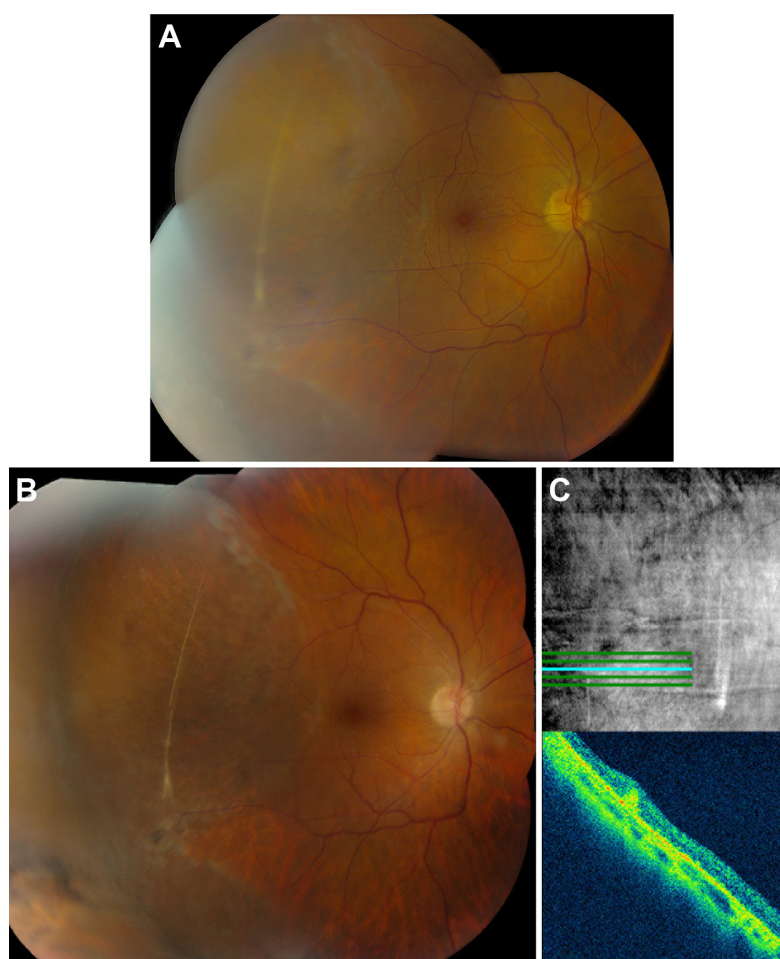

Figure 3 Fundus photography and SD-OCT imaging, case 3.

Notes: (A) Preoperative fundus photograph demonstrated a temporal retinal detachment and a subretinal fibrotic band. (B) Postoperative fundus photograph demonstrated scleral buckle, a subretinal band, and successfully reattached retina. (C) Postoperative SD-OCT demonstrated a hyperreflective subretinal band and thinning of the outer retina.

Abbreviation: SD-OCT, spectral domain optical coherence tomography.

Discussion

RD with PVR may be associated with development of fibrotic bands possibly causing failure of RD repair. Based on the current classification scheme, subretinal bands are considered as part of more advanced PVR.⁷ However, successful reattachment after a single surgery for isolated subretinal PVR ranges from 89% to 95%.^{2,3,8,9} If removal of subretinal bands is required to achieve reattachment, the success rate decreases to 65% in one study.³ In addition, the presence of concomitant preretinal PVR alters management and reduces success rates.⁸

The current series demonstrates that successful retinal reattachment without removing subretinal bands can be accomplished by a scleral buckling procedure, with or without vitrectomy. However, subretinal bands causing a napkin-ring configuration are more likely to require pars plana vitrectomy, retinotomy, and excision of subretinal membranes.

In conclusion, we present SD-OCT findings of subretinal fibrotic bands in three patients who underwent successful anatomic reattachment without removal of the subretinal bands. In an era of multimodal imaging, OCT studies are useful in documenting the extent and location of subretinal bands and may guide preoperative surgical assessment.

Acknowledgments

This study was supported by the NIH Center Core Grant P30EY014801, an unrestricted grant to the University of Miami from National Eye Institute, a grant from the Research

to Prevent Blindness, New York, New York, USA, and also the Department of Defense grant (DOD-Grant# W81XWH-13-1-0048), an unrestricted grant to the University of Miami.

Disclosure

The authors report no conflicts of interest in this work.

References

1. Lean JS, Stern WH, Irvine AR, Azen SP. Classification of proliferative vitreoretinopathy used in the silicone study. The Silicone Study Group. *Ophthalmology*. 1989;96(6):765–771.
2. Wallyn RH, Hilton GF. Subretinal fibrosis in retinal detachment. *Arch Ophthalmol*. 1979;97(11):2128–2129.
3. Lewis H, Aaberg TM, Abrams GW, McDonald HR, Williams GA, Mieler WF. Subretinal membranes in proliferative vitreoretinopathy. *Ophthalmology*. 1989;96(9):1403–1414.
4. Miura M, Ideta H. Factors related to subretinal proliferation in patients with primary rhegmatogenous retinal detachment. *Retina*. 2000;20(5):465–468.
5. Tabandeh H, Callejo SA, Rosa RH Jr, Flynn HW Jr. Subretinal “napkin-ring” membrane in proliferative vitreoretinopathy. *Arch Ophthalmol*. 2000;118(9):1287–1289.
6. Machemer R, Laqua H. Pigment epithelium proliferation in retinal detachment (massive periretinal proliferation). *Am J Ophthalmol*. 1975;80(1):1–23.
7. Machemer R, Aaberg TM, Freeman HM, Irvine AR, Lean JS, Michels RM. An updated classification of retinal detachment with proliferative vitreoretinopathy. *Am J Ophthalmol*. 1991;112(2):159–165.
8. Ghasemi Falavarjani K, Alemzadeh SA, Modarres M, et al. Scleral buckling surgery for rhegmatogenous retinal detachment with subretinal proliferation. *Eye (Lond)*. 2015;29(4):509–514.
9. Yao Y, Jiang L, Wang ZJ, Zhang MN. Scleral buckling procedures for longstanding or chronic rhegmatogenous retinal detachment with subretinal proliferation. *Ophthalmology*. 2006;113(5):821–825.

Clinical Ophthalmology

Publish your work in this journal

Clinical Ophthalmology is an international, peer-reviewed journal covering all subspecialties within ophthalmology. Key topics include: Optometry; Visual science; Pharmacology and drug therapy in eye diseases; Basic Sciences; Primary and Secondary eye care; Patient Safety and Quality of Care Improvements. This journal is indexed on

Submit your manuscript here: <http://www.dovepress.com/clinical-ophthalmology-journal>

Dovepress

PubMed Central and CAS, and is the official journal of The Society of Clinical Ophthalmology (SCO). The manuscript management system is completely online and includes a very quick and fair peer-review system, which is all easy to use. Visit <http://www.dovepress.com/testimonials.php> to read real quotes from published authors.