

Detection of lung adenocarcinoma with *ROS1* rearrangement by IHC, FISH, and RT-PCR and analysis of its clinicopathologic features

Bing Cao^{1-3,*}Ping Wei^{1-3,*}Zebing Liu⁴Rui Bi¹⁻³Yongming Lu¹⁻³Ling Zhang¹⁻³Jing Zhang¹⁻³Yusi Yang¹⁻³Chen Shen¹⁻³Xiang Du¹⁻³Xiaoyan Zhou¹⁻³

¹Department of Pathology, Fudan University Shanghai Cancer Center, Shanghai, People's Republic of China; ²Department of Oncology, Shanghai Medical College, ³Institute of Pathology, Fudan University, Shanghai, People's Republic of China; ⁴Department of Pathology, Renji Hospital, School of Medicine, Shanghai Jiaotong University, Shanghai, People's Republic of China

*These authors contributed equally to this work

Objective: To detect *ROS1* rearrangement using three different assays, including immunohistochemistry (IHC), fluorescence in situ hybridization (FISH), and reverse transcription polymerase chain reaction (RT-PCR), and to analyze the clinicopathologic features of *ROS1* rearrangement in patients with lung adenocarcinoma.

Methods: One hundred eighty-three consecutive patients with lung adenocarcinoma with operation and follow-up data were analyzed for *ROS1* rearrangement by IHC, FISH, and RT-PCR. PCR products of the RT-PCR-positive samples were sequenced for confirmation of the specific fusion partners.

Results: Three of the 183 (1.64%) cases were identified to be positive for *ROS1* rearrangement through all three methods. The fusion patterns were *CD74 e6-ROS1 e32*, *CD74 e6-ROS1 e34*, and *TPM3 e8-ROS1 e35*, respectively. FISH-positive cases showed two types of signals, single 3' signals (green) and split red and green signals. Using FISH as a standard method, the sensitivity and specificity of *ROS1* IHC with 1+ staining or more were 100% and 96.67%, respectively. The sensitivity and specificity of RT-PCR were both 100%. Univariate analysis identified female sex ($P=0.044$), Stage I disease ($P<0.001$), and *ROS1*-negative status ($P=0.022$) to be significantly associated with longer overall survival.

Conclusion: IHC, FISH, and RT-PCR are all effective methods for the detection of *ROS1* rearrangement. IHC would be a useful screening method in routine pathologic laboratories. RT-PCR can detect exact fusion patterns. *ROS1* rearrangement may be a worse prognostic factor. The exact correlation of *ROS1* rearrangement with prognosis and whether different fusion types are correlated with different responses to targeted therapy need to be further investigated.

Keywords: *ROS1*, lung adenocarcinoma, rearrangement, IHC, FISH, RT-PCR

Introduction

Lung adenocarcinoma is the most common histological subtype of lung cancer, which is the leading cause of cancer-related deaths worldwide.^{1,2} There is increasing evidence that lung adenocarcinoma could be divided into different molecular subgroups based on the identification of oncogenic drivers, such as *EGFR*, *ALK*, *ROS1*, *RET*, and *MET*, with unique clinicopathologic characteristics and the potential for targeted therapies.³

ROS1 is a receptor tyrosine kinase that encodes a transmembrane protein with evolutionary relationships to *ALK*.⁴ *ROS1* fusion was originally identified in the human glioblastoma cell line U118MG in 1987.⁵ Recently, *ROS1* fusions have been discovered in several other tumors, including cholangiocarcinoma,⁶ non-small-cell lung cancer (NSCLC),⁷⁻¹² ovarian cancer,¹³ gastric carcinoma,¹⁴ and colorectal cancer.¹⁵ *ROS1* fusion in NSCLC was initially identified by Rikova et al⁷ in 2007 using a phosphoproteomic screen, and *ROS1* fusion was shown to participate in the formation of lung

Correspondence: Xiaoyan Zhou
Department of Pathology, Fudan University Shanghai Cancer Center,
270 Dongan Road, Shanghai 200032,
People's Republic of China
Tel +86 21 6417 5590 ext 8330
Fax +86 21 6417 0067
Email xyzhou100@163.com

adenocarcinoma. Bergeth et al⁸ found that the features most commonly associated with *ROS1*-fusion NSCLC were young age, never-smoking history, adenocarcinoma, and higher tumor grade. Further studies confirmed adenocarcinoma as the predominant histological type in *ROS1*-fusion NSCLC.^{9,10} In addition, *ROS1* fusion generally does not overlap with other known oncogenic drivers, such as *EGFR* mutation and *ALK* rearrangement.^{7,8,10}

Preclinical and clinical data have shown that *ROS1* fusion cases with NSCLC are sensitive to the *ALK* inhibitor crizotinib.⁸ Crizotinib is a multitargeted kinase inhibitor, and it has been approved by the US Food and Drug Administration for the treatment of patients with *ALK* rearrangement-positive NSCLC. Recently, updated efficacy and safety data for an ongoing Phase I crizotinib study (NCT00585195) indicated that crizotinib was an effective therapy for advanced *ROS1*-fusion NSCLC.¹⁶ And in the National Comprehensive Cancer Network guidelines for NSCLC, crizotinib is listed as an available targeted agent for *ROS1* rearrangements.

In general, *ROS1* fusion occurs infrequently in lung adenocarcinoma. However, given the morbidity of lung cancer, *ROS1*-fusion-positive patients account for a significant number. Therefore, detection of the molecular alteration rapidly as well as accurately and understanding the tumor's clinicopathologic features are very important issues in the current clinical setting for the precise therapy of lung adenocarcinoma. In this study, we detected 183 patients with lung adenocarcinoma at our institute to identify *ROS1* fusion-positive cases from DNA, RNA, and protein levels by fluorescence in situ hybridization (FISH), reverse transcription polymerase chain reaction (RT-PCR), and immunohistochemistry (IHC), respectively, assessed their values in the clinical setting, and analyzed the clinicopathologic features.

Materials and methods

Patients and tumor samples

This project was conducted using data and formalin-fixed paraffin-embedded (FFPE) tissue samples from Fudan University Shanghai Cancer Centre between 2007 and 2011. Patients who underwent operations and had pathologically confirmed lung adenocarcinoma and follow-up data were included. Patients treated with preoperative therapy were excluded. All clinical information was gathered by review of medical records, including age at diagnosis, sex, pathological tumor-node-metastasis (TNM) stage, and smoking history. Patients having a lifetime smoking dose of <100 cigarettes were defined as never smokers. Pathological

diagnosis and histologic subtypes of lung adenocarcinoma were made according to the 2015 World Health Organization classification.¹⁷ The TNM stage was classified according to the 2009 International Association for the Study of Lung Cancer staging.¹⁸ This study was approved by the Fudan University Shanghai Cancer Centre Institutional Review Board, and conducted in accordance with the Declaration of Helsinki. Written informed consent was obtained from the patients.

IHC and FISH on tissue array

Tissue microarrays (TMAs) containing 183 cases were built using 0.6 mm cores. Each tumor was sampled from two different representative sites. TMA sections were baked and deparaffinized, followed by antigen retrieval with the use of sodium citrate (pH =6.0). Sections were then subjected to incubation with *ROS1* (D4D6) rabbit monoclonal antibody (1:200; Cell Signaling Technology, Danvers, MA, USA) overnight at 4°C. Detection was conducted with EnVision+ (Dako Denmark A/S, Glostrup, Denmark). The interpretation of IHC results was conducted as described previously:¹⁹ 0, no staining or nuclear expression only; 1+, faint cytoplasmic staining not exceeding background in any cells; 2+, cytoplasmic staining exceeding background in 0%–50% of tumor cells; and 3+, cytoplasmic staining exceeding background in >50% of tumor cells. FISH assays were carried out utilizing a 6q22 *ROS1*(Tel) Spectrum Orange Probe for research use only (Abbott Molecular Inc, Des Plaines, IL, USA) on 4 µm thick FFPE slides. Red probes are hybridized to the 5' region of *ROS1*, and green probes to the 3' region containing the tyrosine kinase domain. It was considered to be split when red and green signals of the *ROS1* break-apart probe were physically separated by ≥1 signal diameter. Hybridized slides were stained with 4',6-diamino-2-phenylindole and examined with a BX51 fluorescence microscope (Olympus, Tokyo, Japan). Samples were defined to be positive if >15% of tumor cells presented split signals or single 3' signals.⁹

RNA extraction, RT-PCR, and sequencing

Extraction of total RNA from FFPE tissue sections was accomplished using the RecoverAll™ Total Nucleic Acid Isolation Kit for FFPE (Thermo Fisher Scientific, Waltham, MA, USA) following the appropriate protocols. RNA was then reverse transcribed into cDNA, using the *ROS1* fusion gene detection kit (AmoyDx, Fujian, People's Republic of China). The reverse transcription conditions were as follows: 42°C, 60 minutes; 95°C, 5 minutes. Then, PCR was conducted to screen for *ROS1* gene fusions on an ABI 7500 system (Applied Biosystems, Foster City, CA, USA) with the

Table 1 The types of *ROS1* gene fusion involved in this study

Fusion number	Fusion partners for <i>ROS1</i> , exon	<i>ROS1</i> exon
1	<i>SLC34A2</i> , e4	32
2	<i>SLC34A2</i> , e14del	
3	<i>CD74</i> , e6	
4	<i>SDC4</i> , e2	34
5	<i>SDC4</i> , e4	
6	<i>SLC34A2</i> , e4	
7	<i>SLC34A2</i> , e14del	35
8	<i>CD74</i> , e6	
9	<i>SDC4</i> , e4	
10	<i>EZR</i> , e10	36
11	<i>TPM3</i> , e8	
12	<i>LRIG3</i> , e16	
13	<i>GOPC</i> , e8	36
14	<i>GOPC</i> , e4	

ROS1 fusion gene detection kit (AmoyDx). The *ROS1* fusion types involved in our study are listed in Table 1. The PCR conditions were as follows: 95°C for 5 minutes, 1 cycle; 95°C for 25 seconds, 64°C for 20 seconds, 72°C for 20 seconds, 15 cycles; and 93°C for 25 seconds, 60°C for 35 seconds, 72°C for 20 seconds, 31 cycles. Finally, PCR products of the RT-PCR-positive samples were directly sequenced for verification and the specific fusion partners.

Statistical analysis

Categorical variables were compared using the χ^2 test and Fisher's exact test when appropriate. Relapse-free survival (RFS) was measured from the time of resection to the time of the first disease progression or relapse or death resulting from any cause. Overall survival (OS) was calculated from the time of resection to the time of death from any cause or the time of the last follow-up. Estimates of RFS and OS were made by the Kaplan–Meier method, and differences between curves were analyzed using the log-rank test. Statistical analysis was conducted using the SPSS 16.0 software package (SPSS, Chicago, IL, USA).

Results

A total of 183 consecutive patients with primary lung adenocarcinoma with surgical operation and follow-up data were enrolled. All patients were of Chinese origin. These patients were followed up from the date of resection to the time of death or the time of the last follow-up (December 2013). The median follow-up time was 40 months. A summary of the main clinical features in all patients is listed in Table 2. The median age at diagnosis was 58 years. Of these, 92 patients were male and 91 were female. One hundred and six patients

Table 2 Clinical characteristics of patients with lung adenocarcinoma

Characteristic	All (n=183)	<i>ROS1</i> fusion	
		Positive (n=3)	Negative (n=180)
Age (years)			
Median (range)	58 (33–75)	49 (45–55)	58 (33–75)
<60	110 (60.11%)	3 (100%)	107 (59.44%)
≥60	73 (39.89%)	0 (0%)	73 (40.56%)
Sex			
Male	92 (50.27%)	2 (66.67%)	90 (50%)
Female	91 (49.73%)	1 (33.33%)	90 (50%)
Smoking history			
Never	106 (57.92%)	2 (66.67%)	104 (57.78%)
Ever	77 (42.08%)	1 (33.33%)	76 (42.22%)
Stage			
I	85 (46.45%)	0 (0%)	85 (47.22%)
II	33 (18.03%)	0 (0%)	33 (18.33%)
III	65 (35.52%)	3 (100%)	62 (34.44%)
IV	0 (0%)	0 (0%)	0 (0%)

were never smokers. The number of patients with Stages I–IV disease were 85 (46.45%), 33 (18.03%), 65 (35.52%), and 0 (0%), respectively. Eleven patients with Stage IB disease having high-risk factors and all patients with Stages II and III disease were treated with adjuvant chemotherapy after operation. Sixty-one relapsed/metastatic patients received chemotherapy and/or radiation therapy according to patients' conditions and guidelines. Twenty-five of the 61 patients with *EGFR* mutations received gefitinib or erlotinib off protocol. Other patients including 14 *EGFR* mutation-negative patients and 22 patients with unknown *EGFR* status were not treated with targeted therapy. None of the patients, including the three *ROS1*-positive cases, received crizotinib.

Comparison of *ROS1* IHC, FISH, and RT-PCR

Nine of 183 cases showed some degree of *ROS1* protein expression by IHC analysis, and 174 cases showed no *ROS1* expression. Four cases showed 3+, three cases showed 2+, and two cases showed 1+ (Figure 1). Among the 183 cases, three cases were both FISH- and RT-PCR-positive for *ROS1* rearrangement, and the other 180 cases were both FISH- and RT-PCR-negative (Table 3). Of the three FISH- and RT-PCR-positive cases, two exhibited 3+ IHC staining, and one exhibited 2+ staining. Using FISH as a standard method for *ROS1* rearrangement, the sensitivity and specificity of RT-PCR were 100% and 100%, respectively; of IHC with 1+ staining or more, these values were 100% and 96.67%, respectively. If IHC with 2+ and 3+ staining was considered positive, the sensitivity and specificity of *ROS1* IHC were

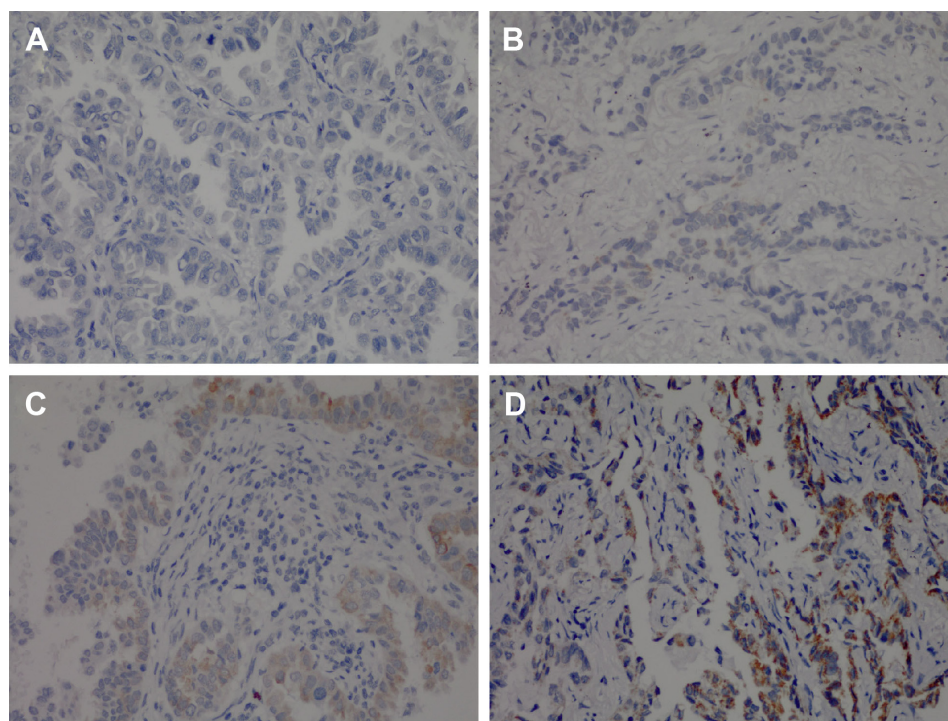

Figure 1 Detection of *ROS1* fusion in lung adenocarcinoma patients by IHC.

Notes: (A) Score 0 showing no staining. (B) Score 1+ showing faint cytoplasmic staining. (C) Score 2+ showing <50% of tumor cells with moderate staining. (D) Score 3+ showing >50% of tumor cells with strong staining.

Abbreviation: IHC, immunohistochemistry.

100% and 97.78%, respectively. Finally, we identified these three cases to be positive for *ROS1* rearrangement for further analysis.

ROS1 gene fusions

Three out of 183 (1.64%) patients were positive for *ROS1* fusions, as observed through IHC, FISH, and RT-PCR. For FISH-positive cases, one case showed single 3' signals (green) and two cases showed split red and green signals. For RT-PCR-positive cases, three different fusion patterns

were identified: *CD74* e6-*ROS1* e32, *CD74* e6-*ROS1* e34, and *TPM3* e8-*ROS1* e35, respectively (Figure 2).

Analysis of clinicopathologic features

The clinical features and fusion types of all three *ROS1*-positive patients are listed in Table 4. All three *ROS1*-positive patients were younger than 60 years, had *EGFR* wild type, and had Stage III disease. The pathological type was papillary predominant, solid partial; acinar predominant, solid partial; and invasive mucinous adenocarcinoma, respectively. Two of the three showed relapse or had died within 18 months.

Survival analyses were carried out in 183 patients. Forty-six (25.14%) death events occurred during the follow-up period, including 44 (24.44%) in *ROS1*-negative patients and two (66.67%) in *ROS1*-positive patients. The median OS for *ROS1*-negative and *ROS1*-positive patients were 40 and 18 months, respectively. *ROS1*-negative patients had a significantly longer OS than *ROS1*-positive patients, with a *P*-value of 0.022. Univariate analysis (Table 5) identified female sex (*P*=0.044), Stage I disease (*P*<0.001), and *ROS1*-negative status (*P*=0.022) to be significantly associated with longer OS. For RFS, univariate analysis identified female sex (*P*=0.004), Stage I disease (*P*<0.001), and never smoking history (*P*=0.016) to be significantly associated with longer

Table 3 Comparison of IHC, FISH, and RT-PCR detection for *ROS1* rearrangement

Case number	IHC	FISH	RT-PCR
1	3+	Positive	Positive
2	3+	Positive	Positive
3	3+	Negative	Negative
4	3+	Negative	Negative
5	2+	Positive	Positive
6	2+	Negative	Negative
7	2+	Negative	Negative
8	1+	Negative	Negative
9	1+	Negative	Negative
10–183	0	Negative	Negative

Abbreviations: IHC, immunohistochemistry; FISH, fluorescence in situ hybridization; RT-PCR, reverse transcription polymerase chain reaction.

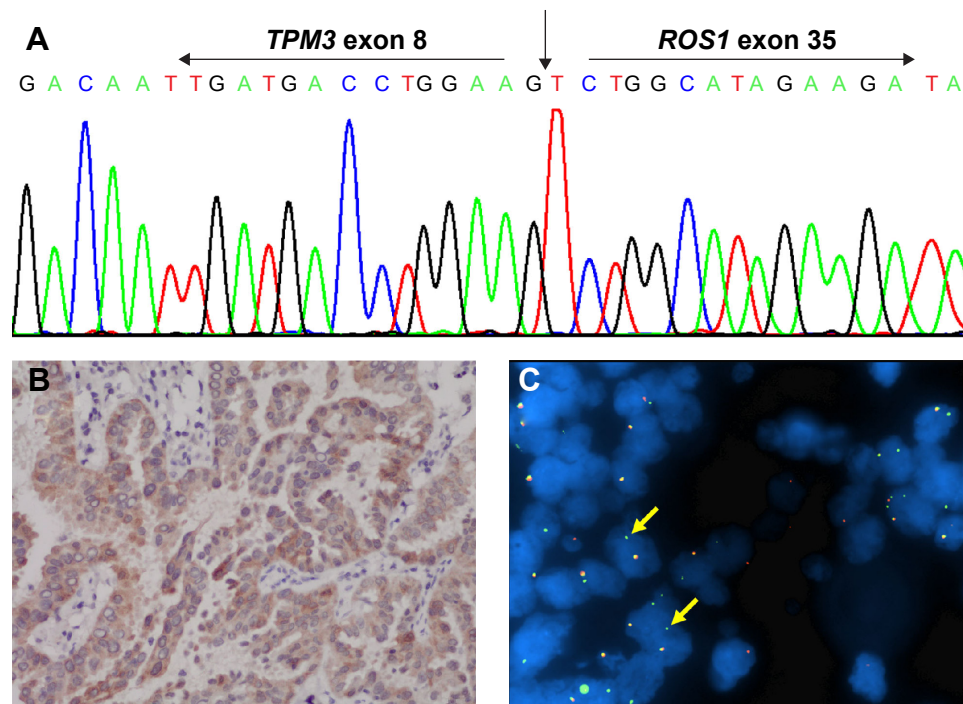

Figure 2 Representative images of *ROS1* sequencing, IHC and FISH results (patient number 3).

Notes: (A) Sequencing of the product from RT-PCR harboring *TPM3* e8-*ROS1* e35 rearrangement. (B) IHC reveals cytoplasmic *ROS1* staining ($\times 400$). (C) Break-apart FISH analysis shows single green signal pattern (yellow arrows). Red probes are hybridized to the 5' region of *ROS1* and green probes to the 3' region.

Abbreviations: IHC, immunohistochemistry; FISH, fluorescence in situ hybridization; RT-PCR, reverse transcription polymerase chain reaction.

RFS. Multivariate analysis identified low-stage disease ($P < 0.001$) as being the independent prognostic factor for better OS and RFS.

Discussion

ROS1 rearrangements have been identified as oncogenes in several tumors, including glioblastoma, cholangiocarcinoma, NSCLC, ovarian cancer, gastric carcinoma, and colorectal cancer,^{5,6,8,13–15} suggesting that *ROS1* is likely to be an effective molecular target in these patients. Targeting *ROS1* inhibitors have been used clinically for advanced lung adenocarcinoma, and so the detection of *ROS1* rearrangements with appropriate methods to select sensitive patients is suggested. Similar to the detection of *ALK* rearrangements, three methods, including FISH, IHC, and RT-PCR, were applied to detect *ROS1* rearrangement. Each method has its own advantages and disadvantages. To date, the comparison of these three methods in the detection of *ROS1* rearrangement is rare.²⁰ In this study, we assessed the values of three methods in the clinical setting and analyzed the clinicopathologic features of *ROS1*-positive patients with lung adenocarcinoma.

In this study, *ROS1* rearrangements were identified in three lung adenocarcinoma patients using IHC, FISH, and RT-PCR, with a prevalence of 1.64%. Two of three patients

harbored the *CD74-ROS1* fusion partner, and the third exhibited *TPM3-ROS1*. These may represent the most common fusion types of *ROS1* rearrangement. *ROS1*-negative patients had a significantly longer OS than *ROS1*-positive patients (40 vs 18 months, $P = 0.022$), and this was consistent with the results of a study by Cai et al.¹² However, there were only three *ROS1*-positive cases, more patients with *ROS1*-positive need to be collected to confirm the conclusion in the future.

The break-apart FISH assay is the only assay clinically approved by the FDA to detect *ALK*-rearranged NSCLC. However, there are advantages and disadvantages to the break-apart FISH assay. FISH could be performed even if the concrete fusion partner is not known, and it has the potential to discover all fusions for *ROS1* in NSCLC and other solid tumors. In terms of the interpretation of the results, FISH is more objective than IHC. On the other hand, the FISH assay requires special equipment and a high level of professional knowledge and is more expensive than other assays. These drawbacks limit the application of FISH in all clinical institutions. The RT-PCR assay is easy to perform, highly sensitive, and relatively inexpensive. In addition, RT-PCR can identify concrete fusion partners, which can be confirmed by subsequent sequencing. Therefore, it is an important assay for the detection of *ROS1* rearrangement.

Table 4 Clinical details of patients with ROS1 fusion-positive lung adenocarcinoma (n=3)

Patient number	Age (years)	Sex	Smoking	Stage	Pathological type	Fusion patterns	Metastasis/relapse	Survival status	EGFR	RFS (months)	OS (months)
1	49	Female	Never	III	Papillary predominant, solid partial	CD74 e6-ROS1 e32	Yes	Dead	Wild type	15	18
2	55	Male	Ever	III	Acinar predominant, solid partial	CD74 e6-ROS1 e34	Yes	Dead	Wild type	13	17
3	45	Male	Never	III	Invasive mucinous adenocarcinoma	TPM3 e8-ROS1 e35	No	Alive	Wild type	30+	30+

Abbreviations: RFS, relapse-free survival; OS, overall survival.

Table 5 Univariate analyses of prognostic factors in patients with lung adenocarcinoma

Variables	Univariate P-value	
	RFS	OS
Age <60 vs ≥60 years	0.378	0.555
Female vs male	0.004	0.044
Stage I vs II–IV	<0.001	<0.001
Never smokers vs smokers	0.016	0.169
ROS1 negative vs positive	0.315	0.022

Note: Bold entries indicate that the P-value is <0.05.
Abbreviations: RFS, relapse-free survival; OS, overall survival.

The drawbacks of RT-PCR are that RNA extraction from FFPE and larger amounts of tissues are required, and false-positives may occur due to its sensitivity. In addition, RT-PCR cannot discover new fusion partners other than known and designed partners.

Compared with FISH and RT-PCR, the IHC assay is simple, inexpensive, and conducted in all pathology laboratories. Sholl et al¹⁹ analyzed 53 lung adenocarcinoma cases to compare IHC using ROS1 (D4D6) antibody with ROS1 break-apart FISH. They found that ROS1 IHC was 100% sensitive and 92% specific for ROS1 rearrangements by FISH. Rogers et al²¹ found that the ROS1 IHC antibody (D4D6) had 33.3% sensitivity and 99.7% specificity, when analyzed by FISH in 304 lung cancer samples. In this study, we detected 183 lung adenocarcinoma patients by IHC with anti-ROS1 (D4D6) antibody, FISH with break-apart ROS1 probe, and RT-PCR with known common partner primers. The sensitivity and specificity of ROS1 IHC were 100% and 97.78%, respectively, according to FISH. These results showed that IHC using the ROS1 (D4D6) antibody was highly sensitive and specific for the detection of ROS1 rearrangements in NSCLC, and IHC was a fast screening test for low incidence but clinically significant genetic translocations in tumors. In our study, six cases with IHC positivity were negative for FISH and RT-PCR. The reason might be that a mechanism other than ROS1 rearrangement leads to ROS1 protein expression. Lee et al²² found that promoter hypomethylation was able to activate ROS1 in NSCLC, suggesting epigenetic changes were relevant to ROS1 expression. ROS1 copy number gain may be another mechanism of ROS1 expression. Lee et al²² identified one-lung adenocarcinoma case with ROS1 copy number gain and strong ROS1 expression in primary and corresponding metastatic tumors. However, Jin et al²³ reported that there was no statistically significant correlation between ROS1 copy number gain and protein overexpression in NSCLC. Further researches are needed to elucidate other mechanisms for ROS1 expression.

In addition to FISH, RT-PCR, and IHC, with the development of next-generation sequencing (NGS) technology, NGS has been introduced to detect multiple alterations in lung cancer genes simultaneously.^{24–26} Drilon et al²⁵ retested 31 patients with lung adenocarcinoma with a broad, hybrid capture-based NGS assay. These patients were previously assessed “negative” for alterations in eleven genes (including *ROS1*) via multiple non-NGS methods. Among the genomic alterations uncovered by NGS, *CD74-ROS1* was identified in one patient. Peled et al²⁷ described an NSCLC patient who was detected negative for *ALK* rearrangement by FISH but had a complex *ALK* rearrangement by NGS analysis. The patient responded to crizotinib. Therefore, NGS is a sensitive and high-throughput method to detect genes alterations including *ROS1* rearrangement compared to FISH and is being increasingly used in clinical molecular testing in lung cancer.

Bergethon et al⁸ examined *ROS1* rearrangement in a multicenter cohort of 1,073 NSCLC patients with a prevalence of 1.7% and defined this molecular subset of NSCLC in patients of younger age, those with never-smoking history, adenocarcinoma, and higher grade cancer. Yoshida et al²⁸ identified 15 *ROS1*-positive patients from 799 NSCLC cases, with a prevalence of 1.9%. The *ROS1*-positive patients were often younger nonsmoking female individuals with adenocarcinomas. Zhu et al²⁹ performed a meta-analysis to analyze the clinicopathologic characteristics of NSCLC patients harboring *ROS1* rearrangements. Pooled results showed that significantly higher rate of *ROS1* rearrangement was detected in female patients, nonsmoking patients, adenocarcinoma, and patients with Stages III–IV disease. We identified three patients with *ROS1* rearrangement from 183 Chinese lung adenocarcinoma patients with operation and follow-up data, with a prevalence of 1.64%. The ages of the three patients were 49, 55, and 45 years, respectively, and they tended to be younger. Only one patient had ever smoked. Three patients presented with Stage III disease. The clinical features of *ROS1*-positive patients in our study were consistent with the studies by Bergethon et al,⁸ Yoshida et al,²⁸ and Zhu et al.²⁹ Davies et al⁹ found that five out of 428 (1.2%) Caucasian patients with NSCLC were positive for *ROS1* rearrangement in Italy. These suggest no significant ethnic difference in the prevalence of *ROS1* rearrangement.

The tyrosine kinase domain of *ROS1* has a similar homology to *ALK*, and crizotinib, which has been approved for the treatment of *ALK*-positive NSCLC, has been explored as a therapeutic agent. In addition to crizotinib, the use of several potent *ROS1* inhibitors for therapy has been studied.

Awad et al³⁰ reported that a patient with *CD74-ROS1* fusion acquired resistance to crizotinib due to mutation of G2032R in the *ROS1*-kinase domain. Foretinib (GSK1363089), a multikinase inhibitor effective for MEF/VEGFR2, is a potent *ROS1* inhibitor in vitro and in vivo and remains sensitive to crizotinib-resistant *ROS1* kinase domain mutations.³¹ AP26113, an oral *ALK*/*EGFR* inhibitor, can inhibit the activity of *ROS1* fusion in vitro, and an ongoing Phase I/II trial (NCT01449461) plans to recruit *ROS1*-positive NSCLC patients.³² PF-06463922, an *ALK*/*ROS1* inhibitor, showed efficacy in crizotinib-resistant tumors in mouse models and is in Phase I/II trial (NCT01970865). A Phase I/II trial (NCT01712217) combining the HSP90 inhibitor AT13387 with crizotinib is recruiting *ALK*- and *ROS1*-positive NSCLC patients who progressed while on crizotinib.

In conclusion, IHC, FISH, and RT-PCR are all effective methods for the detection of *ROS1* rearrangement, with different advantages and disadvantages. *CD74 e6-ROS1 e32*, *CD74 e6-ROS1 e34*, and *TPM3 e8-ROS1 e35* may be common *ROS1* fusion types. IHC would be a useful routine screening method in pathology laboratories. The fact that 1.64% of cases of lung adenocarcinoma harbored the *ROS1* fusion in Chinese patients suggests no regional prevalence of *ROS1* rearrangements. Patients with *ROS1* rearrangements were younger and had higher stage disease and shorter RFS and OS. Whether *ROS1* positivity is an independent prognostic factor and whether different rearrangement types correlated with different responses to targeted therapy need to be further investigated.

Acknowledgments

This study was funded by Shanghai Key Basic Research Project (10DJ1400500) and National Natural Science Foundation of China (number 81470353).

Disclosure

The authors report no conflicts of interest in this work.

References

1. Siegel R, Naishadham D, Jemal A. Cancer statistics, 2013. *CA Cancer J Clin*. 2013;63(1):11–30.
2. Guo P, Huang ZL, Yu P, Li K. Trends in cancer mortality in China: an update. *Ann Oncol*. 2012;23(10):2755–2762.
3. Berge EM, Doebele RC. Targeted therapies in non-small cell lung cancer: emerging oncogene targets following the success of epidermal growth factor receptor. *Semin Oncol*. 2014;41(1):110–125.
4. Robinson DR, Wu YM, Lin SF. The protein tyrosine kinase family of the human genome. *Oncogene*. 2000;19(49):5548–5557.
5. Birchmeier C, Sharma S, Wigler M. Expression and rearrangement of the *ROS1* gene in human glioblastoma cells. *Proc Natl Acad Sci U S A*. 1987;84(24):9270–9274.

6. Gu TL, Deng X, Huang F, et al. Survey of tyrosine kinase signaling reveals ROS kinase fusions in human cholangiocarcinoma. *PLoS One*. 2011;6(1):e15640.
7. Rikova K, Guo A, Zeng Q, et al. Global survey of phosphotyrosine signaling identifies oncogenic kinases in lung cancer. *Cell*. 2007;131(6):1190–1203.
8. Bergeth K, Shaw AT, Ou SH, et al. ROS1 rearrangements define a unique molecular class of lung cancers. *J Clin Oncol*. 2012;30(8):863–870.
9. Davies KD, Le AT, Theodoro MF, et al. Identifying and targeting ROS1 gene fusions in non-small cell lung cancer. *Clin Cancer Res*. 2012;18(17):4570–4579.
10. Rinkunas VM, Crosby KE, Li D, et al. Analysis of receptor tyrosine kinase ROS1-positive tumors in non-small cell lung cancer: identification of a FIG-ROS1 fusion. *Clin Cancer Res*. 2012;18(16):4449–4457.
11. Takeuchi K, Soda M, Togashi Y, et al. RET, ROS1 and ALK fusions in lung cancer. *Nat Med*. 2012;18(3):378–381.
12. Cai W, Li X, Su C, et al. ROS1 fusions in Chinese patients with non-small-cell lung cancer. *Ann Oncol*. 2013;24(7):1822–1827.
13. Birch AH, Arcand SL, Oros KK, et al. Chromosome 3 anomalies investigated by genome wide SNP analysis of benign, low malignant potential and low grade ovarian serous tumours. *PLoS One*. 2011;6(12):e28250.
14. Lee J, Lee SE, Kang SY, et al. Identification of ROS1 rearrangement in gastric adenocarcinoma. *Cancer*. 2013;119(9):1627–1635.
15. Aisner DL, Nguyen TT, Paskulin DD, et al. ROS1 and ALK fusions in colorectal cancer, with evidence of intratumoral heterogeneity for molecular drivers. *Mol Cancer Res*. 2014;12(1):111–118.
16. Ou SH, Bang YJ, Camidge DR, et al. Efficacy and safety of crizotinib in patients with advanced ROS1-rearranged non-small cell lung cancer (NSCLC) [abstract]. *J Clin Oncol*. 2013;31(15 Suppl).
17. Travis WD, Brambilla E, Nicholson AG, et al. The 2015 World Health Organization classification of lung tumors: impact of genetic, clinical and radiologic advances since the 2004 classification. *J Thorac Oncol*. 2015;10(9):1243–1260.
18. Giroux DJ, Rami-Porta R, Chansky K, et al. The IASLC lung cancer staging project: data elements for the prospective project. *J Thorac Oncol*. 2009;4(6):679–683.
19. Sholl LM, Sun H, Butaney M, et al. ROS1 immunohistochemistry for detection of ROS1-rearranged lung adenocarcinomas. *Am J Surg Pathol*. 2013;37(9):1441–1449.
20. Shan L, Lian F, Guo L, et al. Detection of ROS1 gene rearrangement in lung adenocarcinoma: comparison of IHC, FISH and real-time RT-PCR. *PLoS One*. 2015;10(3):e0120422.
21. Rogers TM, Russell PA, Wright G, et al. Comparison of methods in the detection of ALK and ROS1 rearrangements in lung cancer. *J Thorac Oncol*. 2015;10(4):611–618.
22. Lee HJ, Seol HS, Kim JY, et al. ROS1 receptor tyrosine kinase, a druggable target, is frequently overexpressed in non-small cell lung carcinomas via genetic and epigenetic mechanisms. *Ann Surg Oncol*. 2013;20(1):200–208.
23. Jin Y, Sun PL, Kim H, et al. ROS1 gene rearrangement and copy number gain in non-small cell lung cancer. *Virchows Arch*. 2015;466(1):45–52.
24. Takeda M, Sakai K, Terashima M, et al. Clinical application of amplicon-based next-generation sequencing to therapeutic decision making in lung cancer. *Ann Oncol*. Epub September 29, 2015.
25. Drilon A, Wang L, Arcila ME, et al. Broad, hybrid capture-based next-generation sequencing identifies actionable genomic alterations in lung adenocarcinomas otherwise negative for such alterations by other genomic testing approaches. *Clin Cancer Res*. 2015;21(16):3631–3639.
26. Scheffler M, Schultheis A, Teixido C, et al. ROS1 rearrangements in lung adenocarcinoma: prognostic impact, therapeutic options and genetic variability. *Oncotarget*. 2015;6(12):10577–10585.
27. Peled N, Palmer G, Hirsch FR, et al. Next-generation sequencing identifies and immunohistochemistry confirms a novel crizotinib-sensitive ALK rearrangement in a patient with metastatic non-small-cell lung cancer. *J Thorac Oncol*. 2012;7(9):e14–e16.
28. Yoshida A, Kohno T, Tsuta K, et al. ROS1-rearranged lung cancer: a clinicopathologic and molecular study of 15 surgical cases. *Am J Surg Pathol*. 2013;37(4):554–562.
29. Zhu Q, Zhan P, Zhang X, Lv T, Song Y. Clinicopathologic characteristics of patients with ROS1 fusion gene in non-small cell lung cancer: a meta-analysis. *Transl Lung Cancer Res*. 2015;4(3):300–309.
30. Awad MM, Katayama R, McTigue M, et al. Acquired resistance to crizotinib from a mutation in CD74-ROS1. *N Engl J Med*. 2013;368(25):2395–2401.
31. Davare MA, Saborowski A, Eide CA, et al. Foretinib is a potent inhibitor of oncogenic ROS1 fusion proteins. *Proc Natl Acad Sci USA*. 2013;110(48):19519–19524.
32. Squillace RM, Anjum R, Miller D, et al. AP26113 possesses pan-inhibitory activity versus crizotinib-resistant ALK mutants and oncogenic ROS1 fusions [abstract]. *Cancer Res*. 2013;73(8 Suppl 1).

OncoTargets and Therapy

Publish your work in this journal

OncoTargets and Therapy is an international, peer-reviewed, open access journal focusing on the pathological basis of all cancers, potential targets for therapy and treatment protocols employed to improve the management of cancer patients. The journal also focuses on the impact of management programs and new therapeutic agents and protocols on

Submit your manuscript here: <http://www.dovepress.com/oncotargets-and-therapy-journal>

Dovepress

patient perspectives such as quality of life, adherence and satisfaction. The manuscript management system is completely online and includes a very quick and fair peer-review system, which is all easy to use. Visit <http://www.dovepress.com/testimonials.php> to read real quotes from published authors.