

# Association of an overlap syndrome of autoimmune hepatitis and primary biliary cirrhosis with cytomegalovirus infection

Megumi Toyoda-Akui<sup>1,4</sup>Hiroaki Yokomori<sup>1</sup>Fumihiko Kaneko<sup>1,4</sup>Yuki Shimizu<sup>1</sup>Hajime Takeuchi<sup>1</sup>Kumiko Tahara<sup>1</sup>Hide Yoshida<sup>1</sup>Hirobumi Kondo<sup>1</sup>Tadashi Motoori<sup>2</sup>Makoto Ohbu<sup>3</sup>Masaya Oda<sup>5</sup>Toshifumi Hibi<sup>6</sup><sup>1</sup>Department of Internal Medicine,<sup>2</sup>Division of Pathology, Kitasato Medical Center Hospital, Kitasato University, Saitama; <sup>3</sup>Department of Pathology, School of Allied Health Sciences, Kitasato University, Sagami-hara, Kanagawa; <sup>4</sup>Department of Internal Medicine, Saitama Social Insurance Hospital, Saitama;<sup>5</sup>Organized Center of Clinical Medicine, International University of Health and Welfare, Tokyo; <sup>6</sup>Division of Gastroenterology, Department of Internal Medicine, School of Medicine, Keio University, Tokyo, Japan

**Abstract:** A 63-year-old woman, who presented with severe jaundice and elevated serum conjugated bilirubin level, denied alcohol and drug use and showed no evidence of viral hepatitis. Based on clinical and laboratory features, she was diagnosed with autoimmune hepatitis with primary biliary cirrhosis. Hematological and immunochemical assays, radiographic imaging, clinical examination, and liver biopsy were conducted. Laboratory results were the following: negative for fluorescence antinuclear antibody, negative for antismooth muscle antibodies but positive for antinuclear antibody (enzyme-linked immunosorbent assay) and antimitochondrial M2 antibody, high titers of serum globulin, and positive for cytomegalovirus IgM. Liver biopsy showed submassive lobular necrosis, inflammation with broad areas of parenchymal collapse, and chronic nonsuppurative destructive cholangitis. The patient responded well to corticosteroid therapy. This case might illustrate an association between cytomegalovirus infection and the occurrence of autoimmune hepatitis.

**Keywords:** autoimmune hepatitis, fluorescence antinuclear antibody, enzyme linked immunosorbent assay, primary biliary cirrhosis, cytomegalovirus infection

## Introduction

Autoimmune hepatitis (AIH) is characterized by chronic necroinflammation, manifesting as severe lobular necrosis and inflammation with broad areas of parenchymal collapse with no known cause. Immune reactions against host antigens are found to be the major pathologic mechanism. In fact, AIH might be associated with a number of other autoimmune diseases,<sup>1</sup> but the exact mechanisms of onset remain unknown. In AIH, the immune system produces one or more types of autoantibodies. The most common are antinuclear antibodies (ANA), smooth muscle antibodies (SMA), and antibodies to liver and kidney microsomes (anti-LKM).<sup>1</sup> Evidence suggests that AIH is induced by antibody-dependent cell-mediated cytotoxicity, which involves both antibody-mediated and cellular immunity against specific liver antigens on hepatocyte membranes.<sup>2</sup> Several studies have documented the involvement of genetic factors including human leukocyte antigen (HLA) types DR3 and DR4.<sup>3</sup> Some reports have described AIH cases in which a virus such as hepatitis A,<sup>4</sup> hepatitis B,<sup>5</sup> or Epstein-Barr<sup>6</sup> was the causative agent.

Sera from patients with multiple autoimmune diseases have been found to have elevated cytomegalovirus (CMV) IgM titers, perhaps implying an as yet unidentified association between CMV and autoimmune diseases.<sup>7</sup>

We present a case of fluorescence ANA-negative AIH-associated primary biliary cirrhosis (PBC) that appears to have been triggered by reactivated CMV infection.

Correspondence: Hiroaki Yokomori  
Department of Internal Medicine,  
Kitasato University, Kitasato Institute  
Medical Center Hospital, 6-100 Arai,  
Kitamoto-shi, Saitama 364-8501, Japan  
Tel +81 48 593 1212  
Fax +81 48 593 1239  
Email yokomori@insti.kitasato-u.ac.jp

## Case report

In 2010, a 63-year-old Japanese woman was admitted to a local hospital, after which she was transferred to our hospital for investigation of liver dysfunction. One month prior, she had experienced fever. She had no history of medicine or drug use. The findings of physical examinations of admission to our hospital were the following: body temperature, 36.8°C; pulse rate, 69 beats/minute and regular; blood pressure, 122/77 mmHg; respiratory rate, 16/minute; no sign of anemia at the conjunctiva palpebra, but an icteric finding was made at the conjunctiva bulbi. She had no skin rash or erythema. No flapping tremor or palmar erythema was observed. Superficial lymph nodes were not palpable. The lungs were normal on auscultation. A chest radiograph and an electrocardiogram were normal. The results of urinalysis were normal, with the exception of a positive result for urobilinogen. The results of biochemical analysis of the blood were the following: total bilirubin, 6.6 mg/dL (normal range: 0.2–1.2); direct bilirubin, 4.4 mg/dL (normal range: 0.0–0.2); aspartate aminotransferase, 344 IU/L (normal range: 10–40); alanine aminotransferase, 238 IU/L (normal range: 5–45); alkaline phosphatase, 572 IU/L (normal range: 100–325);  $\gamma$ -guanosine triphosphate, 129 IU/L (normal value: <30); IgG, 2,498 mg/dL (normal range: 870–1,700); and IgM, 279 mg/dL (normal range: 46–260). CMV IgM antibody was high; IgG antibody was above the normal ranges at admission (Table 1).

Tests for hepatitis A IgM antibody, hepatitis B surface antigen, and anti-hepatitis C virus antibody were negative. ANA was negative by fluorescence assay ( $<\times 40$ ), but it was positive as measured using enzyme-linked immunosorbent assay (ELISA) (44.1 index; normal range <20), anti-mitochondria M2 antibody level was 18.4 (normal value: <7.0), anti-LKM antibody was negative, anti-SMA was  $<\times 20$ , and anti-dsDNA antibody ( $<7.0$  IU/mL; normal value: <20 IU/mL) was negative. The test result for HLA-DR4 was positive. The level of anti-ribonucleoproteins antibody was 20.3 (normal value: <17) (Table 1).

Abdominal ultrasonography and computed tomography were conducted to determine the cause of hepatic dysfunction. Ascites, but no abdominal mass, were detected (Figure 1). A needle liver biopsy was performed on the third hospital day. Histological examination showed severe lobular necrosis, inflammation with broad areas of parenchymal collapse, and both nondestructive and destructive cholangitis surrounded by many lymphocytes and plasma cells (Figure 2). Regarding results of electron microscopy, migrating lymphocytes were found more frequently in a medium-sized

**Table 1** Laboratory data

Erythrocyte sedimentation rate	2	/l hr
<b>Blood count</b>		
White blood cells	3.70	3.30–9.00 mL
Red blood cells	3.84	3.38–500 $\times 10^4$ /mL
Hemoglobin	11.4	11.5–15.0 g/dL
Hematocrit	34.2	34.8%–45.0%
Platelets	10.1	14–34 $\times 10^4$ / $\mu$ L
<b>Blood coagulation</b>		
Prothrombin time and international normalized ratio	1.93	0.85–1.15
Hepaplastin test	26	70%–130%
Antithrombin III	36	81–12
<b>Urinalysis</b>		
Gravity	1.021	1.006–1.0
pH	6	4.5–8.0
Glucose	(–)	(–) mg/dL
Protein	(–)	(–) mg/dL
Blood	(–)	(–)
Ketone	(–)	(–)
Bilirubin	(–)	(–)
Urobilinogen	(–)	(–)
<b>Blood chemistry</b>		
Total bilirubin	6.6	0.2–1.2 mg/dL
Direct bilirubin	4.4	0.0–0.2 mg/dL
Aspartate aminotransferase	344	10–40 IU/L
Alanine aminotransferase	238	5–45 IU/L
$\gamma$ -glutamyl transpeptidase	129	30 IU/dL
Alkaline phosphatase	572	100–325 IU/l
Cholinesterase	112	200–452 IU/l
Total protein	7.3	6.7–8.3 g/dL
Albumin	3.3	3.8–5.3 g/dL
Total cholesterol	133	120–219 mg/dL
Blood urea nitrogen	6.3	18.0–20.0
Creatinine	0.62	0.47–0.71 mg/dL
Fasting blood sugar	143	70–109 mg/dL
<b>Immunological and serological data</b>		
Hepatitis B surface antigen	(–)	
Hepatitis C surface antigen	(–)	
Hepatitis A antibody	(–)	<0.71
IgM Hbc antibody	(–)	<1.0
Hepatitis C virus RNA	<1.2	<1.2 logIU/mL
CMV-IgM	2.127 (+)	<0.8
CMV-IgG	10 (+)	<0.8
EBV-VCA IgM	<10	< $\times 10$
EBV-VCA IgG	1280	< $\times 10$
EBV-DNA PCR	(–)	
IgG	2496	870–1700 mg/dL
IgM	272	46–260 mg/dL
Fluorescent antinuclear antibody test	< $\times 40$	< $\times 40$
Antinuclear antibody (ELISA)	44.1 (+)	<20 index
Anti-smooth muscle antibody	< $\times 20$ (–)	< $\times 20$
Liver kidney microsomal type I antibody	<1.7 (–)	<5.0
Anti-mitochondria M2 antibody	18.4 (+)	<7.0

(Continued)

**Table 1** (Continued)

Thyroid stimulating hormone	1.254	0.436–3.8 µU/mL
Free thyroxine	1.14	1.0–1.7 ng/dL
Thyroglobulin	0.7 (+)	<0.3 U/mL
Rheumatoid factor	25 (+)	<20
Rheumatoid arthritis hemagglutinin <×40	20 (–)	<40
Cyclic citrullinated peptide	8 (–)	<4.5 U/mL
Lupus anticoagulant: dilute Russell viper venom time	1.1 (–)	<1.3
DNA	5 (–)	<6
Classical antineutrophil cytoplasmic antibody	<3.5 (–)	<3.5 U/mL
Protoplasmic-straining antineutrophil cytoplasmic antibodies	<1.3 (–)	<9.0 U/mL
Total complement activity	37.1 (–)	29.0–48.0 U/mL
Anti-Jo-1 antibody	<1.0 (–)	<1.0
Anti-ribonucleoprotein antibody	20.3 (+)	<17.0
Anti-SS-A antibody	<5.0 (–)	<15
Anti-SS-B antibody	<5.0 (–)	<15.0
Anti-centromere antibody	6.5 (–)	<10.0
Anti-Scl-70 antibody	<5.0 (–)	<16
HLA-DR haplotypes		DR-4

**Abbreviations:** CMV, cytomegalovirus; DNA, deoxyribonucleic acid; EBV, Epstein-Barr virus; Ig, Immunoglobulin; PCR, polymerase chain reaction; RNA, ribonucleic acid; VCA, virus capsid antigen.

interlobular bile duct surrounded by many inflammatory cells. One lymphocyte had just migrated through the bile duct epithelial cells. Complete absence or partial loss of microvilli and microvillous bleb formation was visible in the same bile duct epithelial cell (Figure 3).

The clinical and pathological findings were highly suggestive of AIH, the score of which was calculated according to the system proposed by the revised International AIH Group.<sup>8</sup> The negative ANA result assessed by fluorescent ANA was used in the calculation. The AIH

score was 9, corresponding to nondiagnosis of AIH. The clinical/pathological findings of anti-mitochondria M2 antibody and chronic nonsuppurative destructive cholangitis indicated PBC. The final diagnosis might be overlapping syndrome of AIH and PBC preceding CMV infection. Her severe jaundice was improved, and her bilirubin and transaminase levels began to decline after administration of prednisolone for 3 days. They were normalized after 1 month (Figure 4).

## Discussion

The role of viruses in AIH has been proposed repeatedly, but convincing evidence has linked two viruses – hepatitis A and Epstein-Barr virus – to type 1 of the disease, only in rare cases where a genetic predisposition exists and the viral infection occurs at the right time. In spite of an impressive amount of information conclusively showing molecular mimicry between cytochrome P4502D6 sequences (the target autoantigen of autoantibodies characteristic of AIH type 2) and viral (hepatitis C virus, herpes simplex virus 1, CMV, human T lymphotropic viruses 1 and 2) or bacterial (*Salmonella typhimurium*) antigens, no infectious agent has been clearly implicated for causing type 2 of the disease.<sup>9</sup> At admission and at 2, 4, and 8 weeks after admission, the respective CMV IgM indices (normal value: <0.8) were 2.17, 0.93, 1.08, and 1.407; and IgG indices (normal value: <2.0) were 10, 34, 89.4, >128, and >128. Consequently, serial CMV Ig measurements demonstrated a slight increase of IgM at admission which declined gradually over time, whereas IgG increased with time to very high levels. These findings suggested CMV infection, consistent with a previous report that some patients with secondary CMV infection had long-lasting IgM antibodies, and that all had IgG antibodies to CMV.<sup>10</sup>

The present case is a rare case of negative fluorescence-ANA and low-titer ELISA-ANA AIH type 1 with coincident CMV infection. Furthermore, LKM antibodies were also negative. Although the clinical features strongly suggest AIH, calculation of AIH score using the result did not recommend a diagnosis of AIH from negative fluorescence-ANA. Immunofluorescence assay is the ANA detection method used in the calculation of AIH score.<sup>8</sup> Although immunofluorescence is a sensitive test, it is laborious when testing large quantities of patient samples and is subject to errors of human interpretation and variation in fluorescence microscopes.<sup>11</sup> The enzyme immunoassay test system is an excellent alternative to the immunofluorescence assay system for screening patient serum for the presence of clinically



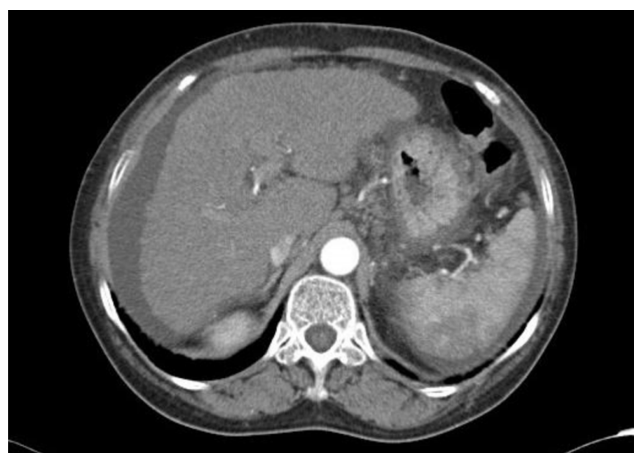

**Figure 1** Abdominal computed tomography finding. Arterial phase computed tomography shows no abdominal mass, but ascites.



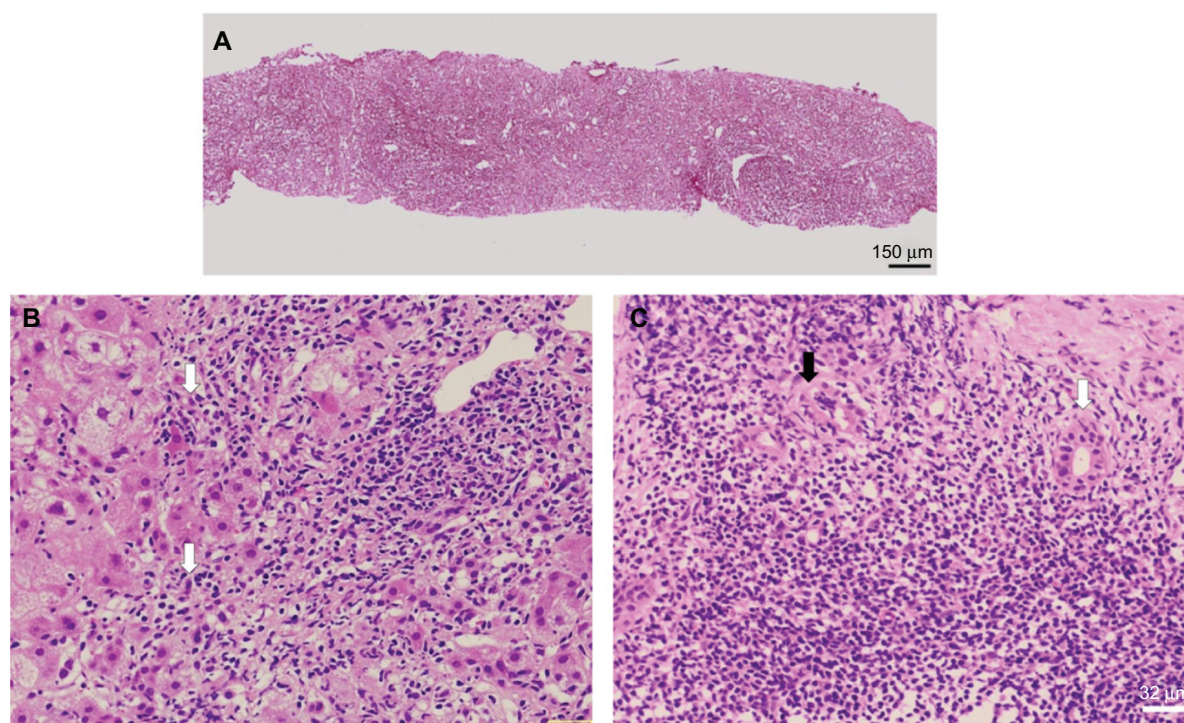

**Figure 2** Needle biopsy specimen of the liver.

**Notes:** **A)** Low magnification of silver impregnation staining for reticulin showing broad areas of parenchymal collapse. **B)** High magnification of a hematoxylin and eosin stained section showing interfacial hepatitis (arrow). **C)** High magnification of a hematoxylin and eosin stained section showing non-destructive cholangitis (black arrowhead) and destructive cholangitis (white arrowhead) surrounded by numerous plasma lymphocytic cells.

significant ANAs. The enzyme immunoassay efficiently screens large quantities of patient samples and reduces risks of human error.<sup>12</sup> Both methods have different issues with respect to precision.

Our patient was positive for AMA, and liver biopsy showed a mixed portal inflammatory infiltrate with



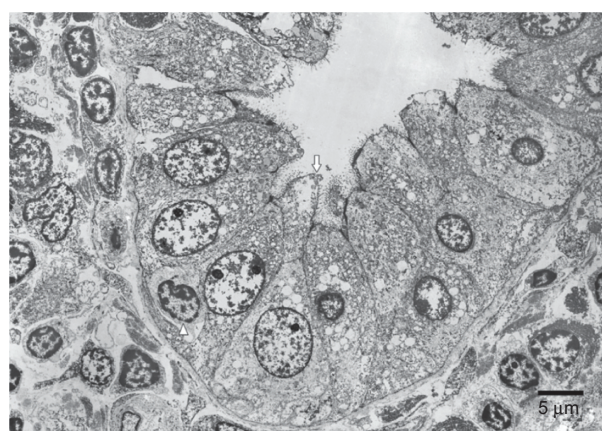

**Figure 3** Electron microscopy findings.

**Notes:** Migrating lymphocytes were found more frequently in a medium-sized interlobular bile duct surrounded by many inflammatory cells. One lymphocyte had just migrated through the bile duct epithelial cells. Complete absence or partial loss of microvilli and microvillous bleb formation was visible in the same bile duct epithelial cell. The arrow indicates bleb formation. The arrowhead denotes migrating lymphocytes through the bile duct epithelial cells.

destructive and nondestructive cholangitis (Figure 3C). The reported frequency of AMA in patients with definitive AIH was 18 in 206 (7.5%) patients as assessed by immunoblotting.<sup>13</sup> Therefore, AMA positivity is not a typical AIH finding. In the present case, the findings of AMA positivity and destructive biliary injury resembling chronic nonsuppurative destructive cholangitis in the biopsy strongly suggest a diagnosis of PBC.<sup>14</sup> Although AIH and PBC might share some common histological features, the patterns seen on liver biopsy typically differ. Interface hepatitis or lobular hepatitis with infiltration of plasma cells is a characteristic of acute or chronic AIH.<sup>15</sup> Nondestructive ductular reaction is detected more frequently in acute AIH than in chronic disease, but the destructive cholangitis lesions that are typical of PBC are not present.<sup>15,16</sup> Moreover, for electron microscopy, the bile duct epithelial cell membrane facing the lymphocyte was disrupted. Lymphocyte – bile duct epithelial cell detachment is an important ultrastructural lesion associated with extensive bile duct destruction in PBC livers.<sup>17</sup> Cellular immune mechanisms involving T cell reaction were thought to be significantly involved in the formation of chronic nonsuppurative destructive cholangitis and bile duct loss.<sup>18</sup>

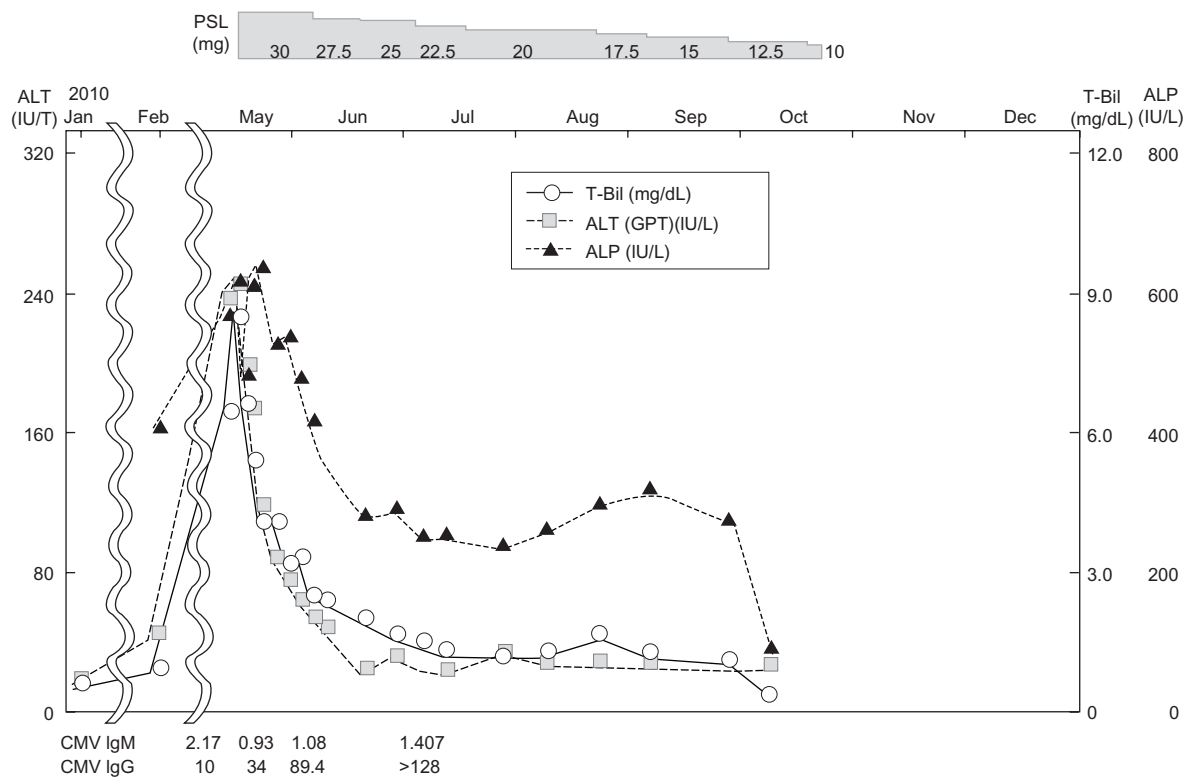

Figure 4 Clinical course.

In our case, the presence of portal inflammation and mixed destructive and nondestructive cholangitis changes, supported by other biochemical changes, led to a final diagnosis of overlapping syndrome of acute exacerbation AIH and PBC. This case is rare because these changes coincide or even precede CMV infection.

In the present case, ELISA assay for ANA and liver biopsy led to AIH and early treatment with prednisolone, which produced a good clinical outcome.

## Disclosure

The authors report no conflicts of interest in this work.

## References

- Krawitt EL. Autoimmune hepatitis. *N Engl J Med*. 2006;354(1):54–66.
- Eggink HF, Houthoff HJ, Huitema S, Gips CH, Poppema S. Cellular and humoral immune reactions in chronic liver disease. I. Lymphocyte subsets in liver biopsies of patients with untreated idiopathic autoimmune hepatitis, chronic active hepatitis B and primary biliary cirrhosis. *Clin Exp Immunol*. 1982;50(1):17–24.
- Czaja AJ, Carpenter HA, Santrach PJ, Moore SB. DR human leukocyte antigens and disease severity in chronic hepatitis C. *J Hepatol*. 1996;24(6):666–673.
- Vento S, Garofano T, Di Perri G, Dolci L, Concia E, Bassetti D. Identification of hepatitis A virus as a trigger for autoimmune chronic hepatitis type I in susceptible individuals. *Lancet*. 1991;337(8751):1183–1187.
- Laskus T, Slusarczyk J. Autoimmune chronic active hepatitis developing after acute type B hepatitis. *Dig Dis Sci*. 1989;34(8):1294–1297.
- Vento S, Guella L, Mirandola F, et al. Epstein–Barr virus as a trigger for autoimmune hepatitis in susceptible individuals. *Lancet*. 1995;346(8975):608–609.
- Barzilai O, Sherer Y, Ram M, Izhaky D, Anaya JM, Shoenfeld Y. Epstein–Barr virus and cytomegalovirus in autoimmune diseases: are they truly notorious? A preliminary report. *Ann NY Acad Sci*. 2007;1108:567–577.
- Alvarez F, Berg PA, Bianchi FB, et al. International Autoimmune Hepatitis Group report: review of criteria for diagnosis of autoimmune hepatitis. *J Hepatol*. 1999;31(5):929–938.
- Vento S, Cainelli F. Is there a role for viruses in triggering autoimmune hepatitis? *Autoimmun Rev*. 2004;3(1):61–69.
- Nielsen SL, Sørensen I, Andersen HK. Kinetics of specific immunoglobulins M, E, A, and G in congenital, primary, and secondary cytomegalovirus infection studied by antibody-capture enzyme-linked immunosorbent assay. *J Clin Microbiol*. 1988;26(4):654–661.
- Bridges AJ, Anderson JD, McKay J, Wang G, Johnson J, Sharp GC. Antinuclear antibody testing in a referral laboratory. *Lab Med*. 1993;24(6):345–349.
- Jaskowski TD, Schroder C, Martins TB, Mouritsen CL, Litwin CM, Hill HR. Screening for antinuclear antibodies by enzyme immunoassay. *Am J Clin Pathol*. 1996;105(4):468–473.
- Farias AQ, Goncalves LL, Bittencourt PL, et al. Applicability of the IAIHG scoring system to the diagnosis of antimitochondrial/anti-M2 seropositive variant form of autoimmune hepatitis. *J Gastroenterol Hepatol*. 2006;21(5):887–893.
- Scheuer P. Primary biliary cirrhosis. *Proc R Soc Med*. 1967;60(12):1257–1260.
- Czaja AJ, Carpenter HA. Autoimmune hepatitis with incidental histologic features of bile duct injury. *Hepatology*. 2001;34(4 Pt 1):659–665.
- Iwai M, Jo M, Ishii M, Mori T, Harada Y. Comparison of clinical features and liver histology in acute and chronic autoimmune hepatitis. *Hepatol Res*. 2008;38(8):784–789.

17. Tobe K. Electron microscopy of liver lesions in primary biliary cirrhosis. II. A bile duct with chronic non-suppurative destructive cholangitis. *Acta Pathol Jpn*. 1982;32(2):345–357.
18. Harada K, Nakanuma Y. Molecular mechanisms of cholangiopathy in primary biliary cirrhosis. *Med Mol Morphol*. 2006;39(2):55–61.

### International Journal of General Medicine

Dovepress

### Publish your work in this journal

The International Journal of General Medicine is an international, peer-reviewed open-access journal that focuses on general and internal medicine, pathogenesis, epidemiology, diagnosis, monitoring and treatment protocols. The journal is characterized by the rapid reporting of reviews, original research and clinical studies across all disease areas.

A key focus is the elucidation of disease processes and management protocols resulting in improved outcomes for the patient. The manuscript management system is completely online and includes a very quick and fair peer-review system. Visit <http://www.dovepress.com/testimonials.php> to read real quotes from published authors.

Submit your manuscript here: <http://www.dovepress.com/international-journal-of-general-medicine-journal>