

Secondary Sinonasal Collision Tumor of Papillary Squamous Cell Carcinoma and Small Cell Neuroendocrine Carcinoma After Nasopharyngeal Carcinoma Radiotherapy: A Case Report and Literature Review of Sinonasal Collision Carcinomas

Hao Tang , Lina Wang, Wenfeng Xu , Yujuan Xu, Xianyun Li, Deyu Guo

Department of Pathology, Guiqian International General Hospital, Guiyang, Guizhou, People's Republic of China

Correspondence: Deyu Guo, Department of Pathology, Guiqian International General Hospital, Guiyang, Guizhou, People's Republic of China, Email 2580685422@qq.com

Abstract: In the head and neck region, small cell neuroendocrine carcinoma (SmNEC) is extraordinary infrequent. Collision malignancy is also a rare entity in the nasal cavity, with merely sporadic 6 case reports on primary collision tumor associated with neuroendocrine carcinoma. The development of a secondary SmNEC within the previous radiation field had uncommonly been described, and there was no report on secondary sinonasal collision carcinoma with SmNEC component as a side reaction of nasopharyngeal carcinoma (NPC) radiotherapy. In light of the rarity of these neoplasms, we presented a case of a sinonasal collision carcinoma of papillary squamous cell carcinoma (PSCC) and SmNEC after NPC radiotherapy. To our knowledge, it may be the first case of a secondary coexistence of two malignancies synchronously in the nasal cavity after NPC treatment. Recognizing this peculiar kind of collision tumor associated SmNEC could promote our understanding of this entity and hence propose optimal treatment strategies.

Keywords: small cell neuroendocrine carcinoma, collision tumor, nasopharyngeal carcinoma, papillary squamous cell carcinoma

Introduction

Nasopharyngeal carcinoma (NPC), which arises from the nasopharyngeal mucosal lining, is an extraordinary common malignancy in Asia.¹ Although radiotherapy is regarded as the optimal and most curative treatment for NPC, its adverse effects regarding secondary malignancies must be taken into account.² It has been reported that the opportunity of occurrence of secondary malignancies is about 0.7% after 5–18 years of NPC radiotherapy.³ The most common of all these secondary tumors is squamous cell carcinoma (SCC).⁴ Papillary squamous cell carcinoma (PSCC) is a relatively rare histotype of SCC, which is generally considered to have a favourable prognosis.⁵ Small cell neuroendocrine carcinoma (SmNEC) is a highly aggressive cancer with neuroendocrine differentiation, and it usually occurs in the lung.⁶ It can also occur extrapulmonarily, but the extrapulmonary SmNEC is about 2–5% of all SmNEC.⁷ In the head and neck, primary SmNEC is rare, and secondary SmNEC after radiotherapy is even more rarer.⁸

Collision carcinomas are defined as the coexistence of two or more distinct tumor components at the same anatomical site.⁹ In the head and neck, collision malignancies are extremely rare and usually occur in the larynx or thyroid gland.¹⁰ Sinonasal collision malignancies are also extraordinary peculiar, with no more than 6 previously reportorial primary cases.^{11–16} Furthermore, there are no reports of simultaneous multiple malignant tumors secondary to radiotherapy in the same anatomic site in the nasal cavity in the English literature.

Herein, we reported an unwonted case of a secondary collision tumor of combined PSCC and SmNEC after NPC radiotherapy to further understand these tumors. As far as we know, it may be the first case presentation of a secondary sinonasal collision carcinoma as an adverse effect of NPC radiotherapy. For the purpose of improving the awareness of such highly aggressive and peculiar tumor in clinical work, we also reviewed the literature to summarize the clinicopathological features of these lesions.

Case Report

A 63-year-old female presented to neurology clinic of our hospital with right side headache and nasal obstruction for 3 months. In addition, her sleep was affected either. Her past illness history was dominated by NPC (T4N0M0), which had undergone successful radiotherapy 10 years earlier. Nasopharyngeal endoscopic examination revealed that the right nasal cavity was obstructed by an irregular mulberry-like lesion in the right inferior nasal meatus, which had a large amount of purulent material on the surface and was easily bleeding when touched (Figure 1A). The nasopharyngeal mucosa was hyperemic with no obvious neoplasm. A computed tomogram (CT) of the head and neck showed an irregular mass blocking the entire right nasal cavity, and there was no lesion was found in the nasopharynx (Figure 1B and C).

Subsequently, a fragmented punch biopsy specimen, which was gray-white with medium in texture and 1.2 cm in size, was taken from the nasal cavity under local anesthesia. Histologically, the neoplasm consisted of two well-defined distinct components (Figure 2A). The principal component was PSCC, an unconventional non-keratinized squamous cell carcinoma with a complex papillary architecture, which accounted for about 70% of the tumor (Figure 2B). The minor component was located in the stroma and consisted of infiltrating small blue round or fusiform tumor cells with scant cytoplasm, pepper-salt-like nuclei and high nucleo-cytoplasmic ratio. This component accounted for the remaining 30% of the tumor (Figure 2C and D).

These two components demonstrated not only different morphological appearances, but also different immunohistochemical profiles. The PSCC component was diffuse positive for AE1/AE3 and P40, while it was negative for two neuroendocrine markers such as synaptophysin (Syn) and chromogranin A (CgA) (Figure 3A–D). Conversely, the small blue round or fusiform component was diffuse positive for Syn and CgA, while AE1/AE3 was partially weakly positive and P40 was negative (Figure 3A–D). The Ki-67 labeling index of the PSCC component was up to 50%, while the small blue round or fusiform component was up to 90% (Figure 3E). In situ hybridization for Epstein-Barr virus (EBV) was negative in both components (Figure 3F). Additional immunohistochemical stainings for S100, Desmin, and CD45 were negative in all neoplastic cells.

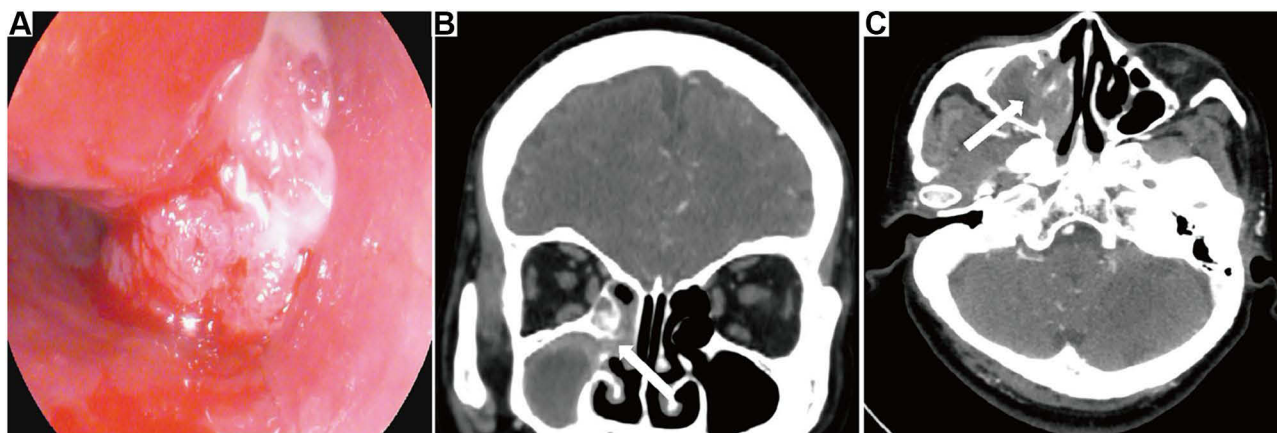

Figure 1 Nasopharyngeal endoscopic and radiological examinations. (A) Nasopharyngeal endoscope displayed an irregular mass obstructing the right nasal cavity. (B and C) Coronal and axial computed tomograms (CT) of the head and neck revealed an irregular mass in the right inferior nasal meatus blocking the whole right nasal cavity (white arrow).

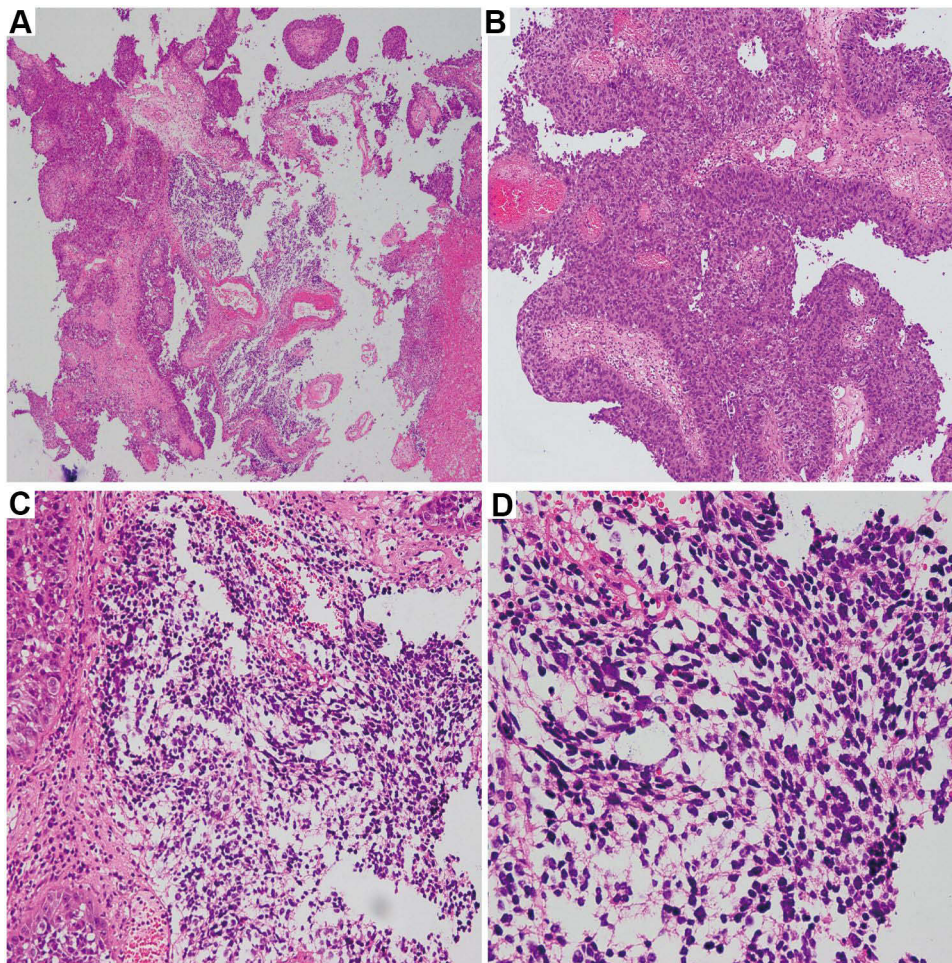

Figure 2 Histological features of the sinonasal neoplasm. (A) Low power view revealed that the tumor consisted of two sharply disparate separated components (hematoxylin and eosin [H&E], $\times 40$). (B) The PSCC component had a complex papillary structure with a fibrovascular core and obvious atypia of the surface epithelium lacking keratinization (H&E, $\times 100$). (C) The small blue roundish to spindle component was heterogeneous and located within the stroma (H&E, $\times 200$). (D) High power view showed that the second type of tumor cells were poorly differentiated with scarce cytoplasm and hyperchromatic pepper-salt-like nuclei (H&E, $\times 400$).

On the basis of these medically historical, morphologic, and immunohistochemical findings, the final pathological diagnosis of secondary collision tumor of PSCC and SmNEC was established. The patient abandoned treatment and was discharged. And after 3 months of follow-up, the patient was alive but had obvious cachexia.

Discussion

Sinonasal malignant neoplasms are relatively rare with the proportion of approximately 3% of all head and neck malignancies.¹² In the sinus, the commonest malignant tumor is SCC, which is followed by adenocarcinoma.¹⁷ Histologically, nasal SCCs are classified by World Health Organization (WHO) as keratinizing SCC, non-keratinizing SCC and several kinds of uncommon SCC, such as basaloid SCC, verrucous SCC and PSCC, etc.¹⁸ Among them, the incidence of PSCC is less than 1% of all SCCs.¹⁹ In the head and neck, SmNEC is extraordinary unusual and it frequently occurs in the larynx.²⁰ To date, merely few case reports and small series are available for primary sinonasal SmNEC.²¹ Although sinonasal SCC tends to have a relatively favorable prognosis, sinonasal SmNEC usually has a poor prognosis and is prone to recurrence and distant metastasis.²²

NPC is a malignant tumor caused by a variety of factors, including genetic change, environmental influence and EBV infection.¹ Because of the radiation sensitivity and deep anatomical location of NPC, radiotherapy has been established as the mainstay of treatment since 1965.²³ Nevertheless, radiotherapy has been reported to increase the risk of secondary malignancies.²⁴ In the low-dose irradiation area, the most ordinary secondary malignancy is cancer or hematologic

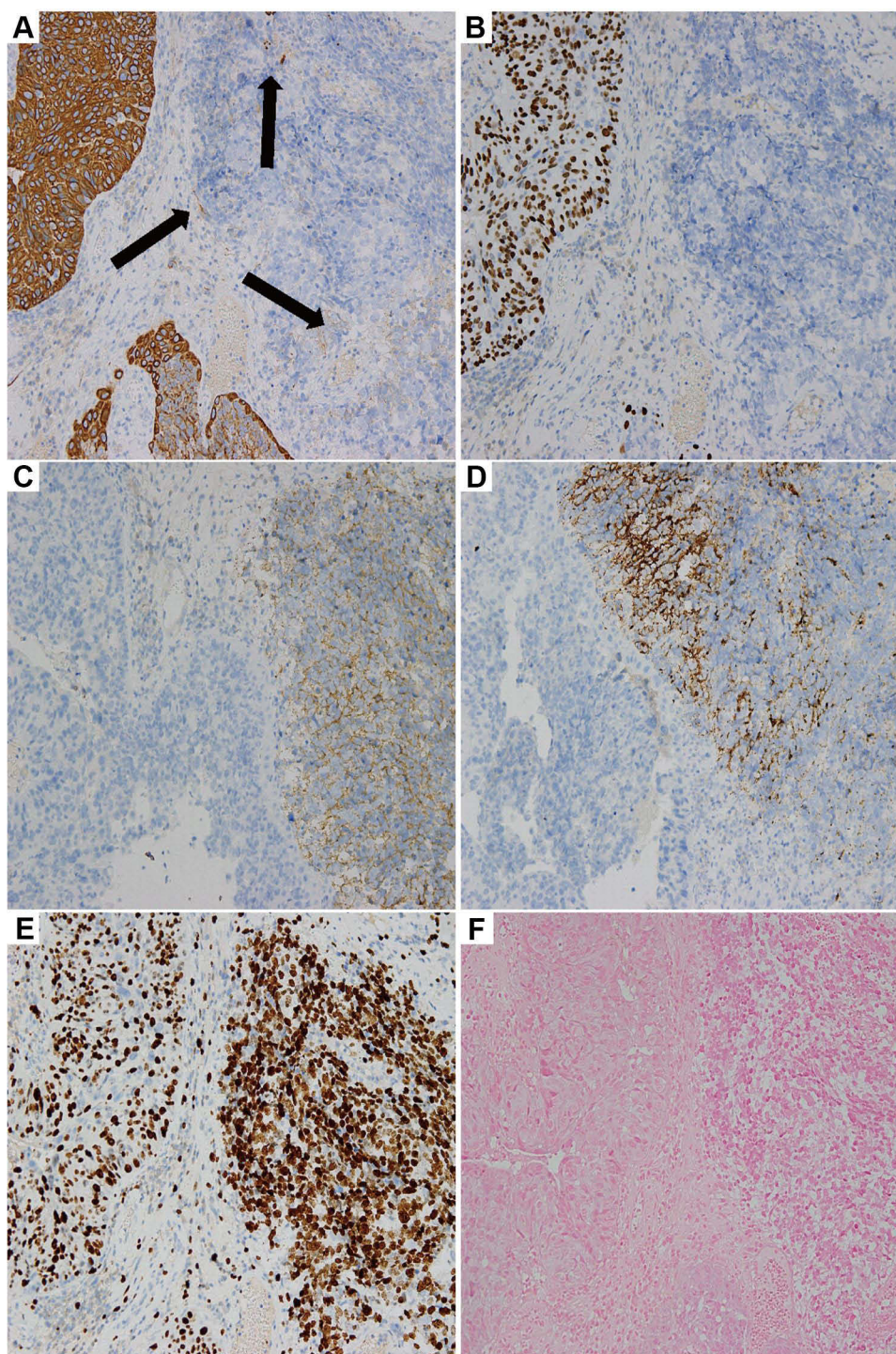

Figure 3 Immunohistochemical and in situ hybridization features of the sinonasal neoplasm. (A) AE1/AE3 was diffuse positive for the squamous component and partially weakly positive for the small blue round or fusiform component (black arrow). (B) P40 was diffuse positive for the squamous component and negative for the small blue round or fusiform component. (C and D) Syn and CgA were diffuse positive for the small blue round or fusiform component and negative for the PSCC component. (E) The Ki-67 indexes of these two entities were up to 50% and 90%, respectively. (F) EBV in situ hybridization were negative for these both portions [All figures magnification, $\times 200$].

tumor; and in the high-dose irradiation area, the most common secondary malignancy is sarcoma.²⁴ The diagnosis of secondary tumors after radiotherapy should meet the following three criteria: (1) The tumor occurs more than 5 years after radiotherapy; (2) The tumor occurs in or near the radiation field; (3) The tumor is different from the histological type of the primary tumor.⁸

Table 1 A Summary of 7 Cases (Including the Current Case) of Collision Malignancy in the Nasal Cavity in the Literature

References	Gender/ Age (years)	Symptom	Tumors Location	Bioptic Histology	Surgical Histology	Treatment	Follow-Up
Huang et al 2010 ¹¹	F/52	Left cheek swelling and persistent purulent mucoid nasal discharge	Maxillary sinus	SmNEC	SmNEC/ASC	Surgery + Chemotherapy	Died 8 months after surgery
Barham et al 2013 ¹²	M/83	Left nasal congestion and intermittent maxillary pressure	Paranasal sinus	SCC	SCC/SmNEC	Surgery	Multiple metastases occurred in the right rib and sternum 7 months after surgery
Kayakabe et al 2014 ¹³	F/80	A four-week history of right nasal discharge, nasal obstruction and left neck swelling	Paranasal sinus	Necrotic tissue with suppurative granulation	SCC/SmNEC	Surgery	Died 5 months after diagnosis
Franchi et al 2015 ¹⁴	M/75	Acute ischemic stroke	Maxillary Sinus	SCC	SCC/LNEC	Surgery+ Radiotherapy	Alive
Wu et al 2020 ¹⁵	F/47	Nosebleed	Paranasal sinus	SCC	SCC/SmNEC	Surgery+ Chemoradiotherapy	Alive
Sugianto et al 2022 ¹⁶	F/82	Pain in the upper right gingiva and cheek swelling	Maxillary sinus	SmNEC	SmNEC/SCC	Surgery+ Chemoradiotherapy	Died 8 months after surgery
Current case	F/63	Right side headache and nasal obstruction	Right inferior nasal meatus	SCC/SmNEC	None	None	Alive

Abbreviations: M, Male; F, Female; SmNEC, Small cell neuroendocrine carcinoma; LNEC, large cell neuroendocrine carcinoma; SCC, Squamous cell carcinoma; ASC, Adenosquamous carcinoma; NA, Not available.

Collision tumor of neuroendocrine carcinomas and other type carcinomas, also termed combined neuroendocrine carcinomas, frequently arise in the lung and are extremely rare in the head and neck region.¹⁴ The definite mechanism of collision tumor is still unclear, but simultaneous proliferation of multiple cell lines or multiple directional differentiation of stem cells are considered to be the major hypotheses for collision tumor formation.²⁵ Including our case, barely 7 cases of nasal collision carcinomas have been reported in the English literature (Table 1). The major of these reported cases involved female. The female-to-male ratio was about 2.5:1, with significant difference in prevalence between genders. And this tumor is more likely to occur in the elderly, with the age between 47 years and 83 years (mean 71 years). The relatively common sites of these tumors are the maxillary sinus and paranasal sinus. Histologically, except for 1 case with large cell neuroendocrine carcinoma and squamous cell carcinoma components, the vast majority of these combined tumors were SmNEC and SCC components. Although all patients had been undergone preoperative biopsies, our case was the only one in which two tumor portions were effectively observed during preoperative biopsies. The precise diagnosis of collision neoplasms by preoperative biopsy is extremely challengeable, and it is critical to recognize the coexistence of two entities in the same anatomic site to avoid potential misdiagnosis and improper patient management. Adequate preoperative evaluation and obtaining tissue as much as possible may help to accurately identify such tumors. These 6 cases anteriorly reported had undergone surgical treatment, and 4 of them undergone postoperative adjuvant treatment. However, their prognosis was fantastically poor with 3 patients dead and 1 patient distant metastatic within one year. Although there is currently no consensus on treatment, correct diagnosis and thorough staging are absolutely essential to select the most appropriate treatment.²⁶ Current treatment options for these particular type of tumors have been developed primarily for the more aggressive components of neuroendocrine carcinoma.¹¹⁻¹⁶ For the SmNEC of the head and neck, Iqbal et al believed that it was best to avoid radical surgery and choose concurrent or sequential chemoradiotherapy instead, and they believed that the combined chemotherapy regimen of platinum and etoposide can provide best curative effect.²⁶ Furthermore, a veteran multidisciplinary group is required to develop an optimal treatment plan.¹²

To the best of our knowledge, there have been no anterior reports of the collision tumors in the nasal cavity after NPC radiotherapy. This presented case may be the first report on secondary collision malignancy in this location as an adverse effect of NPC radiotherapy. Histologically, the PSCC component was easily identified, but the SmNEC component may be overlooked or misdiagnosed. SmNEC tumor cells were unambiguously positive for AE1/AE3, Syn, and CgA, and negative for CD45, S100, and Desmin, which helped to exclude other types of small round cell malignancies such as lymphoma, malignant melanoma, and rhabdosarcoma.

In this study, we presented a case of secondary sinonasal PSCC associated with SmNEC after NPC radiotherapy. Histopathologic elaborate examination of the completely bioptic or surgical specimen is critical to the detection of collision tumor. Patients with collision carcinomas must adopt active multidisciplinary treatment with oncologists and pathologists, and this treatment may include administration of an individualized treatment plan based on the histologic findings of the particular tumor component. Our case is merely an extremely infrequent case report, more cases and studies thus are warranted for developing an effective treatment strategy and further clarification the possibility of the development of a secondary collision malignancy in treated NPC patients by radiotherapy.

Informed Consent Statement

Prior written permission was obtained from the patient for treatment as well as for the preparation of this manuscript and for publication. Our institution approved the publication of the case details.

Acknowledgments

We would like to thank the patient and her family.

Author Contributions

All authors made a significant contribution to the work reported, whether that is in the conception, study design, execution, acquisition of data, analysis and interpretation, or in all these areas; took part in drafting, revising or critically reviewing the article; gave final approval of the version to be published; have agreed on the journal to which the article has been submitted; and agree to be accountable for all aspects of the work.

Disclosure

The authors declare no conflicts of interest in this work.

References

1. Chen YP, Chan ATC, Le QT, Blanchard P, Sun Y, Ma J. Nasopharyngeal carcinoma. *Lancet*. 2019;394(10192):64–80. doi:10.1016/S0140-6736(19)30956-0
2. Lee HF, Lan JH, Chao PJ, et al. Radiation-induced secondary malignancies for nasopharyngeal carcinoma: a pilot study of patients treated via IMRT or VMAT. *Cancer Manag Res*. 2018;10:131–141. doi:10.2147/CMAR.S145713
3. Chen CL, Hsu MM. Second primary epithelial malignancy of nasopharynx and nasal cavity after successful curative radiation therapy of nasopharyngeal carcinoma. *Hum Pathol*. 2000;31(2):227–232. doi:10.1016/s0046-8177(00)80224-5
4. Tubiana M. Can we reduce the incidence of second primary malignancies occurring after radiotherapy? A critical review. *Radiother Oncol*. 2009;91(1):4. doi:10.1016/j.radonc.2008.12.016
5. Wang Y, Li Y, Yin B, et al. Papillary squamous cell carcinoma successfully treated with bronchoscopic intratumoral injections of cisplatin and Endostar: a case report. *J Int Med Res*. 2021;49(9):3000605211047077. doi:10.1177/03000605211047077
6. Righi L, Volante M, Papotti M. Small-cell carcinoma of the lung: what we learned about it? *Acta Cytol*. 2022;66(4):257–268. doi:10.1159/000519688
7. Brennan SM, Gregory DL, Stillie A, Herschtal A, Mac Manus M, and Ball DL. Should extrapulmonary small cell cancer be managed like small cell lung cancer? *Cancer*. 2010;116(4):888–895. doi:10.1002/cncr.24858
8. Taggar AS, Simpson R, Hao D, et al. Secondary neuroendocrine carcinoma following high-dose radiotherapy for head and neck cancer: report of two cases. *Cureus*. 2016;8(10):e847. doi:10.7759/cureus.847
9. Choe AR, Shim KN, Lim J, et al. A collision tumor of the esophagus: mixed squamous cell carcinoma and neuroendocrine carcinoma. *Korean J Gastroenterol*. 2020;75(4):207–211. doi:10.4166/kjg.2020.75.4.207
10. Yu Q, Chen YL, Zhou SH, et al. Collision carcinoma of squamous cell carcinoma and small cell neuroendocrine carcinoma of the larynx: a case report and review of the literature. *World J Clin Cases*. 2019;7(2):242–252. doi:10.12998/wjcc.v7.i2.242
11. Huang SF, Chuang WY, Cheng SD, Hsin LJ, Lee LY, Kao HK. A colliding maxillary sinus cancer of adenosquamous carcinoma and small cell neuroendocrine carcinoma--A case report with EGFR copy number analysis. *World J Surg Oncol*. 2010;8:92. doi:10.1186/1477-7819-8-92
12. Barham HP, Said S, Ramakrishnan VR. Colliding tumor of the paranasal sinus. *Allergy Rhinol*. 2013;4(1):e13–e16. doi:10.2500/ar.2013.4.0040
13. Kayakabe M, Takahashi K, Okamiya T, Segawa A, Oyama T, Chikamatsu K. Combined small cell carcinoma of the sinonasal tract associated with syndrome of inappropriate secretion of antidiuretic hormone: a case report. *Oncol Lett*. 2014;7(4):1253–1256. doi:10.3892/ol.2014.1882
14. Franchi A, Rocchetta D, Palomba A, Degli Innocenti DR, Castiglione F, Spinelli G. Primary combined neuroendocrine and squamous cell carcinoma of the maxillary sinus: report of a case with immunohistochemical and molecular characterization. *Head Neck Pathol*. 2015;9(1):107–113. doi:10.1007/s12105-013-0513-5
15. Wu SH, Zhang BZ, Han L. Collision tumor of squamous cell carcinoma and neuroendocrine carcinoma in the head and neck: a case report. *World J Clin Cases*. 2020;8(12):2610–2616. doi:10.12998/wjcc.v8.i12.2610

16. Sugianto I, Yanagi Y, Hisatomi M, et al. Collision tumor of small cell carcinoma and squamous cell carcinoma of the maxillary sinus: case report. *Mol Clin Oncol*. 2022;16(5):96. doi:10.3892/mco.2022.2529
17. Day TA, Beas RA, Schlosser RJ, et al. Management of paranasal sinus malignancy. *Curr Treat Options Oncol*. 2005;6(1):3–18. doi:10.1007/s11864-005-0009-y
18. Lewis JS Jr. Sinonasal squamous cell carcinoma: a review with emphasis on emerging histologic subtypes and the role of human papillomavirus. *Head Neck Pathol*. 2016;10(1):60–67. doi:10.1007/s12105-016-0692-y
19. Marur S, D'Souza G, Westra WH, Forastiere AA. HPV-associated head and neck cancer: a virus-related cancer epidemic. *Lancet Oncol*. 2010;11(8):781–789. doi:10.1016/S1470-2045(10)70017-6
20. Mills SE. Neuroectodermal neoplasms of the head and neck with emphasis on neuroendocrine carcinomas. *Mod Pathol*. 2002;15(3):264–278. doi:10.1038/modpathol.3880522
21. Mete O, Wenig BM. Update from the 5th edition of the world health organization classification of head and neck tumors: overview of the 2022 WHO classification of head and neck neuroendocrine neoplasms. *Head Neck Pathol*. 2022;16(1):123–142. doi:10.1007/s12105-022-01435-8
22. Ohmoto A, Sato Y, Asaka R, et al. Clinicopathological and genomic features in patients with head and neck neuroendocrine carcinoma. *Mod Pathol*. 2021;34(11):1979–1989. doi:10.1038/s41379-021-00869-9
23. Sun XS, Li XY, Chen QY, Tang LQ, Mai HQ. Future of Radiotherapy in Nasopharyngeal Carcinoma. *Br J Radiol*. 2019;92(1102):20190209. doi:10.1259/bjr.20190209
24. Welte B, Suhr P, Bottke D, et al. Second malignancies in high-dose areas of previous tumor radiotherapy. *Strahlenther Onkol*. 2010;186(3):174–179. doi:10.1007/s00066-010-2050-4
25. Scardoni M, Vittoria E, Volante M, et al. Mixed adenoneuroendocrine carcinomas of the gastrointestinal tract: targeted next-generation sequencing suggests a monoclonal origin of the two components. *Neuroendocrinology*. 2014;100(4):310–316. doi:10.1159/000369071
26. Iqbal MS, Paleri V, Moor J, et al. Small cell neuroendocrine carcinoma of larynx: case series and literature review. *J Laryngol Otol*. 2015;129(9):910–915. doi:10.1017/S0022215115001668

OncoTargets and Therapy

Dovepress

Publish your work in this journal

OncoTargets and Therapy is an international, peer-reviewed, open access journal focusing on the pathological basis of all cancers, potential targets for therapy and treatment protocols employed to improve the management of cancer patients. The journal also focuses on the impact of management programs and new therapeutic agents and protocols on patient perspectives such as quality of life, adherence and satisfaction. The manuscript management system is completely online and includes a very quick and fair peer-review system, which is all easy to use. Visit <http://www.dovepress.com/testimonials.php> to read real quotes from published authors.

Submit your manuscript here: <https://www.dovepress.com/oncotargets-and-therapy-journal>