

Acne Keloidalis Nuchae is Associated with Cutis Verticis Gyrata [Corrigendum]

Umar S, Lullo JJ, Carter MJ, Shitabata PK, Lee DJ. *Clin Cosmet Investig Dermatol*. 2022;15:1421–1427.

The authors have advised due to an error that occurred inadvertently at the time of figure assembly the incorrect image was selected for [Figure 3](#) on page 1424.

The correct [Figure 3](#) is as follows.

The authors apologize for this error.



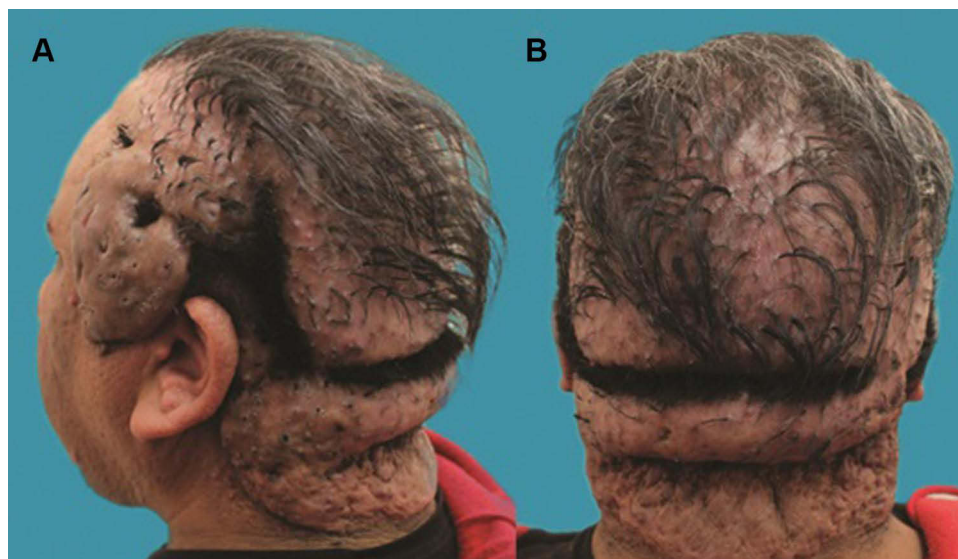

Figure 3 CVG and widespread AKN plaques and masses: patient 2 with CVG onset within two years of AKN starting in the nuchal area: left posterior oblique (**A**) and posterior (**B**) view of head showing widespread AKN and CVG.

Abbreviations: CVG, cutis verticis gyrata; AKN, acne keloidalis nuchae.