

# Micropapillary Breast Carcinoma: From Molecular Pathogenesis to Prognosis

Georgios-Ioannis Verras<sup>1</sup>, Levan Tchabashvili<sup>1</sup>, Francesk Mulita<sup>1</sup>, Ioanna Maria Grypari<sup>2</sup>, Sofia Sourouni<sup>3</sup>, Evangelia Panagodimou<sup>4</sup>, Maria-Ioanna Argentou<sup>1</sup>

<sup>1</sup>Department of Surgery, Breast Unit, University Hospital of Patras, Patras, Greece; <sup>2</sup>Department of Pathology, University Hospital of Patras, Patras, Greece; <sup>3</sup>Department of Radiology, University Hospital of Patras, Patras, Greece; <sup>4</sup>Department of Gynecology, University Hospital of Patras, Patras, Greece

Correspondence: Francesk Mulita, Department of Surgery, Breast Unit, University Hospital of Patras, Patras, Greece, Tel +30 6982785142, Email oknarfmulita@hotmail.com

**Abstract:** Invasive micropapillary carcinoma (IMPC) of the breast is an infrequent type of breast cancer often discussed for its potency for lymphovascular invasion and difficulty in accurate imaging estimation. Micropapillary carcinomas are noted to be present as larger tumors, of higher histological grade and a notably higher percentage of disease-positive lymph nodes. Hormonal and HER-2 positivity in IMPC is also commoner when compared to other NST carcinomas. IMPC occurs either as a pure form or more often as a component of mixed Non-Specific Type (NST) carcinoma. The latest data suggest that despite having comparable survival rates to other histological subtypes of breast carcinoma, effective surgical treatment often requires extended surgical margins and vigilant preoperative axillary staging due to an increased incidence of lymph node invasion, and locoregional recurrence. Moreover, the presence of micropapillary in situ components within tumors also seems to alter tumor aggression and influence the nodal disease stage. In this review, we present an overview of the current literature of micropapillary carcinoma of the breast from biology to prognosis, focusing on biological differences and treatment.

**Keywords:** micropapillary, breast cancer, sentinel lymph node biopsy, lymphovascular invasion, mastectomy

## Introduction

Invasive micropapillary carcinoma (referred to as IMPC) is a rare, distinct histological subtype of breast carcinoma. First described as an entity by Fisher et al in 1980,<sup>1</sup> it was not until 1993 that the term and classification was introduced by Siriaunkgul et al.<sup>2</sup> While micropapillary histological architecture is found in 2–8% of all breast cancers, pure micropapillary carcinoma is infrequent and comprises 0.9–2% of breast carcinomas.<sup>3</sup> Mean age of diagnosis is 50–60 years, and it is predominantly found in females, with only a few cases for male IMPC reported.<sup>4–10</sup> This review aims to provide an overview of the effect of micropapillary histology on lymph node invasion, LVI, and prognosis. Also, the effect of micropapillary component within non-pure IMPC is discussed, and any recorded differences regarding IMPC treatment compared to other histological subtypes are considered.

There is a distinct pathological morphology of IMPC, consisting of hollow cell clusters with granular or eosinophilic cytoplasm,<sup>11</sup> arranged in a pseudopapillary manner, devoid of fibrovascular cores and laid out in an “inside-out” manner, with the luminal cellular surface being the outermost.<sup>1,12–18</sup> This arrangement is best presented when MUC1/EMA staining is used, so much so that “reversed” staining of these markers is considered a hallmark of IMPC, shared only by mucinous histology.<sup>19–21</sup> The distinctive histological features of pure micropapillary carcinoma can be seen in Figure 1A–D, as taken from one of our cases.<sup>161</sup>

IMPC is emerging as an oncological and surgical challenge, due to a plethora of characteristics that constitute this histological pattern, interestingly, both elusive and aggressive. Namely, its tendency to present as a palpable mass, often of increased size and higher grade compared to the invasive ductal carcinoma (IDC), currently the most diagnosed type of breast cancer. Another especially troublesome aspect of IMPC is the comparatively increased incidence of



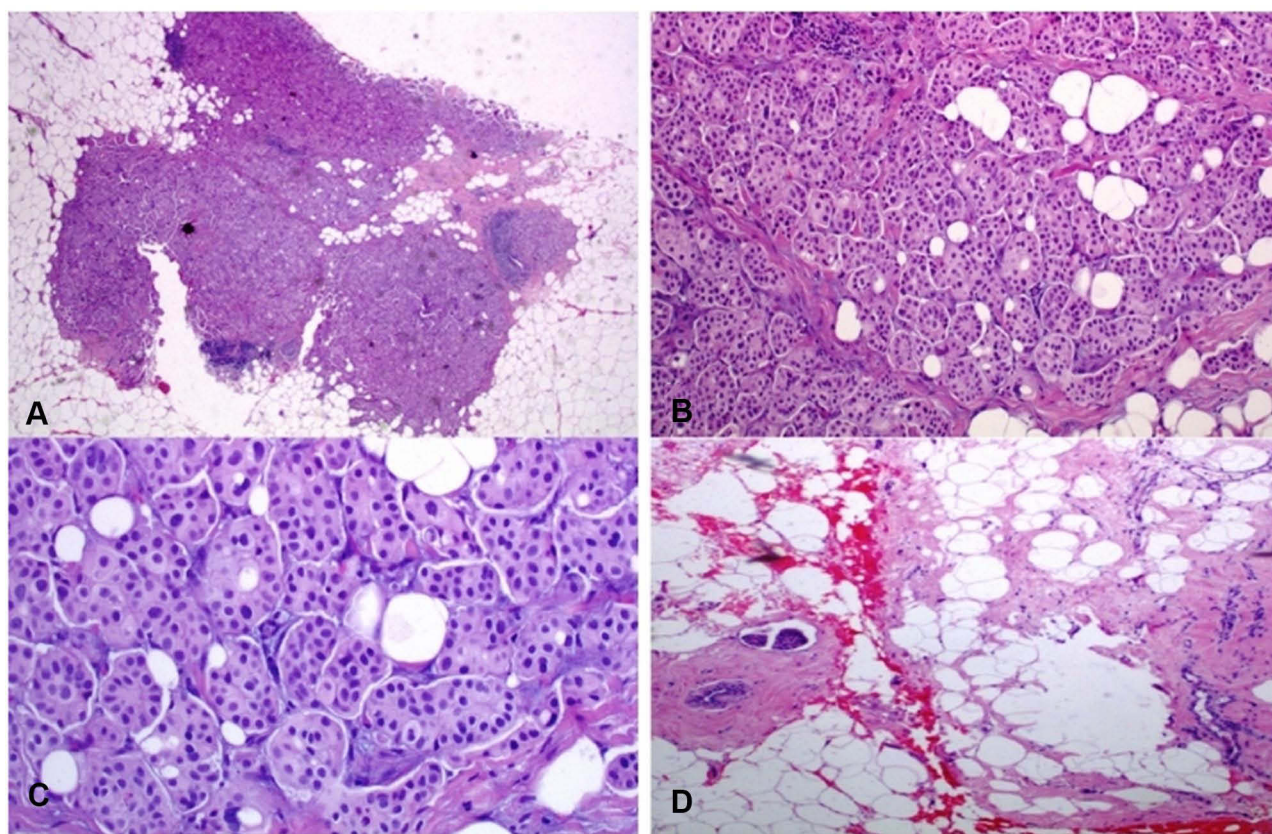

**Figure 1 (A–D)** In low magnification, through an atrophic mammary gland a neoplastic population is recognized, infiltrating the remaining ducts (**A**). The cells are organized in clusters, forming small-sized glandular structures and nests, arranged in a micropapillary pattern (**B**). Occasionally, a small proportion of them acquire a central lumina. Fibrovascular cores are absent. (**C**) The neoplastic cells have a moderate amount of eosinophilic cytoplasm and small round nuclei with condensed chromatin and intermediate pleomorphism. (**D**) In another slide of this lesion, a lymphovascular emboli is recognized (**D**). The morphology is highly suggestive of invasive micropapillary carcinoma, so immunohistochemical markers are performed to establish the diagnosis.

**Notes:** Reproduced from: Verras GI, Mulita F, Tchabashvili L, et al. A rare case of invasive micropapillary carcinoma of the breast. *Menopause Review/Przegląd Menopauzalny*. 2022;21(1):1-8. doi:10.5114/pm.2022.113834.<sup>161</sup> Creative Commons Attribution-NonCommercial-ShareAlike 4.0 International (CC BY-NC-SA 4.0) License (<http://creativecommons.org/licenses/by-nc-sa/4.0/>).

lymphovascular invasion (LVI) characterized by both carcinomatous emboli,<sup>22,23</sup> and clinically positive axillary lymph nodes,<sup>23</sup> which naturally alters the surgical and adjuvant treatment regimens to more aggressive ones, with comparative prognosis still being a point of ongoing debate.<sup>5,24–28</sup>

## Review Methodology

Current literature search on micropapillary carcinoma was performed using the PubMed, SCOPUS and Cochrane Library databases. Studies in the fields of Medicine, Biology, Molecular Biology and Genetics were included. Each report was screened independently for relevance, and the Mendeley referencing tool was used for duplicate detection. Keywords used included “micropapillary breast carcinoma”, “micropapillary DCIS”, “micropapillary cancer” “invasive micropapillary breast carcinoma”. The selection process (carried out under the latest PRISMA guidelines for reporting<sup>29</sup>), can be seen in **Figure 2**. A total of 155 reports were included in the review: 117 original articles, 9 review articles, 24 case reports, 2 meta-analyses, and 3 opinion letters/editorials.

## Lymphovascular Invasion and Lymph Node Involvement

We have collected results from several published studies with variable sample sizes and characteristics. A brief summary of study findings on tumor size, lymph node involvement, and LVI presence can be seen in **Table 1**. One of the most studied respects of IMPC thus far is the seemingly increased frequency of lymphovascular invasion and lymph node



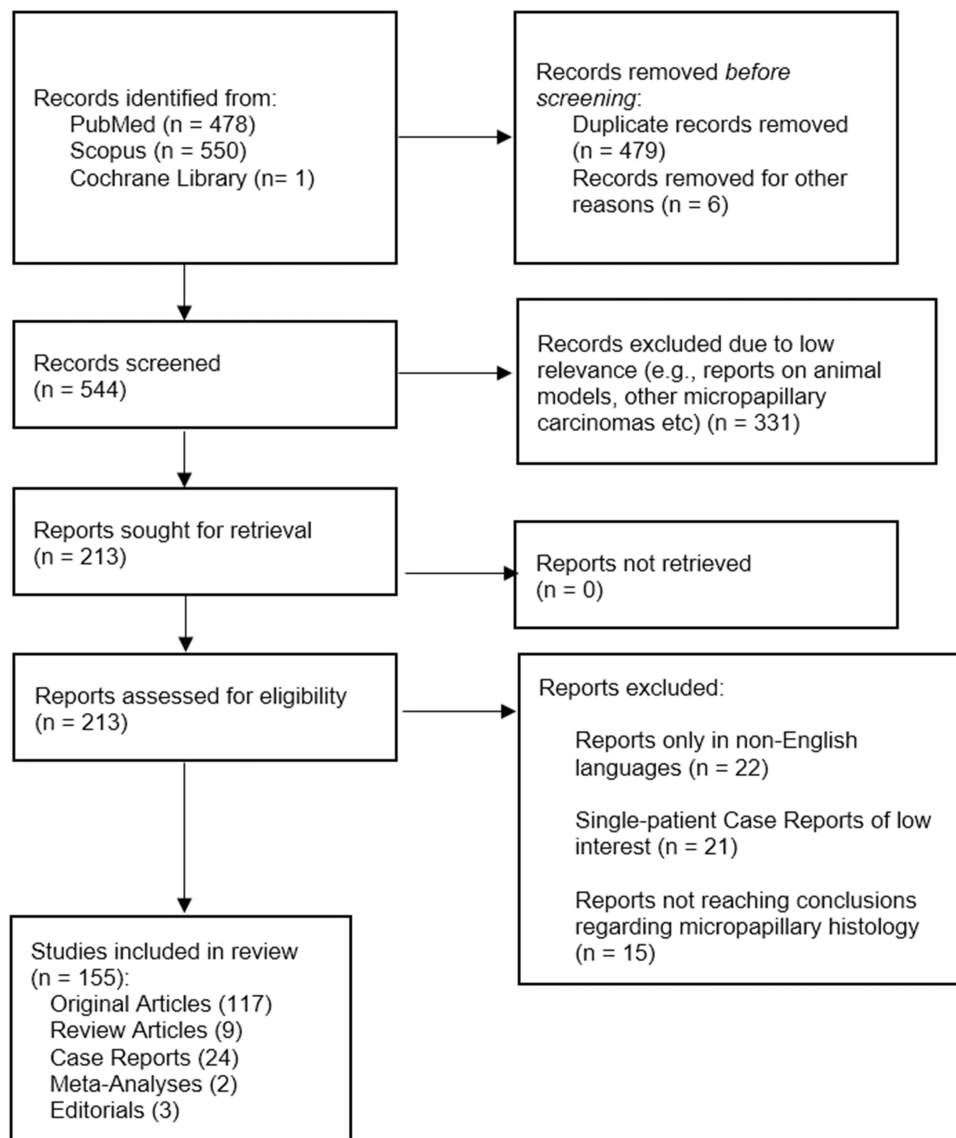

**Figure 2** Report selection flowchart.

(often clinically evident) involvement.<sup>13,15,22,30–40</sup> A recent study by Lewis et al,<sup>41</sup> published in 2019, used a sample of 2660 patients diagnosed with pure IMPC, one of the largest case series to date. The study demonstrated confirmed regional lymph node metastasis in 55.2% of the patients at the time of diagnosis, with other researchers such as Gokce et al reporting percentages up to 79.6%.<sup>33</sup> Risk factors associated with nodal involvement in IMPC include tumor size, ER negativity, and advanced age.<sup>42</sup>

To put things in perspective, a comparison between IMPC and Invasive Ductal Carcinoma (IDC) is often deemed appropriate, since IDC is undoubtedly the most studied type of breast carcinoma. A comparative study by Hashimi et al<sup>15</sup> showed that only 49.5% of the patients with IDC had any nodal involvement, and in fact N3 stage occurred in only 15.6% of the patients, as opposed to 33% in the IMPC group. Lymphovascular involvement has also been found to be more common among IMPC patients, as shown in a study by Tang et al,<sup>13</sup> with 14.7% versus only 0.1% in the IDC group, and a staggering 94.7% being reported by Gokce et al.<sup>33</sup> Both points are of great surgical significance, since radiologically, clinically or biopsy-proven positive lymph nodes have been an indication for more extensive surgery and axillary dissection.<sup>13,32</sup> It is indicative that Tang et al reported selection of partial mastectomy in 7.4% of the IDC group, as opposed to 3.0% of the IMPC

**Table I** Data on Tumor Size, Tumor Grade, Nodal Status and LVI from Included Studies

Study	Study Type	Tumor Size in IMPC Patients	Histological Tumor Grade in IMPC Patients	Nodal Status of IMPC Patients	LVI Status of IMPC Patients	Comparison with Other Histological Subtypes
Stranix et al (2015) <sup>4</sup>	Literature Review	–	–	LN positivity in 71.2% (1267/1280 patients)	LVI observed in 73.7% (638/866 patients)	–
Vingiani et al (2013) <sup>6</sup>	Case–Control Study	T3-T4 in 12.2% of the patients	Grade III in 32.7% of the patients	LN positivity in 69.4% of the patients	LVI observed in 61.2% of the patients	Tumor size, nodal positivity and LVI rates was higher in IMPC patients compared to IDC patients (5.3%, 47.3% and 61.2%, respectively)
Tang et al (2017) <sup>13</sup>	Case–Control Study	T3-T4 in 9.2% of the patients	–	LN positivity in 64.9% of the patients	LVI observed in 14.7% of the patients	Nodal positivity and LVI differed significantly in IMPC patients compared to IDC patients (46.8% and 0.1%, respectively) No difference in tumor size
Cui et al (2014) <sup>14</sup>	Case Series Study	–	–	LN positivity in 80% of the patients	LVI observed in 44% of the patients	–
Hashmi et al (2018) <sup>15</sup>	Case–Control Study	T3 in 11.1% of the patients	Grade III in 26.7% of the patients	LN positivity in 55.6% of the patients	LVI observed in 77.8% of the patients	LVI differed significantly in IMPC patients compared to IDC patients (24.8%) No difference in tumor size, tumor grade or nodal invasion
Pettinato et al (2002) <sup>16</sup>	Case Series Study	–	–	LN positivity in 90% of the patients	LVI in 72% of the patients	–
Chen et al (2017) <sup>23</sup>	Case–Control Study	T3-T4 in 10.2% of the patients	Grade III in 22.6% of the patients	LN positivity in 51.3% of the patients	–	No observed difference in tumor size, grade or LN positivity when compared with IMPC patients
Yu et al (2015) <sup>28</sup>	Case–Control Study	T3 in 5.2% of the patients	Grade III in 40.1% of the patients	LN positivity in 69.3% of the patients	LVI in 61.8% of the patients	LVI differed significantly in IMPC patients compared to IDC patients (43.4%) No difference in tumor size, tumor grade or nodal invasion
Zekioglu et al (2004) <sup>30</sup>	Case–Control Study	–	Grade III in 82% of the patients	LN positivity in 69% of the patients	LVI in 75.5% of the patients	Tumor grade, nodal positivity and LVI differed were significantly higher in IMPC compared to IDC patients.
Chen et al (2014) <sup>32</sup>	Case–Control Study	T3-T4 in 10% of the patients	Grade III in 40% of the patients	LN positivity in 52% of the patients	–	Tumor size, tumor grade and LN positivity were significantly higher in IMPC compared to IDC patients.
Gokce et al (2013) <sup>33</sup>	Case–Control Study	–	Grade III in 40.8% of the patients	LN positivity in 59.3% of the patients	LVI in 94.7% of the patients	Nodal positivity and LVI were seen significantly more frequently in IMPC patients than IDC patients
Akdeniz et al (2020) <sup>38</sup>	Case Series Study	T3-T4 in 33.3% of the patients	–	LN positivity in 79.2% of the patients	–	–
Lewis et al (2019) <sup>41</sup>	Case Series Study	–	Grade III in 34.7% of the patients	–	–	–
Ye et al (2018) <sup>42</sup>	Case Series Study	–	Grade III in 37.17% of the patients	LN positivity in 50.46% of the patients	–	–

(Continued)

Table I (Continued).

Study	Study Type	Tumor Size in IMPC Patients	Histological Tumor Grade in IMPC Patients	Nodal Status of IMPC Patients	LVI Status of IMPC Patients	Comparison with Other Histological Subtypes
Paterakos et al (1999) <sup>43</sup>	Case-Control Study	–	–	LN positivity in 94% of the patients	–	Nodal positivity and number of infiltrated lymph nodes were higher in IMPC patients compared to IDC patients.
Hao et al (2019) <sup>44</sup>	Case-Control Study	T3-T4 in 59% of the patients	–	LN positivity in 69.1% of the patients	LVI in 71.3% of the patients	No difference in nodal positivity and LVI after matching, for IMPC patients and IDC patients
De La Cruz et al (2004) <sup>46</sup>	Case-Control Study	–	Grade III in 81.3% of the patients	LN positivity in 92.9% of the patients	–	Higher grade tumors and LN positivity were higher in IMPC compared to IDC patients
Chen et al (2013) <sup>47</sup>	Case Series Study	T3-T4 in 12% of the patients	Grade III in 38% of the patients	LN positivity in 53% of the patients	–	–
Kaya et al (2018) <sup>48</sup>	Case Series Study	T3-T4 in 5.3% of the patients	Grade III in 42.1% of the patients	LN positivity in 68% of the patients	LVI in 84.2% of the patients	Nodal positivity and LVI were higher in tumors with >75% micropapillary component
Walsh et al (2001) <sup>52</sup>	Case Series Study	T3 in 7.5% of the patients	Grade III in 67.5% of the patients	LN positivity in 72.3% of the patients	LVI in 62.5% of the patients	–
Kim et al (2020) <sup>58</sup>	Case-Control Study	T3-T4 in 11% of the patients	Grade III in 34% of the patients	LN positivity in 67.4% of the patients	LVI in 67.2% of the patients	Tumor size, nodal positivity, LVI and grade were higher in IMPC patients compared to IDC patients
Lee et al (2011) <sup>98</sup>	Case Series Study	T3-T4 in 43% of the patients	Grade III in 55% of the patients	–	–	–
Guan et al (2020) <sup>101</sup>	Case-Control Study	T3-T4 in 1.5% of the patients	–	LN positivity in 60.8% of the patients	LVI in 78.9% of the patients	Nodal positivity and LVI were significantly higher in tumors with IMPC component, compared to DCIS component
Kim et al (2005) <sup>102</sup>	Case-Control Study	T3-T4 in 18.4% of the patients	Grade III in 44.7% of the patients	LN positivity in 78.9% of the patients	LVI in 60.5% of the patients	–
Collins et al (2017) <sup>108</sup>	Case Series Study	T3-T4 in 21% of the patients	Grade III in 21% of the patients	LN positivity in 42.8% of the patients	LVI in 21.4% of the patients	–
Yoon et al (2019) <sup>124</sup>	Case-Control Study	–	Grade III in 37.7% of the patients	LN positivity in 63.6% of the patients	LVI in 52% of the patients	After propensity matching, nodal status, Histological grade, and LVI rates did not differ between IMPC and IDC patients
Kim et al (2010) <sup>128</sup>	Case-Control Study	T3 in 8.3% of the patients	Grade III in 41% of the patients	LN positivity in 70.5% of the patients	LVI in 75.4% of the patients	Nodal positivity, histological grade and LVI were significantly higher in tumors with IMPC component, compared to DCIS component
Chen et al (2018) <sup>143</sup>	Case-Control Study	T3 in 22.1% of the patients	–	LN positivity in 72.6% of the patients	LVI in 51.65% of the patients	Tumor size, nodal positivity and LVI rates were higher in IMPC patients compared to TN-IDC patients

(Continued)

Table I (Continued).

Study	Study Type	Tumor Size in IMPC Patients	Histological Tumor Grade in IMPC Patients	Nodal Status of IMPC Patients	LVI Status of IMPC Patients	Comparison with Other Histological Subtypes
Li et al (2019) <sup>144</sup>	Case–Control Study	T3-T4 in 11.79% of the patients	Grade III in 62.71% of the patients	LN positivity in 51.5% of the patients	–	Tumor size and nodal positivity rates were higher compared to IDC patients
Li et al (2016) <sup>147</sup>	Case–Control Study	T3-T4 in 24.2% of the patients	–	LN positivity in 79.8% of the patients	LVI in 18.2% of the patients	Nodal positivity and LVI rates were higher in IMPC than IDC patients
Lewis et al (2019) <sup>148</sup>	Case Series Study	T3-T4 in 8% of the patients	Grade III in 36.5% of the patients	LN positivity in 53.3% of the patients	–	–
Liu et al (2014) <sup>149</sup>	Case–Control Study	T3 in 5.88% of the patients	Grade III in 49.02% of the patients	LN positivity in 69.6% of the patients	LVI in 52.94% of the patients	LVI rates were higher compared to IDC patients
Liu et al (2015) <sup>151</sup>	Case–Control Study	–	Grade III in 16.4% of the patients	LN positivity in 80.8% of the patients	LVI in 82.9% of the patients	Histological grade, nodal positivity, and LVI rates were higher compared to the mucinous carcinoma group
Kuroda et al (2004) <sup>153</sup>	Case Series Study	T3-T4 in 33.3% of the patients	–	LN positivity in 66.6% of the patients	LVI in 88.8% of the patients	–
Shi et al (2014) <sup>154</sup>	Case–Control Study	T3-T4 in 9.6% of the patients	–	LN positivity in 73.4% of the patients	LVI in 75.4% of the patients	Tumor size, nodal positivity and LVI rates were higher in IMPC patients compared to IDC patients
Meng et al (2021) <sup>155</sup>	Case Series Study	T3-T4 in 6.96% of the patients	Grade III in 14.95% of the patients	LN positivity in 30.4% of the patients	LVI in 42.27% of the patients	–

group.<sup>13</sup> A previous study by Paterakos et al<sup>43</sup> showcased not only lymphovascular involvement in 95% of the patients but also a relation with higher-grade tumors at presentation and higher scores on the mitotic index.

Tumor size at diagnosis has also been a much-discussed issue regarding IMPC. Hao et al compared the percentage of tumors larger than 5cm at the time of diagnosis, reporting 4.3% in IMPC and 3% in IDC.<sup>44</sup> Ye et al demonstrated that IMPC presented at a higher stage tumor at diagnosis also attributed to a larger size, in a meta-analysis.<sup>45</sup> It is worth noting that the reported difference in mean tumor size can be attributed to the rapid growth patterns of IMPC, as well as its insidious presentation, leading to larger tumors being diagnosed more often.<sup>38,46</sup> However, more basic research on the underlying molecular biology of IMPC is needed. Another point of concern is the lack of specific guidelines regarding the percentage of micropapillary element required to report a tumor as partially or purely micropapillary. This leads to a lack of systematic sample classification and comparison.<sup>13,32,47,48</sup>

**Table 2** Data on Hormone Receptor and HER-2 Status of IMPC Patients from Included Studies

Study	Study Type	HR Status of IMPC Tumors	PR Status of IMPC Tumors	HER-2 Status of IMPC Tumors	Comparison with Other Histological Subtypes
Stranix et al (2015) <sup>4</sup>	Literature Review	Positive in 73.4% of the patients	Positive in 62.5% of the patients	Positive in 40.5% of the patients	–
Vingiani et al (2013) <sup>6</sup>	Case–Control Study	Positive in 87.8% of the patients	Positive in 69.4% of the patients	Positive in 18.4% of the patients	No observed differences compared to IDC patients.
Tang et al (2017) <sup>13</sup>	Case–Control Study	Positive in 83.5% of the patients	Positive in 78.2% of the patients	Positive in 34% of the patients	HR, PR and HER-2 positivity was observed more frequently in IMPC patients compared to IDC patients.
Cui et al (2014) <sup>14</sup>	Clinicopathological Study	Positive in 88% of the patients	Positive in 64% of the patients	Positive in 84% of the patients	–
Hashmi et al (2018) <sup>15</sup>	Case–Control Study	Positive in 86.7% of the patients	Positive in 73.3% of the patients	Positive in 60% of the patients	HR and PR positivity were seen more frequently in IMPC, compared to IDC patients
Pettinato et al (2002) <sup>16</sup>	Case Series Study	Positive in 36% of the patients	Positive in 27% of the patients	Positive in 72% of the patients	–
Yu et al (2015) <sup>28</sup>	Case–Control Study	Positive in 66.3% of the patients	Positive in 66.3% of the patients	Positive in 28.8% of the patients	HER2 positivity was observed more frequently in IMPC patients compared to IDC patients
Zekioglou et al (2004) <sup>30</sup>	Case–Control Study	Positive in 68% of the patients	Positive in 61% of the patients	Positive in 54% of the patients	HR and PR positivity were seen more frequently in IMPC compared to IDC patients
Chen et al (2014) <sup>32</sup>	Case–Control Study	Positive in 84.1% of the patients	Positive in 70.2% of the patients	–	HR and PR positivity were seen more frequently in IMPC compared to IDC patients
Gokce et al (2013) <sup>33</sup>	Case–Control Study	Positive in 70.3% of the patients	Positive in 77.3% of the patients	Positive in 52.5% of the patients	No observed differences compared to IDC patients
Akdeniz et al (2020) <sup>38</sup>	Case Series Study	Positive in 66.7% of the patients	Positive in 66.7% of the patients	Positive in 45.8% of the patients	–
Ye et al (2018) <sup>42</sup>	Case Series Study	Positive in 89.48% of the patients	Positive in 77.83% of the patients	Positive in 12.15% of the patients	–
Paterakos et al (1999) <sup>43</sup>	Case–Control Study	Positive in 61% of the patients	–	Positive in 77% of the patients	HER2 positivity was observed more frequently in IMPC patients compared to IDC patients
Hao et al (2019) <sup>44</sup>	Case–Control Study	Positive in 84.3% of the patients	Positive in 84.3% of the patients	Positive in 33% of the patients	No observed differences compared to IDC patients.
De La Cruz et al (2004) <sup>46</sup>	Case–Control Study	Positive in 50% of the patients	Positive in 31.2% of the patients	Positive in 50% of the patients	HR, PR and HER-2 positivity were seen more frequently in IMPC compared to IDC patients
Chen et al (2013) <sup>47</sup>	Case Series Study	Positive in 85% of the patients	Positive in 70% of the patients	–	–

(Continued)

Table 2 (Continued).

Study	Study Type	HR Status of IMPC Tumors	PR Status of IMPC Tumors	HER-2 Status of IMPC Tumors	Comparison with Other Histological Subtypes
Kuroda et al (2004) <sup>51</sup>	Case–Control Study	Positive in 70.3% of the patients	Positive in 55.5% of the patients	Positive in 25.9% of the patients	No observed differences compared to IDC patients
Walsh et al (2001) <sup>52</sup>	Case Series Study	Positive in 90.6% of the patients	Positive in 70.3% of the patients	–	–
Kim et al (2020) <sup>58</sup>	Case–Control Study	Positive in 75.8% of the patients	Positive in 63.2% of the patients	Positive in 33.3% of the patients	HR, PR and HER-2 positivity were seen more frequently in IMPC compared to IDC patients
Perron et al (2021) <sup>62</sup>	Case Series Study	Positive in 94% of the patients	Positive in 80.5% of the patients	Positive in 22.5% of the patients	–
Lee et al (2011) <sup>98</sup>	Case Series Study	Positive in 83% of the patients	Positive in 67% of the patients	Positive in 7% of the patients	–
Guan et al (2020) <sup>101</sup>	Case–Control Study	Positive in 82.3% of the patients	Positive in 56.2% of the patients	Positive in 30% of the patients	HR and HER2 positivity were seen more frequently in IMPC patients, compared to IDC patients. PR positivity was more frequent in IDC patients
Kim et al (2005) <sup>102</sup>	Case–Control Study	Positive in 19.4% of the patients	Positive in 19.4% of the patients	Positive in 38.9% of the patients	No observed differences compared to non-IMPC patients
Collins et al (2017) <sup>108</sup>	Case Series Study	Positive in 100% of the patients	Positive in 85.7% of the patients	Positive in 14.2% of the patients	–
Yoon et al (2019) <sup>124</sup>	Case–Control Study	Positive in 79.2% of the patients	Positive in 60.7% of the patients	Positive in 38% of the patients	After propensity score matching, HER-2 positivity was significantly higher in IMPC patients compared to IDC patients. No observed difference in ER or PR positivity
Kim et al (2010) <sup>140</sup>	Case–Control Study	Positive in 77% of the patients	Positive in 73.8% of the patients	Positive in 39.3% of the patients	No observed difference between IMPC and IDC patients
Chen et al (2018) <sup>143</sup>	Case–Control Study	Positive in 83.2% of the patients	Positive in 74.7% of the patients	Positive in 21.1% of the patients	–
Li et al (2019) <sup>144</sup>	Case–Control Study	Positive in 88.69% of the patients	Positive in 78.75% of the patients	–	ER and PR positivity rates were higher in IMPC patients, compared to IDC patients
Li et al (2016) <sup>147</sup>	Case–Control Study	Positive in 81.8% of the patients	Positive in 75.8% of the patients	Positive in 18.8% of the patients	ER positivity rates were significantly higher compared to IDC patients
Lewis et al (2019) <sup>148</sup>	Case Series Study	Positive in 87.5% of the patients	Positive in 79.4% of the patients	Positive in 14.9% of the patients	–
Liu et al (2014) <sup>149</sup>	Case–Control Study	Positive in 84.31% of the patients	Positive in 72.5% of the patients	Positive in 15.69% of the patients	ER positivity rates were significantly higher compared to IDC patients
Liu et al (2015) <sup>151</sup>	Case–Control Study	Positive in 83.3% of the patients	Positive in 74% of the patients	Positive in 28.8% of the patients	HR, PR and HER-2 positivity were seen more frequently in tumors with micropapillary histology, compared to pure mucinous histology

(Continued)

**Table 2** (Continued).

Study	Study Type	HR Status of IMPC Tumors	PR Status of IMPC Tumors	HER-2 Status of IMPC Tumors	Comparison with Other Histological Subtypes
Shi et al (2014) <sup>154</sup>	Case-Control Study	Positive in 85.1% of the patients	Positive in 78.2% of the patients	Positive in 29.9% of the patients	ER and PR positivity rates were higher in IMPC patients compared to IDC patients
Meng et al (2021) <sup>155</sup>	Case Series Study	Positive in 78.09% of the patients	Positive in 65.46% of the patients	Positive in 33.99% of the patients	–

## Pathology – HR and HER2

Molecular testing has provided an insight on the correlations of the hormonal status and clinical presentation, treatment, and prognosis of IMPC patients. Authors report higher percentages of estrogen receptor (ER) and progesterone receptor (PgR) positive tumors when comparing IMPC with IDC.<sup>1,3,14,49–52</sup> Collected data on the hormonal status of IMPC tumors, and relevant comparisons from included studies can be found in Table 2. Positive ER staining has been commented upon as positively associated with survival duration in a large series of IMPC patients.<sup>49,52,53</sup> A large study by Cui et al<sup>14</sup> reported 88% ER positivity and 64% PgR positivity when studying IMPC specimens. A study conducted by Lewis et al, including 865 cases, has reported that the IMPC tumors are characterized as Luminal A in 75.3% of the instances, Luminal B in 14.8%, HER2-enriched in 4.7%, and Triple Negative in 5.2%.<sup>41</sup> However, most studies have found that micropapillary carcinomas tend to be in the Luminal B category when genomic sequencing is used instead of staining alone.<sup>54–56</sup> While the incidence of the triple-negative classification seems to be lower in IMPC, it is associated with higher-grade tumors, higher disease stage at diagnosis, and an increase in total mastectomies performed.<sup>7,15,44,57–59</sup>

Overall, in terms of surveillance, hormonal positivity and HER2-positive staining are reported to be higher in IMPC than IBC.<sup>55,60</sup> However, no difference in survival rates is reported between HER2-positive and HER2-negative groups. According to the authors,<sup>14,28,41,49,61,62</sup> this is largely attributed to the latest HER2 targeting biological therapeutic regimens added to systemic therapy. A noteworthy study, run by Perron et al, provided insight into the expression of HER2 in IMPC. In particular, it is suggested that due to the tumor's peculiar histological arrays, the interpretation of HER2 staining in IMPC should be updated from the previously known ASCO/CAP recommendations.<sup>62</sup> The authors mention that HER2 expression in IMPC by immunohistochemistry (IHC) ranges from 12.5% to 95%, possibly a result of scoring variability before the 2007/2013 guidelines.<sup>54</sup> Furthermore, they analysed 1684 IMPC cases by IHC alone and found 11.6% to be positive (3+) and 29.4% to be equivocal (2+). Analysis of further 1272 IMPC cases by in situ hybridization (ISH) alone showed 20.4% of the cases were HER2-amplified and 7.4% were equivocal. Upon dual analysis of 411 cases by both IHC and ISH, 4.4% of the cases were found to be positive (3+) by IHC and of these, 83.3% were HER2-amplified. Interestingly, they showed that 43% of IMPCs with a HER2 staining score of 1+ were found to be HER2-amplified by ISH.<sup>54</sup> They also claim that the morphology of the tumor seems to exclude the luminal side of the cells from staining. Therefore, they suggest lowering the “1+” categorization to tumor staining described as “weak to moderate but incomplete”. In fact, further testing of equivocal staining seemed to yield HER2 positivity in 35% of the specimens, indicating that a more inclusive definition would benefit many IMPC patients by encompassing them in HER2 targeted treatment, a finding also reported by more research groups.<sup>54</sup>

## Lymphovascular Tropism

With the emergence of readily available methods of genomic and molecular analysis, a pathogenetic mechanism to explain the increased incidence of vascular, lymphovascular, and lymph node involvement has been proposed. As

discussed earlier, IMPC cases appear with higher percentages of nodal involvement<sup>15</sup> and lymphovascular involvement was detected in 14.7% to as high as 94.7% of the IMPC cases, compared to IDC cases.<sup>13,33</sup>

Recent studies have shown an overexpression of metalloproteinases and adherence molecules,<sup>6,15,46,50,63–65</sup> as well as several cytotoxic molecules, namely TNF- $\alpha$ , TNF receptor II, E-cadherin, kindlin-2, integrin $\beta$ 1, plakoglobin and  $\beta$ -catenin overexpression, occurring within pure IMPC cancer cells.<sup>50,51,66–70</sup> Interleukin 1- $\beta$  is associated with high microvascular density in IMPC tumors, as well as nodal metastases.<sup>71</sup> N-cadherin, an adhesive protein, was also upregulated in IMPC cells when compared to non-IMPC cells.<sup>72</sup> Well-known tumor chemotaxis factors SDF-1/CXCR4 also facilitate nodal invasion in IMPC.<sup>73</sup> The findings mentioned above are indicative of the tumor cell's ability to separate from neighboring cells, and invade the vascular and lymphatic systems, exhibiting a certain tropism towards lymphatic metastasis.<sup>15,50,74,75</sup>

The upregulation of glucose transporters has also been observed in a small number of patients, with significant differences in genomic expression when compared to non-IMPC tumors.<sup>76</sup> The authors hypothesized that the apparent increase in GLUT-1 transporters with the simultaneous expression of hypoxia-inducible transcription factors is another process that enables IMPC cells to adapt, survive, and metastasize more than their non-IMPC counterparts.<sup>77</sup>

Another molecular-based study target that can give additional insights in the lymphovascular tropism of the tumors has been the observed predominance of CD44-positive and CD24-negative phenotype on IMPC cells. Alterations in the expression of these two molecules are partially responsible for certain stem cell properties that tumor cells exhibit (self-renewal, survivability, proliferation, lack of apoptosis). Among them, CD24 loss was associated with tumor spread and invasion.<sup>78,79</sup> Indeed, a study by Li et al demonstrated a higher percentile presence of such cells, in comparison to IDC tumors, namely 48.5% versus 31.9%.<sup>78</sup> CD44 loss was also found to be significantly higher in IMPC tumors when compared to NST tumors and was also associated with lymph node metastasis in IMPC patients as well.<sup>69,80</sup> CD146 expression is also positively correlated with high microvascular density and was found to be more significant in IMPC rather than NST tumors.<sup>81</sup> These findings serve as a plausible explanation of the IMPC invasive lymphotropic properties. A recent study by Kramer et al showed that IMPC tumor cells were in a highly epithelial state and did not use the EMT pathway, but rather form cell clusters during invasion and metastasis.<sup>82</sup>

The utilization of deep mRNA sequencing has also demonstrated at least 45 different miRNAs thought to be involved in IMPC development,<sup>83</sup> and karyotype studies have also shown certain reproducible aberrations, such as gain of chromosomes 1q,8q,17q,20q and loss of chromosomes 1p,8p,13q,16q,20q, involved in the depolarization of IMPC cells.<sup>3,84–86</sup> Among them, alterations in chromosome 8 seem to affect known malignancy-associated genes and could be one of the causes for the tumor's invasive behavior.<sup>87</sup> Other common genetic variations encountered specifically in IMPC include *ESR1*, *KDR*, *ARID1B*, *ATR* genes.<sup>88,89</sup> Loss of *LTZS1* expression is associated with IMPC development and nodal infiltration.<sup>90</sup>

## The Role of Micropapillary Element or Micropapillary DCIS

A much-discussed topic in the study of IMPC is the significance and impact of micropapillary DCIS, or micropapillary foci, encountered within breast cancer tumors. Presence of micropapillary DCIS was associated with significantly larger tumor size and higher grade,<sup>91,92</sup> as well as lymphatic invasion with nodal metastases.<sup>93,94</sup> Recurrence rates, when micropapillary DCIS alone is present, also seem to be elevated,<sup>91</sup> with a study reporting 29% versus 8% when compared to patients with non-micropapillary DCIS histology.<sup>91</sup> All this is thought to be the result of higher histological grade tumors having a distinctly aggressive *comedo* necrosis<sup>96</sup> and micro-invasion profile, thus explaining the local and locoregional recurrence of disease despite treatment.<sup>43,91,97</sup> Another characteristic of micropapillary DCIS is the presentation as a large, multifocal, and often under-diagnosed breast tumor, as reported by a study from MD Anderson Cancer Centre.<sup>98</sup> Literature indicates unfavorable recurrence profiles whenever such DCIS histology was present. In fact, even incomplete “inside-out” histological patterns, even without being characterized as micropapillary, are associated with LVI, nodal invasion, poorer survival, and larger tumor size when found in NST carcinomas.<sup>99,100</sup>

Micropapillary DCIS within NST tumors also differs when compared to non-otherwise specified DCIS within NST tumors. Higher incidence of vascular invasion, increased stage at diagnosis, high recurrence rates and increased lymph node infiltration are all well documented.<sup>101</sup>

A relatively common histological combination is that of mucinous breast carcinoma with micropapillary DCIS.<sup>102–107</sup> Approximately 20% of all mucinous carcinomas are classified as “Mucinous Carcinoma with Micropapillary Features (MPMC)”.<sup>20,108,109</sup> MPMC demonstrates higher percentages of lymphovascular invasion and lymph node invasion than mucinous breast carcinoma, likely explained by the higher instances of metastasis-associated mutations in genes associated with the PI3K-Akt, mTOR, AMPK signaling pathways,<sup>20,110</sup> such as in *GATA3* (20%), *TP53* (20%) and *SF3B1* (20%).<sup>20</sup> Comparison with pure mucinous carcinomas has demonstrated lower frequency of HER2-positivity (20% for IMPC versus none of the mucinous carcinoma of breast<sup>111</sup>) and PR-negativity, lower nuclear grade and overall more aggressive biological behavior,<sup>111–115</sup> as well as worse prognosis.<sup>105–107</sup> Micropapillary mucinous carcinoma also shows evidence of being from the same lineage as pure IMPC, a finding that would explain their much-observed combination.<sup>116</sup>

## IMPC Imaging

The mammographic appearance of IMPC is thought to be often nonspecific, and most lesions are an irregular, spiculated high-density mass, with scattered microcalcification in about 66.7% of the cases, often resembling IDC or DCIS.<sup>117–121</sup> Micropapillary DCIS imaging in simple mammography often has a segmental or scattered microcalcification pattern.<sup>98,122,123</sup> In fact, microcalcification patterns in mammography have been associated with worse prognosis in IMPC.<sup>124</sup> Mammographic evaluation has a clear trend to underestimate the true disease size when IMPC is concerned.<sup>97,98,122</sup> False-negative rates in mammography evaluation have been reported as high as 12% for IMPC patients,<sup>125</sup> whereas patients with Invasive Lobular Carcinoma have false-negative rates higher than 14%,<sup>126</sup> and up to 19%.<sup>127</sup>

When utilizing the ultrasound (U/S), the lesions are mainly hypoechoic, and it has been reported that the use of U/S often misses the true depth of the IMPC tumor invasion.<sup>26,119</sup> A single hypoechoic lesion with irregular margins is the most encountered finding in U/S evaluation.<sup>117,122–129</sup> In one study, micropapillary DCIS evaluation with U/S yielded a false-negative rate of 47%, and in those that were identified, the true extent was underestimated in 81% of the cases.<sup>122</sup> Addition of shear wave elastography has been reported as helpful in better estimating IMPC tumors.<sup>130,131</sup> Axillary evaluation of IMPC patients often yields suspicious lymph nodes with cortical thickening, and authors report positivity rates of suspicious nodes in 69% of the patients.<sup>128</sup>

MRI study is the most helpful at IMPC distinction, with the lesions presenting as spiculated, irregular masses with characteristic rapid enhancement and delayed washout patterns.<sup>118,132</sup> Patterns of single or multiple irregular mass with rapid washout waveforms are the most well-recognized patterns of IMPC presentation in MRI.<sup>125,128</sup> Mass and non-mass enhancement have also been previously described, while not as frequently as a solitary enhancing mass presentation.<sup>91,119,122</sup> The probability of a non-mass enhancement of the lesion being found in MRI ranges from 16.7% to 38.9%.<sup>133</sup> The non-mass enhancement is attributed to local lymphovascular infiltration, a finding attributed to the lesion pathology. In literature, non-mass enhancement of IMPC has also been attributed to the presence of DCIS within the lesion, an observation that needs larger case series for validation.<sup>128,133</sup> Multifocal IMPC lesions are also better diagnosed and more accurately staged with MRI, compared to any other modality.<sup>43,91,98,122,125,128,133</sup> While MRI may be the best imaging modality for IMPC, there is still a percentage of lesions that will be missed, especially diffuse multifocal lesions with extensive DCIS or residual disease after PST.<sup>117,134</sup> An example of pre- and post-PST MRI imaging of micropapillary carcinoma can be seen in [Figure 3](#).

PET-CT scans are also utilized, showing FDG (fluorodeoxyglucose) uptake of the primary tumor, with high (FDG) uptake being a prognostic factor for worse outcomes regarding breast cancer.<sup>119,135</sup> As discussed earlier, IMPCs are characterized as Luminal A in 75.3% of the cases.<sup>41</sup> Recently, Akin et al investigated how accurately PET-CT scan and MRI could detect breast cancer subtypes in 55 tumors.<sup>136</sup> They found that although the SUVmax value from PET-CT scan was high for the Luminal A subtype, it was lower than the SUVmax value of the other breast cancer subtypes. PET-CT scan was better at identifying the molecular subtype of the breast cancer; however, MRI was superior at determining the tumor size, thus better for staging.



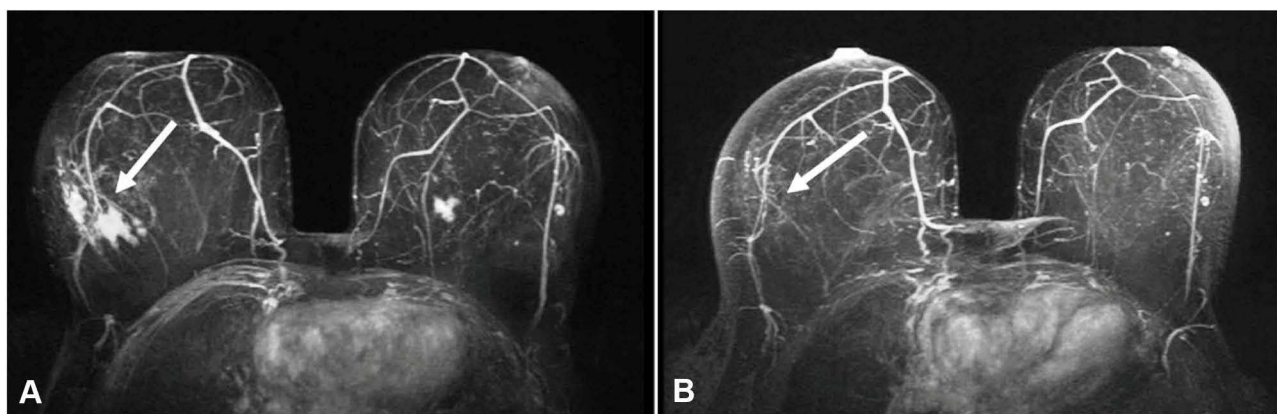

**Figure 3** (A) Preoperative and pre-treatment MRI image of IMPC. White arrow indicates the central mass of the lesion along with mass and non-mass enhancement. (B) MRI findings post-PST consistent with complete pathologic response. White arrow indicates local scarring in the mass area after PST. Although imaging indicated complete pathological response, residual disease was still found in the scarring area when examined under a microscope, and complete mastectomy was deemed appropriate.

## Treatment Options

Treatment of IMPC remains controversial, especially among breast surgeons. To begin with, there is a lack of guidelines regarding the impact of micropapillary element being present in several histological subtypes, as well as for the pure IMPC subtype itself. The well-known potency for lymphatic spread did influence surgical approaches in the past, since many authors report high percentages of axillary lymph node dissection (ALND) during surgery<sup>32,47</sup> without any current evidence showing a need for more radical axillary approaches.<sup>137</sup> While surgeons must strive for breast conserving therapy where possible,<sup>137,138</sup> the majority of IMPC case reports were treated with modified radical mastectomy, as shown in a 2017 study by Yu et al, with 99% of the IMPC patients undergoing modified radical, or total mastectomy. Until recently, authors suggested a more radical approach towards locoregional management, with some adding larger surgical margin recommendations,<sup>28</sup> and even locoregional radiation therapy to avoid extranodal recurrence. Indications for adjuvant and neoadjuvant treatment administration do not seem to be altered in IMPC, except for more cases being HER2 positive, and therefore candidates for biologically targeted treatment.<sup>62</sup> Mercogliano et al demonstrated a possible resistance to HER2-directed therapy in IMPC tumors by investigating the mucin 4 (MUC4) molecule.<sup>61</sup> Their study showed that MUC4 was overexpressed in IMPC tumors and had the ability to conceal the target epitope of trastuzumab, leading to treatment resistance and lower survival for IMPC patients (hazard ratio = 2.6,  $P = 0.0340$ ). It is recommended that physicians have a high degree of suspicion, to avoid underdiagnosis, and to be vigilant in the axillary evaluation of such patients.<sup>44,139</sup> To the best of our knowledge, the effect of adjuvant chemotherapy on survival or complete pathological response (CPR), or the role of the endocrine reaction in IMPCs has not been studied.

Newer developments in diagnostic markers and cancer therapy are currently being investigated for use in IMPC. One study evaluated the molecular profile of IMPC for potential response in immune-checkpoint inhibition treatments but showcased unfavorable status of the target ligands.<sup>140</sup>

Regarding the post-operative radiotherapy treatments (PORT), an informative study was published by Wu et al, studying 881 IMPC patients. The study uses a multivariate analysis of several patient factors and determined that both the surgical approach (mastectomy or breast conserving surgery) and the election to undergo PORT or not, did not alter the 5-year BCSS (breast cancer-specific survival) or OS (overall survival), which remained favorable for patients with IMPC. These results are also in line with older, smaller studies.<sup>141</sup>

## Prognosis of IMPC

The comparative prognosis of IMPC has been a long-standing debate among scientists. A summary of studies evaluating the prognosis of IMPC can be seen in [Table 3](#). However, recent studies and meta-analyses seem to suggest that there is no tangible difference in disease-free survival, recurrence-free survival, or overall prognosis.<sup>23,58,142–145</sup> One such meta-analysis, that utilizes a great number of previous prognostic comparative studies, is the one by Hao et al.<sup>44</sup> After a meticulous process of

balancing key characteristics of the two populations (age, lymph nodes, grade, stage), the analysis demonstrated no statistically significant difference in overall survival and disease-free survival between patients with IMPC and those with IDC. Additionally, they demonstrated that the micropapillary subtype did not carry any gravity as an independent prognostic factor. Favorable prognostic factors for patients with IMPC include receipt of radiation treatment, estrogen receptor positivity, age <65 years and <4 positive lymph nodes.<sup>147,148</sup> Lymphovascular invasion and negative ER status are among the most recognized negative predictors for IMPC.<sup>53</sup> Lymphatic vessel density and VEGF-C expression are associated with lymph node infiltration in IMPC.<sup>149</sup> It is worth mentioning that there are several older or with fewer patients comparative analyses,<sup>32,37,47,95,150–153</sup> such as the one of Wu et al,<sup>7</sup> or Yu et al<sup>28</sup> that demonstrated worse recurrence-free survival, despite being in accordance with similar disease-free survival rates. This was attributed to a higher incidence of lymph node recurrence in the IMPC group of patients.<sup>7,28</sup> Therefore, a question arose as to whether locoregional recurrence truly influenced the long-term overall survival of patients with IMPC. A study by Chen et al, also notes that it might be useful to compare overall survival in patient groups with similar nodal involvement and it demonstrated better breast cancer-specific survival as well as overall survival rates in the IMPC group of patients when compared to IDC patients.<sup>15,23,142</sup> A recently published nomogram predicting the individual risk for locoregional recurrence, specific for micropapillary breast carcinoma, could be of use in risk-stratifying these patients.<sup>154</sup>

Several prognostic indicators are being studied for IMPC. In a recent study, sialyl Lewis<sup>X</sup> (sLex) and mucin 1 (MUC1) expression in tissue specimens were found to be significantly different in IMPC cells when compared to NOS carcinoma cells. Furthermore, high levels of sLex expression, when combined with low levels of MUC1 expression, were also found to be a reliable prognostic factor for IMPC, making these two molecules potential specialized markers or therapeutic targets.<sup>155,156</sup> Absence of caveolin-1 expression in stromal fibroblasts of IMPC is a candidate predictor for advanced axillary staging at diagnosis, as well as shortened progression-free survival.<sup>157</sup> GATA3 is another IMPC-specific marker that seems to be expressed in tumors with better prognosis lacking however large confirmatory studies.<sup>121,158</sup> P63 expression was also found to be significantly associated with high Ki-67 index in IMPC cases, indicating another possible aggression marker that needs further study.<sup>159</sup> Loss of ARID1A function was also noted to negatively correlate with disease-free survival (DFS) and 10-year overall survival (OS), especially in luminal B IMPC tumors.<sup>160</sup>

## Conclusion

In the past few years, the previously unknown effect of the presence of micropapillary histological elements or pure IMPC on breast cancer has been explored. Due to its rarity as an entity, and the resulting difficulty in patient accumulation, there are not many studies that have produced tangible and statistically significant conclusions regarding all aspects of IMPC.

Micropapillary carcinomas of the breast have a well-recognized lymphovascular tropism that leads to more patients presenting with clinically disease-positive lymph nodes. In fact, the underlying biology of micropapillary histological patterns is detrimental in the lymphatic tropism of tumors, even when they present as a percentage of the malignancy's histology or as foci of micropapillary DCIS. Basic research has revealed that there is a multitude of adherence molecules and chemotactic factors involved in the histology's tendency for lymphatic invasion. Future, translational research, perspectives of such findings could include the utilization of said molecules as treatment targets or prognostic predictors for IMPC patients.

This review highlights the importance of approaching a breast cancer patient in accordance with the personalized medicine principles and making prompt therapeutic decisions in an individualized fashion based on the current literature and taking into consideration all aspects of a patient's ailment. While no specific guidelines exist yet, it is made clear that micropapillary histology has an effect on treatment choices, and breast surgeons should be aware of the possible wider margin excision needed for this type of breast cancer. Further research is needed to confirm the role of chemotherapy and hormone agents, as well as resistance to trastuzumab. Imaging identification of micropapillary breast cancer is often underestimated regarding tumor invasion and size, and among the available options, breast MRI is the best one to perform. Recent research suggests that the – once thought – worse survival prognosis does not hold true; however, the alarming frequency of lymphovascular involvement and disease recurrence makes a more radical surgical approach more appropriate, for both the axillary and breast tumor burden.

**Table 3** Data on Local Recurrence, Distant Metastasis, and Survival from the Included Studies

Study	Study Type	Local Recurrence Rate of IMPC Patients	Rate of Distant Metastases of IMPC Patients	Survival of IMPC Patients	Comparison with Other Histological Subtypes.
Stranix et al (2015) <sup>4</sup>	Literature Review	6–80% of the patients (study-dependent)	1–49% of the patients	20–95% of the patients	–
Vingiani et al (2013) <sup>6</sup>	Case–Control Study	6.1% of the patients	8.2% of the patients	89.8% of the patients	Local recurrence rates and 10-year mortality were higher in IMPC patients compared to IDC patients. No observed difference in distant metastases
Wu et al (2017) <sup>7</sup>	Meta-Analysis	Locoregional relapse-free survival OR compared to IDC was 2.82	Distant metastasis-free survival OR compared to IDC was 0.95.	Overall survival OR compared to IDC was 0.90	IMPC patients have a higher incidence of locoregional relapse compared to IDC patients. Survival of IMPC and IDC patients did not differ.
Tang et al (2017) <sup>13</sup>	Case–Control Study	Locoregional recurrence in 4.2% of the IMPC patients	Distant metastasis in 8.2% of the IMPC patients	10-year Overall survival of 84.3% for IMPC patients	Regional and distant relapse-free survival was worse, compared to IDC patients
Cui et al (2014) <sup>14</sup>	Clinicopathological Study	Locoregional recurrence in 4% of the patients	Distant metastasis in 8% of the IMPC patients	92% of the patients with an average of 36.5 months of follow-up	–
Pettinato et al (2002) <sup>16</sup>	Case Series Study	Locoregional recurrence in 36% of the patients	Distant metastasis in 45% of the IMPC patients	55% of the patients with an average of 28 months of follow-up	–
Chen et al (2017) <sup>23</sup>	Case–Control Study	–	–	Overall survival HR compared to IDC was 0.67. Breast Cancer Specific Survival compared to IDC was 0.628.	Compared to IDC patients, IMPC patients had more favorable survival. IMPC histology was an independent prognostic factor for survival.
Yu et al (2015) <sup>28</sup>	Case–Control Study	Locoregional recurrence free	–	10-year Overall Survival of 92.4% of the IMPC patients. Survival HR compared to IDC was 2.56	Compared to IDC patients, IMPC patients had more favorable locoregional recurrence free survival. IMPC histology was an independent prognostic factor for survival.
Zekioglou et al (2004) <sup>30</sup>	Case–Control Study	Locoregional recurrence in 22.2% of the patients	Distant metastasis in 25% of the IMPC patients	72% of the patients with an average of 56.5 months of follow-up	–
Chen et al (2014) <sup>32</sup>	Case–Control Study	–	–	5-year DSS survival was 91.8% and OS was 82.9% of the patients on average	No difference was found in OS or DSS of IMPC patients compared to IDC patients
Gokce et al (2013) <sup>33</sup>	Case–Control Study	Locoregional recurrence in 6.9% of the patients	Distant metastasis in 23% of the IMPC patients	75.9% of the patients with an average of 64.7 months of follow-up	No difference was found in OS of IMPC patients compared to IDC patients
Hao et al (2019) <sup>44</sup>	Case–Control Study	Locoregional recurrence in 15.4% of the patients	Distant metastasis in 13.6% of the IMPC patients	85% of the patients with an average of 80 months of follow-up	No difference in OS or DFS between IMPC and IDC patients.

(Continued)

Table 3 (Continued).

Study	Study Type	Local Recurrence Rate of IMPC Patients	Rate of Distant Metastases of IMPC Patients	Survival of IMPC Patients	Comparison with Other Histological Subtypes.
Ye et al (2020) <sup>45</sup>	Meta-Analysis	Locoregional recurrence OR was 3.60 compared to IDC	–	Overall survival OR compared to IDC was 0.87	No difference in OS between IMPC and IDC patients. Higher locoregional recurrence rates of IMPC patients compared to IDC patients.
Chen et al (2013) <sup>47</sup>	Case Series Study	–	Distant metastasis in 4.1% of the IMPC patients	5-year DS survival was at 91.9% and OS at 83.8%	–
Kaya et al (2018) <sup>48</sup>	Case Series Study	Locoregional recurrence in 15.8% of the patients	Distant metastasis in 5.3% of the patients	95.7% of the patients with an average of 48.87 months of follow-up	No difference in recurrence rates or survival, between patients with low or high percentage of micropapillary pattern
Kim et al (2020) <sup>58</sup>	Case–Control Study	–	–	–	No difference in overall survival between IMPC and NST patients, in multivariate analysis
Guan et al (2020) <sup>101</sup>	Case–Control Study	Locoregional recurrence in 3.1% of the patients	Distant metastasis in 20% of the patients	HR for OS for patients with IMPC component was 1.677 when compared to IDC patients	Locoregional recurrence was lower for IMPC patients compared to IDC patients. OS was better for IMPC patients. Distant metastasis rates were higher for IMPC patients
Kim et al (2005) <sup>102</sup>	Case–Control Study	Locoregional recurrence in 10.5% of the patients	Distant metastasis in 34.2% of the patients	–	Locoregional recurrence and distant metastasis rates did not differ between IMPC and non-IMPC patients.
Yoon et al (2019) <sup>124</sup>	Case–Control Study	Local recurrence HR was 2.86 compared to IDC patients	Distant metastasis HR was 1.85 compared to IDC patients	HR for death in IMPC patients compared to IDC patients was 1.30	Local and distant recurrence rates were significantly higher in IMPC patients, compared to IDC patients. No observed difference in overall survival.
Kim et al (2010) <sup>139</sup>	Case–Control Study	Locoregional recurrence in 13.1% of the patients	–	–	No significant difference in recurrence rates between IMPC and IDC patients. IMPC histology was not independently associated with recurrence
Chen et al (2018) <sup>142</sup>	Case–Control Study	5-year Locoregional recurrence in 28.6% of the patients	5-year Distant metastasis in 20.2% of the patients	5-year OS 81.9% for IMPC patients	Locoregional recurrence was associated with LN positivity, and was more frequent in IMPC patients. No difference in metastasis rates or OS, compared to TN-IDC patients.
Li et al (2019) <sup>143</sup>	Case–Control Study	–	–	3-year, 5-year and 10-year survival of 95.9%, 92.3% and 82.1% of the patients respectively	IMPC patients had better OS rates when compared to IDC patients, after propensity score matching

(Continued)

Table 3 (Continued).

Study	Study Type	Local Recurrence Rate of IMPC Patients	Rate of Distant Metastases of IMPC Patients	Survival of IMPC Patients	Comparison with Other Histological Subtypes.
Li et al (2016) <sup>146</sup>	Case–Control Study	Locoregional recurrence in 5.1% of the patients after a mean of 39 months of follow-up	Distant metastasis in 9.1% of the patients after a mean of 39 months of follow-up	97% of the patients after a mean of 39 months of follow-up	No observed difference in survival or recurrence rates, compared to IDC patients
Lewis et al (2019) <sup>147</sup>	Case Series Study	–	–	5-year OS of 87.5%	–
Liu et al (2015) <sup>150</sup>	Case–Control Study	Micropapillary features in histological examination had an HR for RFS of 21.23	–	Micropapillary features in histological examination had no effect on OS	Mucinous carcinoma with micropapillary features had worse RFS, but non-inferior OS compared to pure mucinous carcinoma
Kuroda et al (2004) <sup>152</sup>	Case Series Study	–	–	6-year OS of 41.2%	–
Shi et al (2014) <sup>153</sup>	Case–Control Study	5-year RFS of 67.1%	–	5-year BCSS of 75.9%	Recurrence and death rates were higher for IMPC patients compared to IDC patients
Meng et al (2021) <sup>154</sup>	Case Series Study	Locoregional recurrence in 18.5% of the patients after 59-month average follow-up	–	–	–

## Funding

This research did not receive any specific grant from funding agencies in the public, commercial, or not-for-profit sectors.

## Disclosure

The authors report no conflicts of interest for this work.

## References

- Fisher ER, Gregorio R, Redmond C, Dekker A, Fisher B. Pathologic findings from the national surgical adjuvant breast project (protocol no. 4). II. The significance of regional node histology other than sinus histiocytosis in invasive mammary cancer. *Am J Clin Pathol*. 1976;65:21–30. doi:10.1093/ajcp/65.1.21
- Invasive micropapillary carcinoma of the breast - PubMed. Available from: <https://pubmed.ncbi.nlm.nih.gov/8302807/>. Accessed May 16, 2021.
- Yang Y-L, Liu -B-B, Zhang X, Fu L. Invasive micropapillary carcinoma of the breast: an update. *Arch Pathol Lab Med*. 2016;140:799–805. doi:10.5858/arpa.2016-0040-RA
- Stranix JT, Kwa MJ, Shapiro RL, Speyer JL. Invasive micropapillary carcinoma of the male breast: case report and review of the literature. *Cancer Treat Commun*. 2015;3:44–49. doi:10.1016/j.ctrc.2014.12.001
- Tanaka Y, Morishima I, Kikuchi K. Invasive micropapillary carcinomas arising 42 years after augmentation mammoplasty: a case report and literature review. *World J Surg Oncol*. 2008;6:1–5. doi:10.1186/1477-7819-6-33
- Vingiani A, Maisonneuve P, Dell’Orto P, et al. The clinical relevance of micropapillary carcinoma of the breast: a case-control study. *Histopathology*. 2013;63:217–224. doi:10.1111/his.12147
- Wu Y, Zhang N, Yang Q. The prognosis of invasive micropapillary carcinoma compared with invasive ductal carcinoma in the breast: a meta-analysis. *BMC Cancer*. 2017;17:1–9. doi:10.1186/s12885-017-3855-7
- Coyle EA, Taj H, Comba I, Vasquez J, Zayat V. Invasive micropapillary carcinoma: a rare case of male breast cancer. *Cureus*. 2020;12:10–13. doi:10.7759/cureus.10571

9. Tsumimi T, Mori H, Harada T, Ikeda Y, Ohnishi H. Invasive micropapillary carcinoma of the breast in a male patient: report of a case. *Int J Surg Case Rep.* 2013;4:988–991. doi:10.1016/j.ijscr.2013.09.001
10. Dong C-G, Yang Y-P, Zhu Y-L. Invasive micropapillary carcinoma of male breast with neuroendocrine differentiation: report of a case. *Chin J Pathol.* 2011;40:704–706. doi:10.3760/cma.j.issn.0529-5807.2011.10.016
11. Marchiò C, Pietribiasi F, Castiglione R, Fusco N, Sapino A. “Giants in a microcosm”: multinucleated giant cells populating an invasive micropapillary carcinoma of the breast. *Int J Surg Pathol.* 2015;23:654–655. doi:10.1177/1066896915605616
12. Lui PCW, Lau PPL, Tse GMK, et al. Fine needle aspiration cytology of invasive micropapillary carcinoma of the breast. *Pathology.* 2007;39:401–405. doi:10.1080/00313020701444499
13. Tang S-L, Yang J-Q, Du Z-G, et al. Clinicopathologic study of invasive micropapillary carcinoma of the breast. *Oncotarget.* 2017;8:42455–42465. doi:10.18632/oncotarget.16405
14. Cui Z-Q, Feng J-H, Zhao Y-J. Clinicopathological features of invasive micropapillary carcinoma of the breast. *Oncol Lett.* 2015;9:1163–1166. doi:10.3892/ol.2014.2806
15. Hashmi AA, Ajjaz S, Mahboob R, et al. Clinicopathologic features of invasive metaplastic and micropapillary breast carcinoma: comparison with invasive ductal carcinoma of breast. *BMC Res Notes.* 2018;11:1–7. doi:10.1186/s13104-018-3623-z
16. Pettinato G, Pambuccian SE, Di Prisco B, Manivel JC. Fine needle aspiration cytology of invasive micropapillary (pseudopapillary) carcinoma of the breast: report of 11 cases with clinicopathologic findings. *Acta Cytol.* 2002;46:1088–1094. doi:10.1159/000327112
17. Ongürü O, Deveci S, Günhan O, Öngürü Ö, Deveci S, Günhan Ö. Cytological findings of invasive micropapillary carcinoma of the breast: a report of two cases. *Cytopathology.* 2002;13:160–163. doi:10.1046/j.1365-2303.2002.00390.x
18. Madakshira MG, Saikia UN. Neutrophilic emperipolesis in micropapillary carcinoma breast. *Breast J.* 2020;26:539–540. doi:10.1111/tbj.13563
19. Troxell ML. Reversed MUC1/EMA polarity in both mucinous and micropapillary breast carcinoma. *Hum Pathol.* 2014;45:432–434. doi:10.1016/j.humpath.2013.08.026
20. Sun P, Zhong Z, Lu Q, et al. Mucinous carcinoma with micropapillary features is morphologically, clinically and genetically distinct from pure mucinous carcinoma of breast. *Mod Pathol.* 2020;33:1945–1960. doi:10.1038/s41379-020-0554-8
21. Li YS, Kaneko M, Sakamoto DG, Takeshima Y, Inai K. The reversed apical pattern of MUC1 expression is characteristics of invasive micropapillary carcinoma of the breast. *Breast Cancer.* 2006;13:58–63. doi:10.2325/jbcs.13.58
22. Akiyoshi T, Nagaie T, Tokunaga M, et al. Invasive micropapillary carcinoma of the breast with minimal regional lymph node metastasis regardless of the huge size: report of a case. *Breast Cancer.* 2003;10:356–360. doi:10.1007/BF02967657
23. Chen H, Wu K, Wang M, Wang F, Zhang M, Zhang P. Invasive micropapillary carcinoma of the breast has a better long-term survival than invasive ductal carcinoma of the breast in spite of its aggressive clinical presentations: a comparison based on large population database and case–control analysis. *Cancer Med.* 2017;6:2775–2786. doi:10.1002/cam4.1227
24. Mayer AP, Greenberg ML. FNB diagnosis of breast carcinoma associated with HIV infection: a case report and review of HIV associated malignancy. *Pathology.* 1996;28:90–95. doi:10.1080/00313029600169623
25. Lai PC, Chiu TH, Huang YT. Overexpression of BDNF and TrkB in human. *Anticancer Res.* 2010;31:1265–1270.
26. Kamitani K, Kamitani T, Ono M, Toyoshima S, Mitsuyama S. Ultrasonographic findings of invasive micropapillary carcinoma of the breast: correlation between internal echogenicity and histological findings. *Breast Cancer.* 2012;19:349–352. doi:10.1007/s12282-011-0293-2
27. Fowler AM, Andersen J, Conway PD. Local recurrence of invasive micropapillary breast cancer after mammosite brachytherapy: a case report and literature review. *Clin Breast Cancer.* 2009;9:253–257. doi:10.3816/CBC.2009.n.043
28. Yu JI, Choi DH, Huh SJ, et al. Differences in prognostic factors and failure patterns between invasive micropapillary carcinoma and carcinoma with micropapillary component versus invasive Ductal carcinoma of the breast: retrospective multicenter case-control study (KROG 13-06). *Clin Breast Cancer.* 2015;15:353–361.e2. doi:10.1016/j.clbc.2015.01.008
29. Page MJ, McKenzie JE, Bossuyt PM, et al. The PRISMA 2020 statement: an updated guideline for reporting systematic reviews. *BMJ.* 2021;372. doi:10.1136/BMJ.N71
30. Zekioglu O, Erhan Y, Çiris M, Bayramoglu H, Özdemir N. Invasive micropapillary carcinoma of the breast: high incidence of lymph node metastasis with extranodal extension and its immunohistochemical profile compared with invasive ductal carcinoma. *Histopathology.* 2004;44:18–23. doi:10.1111/j.1365-2559.2004.01757.x
31. Nassar H. Carcinomas with micropapillary morphology: clinical significance and current concepts. *Adv Anat Pathol.* 2004;11:297–303. doi:10.1097/01.pap.0000138142.26882.fe
32. Chen AC, Paulino AC, Schwartz MR, et al. Population-based comparison of prognostic factors in invasive micropapillary and invasive ductal carcinoma of the breast. *Br J Cancer.* 2014;111:619–622. doi:10.1038/bjc.2014.301
33. Gokce H, Durak MG, Akin MM, et al. Invasive micropapillary carcinoma of the breast: a clinicopathologic study of 103 cases of an unusual and highly aggressive variant of breast carcinoma. *Breast J.* 2013;19:374–381. doi:10.1111/tbj.12128
34. Taketani K, Tokunaga E, Yamashita N, et al. A case of invasive micropapillary carcinoma of the breast involving extensive lymph node metastasis. *World J Surg Oncol.* 2014;12:1–6. doi:10.1186/1477-7819-12-84
35. Lezid Á, Rodríguez P. Carcinoma micropapilarinvasor, una variante agresiva de carcinoma de glándulamamaria. Revisión a propósito de 12 casos [Invasive micropapillary carcinoma, an aggressive variant of mammary gland carcinoma. Review of 12 cases]. *Patol Rev Latinoam.* 2008;46(3):215–221. Spanish.
36. Middleton LP, Tressera F, Sobel ME, et al. Infiltrating micropapillary carcinoma of the breast. *Mod Pathol.* 1999;12:499–504.
37. Moorman AM, Vink R, Rutgers EJT, Kouwenhoven EA. Incidence, clinical features, and outcomes of special types in breast cancer in a single institution population. *Breast J.* 2020;26:2163–2169. doi:10.1111/tbj.14069
38. Akdeniz N, Kaplan MA, Küçüköner M, et al. Rare breast cancer types: a study about characteristics, outcomes, and peculiarities. *J Oncol Sci.* 2020;6:164–172. doi:10.37047/jos.2020-78231
39. Kaygusuz EI, Cetiner H, Yavuz H. Clinico-pathological significance of extra-nodal spread in special types of breast cancer. *Cancer Biol Med.* 2014;11:116–122. doi:10.7497/j.issn.2095-3941.2014.02.006
40. Zheng L, Liu J-T, Wei L-J. Clinicopathological analysis of 104 cases of invasive micropapillary breast carcinoma. *J Pract Oncol.* 2010;25:184–187.

41. Lewis GD, Xing Y, Haque W, et al. The impact of molecular status on survival outcomes for invasive micropapillary carcinoma of the breast. *Breast J*. 2019;25:1171–1176. doi:10.1111/tbj.13432
42. Ye F-G, Xia C, Ma D, Lin P-Y, Hu X, Shao Z-M. Nomogram for predicting preoperative lymph node involvement in patients with invasive micropapillary carcinoma of breast: a SEER population-based study. *BMC Cancer*. 2018;18. doi:10.1186/s12885-018-4982-5
43. Paterakos M, Watkin WG, Edgerton SM, et al. Invasive micropapillary carcinoma of the breast: a prognostic study. *Hum Pathol*. 1999;30:1459–1463. doi:10.1016/S0046-8177(99)90168-5
44. Hao S, Zhao Y, Peng J, et al. Invasive micropapillary carcinoma of the breast had no difference in prognosis compared with invasive ductal carcinoma: a propensity-matched analysis. *Sci Rep*. 2019;9:1–8. doi:10.1038/s41598-018-36362-8
45. Ye F, Yu P, Li N, et al. Prognosis of invasive micropapillary carcinoma compared with invasive ductal carcinoma in breast: a meta-analysis of PSM studies. *Breast*. 2020;51:11–20. doi:10.1016/j.breast.2020.01.041
46. De La Cruz C, Moriya T, Endoh M, et al. Invasive micropapillary carcinoma of the breast: clinicopathological and immunohistochemical study. *Pathol Int*. 2004;54:90–96. doi:10.1111/j.1440-1827.2004.01590.x
47. Chen AC, Paulino AC, Schwartz MR, et al. Prognostic markers for invasive micropapillary carcinoma of the breast: a population-based analysis. *Clin Breast Cancer*. 2013;13:133–139. doi:10.1016/j.clbc.2012.10.001
48. Kaya C, Uçak R, Bozkurt E, et al. The impact of micropapillary component ratio on the prognosis of patients with invasive micropapillary breast carcinoma. *J Invest Surg*. 2020;33:31–39. doi:10.1080/08941939.2018.1474302
49. Luna-Moré S, Casquero S, Pérez-Mellado A, Rius F, Weil B, Gornemann I. Importance of estrogen receptors for the behavior of invasive micropapillary carcinoma of the breast. Review of 68 cases with follow-up of 45. *Pathol Res Pract*. 2000;196:35–39. doi:10.1016/S0344-0338(00)80019-9
50. Mahe E, Farag M, Boutross-Tadross O. Invasive micropapillary breast carcinoma: a retrospective study of classification by pathological parameters. *Malays J Pathol*. 2013;35:133–138.
51. Kuroda H, Sakamoto G, Ohnisi K, Itoyama S. Overexpression of her2/neu, estrogen and progesterone receptors in invasive micropapillary carcinoma of the breast. *Breast Cancer*. 2004;11:301–305. doi:10.1007/BF02984553
52. Walsh MM, Bleiweiss IJ. Invasive micropapillary carcinoma of the breast: eighty cases of an underrecognized entity. *Hum Pathol*. 2001;32:583–589. doi:10.1053/hupa.2001.24988
53. Li W, Han Y, Wang C, et al. Precise pathologic diagnosis and individualized treatment improve the outcomes of invasive micropapillary carcinoma of the breast: a 12-year prospective clinical study. *Mod Pathol*. 2018;31:956–964. doi:10.1038/s41379-018-0024-8
54. Stewart RL, Caron JE, Gulbahce EH, Factor RE, Geiersbach KB, Downs-Kelly E. HER2 immunohistochemical and fluorescence in situ hybridization discordances in invasive breast carcinoma with micropapillary features. *Mod Pathol*. 2017;30:1561–1566. doi:10.1038/modpathol.2017.65
55. Bandyopadhyay S, Bluth MH, Ali-Fehmi R. Breast carcinoma: updates in molecular profiling 2018. *Clin Lab Med*. 2018;38:401–420. doi:10.1016/j.cll.2018.02.006
56. Min SY, Jung E-J, Seol H, Park IA. Cancer subtypes of breast carcinoma with micropapillary and mucinous component based on immunohistochemical profile. *Korean J Pathol*. 2011;45:125–131. doi:10.4132/KoreanJPathol.2011.45.2.125
57. Nassar H, Wallis T, Andea A, Dey J, Adsay V, Visscher D. Clinicopathologic analysis of invasive micropapillary differentiation in breast carcinoma. *Mod Pathol*. 2001;14:836–841. doi:10.1038/modpathol.3880399
58. Kim J, Kim JY, Lee H-B, et al. Characteristics and prognosis of 17 special histologic subtypes of invasive breast cancers according to World Health Organization classification: comparative analysis to invasive carcinoma of no special type. *Breast Cancer Res Treat*. 2020;184:527–542. doi:10.1007/s10549-020-05861-6
59. Aggarwal G, Reid MD, Sharma S. Metaplastic variant of invasive micropapillary breast carcinoma: a unique triple negative phenotype. *Int J Surg Pathol*. 2012;20:488–493. doi:10.1177/1066896912436552
60. Varga Z, Zhao J, Öhlschlegel C, Odermatt B, Heitz PU. Preferential HER-2/neu overexpression and/or amplification in aggressive histological subtypes of invasive breast cancer. *Histopathology*. 2004;44:332–338. doi:10.1111/j.1365-2559.2004.01843.x
61. Mercogliano MF, Inurrigarro G, De Martino M, et al. Invasive micropapillary carcinoma of the breast overexpresses MUC4 and is associated with poor outcome to adjuvant trastuzumab in HER2-positive breast cancer. *BMC Cancer*. 2017;17:1–8. doi:10.1186/s12885-017-3897-x
62. Perron M, Wen HY, Hanna MG, Brogi E, Ross DS. HER2 immunohistochemistry in invasive micropapillary breast carcinoma: complete assessment of an incomplete pattern. *Arch Pathol Lab Med*. 2020. doi:10.5858/arpa.2020-0288-0a
63. Zhou S, Yang F, Bai Q, et al. Intense basolateral membrane staining indicates HER2 positivity in invasive micropapillary breast carcinoma. *Mod Pathol*. 2020;33:1275–1286. doi:10.1038/s41379-020-0461-z
64. Zouine S, Orfi Z, Kojok K, et al. Immunohistochemical and genetic exploration of incompatible A blood group antigen expression in invasive micropapillary breast carcinoma: a case report. *Curr Res Transl Med*. 2017;65:71–76. doi:10.1016/j.retram.2017.05.002
65. Lin Y, Duan Q, Yang Y, Zhu Y, Zhang J, Dong C. Immunohistochemistry of phosphatase and tensin homolog and metalloproteinase-9 in breast invasive micropapillary carcinoma. *Eur J Gynaecol Oncol*. 2019;40:380–383. doi:10.12892/ejgo4735.2019
66. Lü F, Zhang Y-Q, Guo X-J, Qian X-L, Li Y-Q, Fu L. Expression of integrin  $\beta 1$  and Kindlin-2 in invasive micropapillary carcinoma of the breast. *Chin J Cancer Prev Treat*. 2015;22:929–935.
67. Gong Y, Sun X, Wiley EL, Rao MS. Expression of cell adhesion molecules, CD44s and E-cadherin, in infiltrating micropapillary versus tubular carcinomas of the breast. *Breast Cancer Res Treat*. 2001;69:295.
68. Liu B, Zheng X, Meng F, et al. Overexpression of  $\beta 1$  integrin contributes to polarity reversal and a poor prognosis of breast invasive micropapillary carcinoma. *Oncotarget*. 2018;9:4338–4353. doi:10.18632/oncotarget.22774
69. Badyal RK, Bal A, Das A, Singh G. Invasive micropapillary carcinoma of the breast: immunophenotypic analysis and role of cell adhesion molecules (CD44 and E-Cadherin) in nodal metastasis. *Appl Immunohistochem Mol Morphol*. 2016;24:151–158. doi:10.1097/PAL.0000000000000167
70. Huang L, Ji H, Yin L, et al. High expression of plakoglobin promotes metastasis in invasive micropapillary carcinoma of the breast via tumor cluster formation. *J Cancer*. 2019;10:2800–2810. doi:10.7150/jca.31411
71. Cui L-F, Guo X-J, Wei J, et al. Significance of interleukin- $\beta$  expression and microvascular density in invasive micropapillary carcinoma of breast. *Chin J Pathol*. 2008;37:599–603.

72. Nagi C, Guttman M, Jaffer S, et al. N-cadherin expression in breast cancer: correlation with an aggressive histologic variant - Invasive micropapillary carcinoma. *Breast Cancer Res Treat.* 2005;94:225–235. doi:10.1007/s10549-005-7727-5
73. Liu F, Lang R, Wei J, et al. Increased expression of SDF-1/CXCR4 is associated with lymph node metastasis of invasive micropapillary carcinoma of the breast. *Histopathology.* 2009;54:741–750. doi:10.1111/j.1365-2559.2009.03289.x
74. Sun X, Gong Y, Wiley EL, Rao MS. Microvessel density is higher in invasive micropapillary carcinoma than in tubular carcinoma of the breast. *Breast Cancer Res Treat.* 2001;69:254.
75. Fan Y, Lang RG, Wang Y, Sun BC, Fu L. Relationship between expression of cell adhesion molecules and metastatic potential in invasive micropapillary carcinoma of breast. *Zhonghua Bing Li Xue Za Zhi.* 2004;33:308–311.
76. Nosaka K, Makishima K, Sakabe T, et al. Upregulation of glucose and amino acid transporters in micropapillary carcinoma. *Histol Histopathol.* 2019;34:1009–1014. doi:10.14670/HH-18-099
77. Doublier S, Belisario DC, Polimeni M, et al. HIF-1 activation induces doxorubicin resistance in MCF7 3-D spheroids via P-glycoprotein expression: a potential model of the chemo-resistance of invasive micropapillary carcinoma of the breast. *BMC Cancer.* 2012;12. doi:10.1186/1471-2407-12-4
78. Li W, Liu F, Lei T, et al. The clinicopathological significance of CD44+/CD24-/low and CD24+ tumor cells in invasive micropapillary carcinoma of the breast. *Pathol Res Pract.* 2010;206:828–834. doi:10.1016/j.prp.2010.09.008
79. Simonetti S, Terracciano L, Zlobec I, et al. Immunophenotyping analysis in invasive micropapillary carcinoma of the breast: role of CD24 and CD44 isoforms expression. *Breast.* 2012;21:165–170. doi:10.1016/j.breast.2011.09.004
80. Umeda T, Ishida M, Murata S, et al. Immunohistochemical analyses of CD44 variant isoforms in invasive micropapillary carcinoma of the breast: comparison with a concurrent conventional invasive carcinoma of no special type component. *Breast Cancer.* 2016;23:869–875. doi:10.1007/s12282-015-0653-4
81. Li W, Yang D, Wang S, et al. Increased expression of CD146 and microvessel density (MVD) in invasive micropapillary carcinoma of the breast: comparative study with invasive ductal carcinoma-not otherwise specified. *Pathol Res Pract.* 2011;207:739–746. doi:10.1016/j.prp.2011.09.009
82. Kramer Z, Kenessey I, Gángó A, Lendvai G, Kulka J, Tóké AM. Cell polarity and cell adhesion associated gene expression differences between invasive micropapillary and no special type breast carcinomas and their prognostic significance. *Sci Rep.* 2021;11(1):18484. doi:10.1038/s41598-021-97347-8
83. Li S, Yang C, Zhai L, et al. Deep sequencing reveals small RNA characterization of invasive micropapillary carcinomas of the breast. *Breast Cancer Res Treat.* 2012;136:77–87. doi:10.1007/s10549-012-2166-6
84. Le zhang YW, Zhang L, Xing H, et al. Invasive micropapillary carcinoma with cep17 monosomy of the bilateral breast: a rare case report and review of the literature. *Onco Targets Ther.* 2020;13:6425–6432. doi:10.2147/OTT.S251934
85. Gruel N, Benhamo V, Bhalshankar J, et al. Polarity gene alterations in pure invasive micropapillary carcinomas of the breast. *Breast Cancer Res.* 2014;16. doi:10.1186/bcr3653
86. Denisov EV, Skryabin NA, Vasilyev SA, et al. Relationship between morphological and cytogenetic heterogeneity in invasive micropapillary carcinoma of the breast: a report of one case. *J Clin Pathol.* 2015;68:758–762. doi:10.1136/jclinpath-2015-203009
87. Thor AD, Eng C, Devries S, et al. Invasive micropapillary carcinoma of the breast is associated with chromosome 8 abnormalities detected by comparative genomic hybridization. *Hum Pathol.* 2002;33:628–631. doi:10.1053/hupa.2002.124034
88. Pareja F, Ferrando L, Lee SSK, et al. The genomic landscape of metastatic histologic special types of invasive breast cancer. *Npj Breast Cancer.* 2020;6. doi:10.1038/s41523-020-00195-4
89. Marchiò C, Iravani M, Natrajan R, et al. Genomic and immunophenotypical characterization of pure micropapillary carcinomas of the breast. *J Pathol.* 2008;215:398–410. doi:10.1002/path.2368
90. Wang -X-X, Liu -B-B, Wu X, Su D, Zhu Z, Fu L. Loss of Leucine Zipper Putative Tumor Suppressor 1 (LZTS1) expression contributes to lymph node metastasis of breast invasive micropapillary carcinoma. *Pathol Oncol Res.* 2015;21:1021–1026. doi:10.1007/s12253-015-9923-x
91. Castellano I, Marchiò C, Tomatis M, et al. Micropapillary ductal carcinoma in situ of the breast: an inter-institutional study. *Mod Pathol.* 2010;23:260–269. doi:10.1038/modpathol.2009.169
92. Guerrieri C, Hudacko R. Tubulopapillary carcinoma: an aggressive variant of invasive breast carcinoma with a micropapillary DCIS-like morphology. *Int J Surg Pathol.* 2020;28:536–540. doi:10.1177/1066896919892699
93. Ide Y, Horii R, Osako T, et al. Clinicopathological significance of invasive micropapillary carcinoma component in invasive breast carcinoma. *Pathol Int.* 2011;61:731–736. doi:10.1111/j.1440-1827.2011.02735.x
94. Chen L, Fan Y, Lang R-G, Guo X-J, Sun Y-L, Fu L. Diagnosis and prognosis study of breast carcinoma with micropapillary component. *Chin J Pathol.* 2007;36:228–232.
95. Bomeisl PE, Thompson CL, Harris LN, Gilmore HL. Comparison of oncotype DX recurrence score by histologic types of breast carcinoma. *Arch Pathol Lab Med.* 2015;139:1546–1549. doi:10.5858/arpa.2014-0557-OA
96. Perez AA, Balabram D, Salles MA, Gobbi H. Ductal carcinoma in situ of the breast: correlation between histopathological features and age of patients. *Diagn Pathol.* 2014;9:227. doi:10.1186/s13000-014-0227-3
97. Evers K. Significance of finding micropapillary DCIS on core needle biopsy. *Acad Radiol.* 2011;18:795–796. doi:10.1016/j.acra.2011.05.001
98. Lee YS, Mathew J, Dogan BE, Resetkova E, Huo L, Yang WT. Imaging features of micropapillary DCIS: correlation with clinical and histopathological findings. *Acad Radiol.* 2011;18:797–803. doi:10.1016/j.acra.2011.01.022
99. Kuba S, Ohtani H, Yamaguchi J, et al. Incomplete inside-out growth pattern in invasive breast carcinoma: association with lymph vessel invasion and recurrence-free survival. *Virchows Arch.* 2011;458:159–169. doi:10.1007/s00428-010-1033-2
100. Guo X, Chen L, Lang R, Fan Y, Zhang X, Fu L. Invasive micropapillary carcinoma of the breast: association of pathologic features with lymph node metastasis. *Am J Clin Pathol.* 2006;126:740–746. doi:10.1309/AXYY4AJTMNW6FRMW
101. Guan X, Xu G, Shi A, et al. Comparison of clinicopathological characteristics and prognosis among patients with pure invasive ductal carcinoma, invasive ductal carcinoma coexisted with invasive micropapillary carcinoma, and invasive ductal carcinoma coexisted with ductal carcinoma. *Medicine (Baltimore).* 2020;99:e23487. doi:10.1097/MD.00000000000023487
102. Kim M-J, Gong G, Joo HJ, Ahn S-H, Ro JY. Immunohistochemical and clinicopathologic characteristics of invasive ductal carcinoma of breast with micropapillary carcinoma component. *Arch Pathol Lab Med.* 2005;129:1277–1282. doi:10.5858/2005-129-1277-IACCOI

103. Ranade AC, Batra R, Sandhu G, Chitale RA, Balderacchi J. Clinicopathological evaluation of 100 cases of mucinous carcinoma of breast with emphasis on axillary staging and special reference to a micropapillary pattern. *J Clin Pathol.* 2010;63:1043–1047. doi:10.1136/jcp.2010.082495
104. Lim GH, Yan Z, Gudi M. Diagnostic dilemma of micropapillary variant of mucinous breast cancer. *BMJ Case Rep.* 2018;2018. doi:10.1136/bcr-2018-225775
105. Shet T, Chinoy R. Presence of a micropapillary pattern in mucinous carcinomas of the breast and its impact on the clinical behavior. *Breast J.* 2008;14:412–420. doi:10.1111/j.1524-4741.2008.00616.x
106. Bal A, Joshi K, Sharma SC, Das A, Verma A, Wig JD. Prognostic significance of micropapillary pattern in pure mucinous carcinoma of the breast. *Int J Surg Pathol.* 2008;16:251–256. doi:10.1177/1066896908314784
107. Barbashina V, Corben AD, Akram M, Vallejo C, Tan LK. Mucinous micropapillary carcinoma of the breast: an aggressive counterpart to conventional pure mucinous tumors. *Hum Pathol.* 2013;44:1577–1585. doi:10.1016/j.humpath.2013.01.003
108. Collins K, Ricci A. Micropapillary variant of mucinous breast carcinoma: a distinct subtype. *Breast J.* 2018;24:339–342. doi:10.1111/tbj.12935
109. Asano Y, Kashiwagi S, Nagamori M, et al. Pure Mucinous Breast Carcinoma with Micropapillary Pattern (MUMPC): a case report. *Case Rep Oncol.* 2019;12:554–559. doi:10.1159/000501766
110. Kim H-J, Park K, Kim JY, Kang G, Gwak G, Park I. Prognostic significance of a micropapillary pattern in pure mucinous carcinoma of the breast: comparative analysis with micropapillary carcinoma. *J Pathol Transl Med.* 2017;51:403–409. doi:10.4132/jptm.2017.03.18
111. Doval DC, Tripathi R, Pasricha S, Goyal P, Agrawal C, Mehta A. HER2 positive mucinous carcinoma of breast with micropapillary features: report of a case and review of literature. *Hum Pathol Case Rep.* 2021;25:200531. doi:10.1016/j.ehpc.2021.200531
112. Pareja F, Selenica P, Brown DN, et al. Micropapillary variant of mucinous carcinoma of the breast shows genetic alterations intermediate between those of mucinous carcinoma and micropapillary carcinoma. *Histopathology.* 2019;75:139–145. doi:10.1111/his.13853
113. Lin H-Y, Gao L-X, Jin M-L, Ding H-Y. Clinicopathologic features of micropapillary variant of pure mucinous carcinoma of breast. *Chin J Pathol.* 2012;41:613–617. doi:10.3760/cma.j.issn.0529-5807.2012.09.009
114. Jiménez-Ayala M. Micropapillary carcinoma and mucinous carcinoma with a micropapillary pattern. *Acta Cytol.* 2007;51:1–2. doi:10.1159/000325673
115. Xu X, Bi R, Shui R, et al. Micropapillary pattern in pure mucinous carcinoma of the breast – does it matter or not? *Histopathology.* 2019;74:248–255. doi:10.1111/his.13722
116. Xu M, Ye M-N, Wang C, Ye H. Clinicopathological observation of breast micropapillary pure mucinous carcinoma combined with invasive micropapillary carcinoma. *J Shanghai Jiaotong Univ.* 2015;35:549–553.
117. Günhan-Bilgen I, Zekioglu O, Üstün EE, Memis A, Erhan Y. Invasive micropapillary carcinoma of the breast: clinical, mammographic, and sonographic findings with histopathologic correlation. *Am J Roentgenol.* 2002;179:927–931. doi:10.2214/ajr.179.4.1790927
118. Adrada B, Arribas E, Gilcrease M, Yang WT. Invasive micropapillary carcinoma of the breast: mammographic, sonographic, and MRI features. *Am J Roentgenol.* 2009;193:58–63. doi:10.2214/AJR.08.1537
119. Yun SU, Choi BB, Shu KS, et al. Imaging findings of invasive micropapillary carcinoma of the breast. *J Breast Cancer.* 2012;15:57–64. doi:10.4048/jbc.2012.15.1.57
120. Kubota K, Ogawa Y, Nishioka A, et al. Radiological imaging features of invasive micropapillary carcinoma of the breast and axillary lymph nodes. *Oncol Rep.* 2008;20:1143–1147. doi:10.3892/or.00000122
121. Bandyopadhyay S, Ali-Fehmi R. Breast carcinoma. molecular profiling and updates. *Clin Lab Med.* 2013;33:891–909. doi:10.1016/j.cll.2013.08.009
122. Alsharif S, Daghistani R, Kamberoğlu EA, Omeroglu A, Meterissian S, Mesurrolle B. Mammographic, sonographic and MR imaging features of invasive micropapillary breast cancer. *Eur J Radiol.* 2014;83:1375–1380. doi:10.1016/j.ejrad.2014.05.003
123. Romero C, Carreira C, Urbasos M, Martín J, Lombardia J, Garcia E. Carcinoma intraductal micropapilaren un varón con microcalcificaciones como único hallazgo radiológico [Intraductal micropapillary carcinoma in a male patient exhibiting microcalcification as sole radiological finding]. *Radiologia.* 2003;45:273–275. doi:10.1016/s0033-8338(03)77920-x
124. Yoon GY, Cha JH, Kim HH, Shin HJ, Chae EY, Choi WJ. Comparison of invasive micropapillary and invasive ductal carcinoma of the breast: a matched cohort study. *Acta Radiol.* 2019;60:1405–1413. doi:10.1177/0284185119834689
125. Rhee SJ, Han B-K, Ko EY, Shin JH. Invasive micropapillary carcinoma of the breast: mammographic, sonographic and MR imaging findings. *J Korean Soc Magn Reson Med.* 2012;16(3):205–216. doi:10.13104/jksmrm.2012.16.3.205
126. Michael M, Garzoli E, Reiner CS. Mammography, sonography and MRI for detection and characterization of invasive lobular carcinoma of the breast. *Breast Dis.* 2008;30:21–30. doi:10.3233/BD-2009-0279
127. Kim SH, Cha ES, Park CS, et al. Imaging features of invasive lobular carcinoma: comparison with invasive ductal carcinoma. *Jpn J Radiol.* 2011;29(7):475–482. doi:10.1007/s11604-011-0584-8
128. Jones KN, Guimaraes LS, Reynolds CA, Ghosh K, Degnim AC, Glazebrook KN. Invasive micropapillary carcinoma of the breast: imaging features with clinical and pathologic correlation. *Am J Roentgenol.* 2013;200:689–695. doi:10.2214/AJR.12.8512
129. Mizushima Y, Yamaguchi R, Yokoyama T, Ogo E, Nakashima O. Recurrence of invasive micropapillary carcinoma of the breast with different ultrasound features according to lesion site: case report. *Kurume Med J.* 2011;58:81–85. doi:10.2739/kurumemedj.58.81
130. Choi JS, Han B-K, Ko EY, Ko ES, Shin JH, Kim GR. Additional diagnostic value of shear-wave elastography and color Doppler US for evaluation of breast non-mass lesions detected at B-mode US. *Eur Radiol.* 2016;26:3542–3549. doi:10.1007/s00330-015-4201-6
131. Pan LJ, Xiao Y. Ultrasonic elastography diagnosis of special type breast cancers. *Chin J Med Imaging Technol.* 2010;26:683–685.
132. Lim HS, Kuzmiak CM, Jeong SI, et al. Invasive micropapillary carcinoma of the breast: MR imaging findings. *Korean J Radiol.* 2013;14:551–558. doi:10.3348/kjr.2013.14.4.551
133. Han CH, Yao WG, He J, Gao ZB, Hu HJ. Invasive micropapillary carcinoma of the breast: MR imaging findings. *Oncol Lett.* 2020;20:2811–2819. doi:10.3892/ol.2020.11848
134. Gandhi A, Coles C, Makris A, et al. Axillary surgery following neoadjuvant chemotherapy – Multidisciplinary Guidance From the Association of Breast Surgery, Faculty of Clinical Oncology of the Royal College of Radiologists, UK Breast Cancer Group, National Coordinating Committee for Breast. *Clin Oncol.* 2019;31:664–668. doi:10.1016/j.clon.2019.05.021

135. Dong A, Wang Y, Lu J, Zuo C. Spectrum of the breast lesions with increased  $^{18}\text{F}$ -FDG uptake on PET/CT. *Clin Nucl Med*. 2016;41:543–557. doi:10.1097/RLU.0000000000001203
136. Akin M, Orguc S, Aras F, Kandiloglu AR. Molecular subtypes of invasive breast cancer: correlation between PET/computed tomography and MRI findings. *Nucl Med Commun*. 2020;41(8):810–816. doi:10.1097/MNM.0000000000001220
137. Terando AM, Agnese DM, Holmes DR. Treatment and prognosis of rare breast cancers. *Ann Surg Oncol*. 2015;22:3225–3229. doi:10.1245/s10434-015-4748-0
138. Korde LA, Somerfield MR, Carey LA, et al. Neoadjuvant chemotherapy, endocrine therapy, and targeted therapy for breast cancer: ASCO guideline. *J Clin Oncol*. 2021;JCO.20.03399. doi:10.1200/jco.20.03399
139. Kim SH, Hur SM, Lee SK, et al. Characteristics of invasive micropapillary carcinoma of the breast: in comparison with invasive ductal carcinoma. *J Breast Cancer*. 2010;13:174–179. doi:10.4048/jbc.2010.13.2.174
140. Simonetti S, Dominguez N, Elguezabal A, et al. Analysis of programmed death-ligand 1 expression, stromal tumor-infiltrating lymphocytes, and mismatch repair deficiency in invasive micropapillary carcinoma of the breast. *J Immunother Precis Oncol*. 2019;2:130–136. doi:10.4103/JIPO.JIPO\_17\_19
141. Wu SG, Zhang WW, Sun JY, Li FY, Chen YX, Zhen-Yu ZY. Postoperative radiotherapy for invasive micropapillary carcinoma of the breast: an analysis of surveillance, epidemiology, and end results database. *Cancer Manag Res*. 2017;9:453–459. doi:10.2147/CMAR.S141338
142. Chen H, Liang H-L, Ding A. Comparison of invasive micropapillary and triple negative invasive ductal carcinoma of the breast. *Breast*. 2015;24:723–731. doi:10.1016/j.breast.2015.09.001
143. Li D, Zhong C, Cheng YY, et al. A competing nomogram to predict survival outcomes in invasive micropapillary breast cancer. *J Cancer*. 2019;10:6801–6812. doi:10.7150/jca.27955
144. Deman F, Punie K, Laenen A, et al. Assessment of stromal tumor infiltrating lymphocytes and immunohistochemical features in invasive micropapillary breast carcinoma with long-term outcomes. *Breast Cancer Res Treat*. 2020;184:985–998. doi:10.1007/s10549-020-05913-x
145. Han Y, Wang J, Xu B. Clinicopathological characteristics and prognosis of breast cancer with special histological types: a surveillance, epidemiology, and end results database analysis. *Breast*. 2020;54:114–120. doi:10.1016/j.breast.2020.09.006
146. Li G, Yang S, Yao J, et al. Invasive micropapillary carcinoma of the breast had poor clinical characteristics but showed no difference in prognosis compared with invasive ductal carcinoma. *World J Surg Oncol*. 2016;14. doi:10.1186/s12957-016-0960-z
147. Lewis GD, Xing Y, Haque W, et al. Prognosis of lymphotropic invasive micropapillary breast carcinoma analyzed by using data from the National Cancer Database. *Cancer Commun*. 2019;39:1–9. doi:10.1186/s40880-019-0406-4
148. Liu Y, Huang X, Bi R, Yang W, Shao Z. Similar prognoses for invasive micropapillary breast carcinoma and pure invasive ductal carcinoma: a retrospectively matched cohort study in China. *PLoS One*. 2014;9. doi:10.1371/journal.pone.0106564
149. Guo X-J, Chen L, Lang R-G, Fan Y, Fu L. Relationship between lymph node metastasis and pathologic features of invasive micropapillary carcinoma of breast. *Chin J Pathol*. 2006;35:8–12.
150. Liu F, Yang MM, Li Z, et al. Invasive micropapillary mucinous carcinoma of the breast is associated with poor prognosis. *Breast Cancer Res Treat*. 2015;151:443–451. doi:10.1007/s10549-015-3413-4
151. Wilson PC, Chagpar AB, Cicek AF, et al. Breast cancer histopathology is predictive of low-risk Oncotype Dx recurrence score. *Breast J*. 2018;24:976–980. doi:10.1111/tbj.13117
152. Kuroda H, Sakamoto G, Ohnisi K, Itoyama S. Clinical and pathologic features of invasive micropapillary carcinoma. *Breast Cancer*. 2004;11:169–174. doi:10.1007/BF02968297
153. Shi W-B, Yang L-J, Hu X, Zhou J, Zhang Q, Shao Z-M. Clinico-pathological features and prognosis of invasive micropapillary carcinoma compared to invasive ductal carcinoma: a population-based study from China. *PLoS One*. 2014;9. doi:10.1371/journal.pone.0101390
154. Meng X, Ma H, Yin HH, et al. Nomogram predicting the risk of locoregional recurrence after mastectomy for invasive micropapillary carcinoma of the breast. *Clin Breast Cancer*. 2021;21(4):e368–e376. doi:10.1016/j.clbc.2020.12.003
155. Song Y, Sun H, Wu K, et al. sLe<sup>x</sup> expression in invasive micropapillary breast carcinoma is associated with poor prognosis and can be combined with MUC1/EMA as a supplementary diagnostic indicator. *Cancer Biol Med*. 2021;18:477–489. doi:10.20892/j.issn.2095-3941.2020.0422
156. Nassar H, Pansare V, Zhang H, et al. Pathogenesis of invasive micropapillary carcinoma: role of MUC1 glycoprotein. *Mod Pathol*. 2004;17:1045–1050. doi:10.1038/modpathol.3800166
157. Ren M, Liu F, Zhu Y, et al. Absence of caveolin-1 expression in carcinoma-associated fibroblasts of invasive micropapillary carcinoma of the breast predicts poor patient outcome. *Virchows Arch*. 2014;465:291–298. doi:10.1007/s00428-014-1614-6
158. Wendroth SM, Mentrikoski MJ, Wick MR. GATA3 expression in morphologic subtypes of breast carcinoma: a comparison with gross cystic disease fluid protein 15 and mammaglobin. *Ann Diagn Pathol*. 2015;19:6–9. doi:10.1016/j.anndiagpath.2014.12.001
159. Yamaguchi R, Tanaka M, Kondo K, et al. Characteristic morphology of invasive micropapillary carcinoma of the breast: an immunohistochemical analysis. *Jpn J Clin Oncol*. 2010;40:781–787. doi:10.1093/jjco/hyq056
160. Onder S, Fayda M, Karanlık H, et al. Loss of ARID1A expression is associated with poor prognosis in invasive micropapillary carcinomas of the breast: a clinicopathologic and immunohistochemical study with long-term survival analysis. *Breast J*. 2017;23:638–646. doi:10.1111/tbj.12823
161. Verras GI, Mulita F, Tchabashvili L, et al. A rare case of invasive micropapillary carcinoma of the breast. *Menopause Review/Przegląd Menopauzalny*. 2022;21(1):1-8. doi:10.5114/pm.2022.113834

## Breast Cancer: Targets and Therapy

Dovepress

### Publish your work in this journal

Breast Cancer - Targets and Therapy is an international, peer-reviewed open access journal focusing on breast cancer research, identification of therapeutic targets and the optimal use of preventative and integrated treatment interventions to achieve improved outcomes, enhanced survival and quality of life for the cancer patient. The manuscript management system is completely online and includes a very quick and fair peer-review system, which is all easy to use. Visit <http://www.dovepress.com/testimonials.php> to read real quotes from published authors.

Submit your manuscript here: <https://www.dovepress.com/breast-cancer—targets-and-therapy-journal>