

Ocular Manifestations in Colombian Patients with Systemic Rheumatologic Diseases

Pilar Uribe-Reina ^{1,2}
Juliana Muñoz-Ortiz ^{1,2}
Carlos Cifuentes-González ¹
Juliana Reyes-Guanes ²
Juan Pablo Terreros-Dorado ¹
William Zambrano-Romero ^{1,3}
Carolina López-Rojas ²
Fabien Mantilla-Sylvain ³
Rubén Darío Mantilla-Hernández ³
Alejandra de-la-Torre ¹

¹Neuroscience Research Group "NeUROS", Escuela de Medicina y Ciencias de la Salud, Universidad del Rosario, Bogotá, Colombia; ²Escuela Barraquer, Research Group, Escuela Superior de Oftalmología del Instituto Barraquer de América, Bogotá, Colombia; ³Fundación Para la Investigación en Dermatología y Reumatología (FUNINDERMA), Bogotá, Colombia

Purpose: To establish the prevalence of ocular involvement in a Colombian population with rheumatologic diseases.

Design: Observational cross-sectional study.

Methods: We included a probabilistic sample size of 797 patients who attended a rheumatologic disease center in Bogotá, Colombia. Statistical analysis with descriptive measures and Chi-square independence test between rheumatologic diseases and ophthalmological symptoms and diseases was performed.

Results: Eighty-four percent of the population were women, and the mean age was 54.61 ± 15.64 years. The most common condition was rheumatoid arthritis (33.37%), followed by fibromyalgia (22.71%), Sjögren Syndrome (19.72%), and systemic lupus erythematosus (9.91%). Almost 7% of the patients presented polyautoimmunity. Thirty-five percent of the patients reported one or more ophthalmological symptoms, being dry eye sensation the most common (30.86%), followed by ocular pain (2.76%), red-eye, and decreased visual acuity (both 2.63%). Similarly, 21.45% of the patients presented one or more ophthalmological diagnoses, being keratoconjunctivitis sicca the most common (15.93%), followed by cataract, uveitis (1.38% each), and scleritis (1.25%).

Conclusion: Almost a third of the patients reported any ocular involvement. It is crucial to be aware of the most common ophthalmic manifestations among the different rheumatologic diseases in our population, to offer early specialist referral and timely treatment.

Keywords: rheumatology, ophthalmology, ophthalmic findings, keratoconjunctivitis sicca, prevalence

Introduction

Autoimmune diseases (ADs) are a heterogeneous group of disorders that can affect specific target organs or even organ systems due to the loss of tolerance to self-antigens.¹ Many of these diseases share clinical signs, symptoms, physiopathological mechanisms, and genetic factors.² The prevalence of ADs varies from study to study. Some studies calculate that ADs affects 5% of the American population,³ especially the female gender. They can compromise several systems such as the musculoskeletal, cardiovascular, pulmonary, hematopoietic, gastrointestinal, endocrine, central nervous system, and eyes.^{4,5}

Within the extra-articular manifestations of rheumatologic diseases, different ocular pathologies have been described. These types of disease may affect the eye in different presentations during the natural course of the pathology, and frequently involve the eye as the first manifestation.^{6,7} An example can be rheumatoid arthritis (RA), which may debut with episcleritis.⁶ On the other hand, eye manifestations

Correspondence: Alejandra de-la-Torre Neuroscience Research Group - NeUROS, Escuela de Medicina y Ciencias de la Salud, Universidad del Rosario, Carrera 24 # 63C - 69, Bogotá, Colombia
Tel +57 3102482196
Email alejadelatorre@yahoo.com

can reflect the inflammatory activity of an entity. For example, in inflammatory bowel disease, an episode of episcleritis is directly related to the pathology control.⁸ In addition, the eye is a sensitive indicator for potentially lethal occult systemic vasculitis in patients with RA who develop peripheral ulcerative keratitis or necrotizing scleritis.⁹

Many ADs have been related to specific ocular manifestations, such as systemic lupus erythematosus (SLE), Sjögren syndrome (SS), Spondyloarthropathies, and Vasculitis associated with ANCA, among others.^{10,11} The main structures affected in the eyes by systemic inflammatory diseases are the cornea, sclera, uvea, and retina, thus compromising vision.^{4,6}

There is a significant impact on the life quality of patients with ADs. Besides, ocular manifestations in these patients can lead to important morbidity and worsen life quality, due to its symptoms and consequences. They can cause visual impairment and even blindness,^{12,13} so it is important to establish its epidemiology and characteristics to give them the attention they need.¹⁴

The present study aims to estimate the prevalence of ophthalmological compromise and the different clinical presentations in a group of patients with ADs from a rheumatology health center in Bogotá, Colombia.

Methods

Design

We conducted an observational descriptive cross-sectional study in patients who attended a rheumatologic disease center in Bogotá, Colombia, to document the presence of ophthalmic diseases and manifestations, from 2013 to 2019.

Study Population

Patients older than 18 years old, who attended the center were included. The exclusion criteria consisted of patients with ophthalmologic conditions not related to rheumatologic diseases.

To estimate the true proportion of adult patients with ocular manifestations in rheumatological disease, a simple random sampling for finite populations was used. Taking as reference what is reported in the literature, an expected proportion of 27%, a population of 13,763 patients treated at the rheumatologic center, a confidence interval of 95% (taking a normal distribution critical point of 1.96), and an estimation error of 3%, a sample size of 793 medical records was obtained. Based on the information available,

4 additional cases were considered for a total of 797 medical records. The sample size calculation was done using R Software 4.0.4 samplingbook-package¹⁵ (<https://www.R-for-the-estimation-project.org/>). All patients' diagnoses included in this study were classified according to the International Classification of Disease, tenth edition (ICD-10).

Data Collection

The evaluation and extraction of the medical records were performed by our trained personnel, for 4 months. We elaborated and validated a database in Microsoft Excel Microsoft (Microsoft Corp., Redmond, WA, USA) to record the information. Variables included were demographic, rheumatologic diseases, ocular symptoms, and ocular diagnosis.

Statistical Analysis

Following the data registration, the database was submitted for statistical analysis. The results were reported as means and standard deviation for continuous variables and frequency distribution tables for categorical variables. Associations between categorical variables were assessed using the Chi-square independence test between rheumatologic diseases and ophthalmologic symptoms and diseases, with 95% and 99% confidence levels. All analyses were done in software R version 4.0.4.

Bias Control

Confounding bias may be considered because it is possible that the ocular diseases found during our review, were not necessarily related to rheumatologic diseases. Control of this type of bias was achieved through the design of a temporality variable, which indicated the appearance of ocular diseases concerning rheumatologic disease diagnosis. Although it is well known that some ADs may debut with ophthalmologic manifestations even before systemic affection, patients with ocular manifestations before ADs diagnosis were excluded.

Results

Most of the patients were female (84.06%), and the mean age was 55 years. Most of the population was between 40 and 65 years of age. Analyzing some of the risk factors associated with autoimmune disease, family history of autoimmune disease and history of smoking were the most frequent. The least frequent risk factors were active smoking, silicon prosthesis, and tattoos, with percentual fractions below 7%. Sociodemographic data are shown in Table 1.

Table 1 Sociodemographic Data

Variable	Data n (%)
Female	670 (84.06%)
Age (mean, SD)	54.61 ± 15.64 years
Active smokers	49 (6.14%)
Past smokers	178 (22.33%)
Tattoos	16 (2%)
Silicon prosthesis	22 (2.76%)
Family history of autoimmune disease	211 (26.47%)
Mean age of autoimmune disease diagnosis	Female: 45.88 years Male: 50.656 years

Abbreviation: SD, Standard deviation.

A total of 45 different rheumatologic pathologies were found in the 797 patients, and in them, 1112 rheumatological diagnoses were registered (taking into account that a patient may present more than one diagnosis). Figure 1A shows that the most common diagnoses were RA, followed by fibromyalgia (FM), SS, and SLE. It is important to highlight that almost 7% of the patients presented polyautoimmunity. Only those pathologies with 10 or more cases are graphically

displayed. On the other hand, 21 different ophthalmological pathologies were found in the 797 patients, and 208 ophthalmological diagnoses were recorded in them. Figure 1B shows that the most common ophthalmological diagnosis was keratoconjunctivitis sicca. Those pathologies with less than 2 cases were graphically omitted.

All patients with Reiter syndrome (RS), Type 1 Diabetes, Large size vasculitis, Pernicious anemia, Celiac disease, Neuromyelitis optica (NMO), Pemphigoid, and Sclerosing cholangitis presented at least one ophthalmological symptom. Besides, almost 75% of patients with SS reported ophthalmological symptoms, followed by patients with Vasculitis associated with systemic disease (66.67%), Autoimmune hepatitis (62.5%), Multiple sclerosis (MS) (60%), Hashimoto Thyroiditis (HT) (55%), Myasthenia Gravis (50%), polyautoimmunity (43.63%) and SLE (43.03%).

Regarding ophthalmological diagnosis, all the patients with celiac disease and NMO presented an ophthalmological diagnosis, followed by SS (78.34%), vasculitis associated with systemic disease (66.67%), small size

A Rheumatologic diagnoses



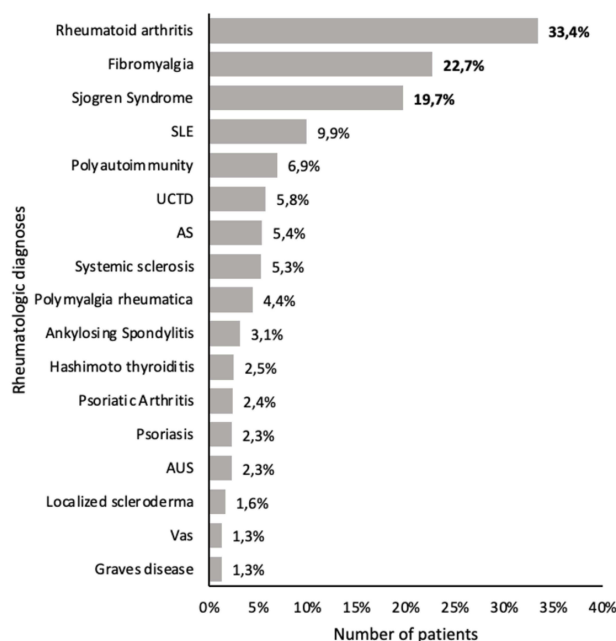

SLE: Systemic Lupus Erythematosus; **UCTD:** Undifferentiated connective tissue disease; **AS:** Antiphospholipid Syndrome; **AUS:** Axial undifferentiated spondylitis

B Ophthalmologic diagnoses



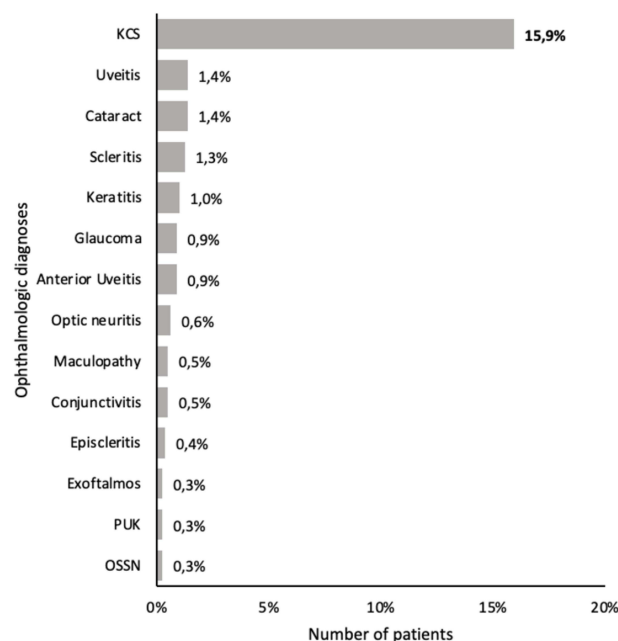

KCS: Keratoconjunctivitis sicca; **PUK:** Peripheral Ulcerative Keratitis

Figure 1 Most common rheumatologic and ophthalmologic diagnoses.

vasculitis associated with ANCA (66.67%), MS (60%), Large size vessel vasculitis, Polymyositis (PM), and RS (50% each). Additionally, 24.05% of the patients with SLE and 18.42% of the patients with RA had some form of ophthalmic manifestation.

It is important to mention that RA, SS, psoriatic arthritis, and psoriasis were statistically associated with the presence of ocular symptoms. In the same way, SS and polyautoimmunity had a statistically significant association with the presence of ophthalmological diagnosis. All rheumatologic diseases with their ophthalmological symptoms and diagnosis proportions are shown in [Table 2](#).

From the total sample, 21.45% presented one or more ophthalmologic diagnoses, being KCS the most prevalent and the single common pathology among the 4 most prevalent rheumatologic diseases. KCS and keratitis were found to be statistically associated with SS. The ophthalmological diagnoses vs rheumatologic diseases data are shown in [Table 3](#).

Thirty-five percent of the patients reported one or more ophthalmological symptoms, being dry eye (DE) sensation the most common (30.9%), followed by ocular pain (2.8%), red-eye (2.6%), and decreased visual acuity (VA) (2.6%). Considering the 4 most prevalent rheumatologic pathologies, we observe how dry eye, ocular pain, red eye, decreased VA, and photophobia were common in patients with these diagnoses. In particular, dry eye had a statistically significant association with SS, photophobia with SLE, and pruritus with FM. The ophthalmological symptoms vs rheumatologic diseases data are shown in [Table 4](#).

An extension of [Tables 3](#) and [4](#) are presented in [Appendix 1](#) and [Appendix 2.1](#) and [2.2](#), which show specific ocular symptoms and ophthalmologic diagnoses for each rheumatologic disease. Rheumatologic diseases with no ocular symptoms and/or ophthalmologic diagnoses were omitted.

Discussion

To the best of our knowledge, we present the fourth cross-sectional study addressing ocular manifestations in rheumatologic diseases worldwide^{16–18} and the first in Latin America. We report an extended number of rheumatologic diseases, without excluding any reported previously.

As is well known, women tend to be more likely to have ADs. Even though we included both sex population, the female prevalence was 84.06%. This agrees with the

results of similar studies, which have reported a female prevalence of 71.2 to 91.96%.^{17,19}

The mean age of our population was 54.61 ± 15.64 years. Similarly, the mean ages of 44.3 ± 13.7 and 48.9 ± 19.3 have been reported in comparable studies.^{19,20} Contrarily, one study reported a mean age of 67.6 ± 14.5 .¹⁶

The most prevalent rheumatologic diseases found in our study were RA, FM, SS, and SLE. Similarly, data reported by Levitt et al coincides that RA is the most prevalent AD.¹⁶ Remarkably, polyautoimmunity represented 6.9% of our studied population. To the best of our knowledge, there is no available data to compare this result.

Our study reported one or more ophthalmological diagnoses in 21.45% of the population. Interestingly, 35% of the population reported at least one ophthalmologic symptom. Similar studies have reported ophthalmological manifestations in 2–7.7% of their studied population.^{16,17,20} Recently, a systematic review with meta-analysis by Turk et al²¹ corroborates our data, as it shows that the ocular involvement in ADs is between 20–33%. These differences may be attributed to the inclusion of a greater number of rheumatologic diseases and ophthalmological diagnoses and symptoms compared to the mentioned similar studies. In the same way, the difference between the proportion of patients with ophthalmological symptoms and ophthalmological diagnosis could be attributed to ophthalmological disease sub-diagnosis.

In terms of ocular symptoms, we observed that the most frequent was DE in 30.86% of the patients. Similarly, Ausayakhun et al¹⁸ reported DE as the most prevalent manifestation, in 19.9% of the studied population.

Regarding ocular diagnosis, the most frequent was KCS (15.93%), followed by cataract and uveitis. Contrarily, Ciurtin et al¹⁷ and Levitt et al¹⁶ reported anterior uveitis as the most frequent manifestation associated with HLA-B27 and Sarcoidosis, respectively. Our study reported a uveitis prevalence of 1.38%, anterior uveitis prevalence of 0.88%, posterior uveitis prevalence of 0.13%, and panuveitis of 0.13%.

Interestingly, we found that 6.9% of our population presented polyautoimmunity, which is defined as the concurrence of two ADs in the same patient.² From them, almost 44% reported ocular symptoms, being DE the most common, and 42% presented an ophthalmological diagnosis. KCS was the most common diagnosis, found in 33.36% of the sample. Information is scarce regarding

Table 2 Ocular Symptoms and Ophthalmological Diagnosis for Each Rheumatologic Disease

		Sample n (%)	Ocular Symptoms	Ophthalmological Diagnosis
Connective tissue disease				
Rheumatoid arthritis		266 (33.37%)	80 (30.08%) *	49 (18.42%)
Sjögren syndrome		157 (19.72%)	117 (74.72%) **	123 (78.34%) **
Systemic Lupus Erythematosus		79 (9.91%)	34 (43.03%)	19 (24.05%)
Polyautoimmunity		55 (6.9%)	24 (43.63%)	23 (41.82%) **
Systemic sclerosis		42 (5.27%)	19 (45.23%)	9 (21.43%)
Localized Scleroderma		13 (1.63%)	3 (23%)	1 (7.7%)
Undifferentiated Connective Tissue Disease		46 (5.78%)	17 (37%)	6 (13%)
Juvenile Idiopathic Arthritis		5 (0.62%)	0	0
Mixed Connective Tissue Disease		4 (0.5%)	1 (25%)	0
Sarcoidosis		3 (0.38%)	1 (33.33%)	0
Spondyloarthropathies				
Ankylosing Spondylitis		25 (3.14%)	4 (16%)	3 (12%)
Psoriatic Arthritis		19 (2.38%)	1 (5.26%) *	1 (5.2%)
Axial undifferentiated spondylitis		18 (2.26%)	5 (27.78%)	3 (16.66%)
Undifferentiated peripheral spondylitis		5 (0.63%)	0	0
Reactive Arthritis		5 (0.63%)	1 (20%)	0
Reiter syndrome		2 (0.25%)	2 (100%)	1 (50%)
Enteropathic arthritis	Chron Disease	3 (0.38%)	1 (33.3%)	0
	Ulcerative Colitis	1 (0.125%)	0	0
	Celiac disease	1 (0.125%)	1 (100%)	1 (100%)
Myositis				
Polymyalgia rheumatica		35 (4.39%)	10 (28.57%)	5 (14.29%)
Dermatomyositis		7 (0.88%)	3 (42.85%)	3 (42.86%)
Polymyositis		2 (0.25%)	0	1 (50%)
Autoimmune glandular disease				
Hashimoto thyroiditis		20 (2.51%)	11 (55%)	6 (30%)
Graves' disease		10 (1.25%)	1 (10%)	1 (10%)
Type I Diabetes		1 (0.13%)	1 (100%)	0
Autoimmune hematologic diseases				
Antiphospholipid Syndrome		43 (5.4%)	14 (32.55%)	8 (18.6%)
Autoimmune thrombocytopenic purpura		4 (0.50%)	0	0
Pernicious anemia		2 (0.25%)	2 (100%)	0
Autoimmune hemolytic anemia		1 (0.13%)	0	0
Vasculitis				
Vasculitis associated with probable etiology		10 (1.25%)	3 (30%)	2 (20%)
Vasculitis associated with a systemic disease		3 (0.38%)	2 (66.67%)	2 (66.67%)
Medium size vessel vasculitis		3 (0.38%)	1 (33.33%)	1 (33.33%)
Small size vessel vasculitis associated with ANCA		3 (0.38%)	1 (33.33%)	2 (66.67%)
Behcet Disease		3 (0.38%)	1 (33.33%)	1 (33.33%)
Large size vessel vasculitis		2 (0.25%)	2 (100%)	1 (50%)
Henoch-Schönlein purpura		1 (0.13%)	0	0

(Continued)

Table 2 (Continued).

	Sample n (%)	Ocular Symptoms	Ophthalmological Diagnosis
Autoimmune dermatologic diseases			
Psoriasis	18 (2.26%)	1 (5.55%) **	2 (11.1%)
Vitiligo	3 (0.38%)	1 (33.3%)	1 (33.3%)
Pemphigoid	1 (0.13%)	1 (100%)	0
Autoimmune liver diseases			
Primary biliary cholangitis	1 (0.25%)	0	1 (50%)
Autoimmune hepatitis	8 (1%)	5 (62.5%)	2 (25%)
Sclerosing cholangitis	1 (0.13%)	1 (100%)	0
Autoimmune neurological diseases			
Multiple Sclerosis	5 (0.63%)	3 (60%)	3 (60%)
Neuromyelitis Optica	2 (0.25%)	2 (100%)	2 (100%)
Myasthenia gravis	2 (0.25%)	1 (50%)	0
Other rheumatologic diseases			
Fibromyalgia	181 (22.71%)	63 (34.8%)	36 (19.88%)

Notes: p-value is based in Chi-square proof with a 95% (*) and 99% (**) confidence level.

Table 3 Ophthalmological Diagnoses Associated to the Main Rheumatologic Diseases

Rheumatologic/ Ophthalmological Diagnoses	Rheumatoid Arthritis		Sjögren Syndrome		SLE		Fibromyalgia		Total Per Symptom	
	Occurrence	p-value	Occurrence	p-value	Occurrence	p-value	Occurrence	p-value	Occurrence	%
Keratoconjunctivitis sicca	34 (12.78%)	0.1	121 (77.07%)	0.0001**	16 (20.25%)	0.34	28 (15.46%)	0.93	127	15.93%
Uveitis	3 (1.13%)	0.91	2 (1.27%)	1	0		1 (0.55%)	0.93	11	1.38%
Cataract	4 (1.5%)	1	1 (0.63%)	0.6	1 (1.26%)		1 (0.55%)	0.46	11	1.38%
Scleritis	6 (2.25%)	0.14	3 (1.91%)	0.67	0		0	0.17	10	1.25%
Keratitis	2 (0.75%)	0.89	6 (3.82%)	0.0004**	2 (2.5%)	0.4	2 (1.1%)	1	8	1.0%
Glaucoma	2 (0.75%)	1	2 (1.27%)	0.9	0	0.8	2 (1.1%)	1	7	0.88%
Anterior uveitis	1 (0.37%)	0.49	2 (1.27%)	0.9	0		0		7	0.88%
Optic neuritis	0		2 (1.27%)	0.56	2 (2.5%)	0.13	1 (0.55%)	1	5	0.63%
Maculopathy	3 (1.13%)	0.21	1 (0.63%)	1	0		2 (1.1%)	0.47	4	0.5%
Conjunctivitis	1 (0.37%)	1	1 (0.63%)	1	1 (1.26%)	0.86	0		4	0.5%
Episcleritis	1 (0.37%)	1	1 (0.63%)	1	0		0		3	0.38%
Exophthalmos	0		0		0		0		2	0.25%
Peripheral ulcerative keratitis	1 (0.37%)	1	1 (0.63%)	0.85	0		0		2	0.25%
Ocular Surface Squamous Neoplasia	2 (0.75%)	0.21	0		0		0		2	0.25%
Retinal vasculitis	0		0		0		0		1	0.13%
Panuveitis	0		0		0		0		1	0.13%
Posterior uveitis	0		0		0		0		1	0.13%
Corneal perforation	1 (0.37%)	0.72	1 (0.63%)	0.44	0		0		1	0.13%
Macular edema	1 (0.37%)	0.72	0		0		0		1	0.13%
Central retinal artery occlusion	0		1 (0.63%)	0.44	0		1 (0.63%)	0.44	1	0.13%
Blind eye	0		0		0		0		1	0.13%
Retinal detachment	1 (0.37%)	0.72	1 (0.63%)	0.44	0		1 (0.63%)	0.44	1	0.13%

Notes: **p-value is based in chi squared proof with a 99% confidence level.

Table 4 Ophthalmological Symptoms Associated to the Main Rheumatologic Diseases

Disease/Symptom	Rheumatoid Arthritis		Sjögren Syndrome		SLE		Fibromyalgia		Total Per Symptom	
	Occurrence	p-value	Occurrence	p-value	Occurrence	p-value	Occurrence	p-value	Occurrence	%
Dry eye	72 (27%)	0.106	113 (72.43%)	0.000**	28 (35.9%)	0.385	57 (31.49%)	0.928	246	30.86%
Ocular pain	9 (3.4%)	0.595	4 (2.56%)	1.00	1 (1.27%)	0.616	3 (1.67%)	0.446	22	2.76%
Red eye	10 (3.77%)	0.244	6 (3.82%)	0.456	2 (2.5%)	1.00	3 (1.66%)	0.497	21	2.63%
Decreased VA	4 (1.5%)	0.236	6 (3.82%)	0.452	2 (2.5%)	1.00	2 (1.10%)	0.229	21	2.63%
Photophobia	2 (0.75%)	0.213	3 (1.91%)	1.00	6 (7.6%)	0.000**	1 (0.55%)	0.276	14	1.76%
Floaters	3 (1.13%)	1.00	1 (0.63%)	0.815	0		3 (1.66%)	0.716	9	1.13%
Burning	3 (1.12%)	0.668	2 (1.27%)	0.745	0				6	0.75%
Foreign body sensation	1 (0.37%)	0.872	2 (1.27%)	0.564	0		0		5	0.63%
Tearing	3 (1.12%)	0.431	2 (1.27%)	0.563	0		2 (1.10%)	0.697	5	0.63%
Pruritus	2 (0.75%)	0.863	1 (0.63%)	1.00	0		3 (1.66%)	0.057*	4	0.5%
Diplopia	0		0		1 (1.27%)	0.475	0		2	0.25%

Notes: ** p-value is based in chi squared proof with a 95% confidence level. * p-value asymptotically significant for a 95% confidence level.

ocular manifestations in polyautoimmunity. We hypothesize that this could be attributed to genetic and epigenetic factors. To the best of our knowledge, we present the first ocular involvement prevalence for this condition.

Ocular Manifestations in the Most Prevalent Diseases

RA was the most common diagnosis in our sample, with 266 (33.37%) patients. Regarding ocular symptoms, 30.08% reported at least one, being DE the most common (27%), followed by red eye, ocular pain, decreased VA, floaters, burning, and tearing. The most common diagnoses were KCS (12.78%) and scleritis (2.25%), followed by cataract, uveitis, and maculopathy. Among extra-articular RA manifestations, ophthalmologic involvement is often significant and causes diverse degrees of ocular morbidity. Its prevalence varies between studies, ranging from 10–58%.^{22–25} A systematic review and meta-analysis by Turk et al²¹ reported a prevalence of 18%. DE and KCS have been reported as the most common ocular manifestation (10–58%), followed by scleritis (1–5%),^{21–30} which is very similar to our results. Other associated ocular manifestations are anterior uveitis (4%),³¹ keratitis (3%),²³ and PUK (<1%).²⁴

SS was found in 19.72% of our sample. Almost 75% presented at least one ocular symptom and nearly 79% had an ophthalmologic diagnosis. The most common symptom was DE, followed by red-eye, decreased VA, and ocular pain. The most common diagnosis was KCS (77.07%), followed by keratitis, and scleritis. Ocular compromise in SS is well described in the literature. The characteristic phenotype of SS includes ocular and

oral dryness due to autoimmune inflammation of lacrimal and salivary glands.³² The prevalence of ocular involvement in SS was reported to be 89% in a recent systematic review,²¹ which is slightly higher than the one we found. Other studies report even higher prevalence, ranging from 93–96%.^{33,34} As expected, the most common diagnosis was KCS, as it has been reported.^{32,35–37} Similarly, other ophthalmologic diagnoses had been described. Akpek et al reported the following ocular involvement in a group of SS patients: corneal perforation (3.1%), corneal ulcer (0.6%), corneal scarring (4.3%), papillary conjunctivitis (7.4%), follicular conjunctivitis (2.5%), uveitis (1.2%), scleritis/episcleritis (0.6%), optic neuropathy (1.8%), and orbital inflammation (1.8%).¹⁴

SLE diagnosis was found in 79 patients (9.91%) of our sample. Thirty-four patients reported ocular symptoms, being DE the most common, followed by photophobia, red-eye, and decreased VA. Similarly, 20.25% of the patients had KCS diagnosis, 2.5% keratitis and ON, and 1.26% conjunctivitis and cataract. It is well known that ocular manifestations can be found in nearly one-third of SLE patients,^{21,38–42} which is similar to our results. SLE can affect any part of the eye and its severity can range from mild manifestations to severe, being a sight-threatening disease.³⁹ As our results, it is reported that the most common ocular manifestation in SLE is KCS,^{41,43} which can affect from one-quarter to one-third of SLE patients.⁴⁴ Another common ocular manifestation is retinal vasculitis; in a study by Stafford-Brady et al, 7% of patients with SLE developed retinal vasculitis.⁴⁵ Interestingly, none of our patients had this diagnosis. On the other hand, neuro-ophthalmic manifestations of lupus

Table 5 Literature Reported Ophthalmological Symptoms and Diseases Associated to Rheumatologic Diseases

Rheumatologic Disease		Literature
Connective tissue disease		
Rheumatoid arthritis	Ocular involvement 10–58%, ^{21–25} Dry eye 10–58%, ^{21–25} Scleritis 1–5%, ^{21–30} Anterior uveitis 4%, ³¹ Keratitis 3%, ²³ PUK <1% ²⁴	
Sjögren syndrome	Ocular involvement 89–96%, ^{21,33,34} Dry eye and KCS the most common 90–97%, ^{21,32,34–37} Corneal scarring 4.3%, ¹⁴ Corneal perforation 3.1%, ¹⁴ ON 1.8%, ¹⁴ Uveitis 1.2%, ¹⁴ Corneal ulcer 0.6%, ¹⁴ Scleritis/episcleritis 0.6% ¹⁴	
Systemic Lupus Erythematosus	Ocular involvement in one third of the patients, ^{21,38–42} KCS most common ocular manifestation 25%, ^{41,43,44} Retinal Vasculitis 7%, ⁴⁵ ON 1%, ⁴⁵ Uncommon, PUK, ³⁹ Scleritis, ³⁹ Epiescleritis, ³⁹ Choroidopathy with serous detachments, ³⁹ Orbit myositis, ³⁹ Internuclear Ophthalmoplegia, ³⁹ Blepharospasm, ³⁹ Retinal Necrosis, ³⁹ Uveitis ⁴⁰	
Polyautoimmunity	Dry eye Secondary Sjögren Syndrome and rheumatoid arthritis 4–18%, ^{51,52} Dry eye Secondary Sjögren Syndrome and Systemic Lupus Erythematosus 11%, ⁵¹ Thyroid-associated orbitopathy Celiac disease and HT or GD, ⁵³ Dry eye Secondary Sjögren Syndrome and Primary Biliary Cirrhosis ⁵⁴	
Systemic sclerosis	Pinguecula 82.2%, ⁵⁵ KCS 14.2–79%, ^{17,56,57} Eyelid stiffness 29–65%, ^{57–59} Astigmatism 55%, ⁶⁰ Glaucoma 23%, ⁵⁵ Loss of sackcloth 15.6%, ⁵⁵ Uveitis 3% ⁶⁰	
Localized Scleroderma	Ocular manifestations 2.1–6.7%, ^{61,62} Glaucoma, ⁶³ Uveitis, ^{61,62} Eyelid/eyelash involvement, ⁶² Epiescleritis, ^{61,62} Dry eye, ⁶¹ Keratitis, ⁶¹ Papilledema ⁶¹	
Undifferentiated Connective Tissue Disease	Scleritis, ⁶⁴ ON, ⁶⁵ Corneal thinning ⁶⁶	
Juvenile Idiopathic Arthritis	Uveitis 17%-12%, ^{67,68} Band keratopathy 7–70%, ^{69,70} Ocular hypotony 19%, ⁷⁰ KCS 8.5% ⁷⁰	
Mixed Connective Tissue Disease	KCS (48%), ⁷¹ Maculopathy (5%), ⁷² Retinal vasculitis, ^{73,74} NO ⁷⁵	
Sarcoidosis	Ocular involvement 13–79%, ^{21,76–78} Uveitis, ⁷⁹ Scleritis, ⁸⁰ Dry eye, ^{79,80} Conjunctival nodules ⁷⁹	
Spondyloarthropathies		
Ankylosing Spondylitis	Uveitis 10–50%, ^{17,81–83} Dry eye ⁸⁴	
Psoriatic Arthritis	Ocular involvement 22.5–31.25%, ^{85,86} KCS 15%, ⁸⁶ Glaucoma 10%, ⁸⁶ Cataract 10%, ⁸⁶ Pinguecula 20.0%, ⁸⁶ Pterygium 5%, ⁸⁶ Uveitis 5% ^{85,86}	
Axial undifferentiated spondylitis	Uveitis 17%, ⁸⁷ Dry eye, ⁸⁴	
Undifferentiated peripheral spondylitis	Uveitis 8% ⁸⁸	
Reactive Arthritis	Conjunctivitis 10.52%, ¹⁷ Uveitis 5.26% ¹⁷	
Reiter syndrome		
Enteropathic arthritis	Chron Disease	Ocular involvement 10–43%, ^{89,90} Ocular inflammatory disorders 0.3–13%, ⁸ Episcleritis (2–5%), ⁸ Uveitis(0.5%-3.5%), ⁸ Scleritis, ⁸ KCS ⁸
	Ulcerative Colitis	
	Celiac disease	Dry eye, ⁵³ Cataract, ⁵³ Uveitis, ⁵³ NO, ⁵³ Orbital myositis, ⁵³ CRVO, ⁵³ nyctalopia ⁵³
Myositis		
Polymyalgia rheumatica	Uveitis, ^{11,91} Scleritis and necrotizing scleritis, ^{11,91,92} Episcleritis ^{11,92,93}	

(Continued)

Table 5 (Continued).

Rheumatologic Disease	Literature
Dermatomyositis	Dry eye, ⁹⁴ Macular edema, ⁹⁴ Retinitis, ⁹⁴ CRAO ⁹⁴
Polymyositis	Dry eye ¹⁸
Autoimmune glandular disease	
Hashimoto thyroiditis	Thyroid-associated ophthalmopathy 22%, ^{95–97} Dry eye, ^{96,97} Proptosis, ^{95–97} Ocular myopathy ^{95–97}
Graves' disease	Ocular involvement 67%, ⁹⁸ Thyroid-associated ophthalmopathy 25%, ⁹⁹ Dry eye 11%, ⁹⁸ Proptosis, ⁹⁸ Lid lag ⁹⁸
Type I Diabetes	Macular edema, ¹⁰⁰ Glaucoma, ¹⁰⁰ RD; ¹⁰⁰ Cataract, ¹⁰⁰ Dry eye ^{101,102}
Autoimmune hematologic diseases	
Antiphospholipid Syndrome	Ocular involvement 8–88%, ^{21,103–106} CRVO, ^{104,107–109} CRAO, ^{104,107–109} Branch retinal vein occlusion, ^{104,107–109} Branch retinal artery occlusion, ^{104,107–109} KCS, ¹⁰⁴ Anterior uveitis, ¹¹⁰ Retinal vasculitis, ¹¹⁰ Scleritis and necrotizing scleritis ^{106,111}
Autoimmune thrombocytopenic purpura	Spontaneous bilateral peripapillary, ¹¹² subhyaloid and vitreous hemorrhage, ¹¹² Massive subretinal hemorrhage, ¹¹³ Purtscher's retinopathy, ¹¹⁴ Progressive retinopathy, ¹¹⁵ Valsalva retinopathy, ¹¹⁶ Suprachoroidal hemorrhage simulating melanoma ¹¹⁷
Pernicious anemia	ON, ^{118,119} Delayed visual evoked potential, ¹²⁰ Retrobulbar neuritis ^{121,122}
Autoimmune hemolytic anemia	Retinal phlebitis, ¹²³ Bilateral macular hemorrhage ¹²⁴
Vasculitis	
Vasculitis associated with probable etiology	No prevalence data
Vasculitis associated with a systemic disease	Episcleritis, ¹²⁵ Scleritis, ¹²⁵ PUK, ¹²⁵ Uveitis, ¹²⁵ Retinopathy ¹²⁵
Medium size vessel vasculitis	CRAO, ^{126,127} ON, ¹²⁶ Scleritis, ¹²⁷ Non granulomatous uveitis, ¹²⁷ Retinal vasculitis, ¹²⁷ PUK, ¹²⁷ Pseudotumor of the orbit ¹²⁷
Small size vessel vasculitis associated with ANCA	Ocular involvement 12.5–15.62%, ^{16,128} ON 50%, ¹²⁸ Scleritis 28%, ¹²⁸ Iritis 28%, ¹²⁸ Retinal vasculitis 17%, ¹²⁸ Oculomotor disorder 17%, ¹²⁸ PUK 11% ¹²⁸
Behcet Disease	Cataract 30.3%, ¹²⁹ Panuveitis 20%, ¹²⁹ Posterior uveitis 15.1%, ¹²⁹ Anterior uveitis 63.2%, ¹³⁰ Periphebitis 65%, ¹³⁰ Optic atrophy, ¹²⁹ RD, ¹²⁹ Macular edema, ¹²⁹ Papillary edema, ¹²⁹ Ocular hypertonia, ¹²⁹ retinal ischemia ¹²⁹
Large size vessel vasculitis	Anterior ischemic optic neuropathy 81%, ¹³¹ Ocular involvement 40–80%, ¹³² Amaurosis fugax 25.6–30.6%, ^{131,133} Cilioretinal artery occlusion 22%, ¹³¹ CRAO 14%, ¹³¹ Posterior ischemic optic neuropathy 7% ¹³¹
Henoch-Schönlein purpura	Anterior uveitis, ¹³⁴ Anterior ischemic neuropathy, ¹³⁵ Cystoid macular edema, ¹³⁶ Retinal hemorrhages, ¹³⁶ Cotton wool spots, ¹³⁶ Episcleritis ¹³⁷
Autoimmune dermatologic diseases	
Psoriasis	Ocular involvement 10–67%, ^{138–140} Anterior uveitis 82%, ⁸⁵ Bilateral uveitis 64%, ⁸⁵ Cataract 28–30.2%, ^{85,141} KCS 16.28%, ¹⁴¹ Posterior uveitis 9.9%, ⁸⁵ Macular edema 7.2%, ⁸⁵ Intermediate uveitis 3.3%, ⁸⁵ Central serous chorioretinopathy 2.4%, ⁸⁵ Episcleritis 2.4%, ⁸⁵ Glaucoma 2.3%, ¹⁴¹ Retinal vasculitis 1.6% ⁸⁵
Vitiligo	Ocular involvement 22.2–66.6%, ^{142,143} Pigmentation on anterior chamber 18%, ¹⁴³ Retinal pigment epithelium hypopigmentation 9%, ¹⁴³ Uveitis 5%, ¹⁴³ Hypopigmented spots on the iris 3%, ¹⁴³ KCS ^{143,144}

(Continued)

Table 5 (Continued).

Rheumatologic Disease	Literature
Pemphigoid	Conjunctival erosions 33.3%, ^{145,146} Epiphora 23.9%, ¹⁴⁵ Eyelid and medial epicanthus erosion 20.8–41.6%, ^{145,146} Dry eye, ¹⁴⁶ Conjunctival fibrosis, ^{145,146} Symblepharon, ¹⁴⁶ Ankyloblepharon, ¹⁴⁶ Frozen eye ¹⁴⁶
Autoimmune liver diseases	
Primary biliary cholangitis	Refractive issues 27.8%, ¹⁴⁷ Cataract 12.5%, ¹⁴⁷ Dry eye and KCS, ^{54,147} Panuveitis, ¹⁴⁸ Persistent subretinal, Fluid due to central serous chorioretinopathy ^{147,148}
Autoimmune hepatitis	
Sclerosing cholangitis	
Autoimmune neurological diseases	
Multiple Sclerosis	Ocular pain 92%, ¹⁴⁹ Dyschromatopsia 88%, ¹⁴⁹ ON 25–75%, ^{150–152} Intranuclear ophthalmoplegia 30%, ¹⁵³ Intermediate uveitis 28.3%, ¹⁵⁴ Marcus Gunn pupil, ¹⁵⁵ Retinal periphlebitis ¹⁵⁴
Neuromyelitis Optica	Decreased VA 80%, ^{156,157} Anterior ON 40%, ¹⁵⁶ Retrobulbar ON 36%, ¹⁵⁶ Oculomotor abnormalities, ¹⁵⁸ Intranuclear ophthalmoplegia ¹⁵⁸
Myasthenia gravis	Ophthalmoparesis in eyelid elevators and extraocular muscles, ^{159,160} Decreased VA, ¹⁶¹ Dry eye. ¹⁶²
Other rheumatologic diseases	
Fibromyalgia	Dry eye, ⁴⁹ Scleritis, ^{163–165} Decreased retinal nerve fiber layer ¹⁶⁶

are not common. ON is the most common diagnosis and can be present in 1% of SLE patients,⁴⁵ which is similar to our results. Other uncommon diagnoses are PUK, scleritis, episcleritis, choroidopathy with serous detachments, orbit myositis, internuclear ophthalmoplegia, blepharospasm, and retinal necrosis.³⁹ None of our patients presented these diagnoses.

FM is a disease characterized by chronic and generalized musculoskeletal pain. The etiology of this disease is still unknown. Although it is not classified as an autoimmune disease, it is considered a rheumatologic disease.^{46,47} In our population FM was one of the most prevalent diseases, present in 22.71% of our patients. Ocular manifestations were present in 34.8%, being DE the most frequent (31.49%). In the same way, KCS was present in a significant proportion of these patients (15.46%). There is a debate in the literature about the association of FM with DE. Aykut et al⁴⁸ found that FM patients had increased corneal sensitivity and secondary eye discomfort related to dry eye disease, but there were no positive tests for dry eye disease. Contrarily, Vehof et al⁴⁹ found that FM has an OR of 2.2 for DE. This does not help to make a clear statement in the face of this debate, so we think that larger case-control studies should be done to support some of these data. Additionally, some of our patients with FM presented

uveitis, maculopathy, and ON as ocular manifestations. To the best of our knowledge, these ocular manifestations have not been previously reported. Although no statistically significant data relating to ocular manifestations and FM were found, novel related manifestations were described. These manifestations are an input to study a possible relationship between these variables in further research.

Ophthalmological symptoms and diseases related to other rheumatologic diseases that have been reported in the literature are shown in Table 5.

Limitations

It is well known that some drugs used for the treatment of rheumatological diseases can cause adverse effects or ocular toxicity, as in the case of chloroquine and corticosteroids.⁵⁰ However, to control this confounding bias, this investigation included a temporality variable in its analysis, to ensure the relationship between ocular manifestations and diseases and the rheumatological disease.

One of the most important limitations was the lack of ophthalmologists in the rheumatology center. General practitioners and a rheumatologist were the ones that documented the main symptomatology and evident ophthalmological signs at the physical examination.

When symptoms and/or signs were noted in the rheumatology consultation, patients usually assisted to an ophthalmological examination, and descriptions and findings were consigned in the patients' record. Nevertheless, this issue may generate an underestimation, resulting in a slight variation of the results.

Due to the medical records heterogeneity and the follow-up loss, diseases were newly classified according to the International Guidelines and the Tenth Edition of the International Classification of Diseases (ICD-10). The limitation lies in the difficulty of comparing some of the included diagnoses with other studies that used the ICD-9 classification.

Conclusion

In our population, almost a third of patients reported ocular involvement. It is crucial to know its prevalence and the most common manifestations among the different rheumatologic diseases to offer early specialist referral and timely treatment. Dry eye corresponded to the main ocular manifestation, which requires strict monitoring to prevent severe complications. A multidisciplinary approach allows the monitoring of the disease and shared decisions on adequate therapy, enriching the knowledge of both parts and achieving the main objective, helping the patient.

Abbreviations

ADLT, Alejandra de-la-Torre; AS, Ankylosing spondylitis; ANCA, Antineutrophil Cytoplasmic Antibodies; APS, Antiphospholipid Syndrome; AD, Autoimmune Disease; Ads, Autoimmune Diseases; CCG, Carlos Cifuentes-González; CLR, Carolina López-Rojas; CRAO, Central Retinal Artery Occlusion; CRVO, Central Retinal Vein Occlusion; DM, Dermatomyositis; DE, Dry Eye; EA, Enteropathic Arthritis; FMS, Fabien Mantilla-Sylvain; FM, Fibromyalgia; GCA, Giant Cell Arteritis; GD, Grave's disease; HT, Hashimoto Thyroiditis; HR, Hazard Ratio; HSP, Henoch-Schönlein purpura; HLA-B27, Human leukocyte antigen B27; IgA, Immunoglobulin A; IBD, Inflammatory Bowel Disease; JPTD, Juan Pablo Terreros-Dorado; JMO, Juliana Muñoz-Ortiz; JRG, Juliana Reyes-Guanes; JIA, Juvenile Idiopathic Arthritis; KCS, Keratoconjunctivitis Sicca; SL, Localized Scleroderma; LES, lupus erythematosus systemic; MCTD, Mixed Connective Tissue Disease; MS, Multiple Sclerosis; NMO, Neuromyelitis Optica; OR, Odds Ratio; ON, Optic Neuritis; PUK, Peripheral Ulcerative Keratitis; PUR, Pilar Uribe-Reina; PMR, Polymyalgia Rheumatica;

PM, Polymyositis; PsA, Psoriatic Arthritis; ReA, Reactive Arthritis; RS, Reiter Syndrome; AR, rheumatoid arthritis; RDMH, Rubén Darío Mantilla-Hernández; SS, Sjögren Syndrome; SSc, Systemic Sclerosis; TA, Takayasu Arteritis; TAO, Thyroid Associated Ophthalmopathy; AV, Visual Acuity; WZ, William Zambrano.

Data Sharing Statement

The datasets used and/or analyzed during the current study are available by the corresponding author on reasonable request.

Ethics Approval

This study adheres to the ethical principles for human research established by the Helsinki Declaration, the Belmont Report, and Colombian Resolution 008430 of 1993. The confidentiality of the information has been preserved based on the Habeas data law (Organic Law 1581 of 2012). This investigation was presented to the research ethics committee of the Escuela Superior de Oftalmología del Instituto Barraquer de América, Bogotá, Colombia. However, as it is a retrospective study and according to the policies of the institution, it did require a registration process but did not require an ethics committee approval process.

Acknowledgments

We thank Funinderma for providing the clinical records.

Author Contributions

All authors made substantial contributions to conception and design, acquisition of data, or analysis and interpretation of data; took part in drafting the article or revising it critically for important intellectual content; agreed to submit to the current journal; gave final approval of the version to be published; and agree to be accountable for all aspects of the work.

Disclosure

The authors declare that they have no competing interests in this work.

References

1. Anaya J-M, Corena R, Castiblanco J, Rojas-Villarraga A, Shoenfeld Y. The kaleidoscope of autoimmunity: multiple autoimmune syndromes and familial autoimmunity. *Expert Rev Clin Immunol*. 2007;3(4):623–635. doi:10.1586/1744666X.3.4.623
2. Anaya J-M. The autoimmune tautology. *Arthritis Res Ther*. 2010;12(6):147. doi:10.1186/ar3175

3. Selmi C, Brunetta E, Raimondo MG, Meroni PL. The X chromosome and the sex ratio of autoimmunity. *Autoimmun Rev*. 2012;11(6):A531–A537. doi:10.1016/j.autrev.2011.11.024
4. McCluskey P, Powell RJ. The eye in systemic inflammatory diseases. *The Lancet*. 2004;364(9451):2125–2133. doi:10.1016/S0140-6736(04)17554-5
5. Agustí A, Faner R. Systemic Inflammation and Comorbidities in Chronic Obstructive Pulmonary Disease. *Proc Am Thorac Soc*. 2012;9(2):43–46. doi:10.1513/pats.201108-050MS
6. Generali E, Cantarini L, Selmi C. Ocular Involvement in Systemic Autoimmune Diseases. *Clinic Rev Allerg Immunol*. 2015;49(3):263–270. doi:10.1007/s12016-015-8518-3
7. Afshari NA, Afshari MA, Foster CS. Inflammatory conditions of the eye associated with rheumatic diseases. *Curr Rheumatol Rep*. 2001;3(5):453–458. doi:10.1007/s11926-996-0017-3
8. Troncoso LL, Biancardi AL. Ophthalmic manifestations in patients with inflammatory bowel disease: a review. *World J Gastroenterol*. 2017;23(32):5836–5848. doi:10.3748/wjg.v23.i32.5836
9. Foster CS, Forstot SL, Wilson LA. Mortality Rate in Rheumatoid Arthritis Patients Developing Necrotizing Scleritis or Peripheral Ulcerative Keratitis: effects of Systemic Immunosuppression. *Ophthalmology*. 1984;91(10):1253–1263. doi:10.1016/S0161-6420(84)34160-4
10. Riley GP, Harrall RL, Watson PG, Cawston TE, Hazleman BL. Collagenase (MMP-1) and TIMP-1 in destructive corneal disease associated with rheumatoid arthritis. *Eye*. 1995;9(6):703–718. doi:10.1038/eye.1995.182
11. Kemeny-Beke A, Szodoray P. Ocular manifestations of rheumatic diseases. *Int Ophthalmol*. 2020;40(2):503–510. doi:10.1007/s10792-019-01183-9
12. Varma R, Vajaranant TS, Burkemper B, et al. Visual Impairment and Blindness in Adults in the United States: demographic and Geographic Variations From 2015 to 2050. *JAMA Ophthalmol*. 2016;134(7):802–809. doi:10.1001/jamaophthalmol.2016.1284
13. Bourne RRA, Jonas JB, Bron AM, et al. Prevalence and causes of vision loss in high-income countries and in Eastern and Central Europe in 2015: magnitude, temporal trends and projections. *Br J Ophthalmol*. 2018;102(5):575–585. doi:10.1136/bjophthalmol-2017-311258
14. Akpek EK, Bunya VY, Saldanha IJ. Sjögren's Syndrome: more Than Just Dry Eye. *Cornea*. 2019;38(5):658–661. doi:10.1097/ICO.0000000000001865
15. Kreutzmann A-K, Pannier S, Rojas-Perilla N, Schmid T, Templ M. The R Package emdi for Estimating and Mapping Regionally Disaggregated Indicators. *J Stat Soft*. 2019;91(7). doi:10.18637/jss.v091.i07
16. Levitt AE, McManus KT, McClellan AL, Davis JL, Goldhardt R, Galor A. Ocular Inflammation in the Setting of Concomitant Systemic Autoimmune Conditions in an Older Male Population. *Cornea*. 2015;34(7):762–767. doi:10.1097/ICO.0000000000000437
17. Ciurtin C, Cojocaru VM, Aramă S, Stoica V. Epidemiology of ocular involvement in autoimmune diseases. *Rom J Intern Med*. 2008;46(3):243–247.
18. Ausayakhun S, Louthrenoo W, Aupapong S. Ocular diseases in patients with rheumatic diseases. *J Med Assoc Thai*. 2002;85(8):855–862.
19. Pathanapitoon K, Tesavibul N, Choopong P, et al. Clinical manifestations of cytomegalovirus-associated posterior uveitis and panuveitis in patients without human immunodeficiency virus infection. *JAMA Ophthalmol*. 2013;131(5):638–645. doi:10.1001/jamaophthalmol.2013.2860
20. Adelowo OO, Akpabio AA, Oderinlo O, Okonkwo ON, Raphael J. Case Series and Literature Review of Ophthalmologic Disorders Seen in a Specialist Rheumatology Clinic in Lagos, Nigeria. *Ocul Immunol Inflamm*. 2019;27(6):905–911. doi:10.1080/09273948.2019.1611873
21. Turk MA, Hayworth JL, Nevskaya T, Pope JE. Ocular manifestations in rheumatoid arthritis, connective tissue disease and vasculitis: a systematic review and meta-analysis. *J Rheumatol*. 2020;48(1):25–34. doi:10.3899/jrheum.190768
22. Punjabi OS, Adyanthaya RS, Mhatre AD, Jehangir RP. Rheumatoid arthritis is a risk factor for dry eye in the Indian population. *Ophthalmic Epidemiol*. 2006;13(6):379–384. doi:10.1080/09286580600745969
23. Aboud S, Abd M. Ocular involvement and its manifestations in rheumatoid arthritis patients. *Maedica*. 2017;18:57–62. doi:10.4103/DJO.DJO_17_17
24. Vignesh APP, Srinivasan R. Ocular manifestations of rheumatoid arthritis and their correlation with anti-cyclic citrullinated peptide antibodies. *Clin Ophthalmol*. 2015;9:393–397. doi:10.2147/OPHTH.S77210
25. Stenstam T. On the Occurrence of Keratoconjunctivitis Sicca in Cases of Rheumatoid Arthritis. *Acta Med Scand*. 1947;127(1–2):130–148. doi:10.1111/j.0954-6820.1947.tb13134.x
26. Mody GM, Hill JC, Meyers OL. Keratoconjunctivitis sicca in rheumatoid arthritis. *Clin Rheumatol*. 1988;7(2):237–241. doi:10.1007/BF02204461
27. Cojocaru M, Cojocaru IM, Silosi I, Vrabie CD, Tanasescu R. Extra-articular Manifestations in Rheumatoid Arthritis. *Maedica*. 2010;5(4):286–291.
28. Harper SL, Foster CS. The ocular manifestations of rheumatoid disease. *Int Ophthalmol Clin*. 1998;38(1):1–19. doi:10.1097/00004397-199803810-00003
29. Bhadoria DP, Bhadoria P, Sundaram KR, Panda A, Malaviya AN. Ocular manifestations of rheumatoid arthritis. *J Indian Med Assoc*. 1989;87(6):134–135.
30. Lench F, Brémova A, Kankovax D, Streda A, Balik J. The Relation of Sjögren's Syndrome to Rheumatoid Arthritis. *Acta Rheumatol Scand*. 1964;10(1–4):297–304. doi:10.3109/rhe1.1964.10.issue-1-4.33
31. Reddy SC, Gupta SD, Jain IS, Deodhar SD. Ocular manifestations of rheumatoid arthritis. *Indian J Ophthalmol*. 1977;25(3):20–26.
32. Baer AN, Walitt B. Update on Sjögren Syndrome and Other Causes of Sicca in Older Adults. *Rheum Dis Clin North Am*. 2018;44(3):419–436. doi:10.1016/j.rdc.2018.03.002
33. Devauchelle-Pensec V, Mariette X, Jousse-Joulin S, et al. Treatment of primary Sjögren syndrome with rituximab: a randomized trial. *Ann Intern Med*. 2014;160(4):233–242. doi:10.7326/M13-1085
34. Brito-Zerón P, Acar-Denizli N, Zeher M, et al. Influence of geolocation and ethnicity on the phenotypic expression of primary Sjögren's syndrome at diagnosis in 8310 patients: a cross-sectional study from the Big Data Sjögren Project Consortium. *Ann Rheum Dis*. 2017;76(6):1042–1050. doi:10.1136/annrheum-dis-2016-209952
35. Parke AL, Buchanan WW. Sjögren's syndrome: history, clinical and pathological features. *Inflammopharmacology*. 1998;6(4):271–287. doi:10.1007/s10787-998-0012-6
36. Safonova TN, Iudina IV. Characteristics of keratoconjunctivitis sicca in Sjögren's disease and syndrome. *Ter Arkh*. 1988;60(4):30–31.
37. Friedlaender MH. Ocular manifestations of Sjögren's syndrome: keratoconjunctivitis sicca. *Rheum Dis Clin North Am*. 1992;18(3):591–608. doi:10.1016/S0889-857X(21)00318-5
38. Dammacco R. Systemic lupus erythematosus and ocular involvement: an overview. *Clin Exp Med*. 2018;18(2):135–149. doi:10.1007/s10238-017-0479-9
39. Papagiannuli E, Rhodes B, Wallace GR, Gordon C, Murray PI, Denniston AK. Systemic lupus erythematosus: an update for ophthalmologists. *Surv Ophthalmol*. 2016;61(1):65–82. doi:10.1016/j.survophthal.2015.06.003

40. Silpa-archa S, Lee JJ, Foster CS. Ocular manifestations in systemic lupus erythematosus. *Br J Ophthalmol*. 2016;100(1):135–141. doi:10.1136/bjophthalmol-2015-306629
41. Palejwala NV, Walia HS, Yeh S. Ocular manifestations of systemic lupus erythematosus: a review of the literature. *Autoimmune Dis*. 2012;2012:290898. doi:10.1155/2012/290898
42. Read RW. Clinical mini-review: systemic lupus erythematosus and the eye. *Ocul Immunol Inflamm*. 2004;12(2):87–99. doi:10.1080/09273940490895308
43. Jensen JL, Bergem HO, Gilboe IM, Husby G, Axéll T. Oral and ocular sicca symptoms and findings are prevalent in systemic lupus erythematosus. *J Oral Pathol Med*. 1999;28(7):317–322. doi:10.1111/j.1600-0714.1999.tb02047.x
44. Steinberg AD, Talal N. The coexistence of Sjögren's syndrome and systemic lupus erythematosus. *Ann Intern Med*. 1971;74(1):55–61. doi:10.7326/0003-4819-74-1-55
45. Stafford-Brady FJ, Urowitz MB, Gladman DD, Easterbrook M. Lupus retinopathy. Patterns, associations, and prognosis. *Arthritis Rheum*. 1988;31(9):1105–1110. doi:10.1002/art.1780310904
46. Clauw DJ. Fibromyalgia: a clinical review. *JAMA*. 2014;311(15):1547–1555. doi:10.1001/jama.2014.3266
47. Goldenberg DL. Fibromyalgia syndrome. An emerging but controversial condition. *JAMA*. 1987;257(20):2782–2787. doi:10.1001/jama.1987.03390200122026
48. Aykut V, Elbay A, Çigdem Uçar I, et al. Corneal sensitivity and subjective complaints of ocular pain in patients with fibromyalgia. *Eye*. 2018;32(4):763–767. doi:10.1038/eye.2017.275
49. Vehof J, Snieder H, Jansonius N, Hammond CJ. Prevalence and risk factors of dry eye in 79,866 participants of the population-based Lifelines cohort study in the Netherlands. *Ocul Surf*. 2020. doi:10.1016/j.jtos.2020.04.005
50. Peponis V, Kyttaris V, Chalkiadakis S, Bonovas S, Sitaras N. Review: ocular side effects of anti-rheumatic medications: what a rheumatologist should know. *Lupus*. 2010;19(6):675–682. doi:10.1177/0961203309360539
51. Gilboe I-M, Kvien TK, Uhlig T, Husby G. Sicca symptoms and secondary Sjögren's syndrome in systemic lupus erythematosus: comparison with rheumatoid arthritis and correlation with disease variables. *Ann Rheum Dis*. 2001;60(12):1103–1109. doi:10.1136/ard.60.12.1103
52. Brun JG, Madland TM, Jonsson R. A prospective study of sicca symptoms in patients with rheumatoid arthritis. *Arthritis Care Res*. 2003;49(2):187–192. doi:10.1002/art.10999
53. Fousekis FS, Katsanos A, Katsanos KH, Christodoulou DK. Ocular manifestations in celiac disease: an overview. *Int Ophthalmol*. 2020;40(4):1049–1054. doi:10.1007/s10792-019-01254-x
54. Alarcón-Segovia D, Díaz-Jouanen E, Fishbein E. Features of Sjögren's Syndrome in Primary Biliary Cirrhosis. *Ann Intern Med*. 1973;79(1):31–36. doi:10.7326/0003-4819-79-1-31
55. Gomes B, Santhiago MR, Magalhães P, Kara-Junior N. Ocular findings in patients with systemic sclerosis. *Clinics*. 2011;66(3):379–385. doi:10.1590/S1807-59322011000300003
56. Szucs G, Szekanez Z, Aszalos Z, et al. A Wide Spectrum of Ocular Manifestations Signify Patients with Systemic Sclerosis. *Ocul Immunol Inflamm*. 2019;1–9. doi:10.1080/09273948.2019.1657467
57. Tailor R, Gupta A, Herrick A, Kwartz J. Ocular Manifestations of Scleroderma. *Surv Ophthalmol*. 2009;54(2):292–304. doi:10.1016/j.survophthal.2008.12.007
58. Horan EC. Ophthalmic manifestations of progressive systemic sclerosis. *Br J Ophthalmol*. 1969;53(6):388–392. doi:10.1136/bjo.53.6.388
59. West RH, Barnett AJ. Ocular involvement in scleroderma. *Br J Ophthalmol*. 1979;63(12):845–847. doi:10.1136/bjo.63.12.845
60. Waszczykowska A, Goś R, Waszczykowska E, Dzikowska-Bartkowiak B, Jurowski P. Clinical research Prevalence of ocular manifestations in systemic sclerosis patients. *Arch Med Sci*. 2013;9(6):1107–1113. doi:10.5114/aoms.2013.39217
61. Zulian F, Vallongo C, Woo P, et al. Localized scleroderma in childhood is not just a skin disease. *Arthritis Rheum*. 2005;52(9):2873–2881. doi:10.1002/art.21264
62. Lythgoe H, Almeida B, Bennett J, et al. Multi-centre national audit of juvenile localised scleroderma: describing current UK practice in disease assessment and management. *Pediatric Rheumatol*. 2018;16(1):80. doi:10.1186/s12969-018-0295-0
63. Allanore Y, Parc C, Monnet D, Brézin AP, Kahan A. Increased prevalence of ocular glaucomatous abnormalities in systemic sclerosis. *Ann Rheum Dis*. 2004;63(10):1276–1278. doi:10.1136/ard.2003.013540
64. Kim J-H, Joo Y-B, Kim J, Min J-K. A case of hypertrophic cranial pachymeningitis presenting with scleritis in a patient with undifferentiated connective tissue disease. *J Korean Med Sci*. 2010;25(6):966–969. doi:10.3346/jkms.2010.25.6.966
65. Protti A, Erminio C, Piccolo I, Spreafico C, Colombo F, Ghezzi A. An unusual case with relapsing neuromyelitis optica associated with undifferentiated connective tissue disease. *Neurol Sci*. 2004;25(Suppl 4):S383–385. doi:10.1007/s10072-004-0348-7
66. Colon LE, Enzenauer RJ. Corneal thinning as the sole manifestation of active undifferentiated connective tissue disease. *South Med J*. 1990;83(1):48–50. doi:10.1097/00007611-199001000-00015
67. Chylack LT, Bienfang DC, Bellows AR, Stillman JS. Ocular Manifestations of Juvenile Rheumatoid Arthritis. *Am J Ophthalmol*. 1975;79(6):1026–1033. doi:10.1016/0002-9394(75)90689-3
68. Heiligenhaus A, Niewerth M, Ganser G, Heinz C, Minden K. German Uveitis in Childhood Study Group. Prevalence and complications of uveitis in juvenile idiopathic arthritis in a population-based nation-wide study in Germany: suggested modification of the current screening guidelines. *Rheumatology*. 2007;46(6):1015–1019. doi:10.1093/rheumatology/kem053
69. Latif EMAE, Derini GFE. Study of the different ocular manifestations in children with juvenile idiopathic arthritis. *J Egyptian Ophthalmol Soc*. 2017;110(2):31. doi:10.4103/ejos.ejos_15_17
70. EL-Shereef RR, Lofty G, Shawkat A. Ocular Manifestation of Juvenile Idiopathic Arthritis and its Relation to Disease Activity. *J Arthritis*. 2014;3(3):137. doi:10.4172/2167-7921.1000137
71. Alarcón-Segovia D. Symptomatic Sjögren's syndrome in mixed connective tissue disease. *J Rheumatol*. 1976;3(2):191–195.
72. Domngang Noche C, Kagmeni G, Dohvoma V, Bella AL, Ebana Mvogo C, Singwe-Ngandeu M. Ophthalmic Manifestations in Chronic Inflammatory Rheumatic Diseases at a Referral Hospital of Yaounde, Cameroon. *Ocul Immunol Inflamm*. 2018;26(2):259–264. doi:10.1080/09273948.2016.1212078
73. Graf WD, Milstein JM, Sherry DD. Stroke and mixed connective tissue disease. *J Child Neurol*. 1993;8(3):256–259. doi:10.1177/088307389300800309
74. Mimura T, Usui T, Amano S, et al. Retinal vasculitis and vitreous hemorrhage associated with mixed connective tissue disease: retinal vasculitis in MCTD. *Int Ophthalmol*. 2005;26(4–5):159–161. doi:10.1007/s10792-006-9015-8
75. Nadeau SE. Neurologic manifestations of connective tissue disease. *Neurol Clin*. 2002;20(1):151–178. doi:10.1016/s0733-8619(03)00057-4
76. Hunter DG. Ocular manifestations of sarcoidosis. In: Albert DM, Jakobiec FA, editors. *Principles and Practice of Ophthalmology*. 1994:443–450.
77. Ohara K, Okubo A, Sasaki H, Kamata K. Intraocular manifestations of systemic sarcoidosis. *Jpn J Ophthalmol*. 1992;36(4):452–457.

78. Atmaca LS, Atmaca-Sönmez P, Idil A, Kumbasar OO, Celik G. Ocular involvement in sarcoidosis. *Ocul Immunol Inflamm.* 2009;17(2):91–94. doi:10.1080/09273940802596526
79. Pasadhika S, Rosenbaum JT. Ocular Sarcoidosis. *Clin Chest Med.* 2015;36(4):669–683. doi:10.1016/j.ccm.2015.08.009
80. Matsou A, Tsaousis KT. Management of chronic ocular sarcoidosis: challenges and solutions. *Clin Ophthalmol.* 2018;12:519–532. doi:10.2147/OPHTH.S128949
81. Saari R, Lahti R, Saari KM, et al. Frequency of rheumatic diseases in patients with acute anterior uveitis. *Scand J Rheumatol.* 1982;11(2):121–123. doi:10.3109/03009748209098175
82. Stolwijk C. Prevalence of extra-articular manifestations in patients with ankylosing spondylitis: a systematic review and meta-analysis. *Ann Rheum Dis.* 2015;74(1):65–73. doi:10.1136/annrheumdis-2013-203582
83. Zeboulon N, Dougados M, Gossec L. Prevalence and characteristics of uveitis in the spondyloarthropathies: a systematic literature review. *Ann Rheum Dis.* 2008;67(7):955–959. doi:10.1136/ard.2007.075754
84. Marsovszky L, Németh J, Resch MD, et al. Corneal Langerhans cell and dry eye examinations in ankylosing spondylitis. *Innate Immun.* 2014;20(5):471–477. doi:10.1177/1753425913498912
85. Abbouda A, Abicca I, Fabiani C, et al. Psoriasis and Psoriatic Arthritis-Related Uveitis: different Ophthalmological Manifestations and Ocular Inflammation Features. *Semin Ophthalmol.* 2017;32(6):715–720. doi:10.3109/08820538.2016.1170161
86. Lima FBF, Abalem MF, Ruiz DG, et al. Prevalence of eye disease in Brazilian patients with psoriatic arthritis. *Clinics.* 2012;67(3):249–253. doi:10.6061/clinics/2012(03)08
87. Turk M, Hayworth J, Nevskaya T, Pope J. Sat0352 the Frequency of Ocular Manifestations in Patients with Adult Vs. Childhood Spondyloarthritis. *Ann Rheum Dis.* 2019;78(Suppl2):1256. doi:10.1136/annrheumdis-2019-eular.2434
88. Malaviya AN, Agrawal N, Patil NS. Clinical characteristics of peripheral spondyloarthritis without psoriasis, inflammatory enteropathy or preceding infection, from a single rheumatology clinic in northern India. *Clin Rheumatol.* 2017;36(11):2613–2618. doi:10.1007/s10067-017-3720-8
89. Mintz R, Feller ER, Bahr RL, Shah SA. Ocular Manifestations of Inflammatory Bowel Disease. *Inflamm Bowel Dis.* 2004;10(2):135–139. doi:10.1097/00054725-200403000-00012
90. Felekis T, Katsanos K, Kitsanou M, et al. Spectrum and Frequency of Ophthalmologic Manifestations in Patients with Inflammatory Bowel Disease: a Prospective Single-Center Study. *Inflamm Bowel Dis.* 2009;15(1):29–34. doi:10.1002/ibd.20584
91. Faez S, Lobo A-M, Unizony SH, Stone JH, Papaliodis GN, Sobrin L. Ocular inflammatory disease in patients with polymyalgia rheumatica: a case series and review of the literature. *Clin Rheumatol.* 2016;35(1):251–258. doi:10.1007/s10067-014-2558-6
92. Molina N, Gonzalez-Gonzalez LA, Doctor PP, Tauber J, Foster CS. Clinical Characteristics of a Large Cohort of Patients with Scleritis and Episcleritis. *Ophthalmology.* 2012;119(1):43–50. doi:10.1016/j.ophtha.2011.07.013
93. Arai T, Tanaka R, Kaburaki T. Ocular Inflammation Associated with Polymyalgia Rheumatica without Concomitant Giant-Cell Arteritis: a Report of Three Cases. *Ocul Immunol Inflamm.* 2018;26(5):779–782. doi:10.1080/09273948.2017.1278776
94. Sobolewska B, Zierhut M. Dermatomyositis. In: Zierhut M, Pavesio C, Ohno S, Orefice F, Rao NA, editors. *Intraocular Inflammation.* Berlin, Heidelberg: Springer; 2016:815–819. doi:10.1007/978-3-540-75387-2_69
95. Kahaly GJ, Diana T, Glang J, Kanitz M, Pitz S, König J. Thyroid Stimulating Antibodies Are Highly Prevalent in Hashimoto's Thyroiditis and Associated Orbitopathy. *J Clin Endocrinol Metab.* 2016;101(5):1998–2004. doi:10.1210/jc.2016-1220
96. Kan E, Kılıçkan E, Ecemiş G, Beyazyıldız E, Çolak R. Presence of Dry Eye in Patients with Hashimoto's Thyroiditis. *J Ophthalmol.* 2014;2014:754923. doi:10.1155/2014/754923
97. Altin Ekin M, Karadeniz Ugurlu S, Egrilmez ED, Oruk GG. Ocular Surface Changes in Hashimoto's Thyroiditis Without Thyroid Ophthalmopathy. *Eye Contact Lens.* 2020. doi:10.1097/ICL.0000000000000686
98. Gharib S, Moazezi Z, Bayani MA. Prevalence and severity of ocular involvement in Graves' disease according to sex and age: a clinical study from Babol, Iran. *Caspian J Intern Med.* 2018;9(2):178–183. doi:10.22088/cjim.9.2.178
99. Tanda ML, Piantanida E, Liparulo L, et al. Prevalence and natural history of Graves' orbitopathy in a large series of patients with newly diagnosed graves' hyperthyroidism seen at a single center. *J Clin Endocrinol Metab.* 2013;98(4):1443–1449. doi:10.1210/jc.2012-3873
100. Sayin N, Kara N, Pekel G. Ocular complications of diabetes mellitus. *World J Diabetes.* 2015;6(1):92–108. doi:10.4239/wjd.v6.i1.92
101. Ljubimov AV. Diabetic complications in the cornea. *Vision Res.* 2017;139:138–152. doi:10.1016/j.visres.2017.03.002
102. Cousen P, Cackett P, Bennett H, Swa K, Dhillon B. Tear production and corneal sensitivity in diabetes. *J Diabetes Complicat.* 2007;21(6):371–373. doi:10.1016/j.jdiacomp.2006.05.008
103. Asherson RA, Merry P, Acheson JF, Harris EN, Hughes GR. Antiphospholipid antibodies: a risk factor for occlusive ocular vascular disease in systemic lupus erythematosus and the "primary" antiphospholipid syndrome. *Ann Rheum Dis.* 1989;48(5):358–361. doi:10.1136/ard.48.5.358
104. Demirci FY, Küçükkaya R, Akarçay K, et al. Ocular involvement in primary antiphospholipid syndrome. Ocular involvement in primary APS. *Int Ophthalmol.* 1998;22(6):323–329. doi:10.1023/a:1006305705080
105. Cervera R, Boffa M-C, Khamashta MA, Hughes GRV. The Euro-Phospholipid project: epidemiology of the antiphospholipid syndrome in Europe. *Lupus.* 2009;18(10):889–893. doi:10.1177/0961203309106832
106. Castañón C, Amigo M-C, Bañales JL, Nava A, Reyes PA. Ocular Vaso-occlusive Disease in Primary Antiphospholipid Syndrome. *Ophthalmology.* 1995;102(2):256–262. doi:10.1016/S0161-6420(95)31028-7
107. Yehudai D, Shoenfeld Y, Toubi E. Looking into the eyes of patients with antiphospholipid syndrome. *Clin Rev Allergy Immunol.* 2007;32(2):192–197. doi:10.1007/s12016-007-0002-2
108. Pulido JS, Ward LM, Fishman GA, Goodwin JA, Froelich CJ, Sanghvi JP. Antiphospholipid antibodies associated with retinal vascular disease. *Retina.* 1987;7(4):215–218. doi:10.1097/00006982-198707040-00002
109. Levine SR, Brey RL. Neurological aspects of antiphospholipid antibody syndrome. *Lupus.* 1996;5(5):347–353. doi:10.1177/096120339600500503
110. Miserocchi E, Baltatzis S, Foster CS. Ocular features associated with anticardiolipin antibodies: a descriptive study. *Am J Ophthalmol.* 2001;131(4):451–456. doi:10.1016/S0002-9394(00)00884-9
111. Takkar B, Khokhar S, Kumar U, Venkatesh P. Necrotising scleritis, keratitis and uveitis in primary antiphospholipid syndrome. *BMJ Case Rep.* 2018;2018. doi:10.1136/bcr-2017-220647
112. Majji AB, Bhatia K, Mathai A. Spontaneous bilateral peripapillary, subhyaloid and vitreous hemorrhage with severe anemia secondary to idiopathic thrombocytopenic purpura. *Indian J Ophthalmol.* 2010;58(3):234–236. doi:10.4103/0301-4738.62651
113. Shah PA, Yang SS, Fung WE. Idiopathic Thrombocytopenic Purpura With Massive Subretinal Hemorrhage. *Arch Ophthalmol.* 2005;123(11):1612–1613. doi:10.1001/archophth.123.11.1612

114. Awh CC, Modjtahedi BS, Elliott D. Purtscher's retinopathy as the presenting manifestation of immune thrombocytopenic purpura. *Am J Ophthalmol Case Rep.* 2017;6:77–80. doi:10.1016/j.ajoc.2017.03.001
115. Chiu S, Lim B, Chan N Progressive Retinopathy In Adult Onset Idiopathic Thrombocytopenia Purpura. 2005. Available from: <https://www.aaopt.org/detail/knowledge-base-article/progressive-retinopathy-adult-onset-idiopathic-thrombocytopenia-purpura>. Accessed July 6, 2020.
116. Karagiannis D, Gregor Z. Valsalva retinopathy associated with idiopathic thrombocytopenic purpura and positive antiphospholipid antibodies. *Eye.* 2006;20(12):1447–1449. doi:10.1038/sj.eye.6702313
117. Honig SE, Srinivasan A, Shields CL. Suprachoroidal Hemorrhage Simulating Melanoma in Idiopathic Thrombocytopenic Purpura. *Ocul Oncol Pathol.* 2019;5(3):162–166. doi:10.1159/000490390
118. Foulds WS, Chisholm IA, Stewart JB, Wilson TM. The Optic Neuropathy of Pernicious Anemia. *Arch Ophthalmol.* 1969;82(4):427–432. doi:10.1001/archophth.1969.00990020429001
119. Hamilton HE, Ellis PP, Sheets RF. Visual Impairment due to Optic Neuropathy in Pernicious Anemia: report of a Case and Review of the Literature. *Blood.* 1959;14(4):378–385. doi:10.1182/blood.V14.4.378.378
120. Troncoso J, Mancall EL, Schatz NJ. Visual Evoked Responses in Pernicious Anemia. *Arch Neurol.* 1979;36(3):168–169. doi:10.1001/archneur.1979.00500390086010
121. Lerman S, Feldmahn AL. Centrocecal Scotomata as the Presenting Sign in Pernicious Anemia. *Arch Ophthalmol.* 1961;65(3):381–385. doi:10.1001/archophth.1961.01840020383011
122. Ellis PP, Hamilton H. Retrobulbar Neuritis in Pernicious Anemia*. *Am J Ophthalmol.* 1959;48(1):95–97. doi:10.1016/0002-9394(59)90291-0
123. Chew FLM, Tajunisah I. Retinal phlebitis associated with autoimmune hemolytic anemia. *Ocul Immunol Inflamm.* 2009;17(6):394–395. doi:10.3109/09273940903260204
124. Oner A, Ozkiris A, Dogan H, Erkilic K, Karakucuk M. BILATERAL MACULAR HEMORRHAGE ASSOCIATED WITH AUTOIMMUNE HEMOLYTIC ANEMIA. *RETINA.* 2005;25(8):1089–1090. doi:10.1097/00006982-200512000-00018
125. Sharma A, Dhooria A, Aggarwal A, Rath M, Chandran V. Connective Tissue Disorder-Associated Vasculitis. *Curr Rheumatol Rep.* 2016;18(6):31. doi:10.1007/s11926-016-0584-x
126. Schmidt D, Lagrèze W, Vaith P. Ophthalmoscopic findings in 3 patients with panarteritis nodosa and review of the literature. *Klin Monbl Augenheilkd.* 2001;218(1):44–50. doi:10.1055/s-2001-11260
127. Akova YA, Jabbur NS, Foster CS. Ocular Presentation of Polyarteritis Nodosa: clinical Course and Management with Steroid and Cytotoxic Therapy. *Ophthalmology.* 1993;100(12):1775–1781. doi:10.1016/S0161-6420(93)31405-3
128. Miyanaga M, Takase H, Ohno-Matsui K. Anti-Neutrophil Cytoplasmic Antibody-Associated Ocular Manifestations in Japan: a Review of 18 Patients. *Ocul Immunol Inflamm.* 2020;1–6. doi:10.1080/09273948.2020.1712432
129. Razzak A, Kassimi A, Mchachi A, et al. Œil et Maladie de Behçet: profil épidémiologique, clinique, thérapeutique et évolutif. *Pan Afr Med J.* 2019;33. doi:10.11604/pamj.2019.33.116.17111
130. Paovic J, Paovic P, Sredovic V. Behcet's Disease: systemic and Ocular Manifestations. *Biomed Res Int.* 2013;2013. doi:10.1155/2013/247345
131. Cullen JF, Coleiro JA. Ophthalmic complications of giant cell arteritis. *Surv Ophthalmol.* 1976;20(4):247–260. doi:10.1016/0039-6257(76)90224-1
132. McCluskey P, Powell RJ. The eye in systemic inflammatory diseases. *The Lancet.* 2004;364(9451):2125–2133. doi:10.1016/S0140-6736(04)17554-5
133. Sook Chun Y, Park S-J, Kipark I, Chung H, Lee J. THE CLINICAL AND OCULAR MANIFESTATIONS OF TAKAYASU ARTERITIS. *RETINA.* 2001;21(2):132–140. doi:10.1097/00006982-200104000-00006
134. Muqit MMK, Gallagher MJ, Gavin M, Roberts F, Jardine AG. Henoch-Schönlein purpura with keratitis and granulomatous anterior uveitis. *Br J Ophthalmol.* 2005;89(9):1221–1222. doi:10.1136/bjo.2004.064519
135. Chuah J, Meaney T. Anterior ischaemic optic neuropathy secondary to Henoch-Schönlein Purpura. *Eye.* 2005;19(9):1028. doi:10.1038/sj.eye.6701764
136. Nicholson L, Mathews D. Bilateral cystoid macular oedema and cotton wool spots associated with Henoch-Schönlein purpura. *Case Reports.* 2013;2013:bcr2013200159. doi:10.1136/bcr-2013-200159
137. Lorentz WB, Weaver RG. Eye Involvement in Anaphylactoid Purpura. *Am J Dis Child.* 1980;134(5):524–525. doi:10.1001/archpedi.1980.02130170074027
138. Erbagci I, Erbagci Z, Gungor K, Bekir N. Ocular anterior segment pathologies and tear film changes in patients with psoriasis vulgaris. *Acta Med Okayama.* 2014.
139. Chandran NS, Greaves M, Gao F, Lim L, Cheng BCL. Psoriasis and the eye: prevalence of eye disease in Singaporean Asian patients with psoriasis. *J Dermatol.* 2007;34(12):805–810. doi:10.1111/j.1346-8138.2007.00390.x
140. Reed WB, Becker SW. Psoriasis and Arthritis. *AMA Arch Derm.* 1960;81(4):577–585. doi:10.1001/archderm.1960.03730040081015
141. Cruz NFSD, Brandão LS, Cruz SFSD, Cruz SASD, Pires CAA, Carneiro FRO. Ocular manifestations of psoriasis. *Arq Bras Oftalmol.* 2018;81(3):219–225. doi:10.5935/0004-2749.20180044
142. Baskan EB, Baykara M, Ercan İ, Tunali S, Yucel A. Vitiligo and ocular findings: a study on possible associations. *J Eur Acad Dermatol Venereol.* 2006;20(7):829–833. doi:10.1111/j.1468-3083.2006.01655.x
143. Biswas G, Barbhuiya JN, Biswas MC, Islam MN, Dutta S. Clinical pattern of ocular manifestations in vitiligo. *J Indian Med Assoc.* 2003;101(8):478–480.
144. Dogan AS, Atacan D, Durmazlar SPK, Acar M, Gurdal C. Evaluation of dry eye findings in patients with vitiligo. *Pak J Med Sci.* 2015;31(3):587–591. doi:10.12669/pjms.313.6926
145. España A, Iranzo P, Herrero-González J, Mascaro JM, Suárez R. Ocular involvement in pemphigus vulgaris – a retrospective study of a large Spanish cohort. *JDDG.* 2017;15(4):396–403. doi:10.1111/ddg.13221
146. Foster CS. Cicatricial pemphigoid. *Trans Am Ophthalmol Soc.* 1986;84:527–663.
147. Citirik M, Berker N, Kacar S, Kekilli M. Ocular Findings in Patients with Autoimmune Liver Disease. *Ocul Immunol Inflamm.* 2012;20(6):438–442. doi:10.3109/09273948.2012.719994
148. Kamal A, Bhan A, Murray PI. Uveitis with autoimmune hepatic disorders. *Ocul Immunol Inflamm.* 2001;9(4):267–272. doi:10.1076/ocii.9.4.267.3960
149. The clinical profile of optic neuritis. Experience of the Optic Neuritis Treatment Trial. Optic Neuritis Study Group. *Arch Ophthalmol.* 1991;109(12):1673–1678. doi:10.1001/archophth.1991.01080120057025
150. Atkins EJ, Bioussé V, Newman NJ. Optic neuritis. *Semin Neurol.* 2007;27(3):211–220. doi:10.1055/s-2007-979683
151. Miller D, Barkhof F, Montalban X, Thompson A, Filippi M. Clinically isolated syndromes suggestive of multiple sclerosis, part I: natural history, pathogenesis, diagnosis, and prognosis. *Lancet Neurol.* 2005;4(5):281–288. doi:10.1016/S1474-4422(05)70071-5
152. Graves J, Balcer LJ. Eye disorders in patients with multiple sclerosis: natural history and management. *Clin Ophthalmol.* 2010;4:1409–1422. doi:10.2147/OPHT.S6383

153. Müri RM, Meienberg O. The Clinical Spectrum of Internuclear Ophthalmoplegia in Multiple Sclerosis. *Arch Neurol*. 1985;42(9):851–855. doi:10.1001/archneur.1985.04060080029011
154. Kardes E, Sezgin Akcay BI, Bozkurt K, Unlu C, Erdogan G, Akcali G. Clinical characteristics of intermediate uveitis in adult Turkish patients. *Int J Ophthalmol*. 2015;8(4):759–763. doi:10.3980/j.issn.2222-3959.2015.04.21
155. Nilsson P, Larsson E-M, Maly-Sundgren P, Perfekt R, Sandberg-Wollheim M. Predicting the outcome of optic neuritis: evaluation of risk factors after 30 years of follow-up. *J Neurol*. 2005;252(4):396–402. doi:10.1007/s00415-005-0655-9
156. Merabtene L, Vignal Clermont C, Deschamps R. Neuropathie optique dans le syndrome des anticorps anti MOG positif. *J Français d'Ophtalmologie*. 2019;42(10):1100–1110. doi:10.1016/j.jfo.2019.06.006
157. Levin MH, Bennett JL, Verkman AS. OPTIC NEURITIS IN NEUROMYELITIS OPTICA. *Prog Retin Eye Res*. 2013;36:159–171. doi:10.1016/j.preteyeres.2013.03.001
158. Sun H, Cui S, Gao F, et al. Eye movement abnormalities in AQP4-IgG positive neuromyelitis optica spectrum disorder. *J Neurol Sci*. 2018;384:91–95. doi:10.1016/j.jns.2017.11.033
159. Gilhus NE, Tzartos S, Evoli A, Palace J, Burns TM, Verschuuren JJGM. Myasthenia gravis. *Nat Rev Dis Primers*. 2019;5(1):30. doi:10.1038/s41572-019-0079-y
160. Gilhus NE, Verschuuren JJ. Myasthenia gravis: subgroup classification and therapeutic strategies. *Lancet Neurol*. 2015;14(10):1023–1036. doi:10.1016/S1474-4422(15)00145-3
161. Roh HS, Lee SY, Yoon JS. Comparison of Clinical Manifestations between Patients with Ocular Myasthenia Gravis and Generalized Myasthenia Gravis. *Korean J Ophthalmol*. 2011;25(1):1–7. doi:10.3341/kjo.2011.25.1.1
162. Wang T-J, Wang I-J, Hu -C-C, Lin H-C. Comorbidities of dry eye disease: a nationwide population-based study. *Acta Ophthalmol*. 2012;90(7):663–668. doi:10.1111/j.1755-3768.2010.01993.x
163. Zdebik N, Zdebik A, Bogusławska J, Przeździecka-Dolyk J, Turno-Kręcicka A. Fibromyalgia Syndrome and Eye – a review. *Surv Ophthalmol*. 2020. doi:10.1016/j.survophthal.2020.05.006
164. Fan N, Florakis G. Scleritis Associated with the Fibromyalgia Syndrome. *Cornea*. 1996;15(6):637–638. doi:10.1097/00003226-199611000-00017
165. Chow K, Emara B. Necrotizing scleritis and fibromyalgia: a potential link? *Can J Ophthalmol*. 2008;43(1):117–118. doi:10.3129/i07-207
166. Pilar Bambo M, Garcia-Martin E, Gutierrez-Ruiz F, et al. Study of perfusion changes in the optic disc of patients with fibromyalgia syndrome using new colorimetric analysis software. *J Français d'Ophtalmologie*. 2015;38(7):580–587. doi:10.1016/j.jfo.2015.01.010

Clinical Ophthalmology

Dovepress

Publish your work in this journal

Clinical Ophthalmology is an international, peer-reviewed journal covering all subspecialties within ophthalmology. Key topics include: Optometry; Visual science; Pharmacology and drug therapy in eye diseases; Basic Sciences; Primary and Secondary eye care; Patient Safety and Quality of Care Improvements. This journal is indexed on PubMed

Central and CAS, and is the official journal of The Society of Clinical Ophthalmology (SCO). The manuscript management system is completely online and includes a very quick and fair peer-review system, which is all easy to use. Visit <http://www.dovepress.com/testimonials.php> to read real quotes from published authors.

Submit your manuscript here: <https://www.dovepress.com/clinical-ophthalmology-journal>