




Hutchinson–Gilford Progeria Syndrome: Clinical and Molecular Characterization

This article was published in the following Dove Press journal:
The Application of Clinical Genetics

Harry Pachajoa ^{1,2}
 Angelica Claros-Hulbert^{3,4}
 Ximena García-Quintero^{3,4}
 Lina Perafan ¹
 Andres Ramirez⁵
 Andres F Zea-Vera ⁶

¹Faculty of Health Sciences, Congenital Anomalies and Rare Diseases Investigation Center (CIACER), Universidad Icesi, Cali, Colombia;

²Genetic Department, Fundacion Valle del Lili, Cali, Colombia; ³Pediatric Palliative Care Department, Fundacion Valle del Lili, Cali, Colombia; ⁴Clinical Investigation Center (CIC), Fundacion Valle del Lili, Cali, Colombia; ⁵Faculty of Health Sciences, Praxis Jessen² + Kollegen, Berlin, Germany; ⁶Faculty of Health Sciences, Universidad del Valle, Cali, Colombia

Abstract: Hutchinson–Gilford progeria syndrome (HGPS) is a rare congenital disease caused by mutations in the *LMNA* gene. Children with HGPS are phenotypically characterized by lipodystrophy, short height, low body weight, scleroderma, reduced joint mobility, osteolysis, senile facial features, and cardiovascular compromise that usually lead to death. We aimed to describe the case of a patient who reached above-average age expectancy for children with HGPS in Latin America and describe the clinical and molecular characteristics of the patient. A 14-year-old female patient was presented with progeria-compatible phenotypic characteristics. HGPS was confirmed via *LMNA* gene sequencing that detected a heterozygous c.1824C>T (p. Gly608Gly) mutation. The primary aim is to describe the HGPS case, the molecular gene mutation finding, and make a short review of the limited available treatment options for children with HGPS. Such as the farnesyl transferase inhibitors in conjunction with other pharmacological therapies that have insinuated improvement in health, and survival rate.

Keywords: HGPS, progeria, premature aging, genetic assessment, laminopathy, treatment

Introduction

Hutchinson–Gilford progeria syndrome (HGPS) is a rare sporadic autosomal dominant segmental premature aging disease, with a prevalence of 1 in 20 million births in the United States.¹ Associated with de novo missense heterozygous mutations of the *LMNA* gene in most cases.^{2,3}

Little is known of the prevalence of HGPS in middle-income-countries, but in 2013, there was a report of 16 cases in Central and South America⁴ that described a life expectancy of 13 years of age. Taking this into account we will describe the clinical and molecular characterization of a female patient with HGPS that reached above-average age expectancy in Latin America, and review some available treatment options.

Case Report

A 14-year-old female previously diagnosed with HGPS was the firstborn child of non-related, healthy parents, with no previous family genetic disorders and a healthy 9-year-old sibling. The mother was aged 20 years during conception, and the father was aged 26 years. Normal weight and height data were recorded throughout pregnancy. According to the parents, the patient appeared to be a healthy newborn, and the patient's development and growth was normal until her second year of age.

Subsequently, she had trouble gaining weight, even with an adequate diet, started losing hair, and her skin thickened and hardened. Her cognitive development

Correspondence: Harry Pachajoa
Tel +57 3005757597
Email harry.pachajoa@fvl.org.co

was normal until she was 13 years old, when she had to stop school owing to Chikungunya viral infection that triggered secondary medical conditions.

The physical examination of our patient was compatible with a classic progeria phenotype she had alopecia, posterior low hair implantation with prominent scalp veins and eyes, beaked nose, micrognathia, partial anodontia, and senile facial features. Her thorax had “rosary” costal grating, and abdominal outpouching, with the absence of subcutaneous fat. Genitals were normal. Skin showed

altered skin pigment, with scleroderma. Her extremities presented with tufting of fingers, osteoarthritis, and joint fibrosis (Figure 1).

Additionally, she had dilated cardiomyopathy, severe aortic and mitral valve insufficiency, congestive heart failure, severe insulin resistance and, altered lipid metabolism. Owing to these complications, she was receiving congestive heart failure treatment: furosemide, digoxin, and propranolol, and had concomitant follow-ups with pediatric gastroenterology, endocrinology, and pediatric palliative



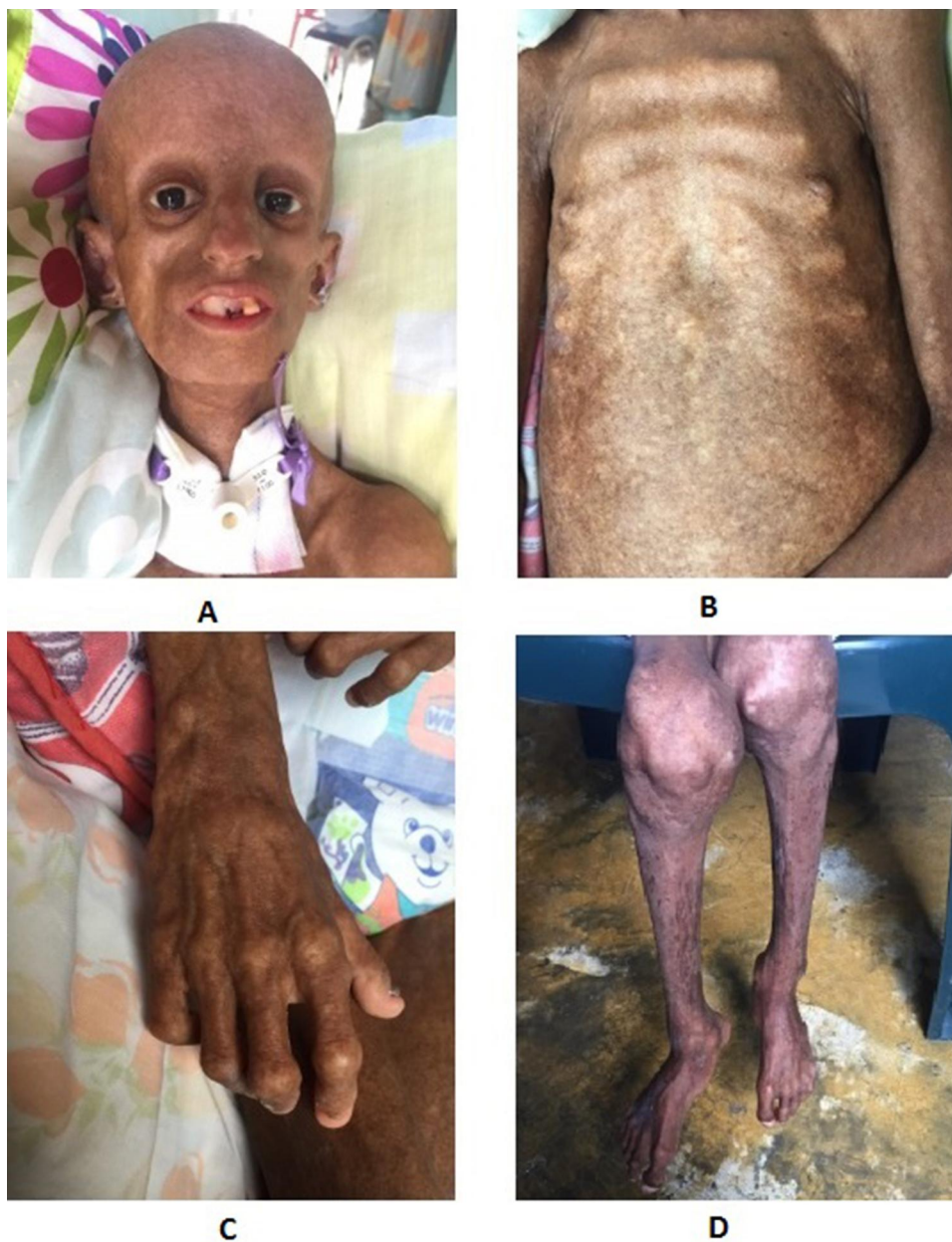

Figure 1 Alopecia, posterior low hair implantation with prominent scalp veins and eyes, beaked nose, micrognathia, partial anodontia, and senile facial features (A). Her thorax had “rosary” costal grating, and abdominal outpouching, with absence of subcutaneous fat (B). Her extremities presented with tufting of fingers (C), osteoarthritis, and joint fibrosis (D).

care. Patients' physical alterations through time were documented in a picture time-line (Figure 2).

Via a blood test, we sequenced the LMNA gene. A heterozygous mutation detected in exon 11 of the LMNA gene at c.1824C>T (p.Gly608Gly) confirmed the molecular diagnosis of classic HGPS. The present study was previously approved by the institutional Internal Review Board, Comité de ética en investigación biomédica. A written informed consent was signed by the parents authorizing to perform genetic test, use case details, pictures and publish the case.

Discussion

HGPS follows an autosomal dominant inheritance pattern.^{2,3} But, most patients with HGPS have de novo missense mutation in the LMNA gene leading to activation of a cryptic splice site, which means children do not inherit the disease from their parents.⁵ Although at birth, these patients appear

healthy, the symptoms begin to appear after the first year of life, and the average age of diagnosis is 2.9 years.² These children have a life expectancy of 13.4 years⁶ and experience accelerated atherosclerosis usually resulting in early death associated with myocardial infarction or less commonly, stroke.⁷⁻⁹ Therefore, children with this life-threatening condition must be followed up by a pediatric palliative care team.

In 2003, two independent studies reported on the mutation c.1824C>T (p.Gly608Gly) within exon 11 of the LMNA gene, now referred to as the "classic" mutation that occurs in ~90% of HGPS patients,^{6,10,11} including the patient in the present study.

Although this mutation is usually silent, it activates a cryptic splice that deletes 150 nucleotides, extending to the beginning of exon 12.^{2,3,10,11} Therefore, the final post-translational process of prelamin A (suppression of the 15C-terminal amino acid) is halted, resulting in abnormal



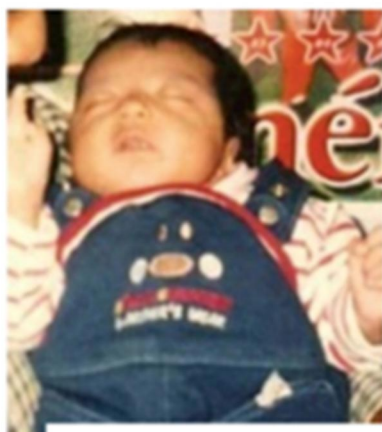

A



B



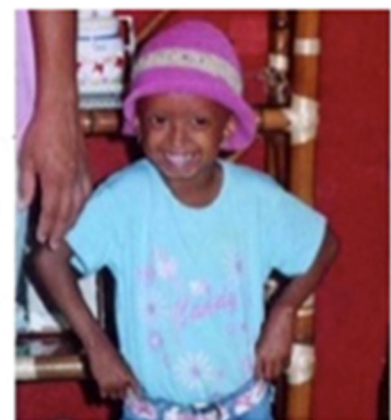

C



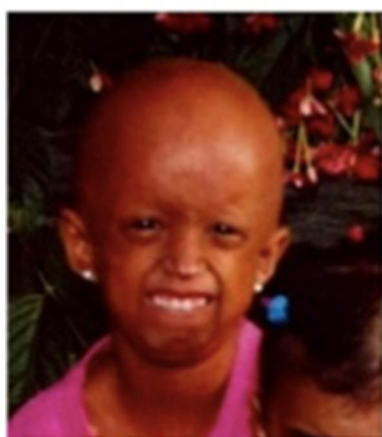

D



E



F

Figure 2 Patient at one month-of-age (A), six months-of-age (B), five years-of-age (C), six years-of-age (D), seven years-of-age (E), and thirteen years-of-age (F).

farnesylation, and a mutant lamin A called progerin. Scaffidi and Mistelli¹² evaluated fibroblasts of patients with classic HGPS and concluded that the presence of progerin and not the absence of lamina A causes the phenotype.¹² Additionally, with the insertion of a modified oligonucleotide that targets the cryptic splice and causes mutation of p. G608G, fibroblasts recover nuclear distribution of the studied proteins and normal morphology.¹³ Other authors like Fong et al¹⁴ demonstrated that toxicity caused by progerin is responsible for the abnormal HGPS phenotype.

Although currently, there are no Food and Drug Administration-approved treatments for HGPS, some clinical trials have been directed to test farnesyl transferase inhibitors such as lonafarnib.^{3,8,10,15} Gordon et al conducted two single-arm non-randomized, age and gender-matched clinical trials on farnesyltransferase inhibitors. In the first trial, they administered lonafarnib as monotherapy¹⁵ with no concurrent control group. The primary outcome was an improvement in weight gain rate, followed by cardiovascular distensibility, increase in bone rigidity and sensorineural hearing, but the duration of the trial was insufficient to demonstrate an improvement in survival. In the second trial, they compared triple-therapy¹⁶ (farnesyltransferase inhibitors, 3-hydroxy-3-methylglutaryl coenzyme A reductase inhibitor and a bisphosphonate) with historic and concurrent untreated control participants enrolled in the prior lonafarnib monotherapy treatment trial. Concluding that triple-therapy did not provide any additional benefit compared to lonafarnib monotherapy.¹⁶ There was a third observational

cohort study, age, gender and continent matched derived from the previous two treatment trials conducted to compare contemporaneous treated patients with lonafarnib vs untreated patients. Showing lower mortality rate after 2.2 years.¹⁷ Despite these results, it is important to highlight that farnesylation inhibitors do not reverse the disease and therefore are not curative.¹⁵

Currently, CRISPR/Cas9 gene editing seems a promising strategy for the treatment of genetic diseases, including HGPS.¹⁸ Another important scenario to keep in mind with HGPS children is to prevent secondary complications; therefore, some authors recommend the use of aspirin (2–3 mg/kg per day) as a cardio-cerebrovascular protector.⁹

Although most HGPS cases are associated with a new mutation, Wuyts et al¹⁹ described an affected individual whose mutation was transmitted by his asymptomatic mother, who presented somatic and germline mosaicism to the classic mutation. Therefore, promoting genetic counseling to parents of children with HGPS is essential because prenatal tests are available, and the risk of recurrence is 1 in 500 siblings.⁹

Differential diagnoses for HGPS include the following autosomal recessive syndromes: Wiedemann-Rautenstrauch syndrome, neonatal progeroid disorder characterized by lipodystrophy, growth retardation, triangular face, and dental anomalies suggested to be caused by biallelic variants in POLR3A,²⁰ Rothmund–Thomson syndrome that compromises the RECQL4 gene and is associated with baldness, short stature, skin pigmentation, cataracts, and abnormalities

Table 1 Extremely Rare Genetic Lipodystrophy Syndromes

Lipodystrophy	Gene	Clinical Features
MAD Type B	<i>ZMPSTE24</i>	Craniofacial, cutaneous and skeletal abnormalities, premature renal failure and progeroid features, generalized loss of fat ²²
MDP syndrome	<i>POLD1</i>	Mandibular hypoplasia, deafness and progeroid features, progressive lipodystrophy ²³
Neonatal progeroid syndrome type a	<i>FBNI</i>	Marfanoid/ progeroid appearance, dilated aortic bulb, bilateral subluxation of the lens, myopia in addition to severe generalized lipodystrophy, and muscle mass, no significant metabolic abnormalities associated with insulin resistance ²⁴
Nestor-Guillermo Progeria Syndrome	<i>BANFI</i>	Growth retardation, decreased subcutaneous fat, thin limbs and stiff joints ²⁵
Keppen-Lubinsky syndrome	<i>KCNJ6</i>	Severe intellectual disability, microcephaly, developmental delay, prominent large eyes, progeroid features with an open mouth, and generalized lipodystrophy. ²⁶
SPRTN mutations	<i>SPRTN</i>	Genomic instability, progeroid features, lipodystrophy, and hepatocellular carcinoma ²⁷

Note: The Werner Syndrome is also included in this category. Data from Wuyts et al¹⁹ and Kashyap et al.²¹

Abbreviations: *BANFI*, barrier to autointegration factor 1; *FBNI*, fibrillin-1; *KCNJ6*, potassium inwardly-rectifying channel subfamily J member 6; MAD, mandibuloacral dysplasia; MDP, mandibular hypoplasia, deafness, progeroid features, *POLD1*, polymerase (DNA) delta 1, catalytic subunit; *SPRTN*, spartan; *ZMPSTE24*, zinc metallopeptidaseSTE24.

of bones, nails, and teeth; Cockayne syndrome, caused by mutations in the ERCC8 gene and usually presents with cutaneous photosensitivity, retinal degeneration, short height, large ears, long limbs and feet, and large hands; Werner syndrome, caused by mutations in the RECQL2 or WRN gene, that manifests as bilateral cataracts, thinning and graying of the hair, short stature, ankle sores, hyperkeratosis, subcutaneous atrophy, and “bird-like” facial features,²¹ that appears at 20–30 years of age.

There are two more lipodystrophy syndromes linked to the LMNA gene. One of them is the mandibuloacral dysplasia type A (MADA) characterized for craniofacial, skeletal and cutaneous abnormalities, loss of subcutaneous fat from the extremities along with normal or excessive fat in the face and neck.^{22,23} The latter is associated with mutations that disrupt nuclear function and therefore premature cell death in many tissues.²⁴ The second one is the atypical progeroid syndrome caused by molecular defects in exon 1 through 6 of the LMNA gene. It presents with overlapping muscular symptoms, skin defects, cardiomyopathy and rhythm abnormalities, as well as variable progeroid features, and partial or generalized loss of subcutaneous fat.²² Extremely rare genetic lipodystrophy syndromes are listed in Table 1.

This study suggests that patients with HGPS should be managed by a multidisciplinary health team that includes a geneticist, cardiologist, and pediatric palliative care, to meet all needs of children with this condition and their families.

Data Sharing Statement

Can be accessed contacting the corresponding author.

Ethics Approval

The present study was previously approved by the institutional Internal Review Board, Comité de ética en investigación biomédica of Fundación Valle Del Lili.

Consent for Publication

Written informed consent was signed by the parents authorizing to perform genetic tests, use case details, pictures and publish the case.

Acknowledgment

We thank the family and the patient for their participation in this study.

Author Contributions

All authors contributed to data analysis, drafting or revising the article, gave final approval of the version to be published, and agree to be accountable for all aspects of the work.

Funding

There was no source of funding or financial support for this case report.

Disclosure

The authors report no conflicts of interest in this work.

References

1. La Fundación de Investigación Progeria. ¡Juntos, encontraremos la cura! Available from: <https://www.progeriaresearch.org/es/>. Accessed February 7, 2020.
2. Hennekam RCM. Hutchinson–Gilford progeria syndrome: review of the phenotype. *Am J Med Genet Part A*. 2006;140A(23):2603–2624. doi:10.1002/ajmg.a.31346
3. Merideth MA, Gordon LB, Clauss S, et al. Phenotype and course of Hutchinson–Gilford progeria syndrome. *N Engl J Med*. 2008;358(6):592–604. doi:10.1056/NEJMoa0706898
4. Coppède F. The epidemiology of premature aging and associated comorbidities. *Clin Interv Aging*. 2013;8:1023–1032. doi:10.2147/CIA.S37213
5. González Morán MG. Síndrome de Progeria de Hutchinson–Gilford. Causas, investigación y tratamientos farmacológicos. *Educ Quim*. 2014;25(4):432–439. doi:10.1016/S0187-893X(14)70063-1
6. DeBusk FL. The Hutchinson–Gilford progeria syndrome. Report of 4 cases and review of the literature. *J Pediatr*. 1972;80(4):697–724. doi:10.1016/s0022-3476(72)80229-4
7. Gordon LB, McCarten KM, Giobbie-Hurder A, et al. Disease progression in Hutchinson–Gilford progeria syndrome: impact on growth and development. *Pediatrics*. 2007;120(4):824–833. doi:10.1542/peds.2007-1357
8. Gordon LB, Massaro J, D’Agostino RB Sr, et al. Impact of farnesylation inhibitors on survival in Hutchinson–Gilford progeria syndrome. *Circulation*. 2014;130(1):27–34. doi:10.1161/CIRCULATIONAHA.113.008285
9. Gordon LB, Brown WT, Collins FS. Hutchinson–Gilford progeria syndrome - geneReviews® - NCBI bookshelf. Available from: <https://www.ncbi.nlm.nih.gov/books/NBK1121/>. Accessed February 4, 2020.
10. Eriksson M, Brown WT, Gordon LB, et al. Recurrent de novo point mutations in lamin A cause Hutchinson–Gilford progeria syndrome. *Nature*. 2003;423(6937):293–298. doi:10.1038/nature01629
11. De Sandre-giovannoli A, Bernard R, Cau P, et al. Lamin A truncation in Hutchinson–Gilford progeria. *Science*. 2003;300(5628):2055. doi:10.1126/science.1084125
12. Scaffidi P, Misteli T. Reversal of the cellular phenotype in the premature aging disease Hutchinson–Gilford progeria syndrome. *Nat Med*. 2005;11(4):440–445. doi:10.1038/nm1204
13. Kieran MW, Gordon L, Kleinman M. New approaches to progeria. *Pediatrics*. 2007;120(4):834LP- 841. doi:10.1542/peds.2007-1356
14. Fong LG, Ng JK, Lammerding J, et al. Prelamin A and lamin A appear to be dispensable in the nuclear lamina. *J Clin Invest*. 2006;116(3):743–752. doi:10.1172/JCI27125
15. Gordon LB, Kleinman ME, Miller DT, et al. Clinical trial of a farnesyltransferase inhibitor in children with Hutchinson–Gilford progeria syndrome. *Proc Natl Acad Sci U S A*. 2012;109(41):16666–16671. doi:10.1073/pnas.1202529109

16. Gordon LB, Kleinman ME, Massaro J, et al. Clinical trial of the protein farnesylation inhibitors lonafarnib, pravastatin, and zoledronic acid in children with Hutchinson-Gilford progeria syndrome. *Circulation*. 2016;134(2):114–125. doi:10.1161/CIRCULATIONAHA.116.022188
17. Gordon LB, Shappell H, Massaro J, et al. Association of lonafarnib treatment vs no treatment with mortality rate in patients with Hutchinson-Gilford progeria syndrome. *JAMA*. 2018;319(16):1687–1695. doi:10.1001/jama.2018.3264
18. Santiago-Fernández O, Osorio FG, Quesada V, et al. Development of a CRISPR/Cas9-based therapy for Hutchinson-Gilford progeria syndrome. *Nat Med*. 2019;25(3):423–426. doi:10.1038/s41591-018-0338-6
19. Wuyts W, Biervliet M, Reyniers E, D'Apice M, Novelli G, Storm K. Somatic and gonadal mosaicism in Hutchinson-Gilford progeria. *Am J Med Genet A*. 2005;135:66–68. doi:10.1002/ajmg.a.30663
20. Paolacci S, Bertola D, Franco J, et al. Wiedemann–Rautenstrauch syndrome: a phenotype analysis. *Am J Med Genet Part A*. 2017;173(7):1763–1772. doi:10.1002/ajmg.a.38246
21. Kashyap S, Shanker V, Sharma N. Hutchinson - Gilford progeria syndrome: a rare case report. *Indian Dermatol Online J*. 2014;5(4):478. doi:10.4103/2229-5178.142507
22. Akinci B, Meral R, Oral EA. Phenotypic and genetic characteristics of lipodystrophy: pathophysiology, metabolic abnormalities, and comorbidities. *Curr Diab Rep*. 2018;18(12):12. doi:10.1007/s11892-018-1099-9
23. Simha V, Agarwal AK, Oral EA, Fryns J-P, Garg A. Genetic and phenotypic heterogeneity in patients with mandibuloacral dysplasia-associated lipodystrophy. *J Clin Endocrinol Metab*. 2003;88(6):2821–2824. doi:10.1210/jc.2002-021575
24. Hussain I, Garg A. Lipodystrophy syndromes. *Endocrinol Metab Clin North Am*. 2016;45(4):783–797. doi:10.1016/j.ecl.2016.06.012
25. Agarwal AK, Fryns J-P, Auchus RJ, Garg A. Zinc metalloproteinase, ZMPSTE24, is mutated in mandibuloacral dysplasia. *Hum Mol Genet*. 2003;12(16):1995–2001. doi:10.1093/hmg/ddg213
26. Pelosini C, Martinelli S, Ceccarini G, et al. Identification of a novel mutation in the polymerase delta 1 (POLD1) gene in a lipodystrophic patient affected by mandibular hypoplasia, deafness, progeroid features (MDPL) syndrome. *Metabolism*. 2014;63(11):1385–1389. doi:10.1016/j.metabol.2014.07.010
27. Garg A, Kircher M, Del Campo M, Amato RS, Agarwal AK, Genomics U of WC for M. Whole exome sequencing identifies de novo heterozygous CAV1 mutations associated with a novel neonatal onset lipodystrophy syndrome. *Am J Med Genet A*. 2015;167(8):1796–1806. doi:10.1002/ajmg.a.37115

The Application of Clinical Genetics

Dovepress

Publish your work in this journal

The Application of Clinical Genetics is an international, peer-reviewed open access journal that welcomes laboratory and clinical findings in the field of human genetics. Specific topics include: Population genetics; Functional genetics; Natural history of genetic disease; Management of genetic disease; Mechanisms of genetic disease;

Counselling and ethical issues; Animal models; Pharmacogenetics; Prenatal diagnosis; Dysmorphology. The manuscript management system is completely online and includes a very quick and fair peer-review system, which is all easy to use. Visit <http://www.dovepress.com/testimonials.php> to read real quotes from published authors.

Submit your manuscript here: <https://www.dovepress.com/the-application-of-clinical-genetics-journal>