

Effects of Different Application Routes of Ozone on Testicular Tissue in Rats with Spinal Cord Ischemia and Reperfusion Injury

Ayşegül Küçük¹, Zeynep Köksal², Süleyman Yeşil³, Necmiye Şengel⁴, Şaban Cem Sezen⁵, Işın Güneş⁶, Muharrem Atılı⁵, Gülay Kip⁷, Seda Gökgöz Acar⁸, Abdullah Özer⁹, Mustafa Kavutçu⁸, Mustafa Arslan^{7,10,11}

¹Department of Physiology, Kütahya Health Sciences University Faculty of Medicine, Kütahya, Turkey; ²Department Anesthesiology and Reanimation, Ankara 29 Mayıs State Hospital, Ankara, Turkey; ³Department of Urology, Gazi University Faculty of Medicine, Ankara, Turkey; ⁴Department of Oral and Maxillofacial Surgery (Anesthesiology and Reanimation Specialist), Gazi University Faculty of Dentistry, Ankara, Turkey; ⁵Department of Histology and Embryology, Kırıkkale University Faculty of Medicine, Kırıkkale, Turkey; ⁶Department of Anesthesiology and Reanimation, Erciyes University Faculty of Medicine, Kayseri, Turkey; ⁷Department of Anesthesiology and Reanimation, Gazi University Faculty of Medicine, Ankara, Turkey; ⁸Department of Medical Biochemistry, Gazi University Faculty of Medicine, Ankara, Turkey; ⁹Department of Cardiovascular Surgery, Gazi University Faculty of Medicine, Ankara, Turkey; ¹⁰Life Sciences Application and Research Center, Gazi University, Ankara, Turkey; ¹¹Laboratory Animal Breeding and Experimental Research Center (GÜDAM), Gazi University, Ankara, Turkey

Correspondence: Işın Güneş, Department of Anesthesiology and Reanimation, Erciyes University Faculty of Medicine, Köşk Mahallesi, Dedefendi Sokak, Melikgazi/Kayseri, 38030, Turkey, Tel +90 533 226 74 44, Email isingunes@yahoo.com

Background: Spinal cord ischemia-reperfusion injury (IRI) is a serious condition that can develop after spinal and thoracoabdominal surgeries or spinal cord traumas. The aim of this study was to investigate the effects of different administration routes of ozone on testicular tissue in rats with spinal cord ischemia and reperfusion injury.

Methods: Rats were divided into five groups (n:5): control (C), ischemia-reperfusion (IR), IR-rectal ozone (IR+RO), IR-intrathecal ozone (IR+ITO), and IR-intraperitoneal (i.p) ozone (IR+IPO). Ozone-oxygen mixture was administered 30 minutes before midline laparotomy: 1 mg/kg (50 µg/mL) by rectal insufflation to the IR+RO group, 20 µL (20 µg/mL) intrathecally to the IR+ITO group, and 0.7 µg/kg (50 µg/mL) intraperitoneally to the IR+IPO group. The spinal cord IR model was established. The testicular tissue was collected for histopathological and biochemical analyses.

Results: The Malondialdehyde (MDA) levels and Paraoxonase-1 (PON1) activities were significantly lower in the IR+RO, IR+ITO, and IR+IPO groups than in the IR group. Catalase (CAT) was significantly higher in the IR+ITO and IR+IPO groups than in the IR group. While the Cosentino score was significantly higher in the IR group than in the C group ($p < 0.001$), it was significantly lower in the IR+RO, IR+ITO and IR+IPO groups than in the IR group ($p < 0.001$, all).

Conclusion: Ozone can regulate the negative effects of IRI by regulating cellular oxidative stress mechanisms. This effect can be achieved most effectively on testis tissue in the spinal cord IRI model through intrathecal and intraperitoneal administration.

Keywords: spinal cord, ischemia reperfusion, testis, ozone, rat

Introduction

Spinal cord ischemia-reperfusion injury is a serious complication that can develop especially after aortic surgeries.¹ Increased oxidative stress and inflammation after I/R can cause tissue damage not only in the spinal cord but also in many distant organs.² Testicular tissue can also be affected by changes in the circulatory system and is sensitive to damage caused by oxidative stress.³

It is known that ozone therapy reduces oxidative stress by activating antioxidant systems.⁴ Ozone (O₃) therapy reduces chronic oxidative stress by regulating cellular redox balance and causes the production of messengers that reach all cells in the body.⁵ These messengers can increase the O₂ distribution capacity in the tissues by stimulating the bone marrow to produce excess erythrocytes. Thus, both antioxidant defenses are increased and pentose phosphate and

glycolysis pathways are activated. At the same time, these messengers can promote the release of stem cells from the bone marrow for the regeneration of ischemic organs.⁶ However, it is not fully known whether the effects on testicular tissue after spinal cord IR vary according to the route of administration.⁷ A study on rabbits has shown that ozone administered via rectal insufflation has a healing effect on spinal cord IRI.⁸ Another study on rats has shown that intraperitoneal and intratesticular ozone is therapeutic in rats with testicular ischemia reperfusion injury.⁹ However, there is no study in the literature examining the effect of ozone on distant organs in rats with spinal cord IRI. In this study, the effects of ozone administered in different ways on testicular tissue in rats with spinal cord IR injury were investigated.

Materials and Methods

Animals and the Experimental Protocol

This study was approved by Gazi University Animal Experiments Local Ethics Committee. (Approval No: G.Ü.E.T-25-016) 30 Wistar albino rats, 2–2.5 months old and weighing 200–250 g, were used in the study. Animals were kept at $25^{\circ}\text{C} \pm 2^{\circ}\text{C}$ and $55 \pm 5\%$ humidity on a 12-hour day/12-hour night cycle. Animals had free access to water and food.

The animals were randomly divided into five groups (n:6): control (C), ischemia-reperfusion group (IR), IR rectal ozone group (IR+RO), IR intratechal ozone group (IR+ITO), and the IR intraperitoneal (i.p) ozone group (IR+IPO). A medical ozone generator was used, whose mixed gas concentration (oxygen/ozone) could be controlled with an ultraviolet spectrophotometer at 254 nm. Disposable silicone-treated polypropylene syringes (ozone-resistant) were used to ensure the retention of O_3 (Figure 1).

After 2 hours of fasting, all rats were anesthetized with intramuscular 50 mg/kg ketamine hydrochloride (Ketax[®] bottle, Vem İlaç San. Tic. A.Ş., İstanbul, Turkey) and 10 mg/kg xylazine hydrochloride (Alfazyne[®] bottle 2%, Ege Vet). The animals were placed on the surgical table in the supine position. Only laparotomy was applied to the control group. In the IR groups, 30 minutes of ischemia was applied to the infrarenal abdominal aorta using an atraumatic microvascular clamp and then the clamp was removed and reperused for 120 minutes. The spinal cord IR model and duration were determined according to previous studies.^{10,11}

Thirty minutes before midline laparotomy, 1 mg/kg (50 $\mu\text{g}/\text{mL}$) of ozone-oxygen mixture was administered to the IR+RO group by rectal insufflation^{12,13} and 0.7 $\mu\text{g}/\text{kg}$ (50 $\mu\text{g}/\text{mL}$) to the IR+IPO group intraperitoneally. In the IR+ITO group, intrathecal administration was performed by direct lumbar puncture between the L5 and L6 vertebrae using a 30-gauge, 1/2-inch needle at the level of the cauda equina of the rats 30 minutes before laparotomy. When

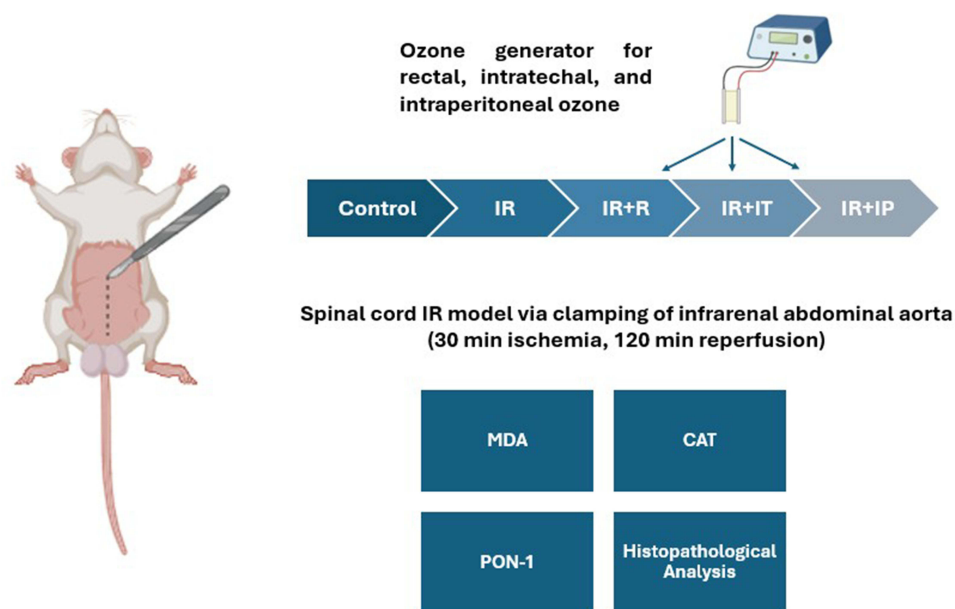

Figure 1 Graphical representation of the experimental method.

a sudden slight movement of the tail was observed, 20 µg/mL of the ozone-oxygen mixture was administered within 30 seconds and the needle was withdrawn after waiting for 15 seconds.^{11,14}

At the end of the experiment, testicular tissue samples were collected for biochemical and histopathological analysis. Rats were sacrificed under deep anesthesia by intracardiac blood collection.

Biochemical Evaluations

Testicular tissues were washed with cold NaCl solution (0.154 M) to remove blood contamination and then homogenized in a Diox 900 (Heidolph Instruments GmbH&Co KG, Schwabach, Germany) at 1,000 U for approximately 3 min. After centrifugation at 10,000 g for approximately 60 min, the upper clear layer was removed.

Chemicals

All reagents were purchased from Sigma (Sigma-Aldrich Corp, St. Louis, MO, USA) and Merck (Merck KGaA, Darmstadt, Germany).

TBARS assay (CAS Number:122–31-6, Sigma-Aldrich, Lot: MKBH2096V) is based on the reaction of malondialdehyde with TBA, which forms a pink pigment with an absorption maximum at 532 nm in acidic pH and 1,1,3,3-tetraethoxypropane was used as a standard MDA solution. Different concentrations of TEP (CAS No: 122–31-6) solution was prepared at different concentrations freshly in 0.1 M pH 7 TRIS-HCl (CAS No: 1185–53-1) buffer solution from concentrated TEP.

CAT activity is based on the measurement of absorbance decrease due to H₂O₂ (Sigma- Aldrich H1009, CAS Number 7722–84-1) consumption at 240 nm as described by Aebi.

Paraoxonase (PON) activity was measured as the rate of paraoxon (Sigma CAS 311–45-5 C₁₀H₁₄NO₆P) hydrolysis by monitoring the absorbance increase at 405 nm and 25 °C. A mixture of 1.0 mM paraoxon and 1.0 mM CaCl₂ (CAS No: 10043–52-4) in Tris/HCl buffer (pH 8.0, 100 mM) was used.

Malondialdehyde (MDA) levels were measured using the Van Ye method.¹⁵ A reaction with thiobarbituric acid at 90°C–100°C was used. The sample was mixed with cold 20% (w/v) trichloroacetic acid at room temperature, and the precipitate was centrifuged for 10 min at 3,000 rpm and room temperature to form a pellet. Then, a portion of the supernatant was placed in an equal volume of 0.6% (w/v) thiobarbituric acid in a boiling water bath for 30 min. After cooling, the absorbances of the sample and the blank were read at 532 nm.

Catalase (CAT) activity was measured using the Aebi H method. B.¹⁶ Paraoxonase-1 (PON-1) activity was measured as the rate of paraoxon hydrolysis by monitoring the absorbance increase at 405 nm and 25 °C. A mixture of 1.0 mM paraoxon and 1.0 mM CaCl₂ in Tris/HCl buffer (pH 8.0, 100 mM) was used.¹⁷ CAT and PON-1 activities were given in IU/mg protein. The amount of protein, for example, was determined using the Lowry O method, and bovine serum albumin (BSA) was used as the standard protein.¹⁸

Histopathological Analysis

Testicular tissue samples were fixed in 10% neutral formaldehyde at room temperature, dehydrated, and embedded in paraffin. 4-µm-thick sections were cut from paraffin blocks. Sections were deparaffinized in xylene, changed three times for 10 min each, and rehydrated in a decreasing ethanol series. Tissue samples were stained with H&E for 10 min. Captures were obtained using a Nikon Eclipse 80i light microscope (Nikon Corporation) and evaluated according to the grading system proposed by Cosentino et al¹⁹ (Table 1). In addition, the diameters (µm) of 50 randomly selected circular seminiferous tubules per sample were measured, and the mean diameter of the seminiferous tubule was calculated.

Table 1 Cosentino Classification of Testicular Damage¹⁹

Grade 1	Normal testicular structure with an orderly arrangement of germinal cells
Grade 2	Less orderly, non-cohesive germinal cells and closely packed seminiferous tubules
Grade 3	Disordered sloughed germinal cells with shrunken pyknotic nuclei and impaired borders of the seminiferous tubules
Grade 4	Seminiferous tubules tightly surrounded by coagulative necrosis of germinal cells

Statistical Analysis

Statistical Package for the Social Sciences (IBM, Armonk, NY, USA) 20.0 was used for the statistical analysis. The data distribution was examined using the Shapiro–Wilk test then analyzed with the ANOVA test and the Tukey HSD post hoc test. The results were expressed as mean $\pm$ standard error. $p < 0.05$ was considered statistically significant.

Results

Biochemical Results

Testis tissue MDA levels, CAT, and PON1 enzyme activities were found to be significantly different between the groups ($p < 0.001$, $p = 0.020$, $p < 0.001$, respectively) (Table 2).

The MDA levels were higher in the IR group than in the C group ($p < 0.001$), and lower in the IR+RO, IR+ITO, and IR+IPO groups than in the IR group ($p < 0.001$, $p=0.001$, $p<0.001$, respectively) (Table 2).

Catalase enzyme activities were lower in the IR, IR+RO and IR+IPO groups than in the C group ($p < 0.001$, $p=0.017$ and $p = 0.025$, respectively), and higher in the IR+ITO and IR+IPO groups than in the IR group ($p = 0.002$ and $p = 0.04$, respectively) (Table 2).

PON1 enzyme activities were significantly higher in the IR and IR+RO groups than in the C group ($p < 0.001$, $p=0.014$, respectively) and significantly lower in the IR+RO, IR+ITO, and IR+IPO groups than in the IR group ($p < 0.001$, all groups) (Table 2).

Histopathological Results

Cosentino score was found to be significantly different between the groups ($p<0.001$). Cosentino score was found to be significantly higher in the IR group compared to the C group ($p<0.001$), and significantly lower in the IR+RO, IR+ITO and IR+IPO groups compared to the IR group ($p<0.001$, all), (Table 3, Figures 2–6).

Degenerated intratubular germinal epithelial cells were found to be significantly different between the groups ($p=0.016$). Degenerated intratubular germinal epithelial cells were found to be more in the IR group than in the

Table 2 Rat Testis Tissue Oxidant Status Parameters [Mean $\pm$ SE]

	Group C (n = 6)	Group IR (n = 6)	Group IR+RO (n = 6)	Group IR+ITO (n = 6)	Group IR+IPO (n = 6)	p**
MDA (nmol/mL)	4.16 $\pm$ 0.17	10.74 $\pm$ 1.74*	6.38 $\pm$ 0.53 [§]	4.59 $\pm$ 0.32 [§]	5.88 $\pm$ 0.33 [§]	< 0.001
CAT (IU/mg.pro)	5302.69 $\pm$ 2028.57	553.30 $\pm$ 70.66*	1950.24 $\pm$ 292.49*	2945.22 $\pm$ 176.27 [§]	2189.69 $\pm$ 201.70*, [§]	0.020
PON1 (IU/mg.pro)	0.50 $\pm$ 0.10	2.70 $\pm$ 0.37*	1.32 $\pm$ 0.13*, [§]	0.95 $\pm$ 0.16 [§]	1.17 $\pm$ 0.20 [§]	< 0.001

Notes: p**Significance level with the ANOVA test; $p < 0.05$. * $p < 0.05$: compared to the C group; [§] $p < 0.05$: compared to the IR group.

Abbreviations: C group, control group; IR group, ischemia-reperfusion group; IR+RO group, ischemia-reperfusion rectal ozone group; IR+ITO group, ischemia-reperfusion intrathecal ozone group; IR+IPO group, ischemia-reperfusion intraperitoneal ozone group; MDA, malondialdehyde; CAT, Catalase; PON1, paraoxonase I.

Table 3 Histopathological Findings of Testicular Tissue [Mean $\pm$ SE]

	Group C (n = 6)	Group IR (n = 6)	Group IR+RO (n = 6)	Group IR+ITO (n = 6)	Group IR+IPO (n = 6)	P**
Cosentino	1.17 $\pm$ 0.17	2.67 $\pm$ 0.21*	1.50 $\pm$ 0.22 [§]	1.33 $\pm$ 0.21 [§]	1.33 $\pm$ 0.21 [§]	<0.001
Degenerated intratubuler germinal epithelial cells	0.33 $\pm$ 0.21	1.50 $\pm$ 0.22*	0.83 $\pm$ 0.33	0.50 $\pm$ 0.22 [§]	0.50 $\pm$ 0.22 [§]	0.016
Interstitial edema /peritubuler congestion	0.17 $\pm$ 0.17	1.17 $\pm$ 0.31*	0.50 $\pm$ 0.22	0.33 $\pm$ 0.21 [§]	0.33 $\pm$ 0.21 [§]	0.041
Vacuolation of tubular epithelium of spermatogonia and Sertoli cells	0.33 $\pm$ 0.21	1.33 $\pm$ 0.21*	0.50 $\pm$ 0.22 [§]	0.33 $\pm$ 0.21 [§]	0.67 $\pm$ 0.21 [§]	0.015
Buckled basement membrane thickening (deformed-malformed)	0.17 $\pm$ 0.17	1.33 $\pm$ 0.21*	0.67 $\pm$ 0.33	0.50 $\pm$ 0.22 [§]	0.50 $\pm$ 0.22 [§]	0.027
Mononuclear cell infiltrations (MNL inflammation)	0.33 $\pm$ 0.21	1.00 $\pm$ 0.00	0.50 $\pm$ 0.34	0.33 $\pm$ 0.21	0.50 $\pm$ 0.22	0.242

Notes: p**Significance level with the ANOVA test; $p < 0.05$. * $p < 0.05$: compared to the C group; [§] $p < 0.05$: compared to the IR group.

Abbreviations: C group, control group; IR group, ischemia-reperfusion group; IR+RO group, ischemia-reperfusion rectal ozone group; IR+ITO group, ischemia-reperfusion intrathecal ozone group; IR+IPO group, ischemia-reperfusion intraperitoneal ozone group.

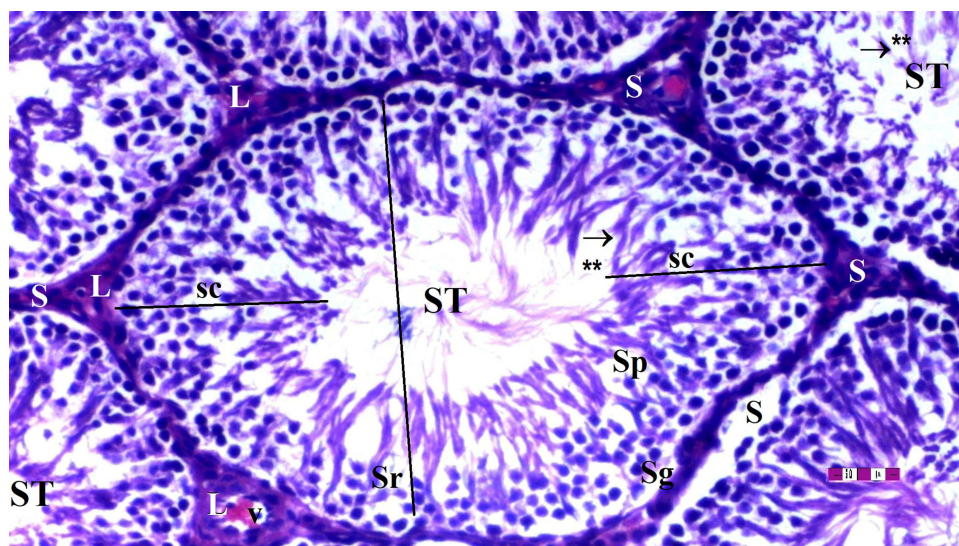

Figure 2 Normal testis tissue, C group, H&E×100, scale bar 50 μ m.

Abbreviations: S, septum connective tissue; L, Leydig cells; ST, seminiferous tubules; Sp, spermatid; Sc, spermatogenic cells; Sr, Sertoli cells; Sg, spermatogonium; v, vacuolization; →**, spermatozoa.

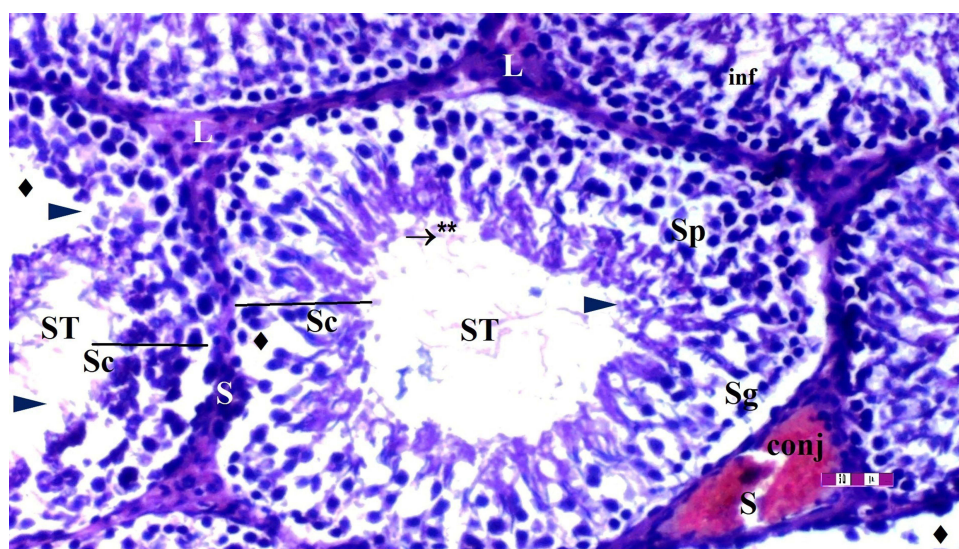

Figure 3 Ischemia-reperfusion (IR) group, H&E×100, scale bar 50 μ m.

Abbreviations: S, septum connective tissue; L, Leydig cells; ST, seminiferous tubules; Sp, spermatid; Sc, spermatogenic cells; Sr, Sertoli cells; Sg, spermatogonium; inf, inflammation (separation); →**, spermatozoa; ► irregular seminiferous epithelium; conj, congestion; ♦, interstitial edema.

C group ($p=0.002$), and significantly lower in the IR+ITO and IR+IPO groups than in the IR group ($p=0.007$, both) (Table 3, Figure 2–6).

Interstitial edema/peritubular congestion was significantly different between the groups ($p=0.041$). Interstitial edema/peritubular congestion was seen more in the IR group compared to the C group ($p=0.005$). Interstitial edema/peritubular congestion was significantly lower in the IR+ITO, and IR+IPO groups compared to the IR group ($p=0.016$, both), (Table 3, Figures 2–6).

Vacuolation of tubular epithelium of spermatogonia and Sertoli cells were found to be significantly different between the groups ($p=0.015$). Vacuolation of tubular epithelium of spermatogonia and Sertoli cells were seen more in the IR group compared to the C group ($p=0.003$). Vacuolation of tubular epithelium of spermatogonia and Sertoli cells were

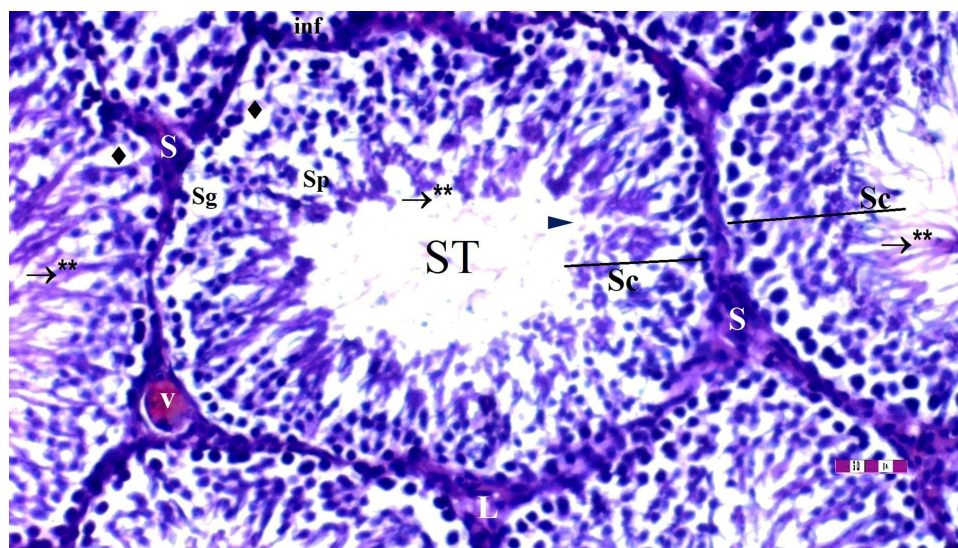

Figure 4 Ischemia-reperfusion rectal ozone (IR+RO) group, H&Ex100, scale bar 50 μ m.

Abbreviations: S, septum connective tissue; L, Leydig cells; ST, seminiferous tubules; Sc, spermatogenic cells; Sg, spermatogonium; inf, inflammation (separation); →**, spermatozoa; ► irregular seminiferous epithelium; v, vacuolization (hemorrhagic); ♦, interstitial edema.

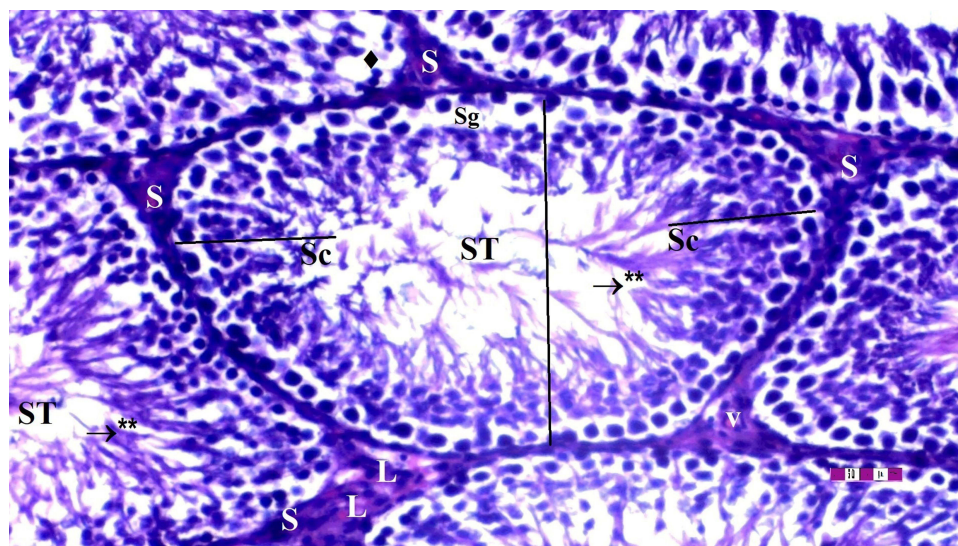

Figure 5 Ischemia-reperfusion intrathecal ozone (IR+ITO) group, H&Ex100, scale bar 50 μ m.

Abbreviations: S, septum connective tissue; L, Leydig cells; ST, seminiferous tubules; Sc, spermatogenic cells; Sg, spermatogonium; inf, inflammation (separation); →**, spermatozoa; ► irregular seminiferous epithelium; v, vacuolization; ♦, interstitial edema.

found to be significantly lower in the IR+RO, IR+ITO and IR+IPO groups compared to the IR group ($p=0.011$, $p=0.03$, $p=0.037$, respectively), (Table 3, Figure 2–6).

Buckled basement membrane thickening (deformed-malformed) was significantly different between the groups ($p=0.027$). Buckled basement membrane thickening (deformed-malformed) was seen more in the IR group compared to the C group ($p=0.002$). Buckled basement membrane thickening (deformed-malformed) was significantly lower in the IR+ITO and IR+IPO groups compared to the IR group ($p=0.020$, both), (Table 3, Figures 2–6). Mononuclear cell infiltrations (MNL inflammation) found to be similar between groups ($p=0.242$), (Table 3, Figures 2–6).

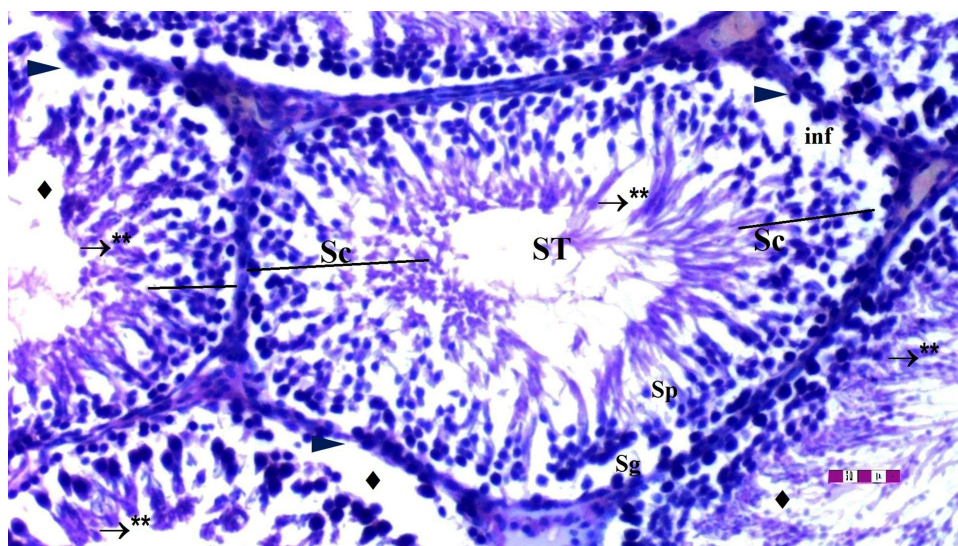

Figure 6 Ischemia-reperfusion intraperitoneal ozone (IR+IPO) group, H&E100, scale bar 50 μ m.

Abbreviations: ST, seminiferous tubules; Sp, spermatid; Sc, spermatogenic cells; Sg, spermatogonium; inf, inflammation (separation); →**, spermatozoa; ► irregular seminiferous epithelium; ♦, interstitial edema.

Discussion

Spinal cord IR injury is a serious condition that can occur as a result of various clinical conditions (eg aortic surgeries, spinal traumas, vascular pathologies) and can lead to irreversible damage to nerve cells and systemic inflammatory response.^{20–22} However, the effects of spinal cord IR injury on peripheral organs have been relatively less investigated. The findings obtained in this study indicate that spinal cord IR injury causes inflammation, oxidative stress, and structural changes in testicular tissue. This study evaluates the histopathological and biochemical effects of spinal cord ischemia-reperfusion (IR) injury on testicular tissue and the potential of ozone therapy to attenuate these effects. Our results show that spinal cord IR injury causes significant tissue damage and oxidative stress-related changes in testicular tissue, and that ozone therapy significantly attenuates these changes.

According to the Cosentino score, degenerative intratubular germinal epithelial cells, interstitial edema/peritubular congestion, tubular epithelial vacuolization, and basement membrane thickening were significantly increased in the IR group. These changes indicate that the testicular tissue has suffered severe structural damage and the microenvironment suitable for spermatogenesis has been disrupted. In particular, the disruption of the blood-testis barrier may increase the intratesticular inflammatory response and cause the loss of germ cells.

There are several possible mechanisms for the apparent IR damage in testicular tissue:

1. **Effect on Neuronal Connections:** The spinal cord regulates testicular functions via sympathetic and parasympathetic nerves. Disruption of neuronal transmission after IR damage may lead to changes in testicular blood flow and disruptions in spermatogenesis.²³ In particular, the hypothalamus-pituitary-gonadal (HPG) axis may be affected, leading to deterioration in testicular functions.²⁴
2. **Increase in Systemic Inflammatory Response:** Increase in the release of proinflammatory cytokines (TNF- α , IL-6, IL-1 β) after IR damage may trigger inflammation in the testicles.²⁵ Although mononuclear cell infiltration (MNL) did not show a significant difference in our study, the effects of inflammatory cytokines overlap with histopathological damage.
3. **Increase in Oxidative Stress:** The significant increase in MDA levels in the IR group indicates that lipid peroxidation and oxidative stress in the testicular tissue increased. The significant decrease in catalase (CAT) enzyme activity, an important component of the antioxidant system, in the IR group suggests that intracellular defense mechanisms are inadequate and free radicals accumulate in the testicular tissue and cause damage.

These findings indicate that spinal cord IR injury may negatively affect testicular functions and that this effect may occur through mechanisms such as inflammation, oxidative stress and disruption of neural transmission.

In our study, it was shown that ozone therapy applied by different routes (rectal, intrathecal, intraperitoneal) significantly reduced the negative effects of spinal cord IR injury on the testis. Degenerative germinal cell ratio, tubular vacuolization and interstitial edema levels were significantly reduced compared to the IR group.

Ozone treatment reduced lipid peroxidation by decreasing MDA levels and supported cellular antioxidant defense by increasing CAT activity. These protective effects of ozone therapy can be explained by several mechanisms. One of these is the reduction of oxidative stress; when applied at low doses, ozone can strengthen cellular defense by increasing the expression of antioxidant enzymes (SOD, CAT, GSH-Px).⁴ In our study, we found that CAT activity increased significantly in the IR+ITO and IR+IPO groups compared to the IR group.

Ozone therapy can suppress the inflammatory response by inhibiting NF- κ B pathways and increasing anti-inflammatory cytokines (IL-10).²⁶ Rectal and intrathecal ozone applications are thought to alleviate inflammation in testicular tissue.

Ozone can increase oxygen delivery to tissues by increasing erythrocyte deformability and improving endothelial function.²⁷ Improvement of testicular microcirculation can increase the resistance of cells to IR damage by increasing their oxygenation.²⁸

Considering these mechanisms, it is seen that ozone therapy has the strongest effect especially through intrathecal²⁹ and intraperitoneal application. The greater effectiveness of intrathecal application may be related to its local anti-inflammatory and antioxidant effects on the spinal cord.

Clinical Significance and Future Studies: This study shows that spinal cord IR damage may have significant effects on testicular functions. It may be important to evaluate testicular functions especially in cases of infertility developing after spinal cord surgeries, aortic aneurysm surgeries and spinal traumas.

Although ozone therapy has the potential to be a protective agent for testicular functions with its antioxidant and anti-inflammatory effects, some issues need to be clarified before clinical applications:

1. Most effective Ozone dose and administration route: High-dose ozone may have a pro-oxidant effect. The effectiveness and safety of intrathecal ozone application should be investigated in further studies.
2. Effects on long-term testicular functions: The long-term effects of ozone therapy on sperm parameters and fertility should be evaluated.
3. Human studies: Data obtained in animal models should be extrapolated to human studies.

Conclusion

This study shows that spinal cord IR injury causes significant histopathological and biochemical changes in testicular tissue and that ozone therapy significantly attenuates these changes. Ozone therapy can be considered as a potential therapeutic agent for the prevention of spinal cord-induced testicular damage. However, further studies are needed to determine the most appropriate dose, duration and method of administration.

Data Sharing Statement

The data sets used and/or analyzed during the current study are available from the corresponding author on reasonable request.

Ethics Approval and Consent to Participate

Ethical approval for the study was obtained from Animal Research Committee of Gazi University (Ankara, Turkey; approval no. G.Ü.ET-25-016).

Author Contributions

All authors made a significant contribution to the work reported, whether that is in the conception, study design, execution, acquisition of data, analysis and interpretation, or in all these areas; took part in drafting, revising or critically reviewing the article; gave final approval of the version to be published; have agreed on the journal to which the article has been submitted; and agree to be accountable for all aspects of the work.

Disclosure

The authors declare that they have no competing interests.

References

- Wan IY, Angelini GD, Bryan AJ, Ryder I, Wan Underwood MJ, Innes YP. Prevention of spinal cord ischaemia during descending thoracic and thoracoabdominal aortic surgery. *Eur J Cardiothorac Surg.* 2001;19(2):203–213. doi:10.1016/S1010-7940(00)00646-1
- Ulus AT, Yavas S, Sapmaz A, et al. Effect of conditioning on visceral organs during indirect ischemia/reperfusion injury. *Ann Vasc Surg.* 2014;28(2):437–444. doi:10.1016/j.avsg.2013.06.027
- Ge L, Wei LH, Du CQ, et al. Hydrogen-rich saline attenuates spinal cord hemisection-induced testicular injury in rats. *Oncotarget.* 2017;8(26):42314. doi:10.18632/oncotarget.15876
- Sagai M, Bocci V. Mechanisms of action involved in ozone therapy: is healing induced via a mild oxidative stress? *Med Gas Res.* 2011;1:1–18. doi:10.1186/2045-9912-1-29
- Viebahn-Haensler R, León Fernández OS. Ozone in medicine. The low-dose ozone concept and its basic biochemical mechanisms of action in chronic inflammatory diseases. *Int J Mol Sci.* 2021;22(15):7890. doi:10.3390/ijms22157890
- Bocci V, Zanardi I, Travagli V. Potentiality of oxygen-ozone therapy to improve the health of aging people. *Current Aging Sci.* 2010;3(3):177–187. doi:10.2174/1874609811003030177
- Bocci V. Scientific and medical aspects of ozone therapy. State of the art. *Archiv Med Res.* 2006;37:425–435. doi:10.1016/j.arcmed.2005.08.006
- Akman T, Aras AB, Şehitoğlu MH, et al. The ameliorative effect of ozone therapy on spinal cord ischemia in rabbits. *Ann Clin Anal Med.* 2020;11(3):221–226.
- Mete F, Tarhan H, Celik O, et al. Comparison of intraperitoneal and intratesticular ozone therapy for the treatment of testicular ischemia-reperfusion injury in rats. *Asian J Androl.* 2017;19(1):43–46. doi:10.4103/1008-682X.171570
- Şengel N, Köksal Z, A.d D, et al. Effects of dexmedetomidine administered through different routes on kidney tissue in rats with spinal cord ischaemia-reperfusion injury. *Drug Des Devel Ther.* 2022;16:2229–2239. doi:10.2147/DDDT.S361618
- Zhang P, Zhang Q, Liu X, et al. Tanshinone protects against spinal cord ischemia-reperfusion injury by inhibiting JNK activity. *Comput Intell Neurosci.* 2022;2022:7619797. doi:10.1155/2022/7619797
- Wang L, Chen H, Liu X-H, et al. Ozone oxidative preconditioning inhibits renal fibrosis induced by ischemia and reperfusion injury in rats. *Exp Ther Med.* 2014;8(6):1764–1768. doi:10.3892/etm.2014.2004
- Wang Z, Han Q, Guo Y-L, X-H X-H-L, Qiu T. Effect of ozone oxidative preconditioning on inflammation and oxidative stress injury in rat model of renal transplantation. *Acta Cir Bras.* 2018;33(3):238–249. doi:10.1590/s0102-865020180030000006
- T.I Y, Hobo S, Peters C, et al. Preclinical toxicity screening of intrathecal oxytocin in rats and dogs. *Anesthesiology.* 2014;120(4):951–961. doi:10.1097/ALN.0000000000000148
- Van Ye TM, Roza AM, Pieper GM, Henderson J, Johnson CP, Adams MB. Inhibition of intestinal lipid peroxidation does not minimize morphologic damage. *J Surg Res.* 1993;55:553–558. doi:10.1006/jsre.1993.11832
- Aebi H. Catalase. *Method Enzym Anal Elsev.* 1974;1974:673–684.
- Brites FD, Verona J, Schreier LE, Fruchart JC, Castro GR, Wikinski RL. Paraonase 1 and platelet-activating factor acetylhydrolase activities in patients with low hdl-cholesterol levels with or without primary hypertriglyceridemia. *Arch Med Res.* 2004;35:235–240. doi:10.1016/j.arcmed.2004.02.002
- Lowry O, Rosebrough N, Farr AL, Randall R. Protein measurement with the Folin phenol reagent. *J Biol Chem.* 1951;193:265–275. doi:10.1016/S0021-9258(19)52451-6
- Cosentino MJ, Nishida M, Rabinowitz R, Cockett AT. Histopathology of prepubertal rat testes subjected to various durations of spermatic cord torsion. *J Androl.* 1986;7:23–31. doi:10.1002/j.1939-4640.1986.tb00862.x
- Simon F, Oberhuber A. Ischemia and reperfusion injury of the spinal cord: experimental strategies to examine postischemic paraplegia. *Neural Regen Res.* 2016;11(3):414–415. doi:10.4103/1673-5374.179050
- Fan YD, Zhu ML, Geng D, Zhou K, Du GJ, Wang ZL. The study on pathological mechanism and solution method for spinal cord ischemia reperfusion injury. *Eur Rev Med Pharmacol Sci.* 2018;22(13):4063–4068. doi:10.26355/eurrev_201807_15394
- Tokmak M, Yuksel Y, Sehitoglu MH, et al. The neuroprotective effect of syringic acid on spinal cord ischemia/reperfusion injury in rats. *Inflammation.* 2015;38:1969–1978. doi:10.1007/s10753-015-0177-2
- Gürer B, Kertmen H, Kasim E, et al. Neuroprotective effects of testosterone on ischemia/reperfusion injury of the rabbit spinal cord. *Injury.* 2015;46(2):240–248. doi:10.1016/j.injury.2014.11.002
- Dalmasso C, Loria AS. *Neuroendocrine Control of the Vascular System. Cardiovascular Neuroendocrinology.* Cham: Springer International Publishing; 2023:43–81.
- Unsal V, Kolukcu E, Gevrek F, Firat F. Sinapic acid reduces ischemia/reperfusion injury due to testicular torsion/detorsion in rats. *Andrologia.* 2021;53(8):e14117. doi:10.1111/and.14117
- Zeng J, Lei L, Zeng Q, et al. Ozone therapy attenuates NF-κB-mediated local inflammatory response and activation of Th17 cells in treatment for psoriasis. *Int J Bio Sci.* 2020;16(11):1833. doi:10.7150/ijbs.41940
- Akbudak IH, Kucukatay V, Kilic-Erkek O, Ozdemir Y, Bor-Kucukatay M. Investigation of the effects of major ozone autohemotherapy application on erythrocyte deformability and aggregation. *Clin Hemorheol Microcirc.* 2019;71(3):365–372. doi:10.3233/CH-180417
- Colli LG, Belardin LB, Echem C, et al. Systemic arterial hypertension leads to decreased semen quality and alterations in the testicular microcirculation in rats. *Sci Rep.* 2019;9(1):11047. doi:10.1038/s41598-019-47157-w
- Wang J, Wu M, Lin X, Li Y, Fu Z. Low-concentration oxygen/ozone treatment attenuated radiculitis and mechanical allodynia via PDE2A-cAMP/cGMP-NF-κB/p65 signaling in chronic radiculitis rats. *Pain Res Manag.* 2018;13:5192814.

Drug Design, Development and Therapy

Dovepress
Taylor & Francis Group

Publish your work in this journal

Drug Design, Development and Therapy is an international, peer-reviewed open-access journal that spans the spectrum of drug design and development through to clinical applications. Clinical outcomes, patient safety, and programs for the development and effective, safe, and sustained use of medicines are a feature of the journal, which has also been accepted for indexing on PubMed Central. The manuscript management system is completely online and includes a very quick and fair peer-review system, which is all easy to use. Visit <http://www.dovepress.com/testimonials.php> to read real quotes from published authors.

Submit your manuscript here: <https://www.dovepress.com/drug-design-development-and-therapy-journal>