#### CASE REPORT

# Disseminated Herpes Zoster with Decreased CD4 Counts in a HIV-Infected Patient

Linxi Zeng<sup>1</sup>, Sen Feng<sup>1</sup>, Lulu Yao<sup>1</sup>, Jiaqing Zhao<sup>1</sup>, Guoqiang Zhang<sup>1,2</sup>

<sup>1</sup>Department of Dermatology, The First Hospital of Hebei Medical University, Shijiazhuang City, Hebei Province, People's Republic of China; <sup>2</sup>Candidate Branch of National Clinical Research Center for Skin Diseases, Shijiazhuang, People's Republic of China

Correspondence: Guoqiang Zhang, The First Hospital of Hebei Medical University, 89 Donggang Road, Yuhua District, Shijiazhuang City, Hebei Province, People's Republic of China, Email zlx090702@163.com

**Abstract:** Herpes zoster is typically a blister rash involving a single skin group, caused by the reactivation of primary varicella zoster virus infection. Disseminated herpes zoster refers to the presence of more than 20 small blisters outside the primary or adjacent skin, which is rare and usually occurs in individuals with weakened immune function. This case described a patient diagnosed with disseminated herpes zoster, with a decrease in CD4 count (379 cells/mm3) and certain skin lesions. He was subsequently screened positive for HIV. Also, we summarized other studies on the CD4 value of HIV patients with herpes zoster. Overall, for herpes zoster patients with decreased CD4 levels and certain skin manifestations, such as diffuse, ulcerative, or pustular lesions, clinicians should be aware of HIV infection.

Keywords: disseminated herpes zoster, CD4, HIV infection

### Introduction

Varicella zoster virus (VZV) is a double-stranded DNA virus that causes varicella, its primary infection, and herpes zoster in recurrent infection. After initial exposure, VZV will lurk in the dorsal root ganglion. When immunity decreases, varicella shingles virus (VZV) will reactivate from its dormant state, resulting in herpes zoster.<sup>1</sup> It usually manifests as a unilateral skin distributed blister rash associated with pain. Disseminated herpes zoster is usually defined as a systemic rash with more than 20 skin vesicles within a week after the onset of typical skin lesions. Disseminated herpes zoster is rare and occurs mainly in the elderly or infirm.<sup>2</sup>

Acquired immune deficiency syndrome (AIDS) is a very harmful infectious disease, caused by human immunodeficiency virus (HIV) infection. HIV can directly attack CD4+cells that play an important role in the human immune system. After infection, it can cause complete or partial loss of immune system function.<sup>3</sup> Today, the disease burden of HIV is high, and the late diagnosis of HIV will increase the incidence rate and mortality. Early identification can initiate appropriate treatment as early as possible, thereby reducing the risk of opportunistic infections and transmission.<sup>4</sup>

Herpes zoster, as an opportunistic infection associated with HIV infection, may be the initial or early manifestation of HIV infection.<sup>5</sup> Here, we report a case of disseminated herpes zoster patient who was subsequently found to be HIV positive. Notably, some characteristics of this patient may serve as predictive factors for HIV infection.

## **Case Description**

A 77-year-old male was admitted to our dermatology clinic with a 1-week history of rash on the right side of his head and face, accompanied by pain and numbness. The rash gradually spread to the chest, back and limbs and his condition worsened. The patient was diagnosed with diabetes 10 years ago and was treated with gliclazide and metformin. He underwent cataract surgery 10 years ago and was diagnosed with neurological deafness 7 years ago, with almost complete loss of hearing. In addition, the patient denied history of sexual contact. Physical examination manifested that the right side of the head and face was swollen, and a large amount of erythema and dark purple spots were along the right mandibular

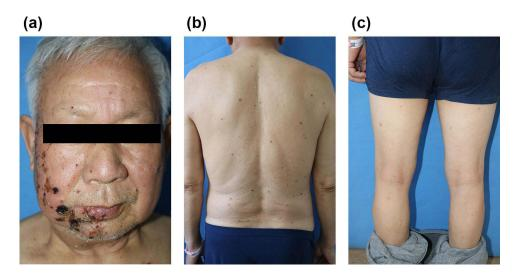

Figure I A case of disseminated herpes zoster with HIV infection in an elderly man. (a-c) are the conditions of the patient's head/face, back, and limbs at admission, respectively.

nerve in a zonal distribution. Above the erythema and dark purple spots were clustered vesicles, pustules, and papules ranging from millet to rice. Some of them were ulcerated and exuded, and dark red crusts were on the surface. Apart from the primary site on the right side of his head and face, there were over 20 rice grain sized blisters and pustules scattered throughout the body, including the chest, back, and limbs, with blood scabs on some surfaces. Thus, he was diagnosed with disseminated herpes zoster (Figure 1). Laboratory test showed that CD4 T cells counted 16.49%, 379 cells/mm3 (500–1500 cells/mm3), CD8 T cells counted 56.15%, 1291 cells/mm3 (320–1250 cells/mm3) and the ratio of CD4 to CD8 was 0.29 (1.4–2.0). Subsequently, it was found that his HIV antibody was positive in the serum.

The patient was treated with penciclovir to fight against the virus, placental polypeptides to enhance immunity, oral mecobalamin tablets and vitamin B1 tablets to provide nutrition for nerves, gabapentin capsules and lovendaine sustained-release tablets to relieve pain. Moreover, he began receiving antiretroviral therapy (ART) and regular monitoring. On the 15th day, the patient's symptoms of rash and pain significantly improved, and the number of CD4 +T cells increased to 465/u1. It demonstrated that the right side of the head and face was slightly swollen, and there were only a small amount of erythema and dark purple spots along the nerve, with dark red scabs on the surface.

## Discussion

HIV can invade the immune system and reduce the immunity of patients. These patients are more prone to opportunistic infections, with some common infections including pneumoconiosis pneumonia and candidiasis.<sup>6</sup> Moreover, there are other manifestations of HIV infection, which may become a predictor of such patients. This case provided an HIV infected patient with herpes zoster as the first manifestation. Given his age, the patient was at a higher risk of developing herpes zoster. But we noticed that his symptoms of herpes zoster were severe, starting from the head and face, and rapidly spreading to the chest, back, and limbs, with skin lesions containing pustules and ulcers. In addition, his CD4 level was below normal, indicating deterioration of immune function. Although he denied a history of sexual contact, it was still necessary to screen for HIV. There were no other opportunistic infections.<sup>7</sup> For this patient, early detection of HIV infection was crucial. On one hand, early treatment can better control HIV infection. On the other hand, it can assist in the management of herpes zoster.

CD4<sup>+</sup> T lymphocyte, as a key component of the immune system, are primary target cells for HIV. Generally, the number of CD4 cells will decline with the progress of AIDS, reflecting the severity of the disease.<sup>8</sup> Furthermore, the CD4 cells count may be a clue for the onset of herpes zoster in HIV patients. Marshall et al<sup>9</sup> found that a lower CD4 cell count is more closely related to the incidence of herpes zoster in HIV population. Among the HIV-infected women, using CD4 (750 cells/uL) as a reference, CD4 500–749 cells/uL was 1.43 (95% CI 0.86–2.37), CD4 350–499 cells/uL was 2.07

(95% CI 1.27–3.38), CD4 200–349 cells/uL was 2.72 (95% CI 1.66–4.46), and CD4 200 cells/uL was 3.16 (95% CI 1.92–5.18). Three studies from different countries have found that the average CD4 count of patients with HIV infection and herpes zoster decreased, with 152, 128 and 261, respectively.<sup>10–12</sup> According to data from Thailand, the CD4 200–499/ $\mu$ L subgroup and CD4<200/ $\mu$ L subgroup had significantly more herpes zoster than the CD4≥500/ $\mu$ L subgroup in HIV population.<sup>13</sup> A survey in China recorded 185 patients with HIV and herpes zoster, and found that there were significantly more patients with CD<200 than those with CD≥200 (P<0.05).<sup>14</sup> A study in Turkey found that there was a significant correlation between herpes zoster and low CD4 cell count (P<0.05).<sup>15</sup> However, a prospective cohort study from Uganda showed no significant correlation between CD4 cell count and herpes zoster in HIV patients.<sup>16</sup> Anna et al<sup>17</sup> reported 146 HIV infected people, 30 of whom developed herpes zoster. It showed that there was no significant difference in CD4 levels between individuals with and without herpes zoster.

Specifically, there are studies that separately investigate the incidence of disseminated herpes zoster in HIV patients. An observational study in Colombia found that the CD4 count of HIV patients with disseminated herpes zoster was between 200 and 499 cells/mm3, which was statistically significant (p=0.04). It was pointed out that the incidence of disseminated herpes zoster increased with the decrease of CD4 T cells.<sup>18</sup> Catherine et al<sup>19</sup> reported a middle-aged woman without other HIV risk factors. She had severe, disseminated, persistent herpes zoster with a low CD4 T cell count <200/ mcL. She was later found to be HIV positive. However, Pooja et al<sup>20</sup> reported disseminated herpes zoster with increased CD4 counts in 3 HIV-infected patients (case1=762, case2=420, case3=540). More studies and cases recording the CD4 count in patients with herpes zoster and HIV are summarized in Tables 1 and 2. Overall, most studies have shown that the count of CD4 has certain significance in the diagnosis of HIV patients with herpes zoster, promoting clinicians to screen for HIV in patients with decreased CD levels.

Meanwhile, the skin lesions characteristics of herpes zoster in HIV patients can also provide some clues. Herpes zoster in HIV-infected patient is usually very severe and can cause epidermal ulcers and necrosis, resulting in more severe scarring. It can diffuse and may have a prolonged course and poor prognosis.<sup>28</sup> Philip et al<sup>29</sup> described a 45-year-old man with HIV infection who was initially presented with herpes zoster. The patient's characteristics are as follows: several adjacent skin blisters, multiple vesicles and pustules merging to form large blisters, extensive necrosis accompanied by scab formation, and very painful skin lesions. It should be noted that disseminated herpes zoster is more

Author	Year	Area	Труе	Mean Age/Gender	Population	Outcome
Kelly <sup>10</sup>	2005	America	Retrospective	41	158 HIV-infected patients with	Mean CD4: 261
-				Man:63%	herpes zoster	CD4<50: 17
						CD4 50-200: 48
						CD4 200-350: 35
						CD4>350: 47
Özlem <sup>15</sup>	2015	Turkey	Retrospective	38.3	18 HIV-infected patients with	CD4<200: 9
				Man:67.7%	herpes zoster	CD4 349-200: 4
						CD4 499-350: I
						CD4>500: 4
Yu-Ye <sup>14</sup>	2019	China	Retrospective	38.4	185 HIV-infected patients with	CD4<200: 128
				Man:67.7%	herpes zoster	CD4>200: 57 (P<0.05)
Xiao-jie <sup>11</sup>	2011	China	Retrospective	36	67 HIV-infected patients with	Mean CD4:152
				Man:63.4%	herpes zoster	CD4/8=0.17
Josephine <sup>12</sup>	2006	Cameroon	Descriptive	Unknown	108 HIV-infected patients with	Mean CD4: 128 ± 85
				Man:52.0%	herpes zoster	
Viroj <sup>13</sup>	2004	Thailand	Descriptive	Unknown	11 HIV-infected patients with	CD4<200: 5
					herpes zoster	CD4 200-499: 5
						CD4>500: I

Table I The Studies of the HIV-Infected Patients with Herpes Zoster

(Continued)

## Table I (Continued).

Author	Year	Area	Труе	Mean Age/Gender	Population	Outcome
Ana <sup>18</sup>	2022	Colombia	Descriptive	37.36	26 HIV-infected patients with	Herpes zoster:
				Man:81.5%	herpes zoster; 6 HIV-infected	CD4<100:11
					patients with disseminated	CD4 100–199:5
					herpes zoster	CD4 200–499:7
						CD4>500:3
						Disseminated herpes zoster:
						CD4<100:2
						CD4 100–199:0
						CD4 200–499:4
						CD4>500:0
Marshall <sup>9</sup>	2004	America	Cohort	36.8 (7.8)	337 HIV-infected patients with	Reference (CD4 =750)
				Woman:100%	herpes zoster	CD4 <200: OR=3.16 (95% CI
						1.92–5.18)
						CD4 200–349: OR=2.72 (95%
						CI 1.66–4.46)
						CD4 350-499: OR=2.07 (95%
						CI 1.27–3.38)
						CD4 500–749: OR=1.43 (95%
						CI 0.86–2.37)
Dilys <sup>16</sup>	2000	Uganda	Prospective	31.2	251 HIV-infected patients, 231	Reference (CD4>500)
				Man: 51.3%	negative participants	CD4 0-199: RR=2.01 (0.76-
						5.30)
						CD4 200-499: RR=0.80
						(0.11–5.98)
Anna <sup>17</sup>	1997	Australia	Retrospective	32	146 HIV-infected patients, of	CD4 between individuals with
				Man:100%	which 30 developed herpes	and without herpes zoster
					zoster	(P>0.05)

Table 2 The Cases of the HIV-Infected Patients with Herpes Zoster

Author	Year	Area	Труе	Mean Age/Gender	Population	Outcome
Catherine <sup>19</sup>	2020	America	Case	53	I HIV-infected patients with disseminated herpes	CD4<200
				Woman	zoster	
Pooja <sup>20</sup>	2008	America	Case	Case1:40, Man	3 HIV-infected patients with disseminated herpes	Case1:
			series	Case2:56, Man	zoster	CD4=762
				Case3:26, Man		Case2:
						CD4=420
						Case3:
						CD4=540
Catarina <sup>21</sup>	2022	Portugal	Case	43	I HIV-infected patients with herpes zoster	CD4=191
				Woman		
Ermira <sup>22</sup>	2022	Albania	Case	47	I HIV-infected patients with disseminated herpes	CD4=455
				Man	zoster	
Rohit <sup>23</sup>	2010	India	Case	29	I HIV-infected patients with herpes zoster	CD4=171
				Woman	ophthalmicus	
Rachel <sup>24</sup>	2017	America	Case	31	I HIV-infected patients with herpes zoster	CD4=245
				Woman		

(Continued)

#### Table 2 (Continued).

Author	Year	Area	Труе	Mean Age/Gender	Population	Outcome
Breton <sup>25</sup>	2004	France	Case	51	I HIV-infected patients with herpes zoster	CD4=260
				Man		
Sanjeev <sup>26</sup>	2008	India	Case	49	I HIV-infected patients with herpes zoster	CD4=288
				Man		
Dimie <sup>27</sup>	2011	Nigeria	Case	47	I HIV-infected patients with disseminated herpes	CD4=267
				Woman	zoster	

common in human immunodeficiency virus (HIV) positive patients compared to the general population. Bong et al<sup>30</sup> reported that a 51-year-old man had segmental vesicles on his left upper trunk and arm and a varicella like rash on his whole body. He was diagnosed with disseminated herpes zoster, and then he was found to be HIV positive. John et al<sup>28</sup> reported a case of HIV infected pregnant woman with disseminated herpes zoster as the initial manifestation.

# Conclusion

In this case, the patient has disseminated herpes zoster, accompanied by ulcers, pustules, and blood crust, and the value of CD4+T cells is 379 cells/mm<sup>3</sup> (16.49%). Subsequently, he was tested positive for HIV. In conclusion, if the CD4 level of herpes zoster patients decreases and certain skin manifestations develop, such as disseminated, ulcerative, or pustular lesions, it is necessary to screen for HIV.

# Consent

We had obtained the patient's written informed consent for the publication of this paper and the accompanying images. This case does not require institutional approval.

# Disclosure

There is no conflict of interest in this work.

## References

- 1. Kennedy PGE, Gershon AA. Clinical features of varicella-zoster virus infection. Viruses. 2018;10(11):609. doi:10.3390/v10110609
- 2. Ellis DL, Barsell A, Riahi RR, et al. Varicella zoster virus encephalitis in a patient with disseminated herpes zoster: report and review of the literature. *Dermatol Online J.* 2014;21:3.
- 3. Lv T, Cao W, Li T. HIV-related immune activation and inflammation: current understanding and strategies. J Immunol Res. 2021;2021:7316456. doi:10.1155/2021/7316456
- 4. Goldschmidt R, Chu C. HIV infection in adults: initial management. Am Fam Physician. 2021;103(7):407-416.
- 5. Duff P. Prevention of opportunistic infections in women with HIV infection. Clin Obstet Gynecol. 2019;62(4):816-822. doi:10.1097/grf.00000000000483
- 6. Low A, Gavriilidis G, Larke N, et al. Incidence of opportunistic infections and the impact of antiretroviral therapy among HIV-infected adults in low- and middle-income countries: a systematic review and meta-analysis. *Clin Infect Dis.* 2016;62(12):1595–1603. doi:10.1093/cid/ciw125
- 7. Oboho IK, Paulin H, Corcoran C, et al. Modelling the impact of CD4 testing on mortality from TB and cryptococcal meningitis among patients with advanced HIV disease in nine countries. *J Int AIDS Soc.* 2023;26(3):e26070. doi:10.1002/jia2.26070
- 8. Sanchez-Martinez A, Perdomo-Celis F, Acevedo-Saenz L, et al. Cytotoxic CD4(+) T-cells during HIV infection: targets or weapons? *J Clin Virol*. 2019;119:17–23. doi:10.1016/j.jcv.2019.08.004
- Glesby MJ, Hoover DR, Tan T, et al. Herpes zoster in women with and at risk for HIV: data from the Women's Interagency HIV Study. J Acquir Immune Defic Syndr. 2004;37(5):1604–1609. doi:10.1097/00126334-200412150-00013
- 10. Gebo KA, Kalyani R, Moore RD, et al. The incidence of, risk factors for, and sequelae of herpes zoster among HIV patients in the highly active antiretroviral therapy era. J Acquir Immune Defic Syndr. 2005;40(2):169–174. doi:10.1097/01.qai.0000178408.62675.b0
- 11. Huang XJ, Li HY, Chen DX, et al. Clinical analysis of skin lesions in 796 Chinese HIV- positive patients. Acta Derm Venereol. 2011;91 (5):552-556. doi:10.2340/00015555-1107
- 12. Josephine M, Issac E, George A, et al. Patterns of skin manifestations and their relationships with CD4 counts among HIV/AIDS patients in Cameroon. *Int J Dermatol.* 2006;45(3):280–284. doi:10.1111/j.1365-4632.2004.02529.x
- 13. Wiwanitkit V. Prevalence of dermatological disorders in Thai HIV-infected patients correlated with different CD4 lymphocyte count statuses: a note on 120 cases. *Int J Dermatol.* 2004;43(4):265–268. doi:10.1111/j.1365-4632.2004.01649.x

- Li YY, Yang SH, Wang RR, et al. Effects of CD4 cell count and antiretroviral therapy on mucocutaneous manifestations among HIV/AIDS patients in Yunnan, China. Int J Dermatol. 2020;59(3):308–313. doi:10.1111/ijd.14725
- Altuntaş Aydin Ö, Kumbasar Karaosmanoğlu H, Korkusuz R, et al. Mucocutaneous manifestations and the relationship to CD4 lymphocyte counts among Turkish HIV/AIDS patients in Istanbul, Turkey. *Turkish J Med Sci.* 2015;45(1):89–92. doi:10.3906/sag-1308-3
- 16. Morgan D, Mahe C, Malamba S, et al. Herpes zoster and HIV-1 infection in a rural Ugandan cohort. *AIDS*. 2001;15(2):223-229. doi:10.1097/00002030-200101260-00012
- 17. McNulty A, Li Y, Radtke U, et al. Herpes zoster and the stage and prognosis of HIV-1 infection. *Genitourin Med.* 1997;73(6):467-470. doi:10.1136/sti.73.6.467
- Sanín AM, Londoño ÁM, Gil V, et al. Mucocutaneous manifestations and their relationship with CD4 T-lymphocyte count in hospitalized patients infected with the human immunodeficiency virus (HIV) in Medellín, Colombia. *Biomedica*. 2022;42(2):278–289. doi:10.7705/biomedica.6117
- Brahe C, Ellis R. GOT SHINGLES? TEST FOR HIV. Severe shingles as first presenting infection in HIV/AIDS patient. *IDCases*. 2020;19:e00725. doi:10.1016/j.idcr.2020.e00725
- Lidhoo P, Unemori P, Leslie KS, et al. Disseminated herpes zoster with increased CD4 counts in 3 HIV-infected patients. J Am Acad Dermatol. 2009;61(2):345–347. doi:10.1016/j.jaad.2008.11.891
- 21. Lameiras C, Patrocínio de Jesus R, Flor-de-lima B, et al. A case of varicella-zoster virus meningomyelitis in an HIV-1-infected patient: facing the challenges related to its management and prognosis. *Cureus*. 2022;14(8):e27652. doi:10.7759/cureus.27652
- 22. Muço E, Karruli A, Hoxha N, et al. Visceral leishmaniasis and herpes zoster as a component of syndrome of immune reconstitution inflammatory syndrome in an HIV-positive patient. *Case Rep Infect Dis.* 2022;2022:2784898. doi:10.1155/2022/2784898
- 23. Saxena R, Phuljhele S, Aalok L, et al. A rare case of orbital apex syndrome with herpes zoster ophthalmicus in a human immunodeficiency virus-positive patient. *Indian J Ophthalmol.* 2010;58(6):527–530. doi:10.4103/0301-4738.71708
- 24. Bender Ignacio RA, Ramchandani MS, Laing KJ, et al. T cell immunity to varicella-zoster virus in the setting of advanced HIV and multiple varicella-zoster virus recurrences. *Viral Immunol.* 2017;30(1):77–80. doi:10.1089/vim.2016.0097
- 25. Breton G, Bouldouyre MA, Gervais A, et al. Failure of valacyclovir for herpes zoster in a moderately immunocompromised HIV-infected patient. *AIDS Patient Care STDS*. 2004;18(5):255–257. doi:10.1089/108729104323075990
- 26. Handa S, Narang T, Wanchu A. Dermatologic immune restoration syndrome: report of five cases from a tertiary care center in north India. J Cutan Med Surg. 2008;12(3):126–132. doi:10.2310/7750.2008.07017
- 27. Ogoina D, Adekunle V, Obiako R, et al. Disseminated infections due to immune reconstitution inflammatory syndrome after highly active antiretroviral therapy--report of 3 cases from Nigeria. Pan Afr Med J. 2011;9:38. doi:10.4314/pamj.v9i1.71216
- 28. Petrozza JC, Monga M, Oshiro BT, et al. Disseminated herpes zoster in a pregnant woman positive for human immunodeficiency virus. Am J Perinatol. 1993;10(6):463-464. doi:10.1055/s-2007-994633
- 29. Cohen PR, Beltrani VP, Grossman ME. Disseminated herpes zoster in patients with human immunodeficiency virus infection. Am J Med. 1988;84 (6):1076–1080. doi:10.1016/0002-9343(88)90315-4
- 30. Shin BS, Na CH, Song IG, et al. A case of human immunodeficiency virus infection initially presented with disseminated herpes zoster. *Ann Dermatol.* 2010;22(2):199–202. doi:10.5021/ad.2010.22.2.199

Clinical, Cosmetic and Investigational Dermatology

## **Dove**press

Publish your work in this journal

Clinical, Cosmetic and Investigational Dermatology is an international, peer-reviewed, open access, online journal that focuses on the latest clinical and experimental research in all aspects of skin disease and cosmetic interventions. This journal is indexed on CAS. The manuscript management system is completely online and includes a very quick and fair peer-review system, which is all easy to use. Visit http://www. dovepress.com/testimonials.php to read real quotes from published authors.

Submit your manuscript here: https://www.dovepress.com/clinical-cosmetic-and-investigational-dermatology-journal